УЗИ семенников

Оцениваем

- Размеры
- Границы: ровность, четкость
- Капсула: лоцируемость
- Паренхима: однородность, эхогенность, эхоструктура

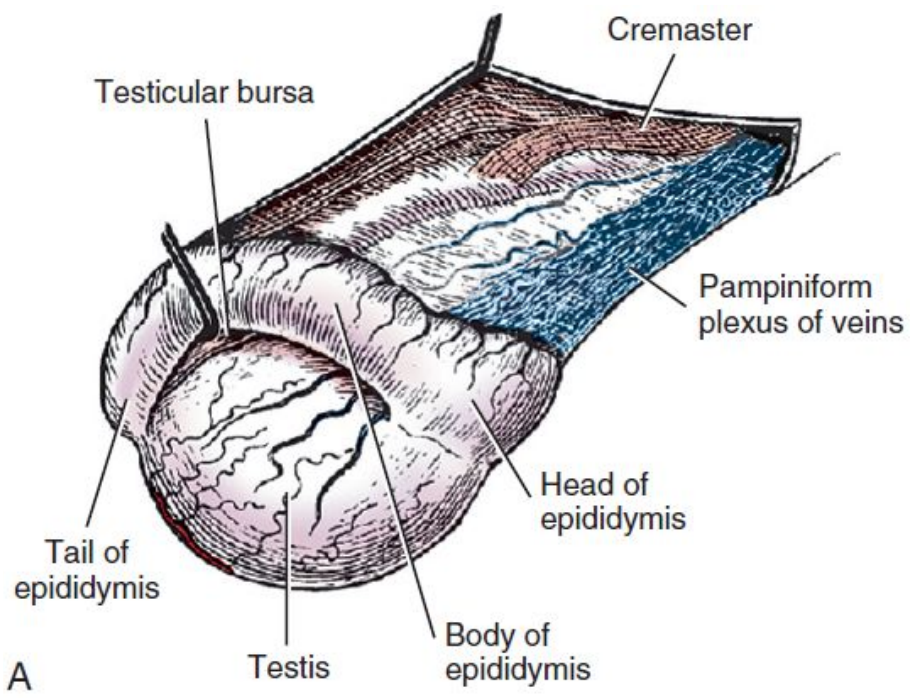

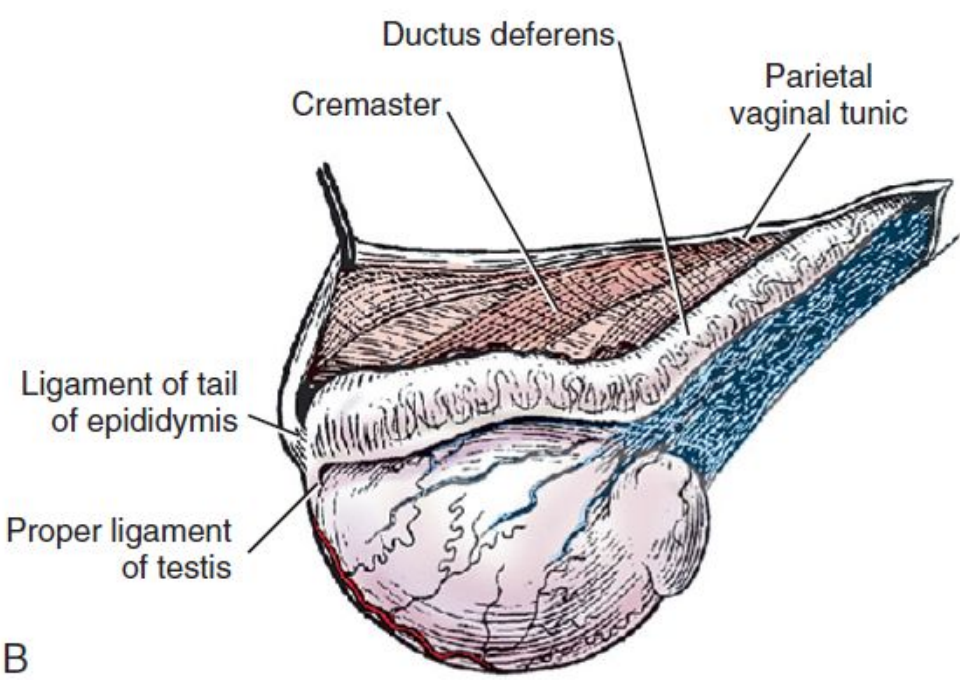

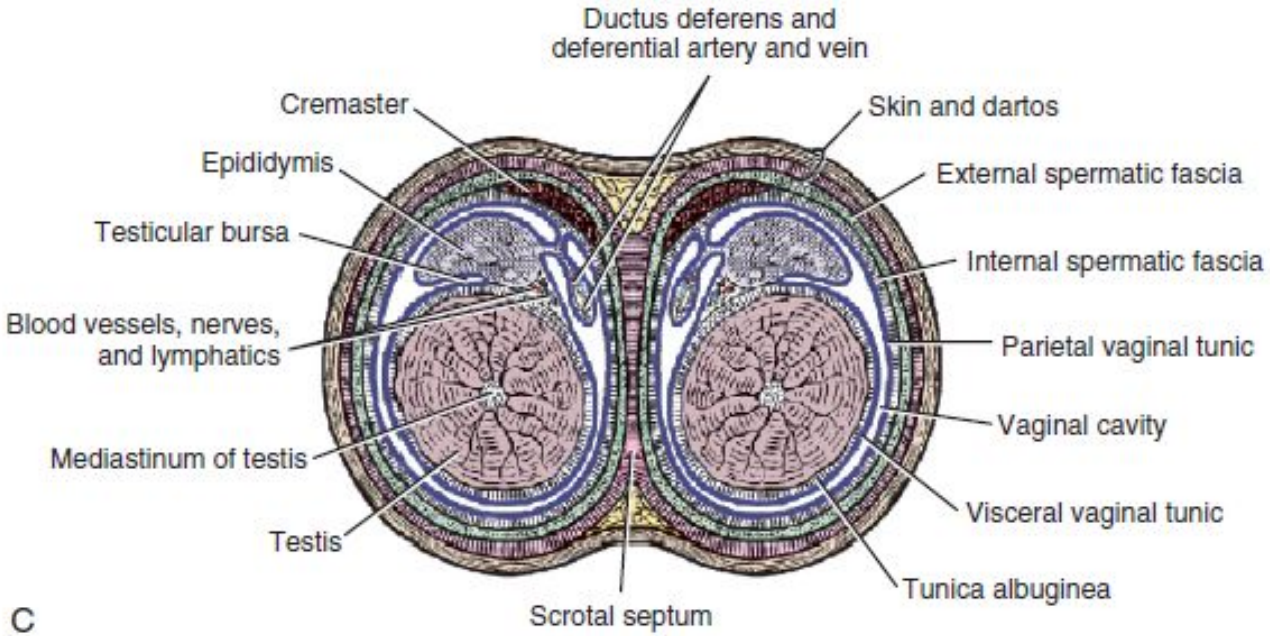

Evans, Lahunta; 2013

M
0
2

A
Testis
epididymis
Body of
epididymis
Tail of
epididymis
Head of
plexus of
Pampiniform
Testicular prise
Cremaster

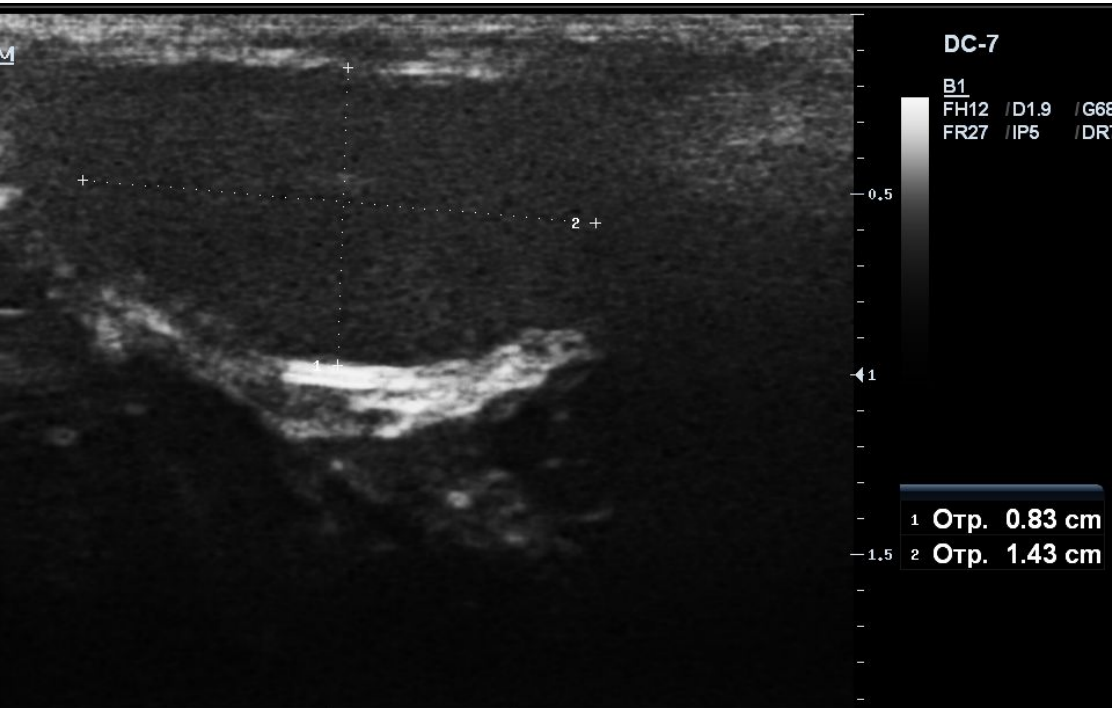
DC-7
B1
FH12 D1.9
FR27 IP5
0.5
1
1.5
1 Отр. 0.83 cm
2 Отр. 1.43 cm

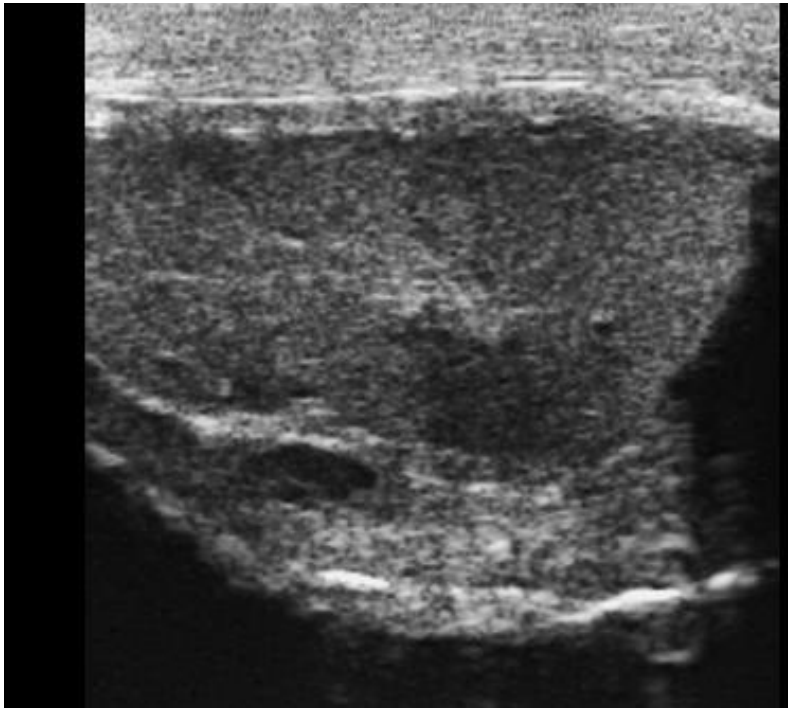

Гипоэхогенное НО
Продольно и поперечно

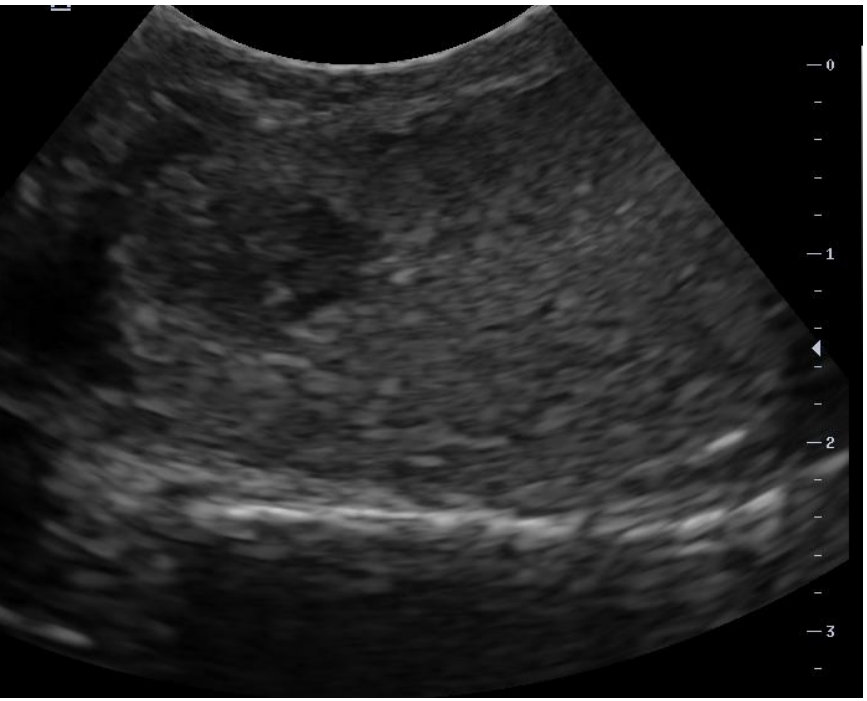

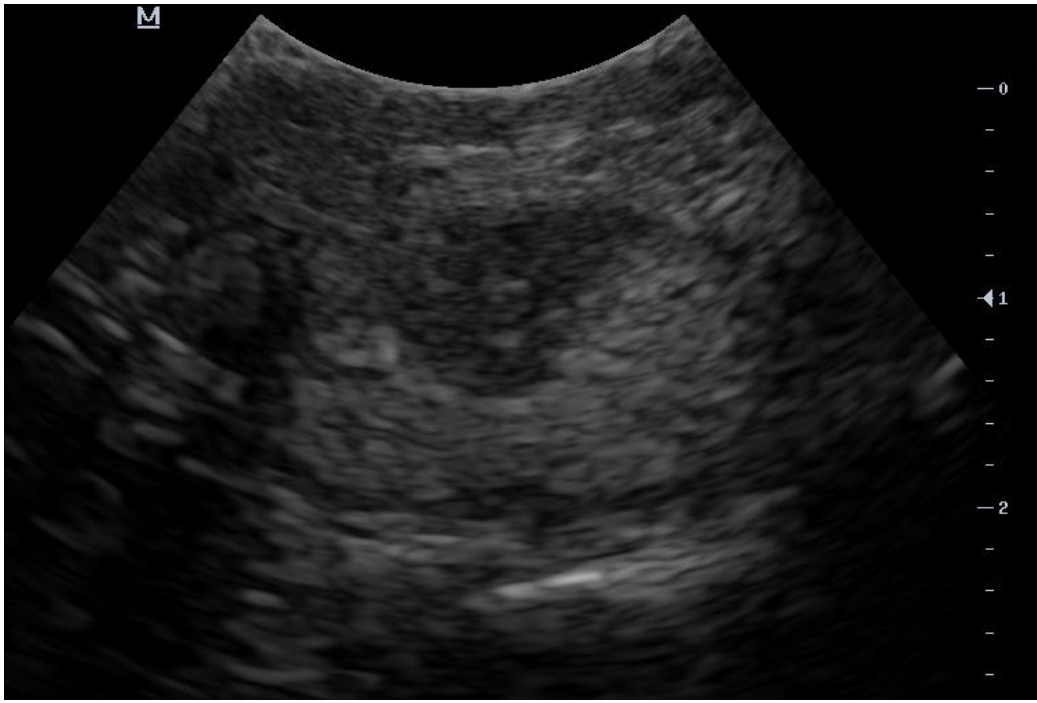
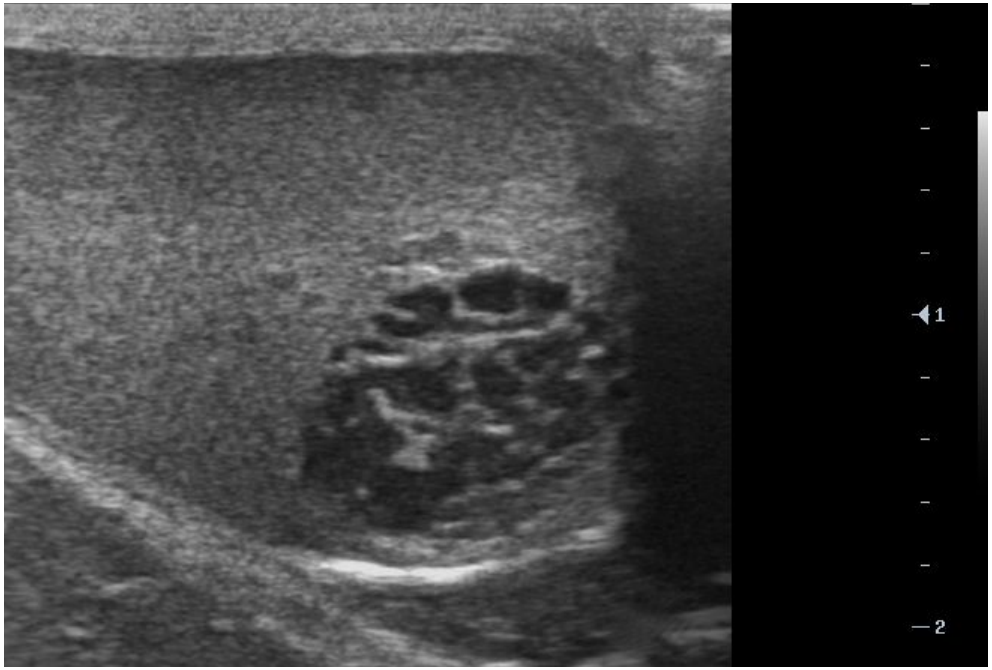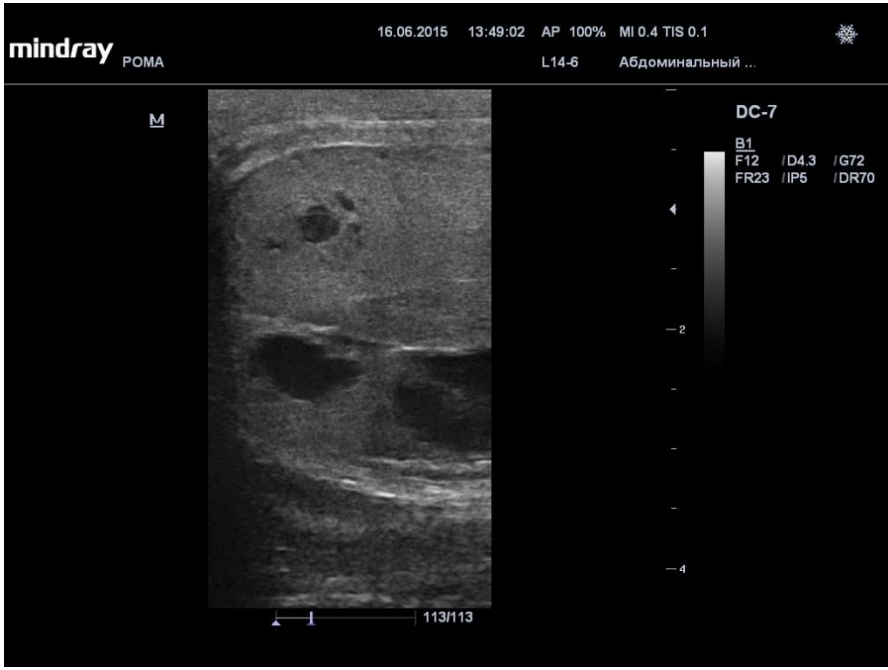
НО кавернозное