Контрольные микропрепараты и электроннограммы



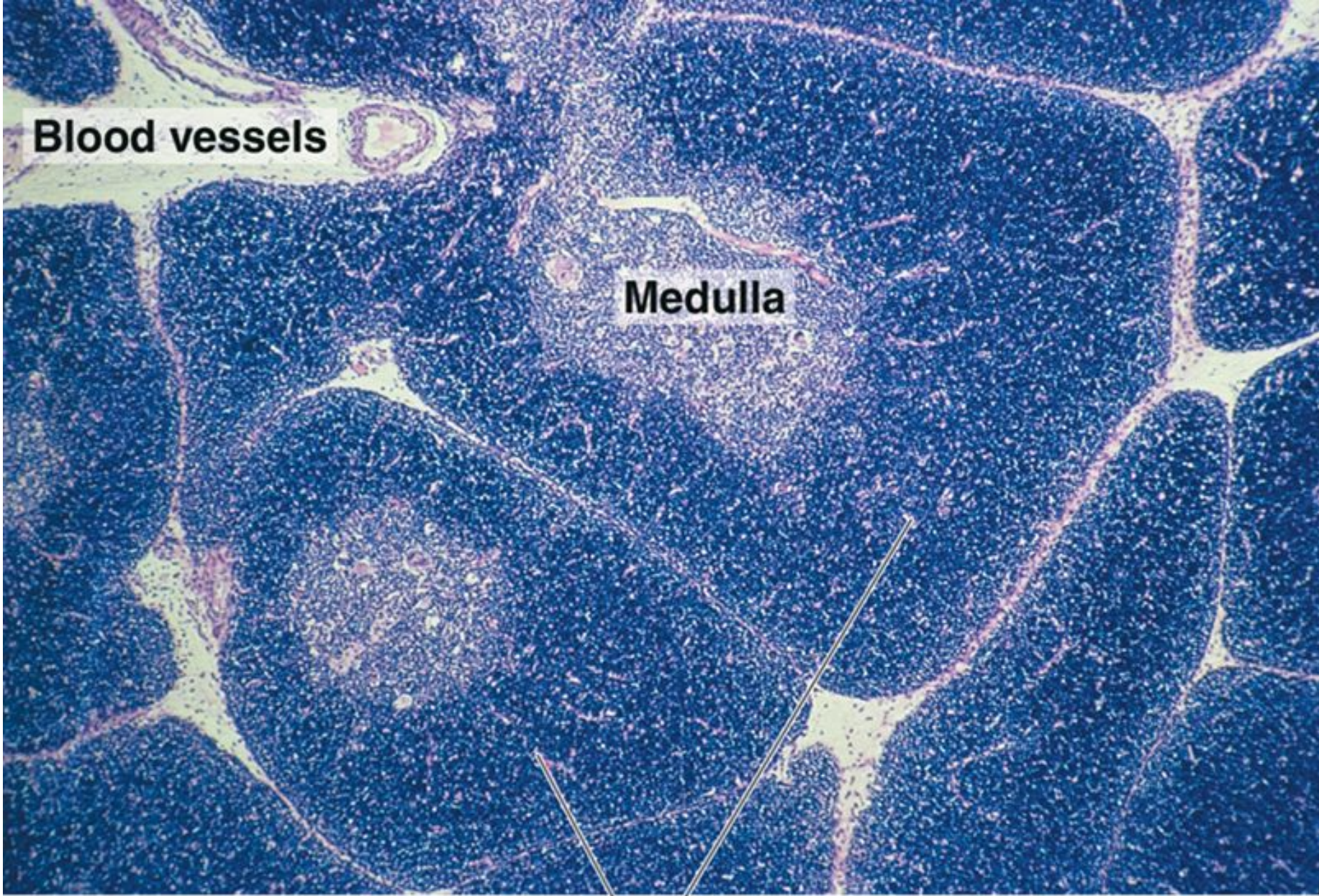

Blood vessels

Medulla

Cortical



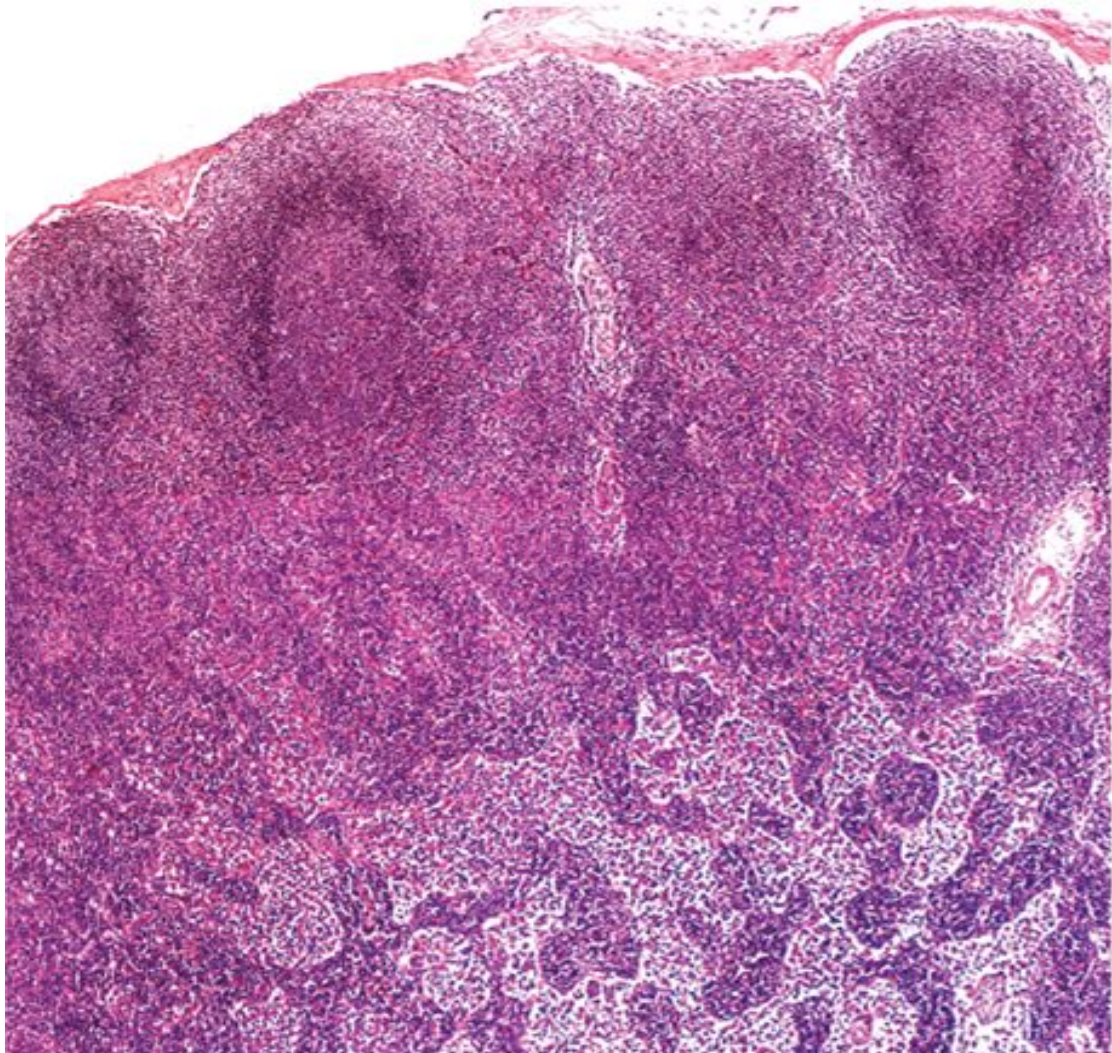

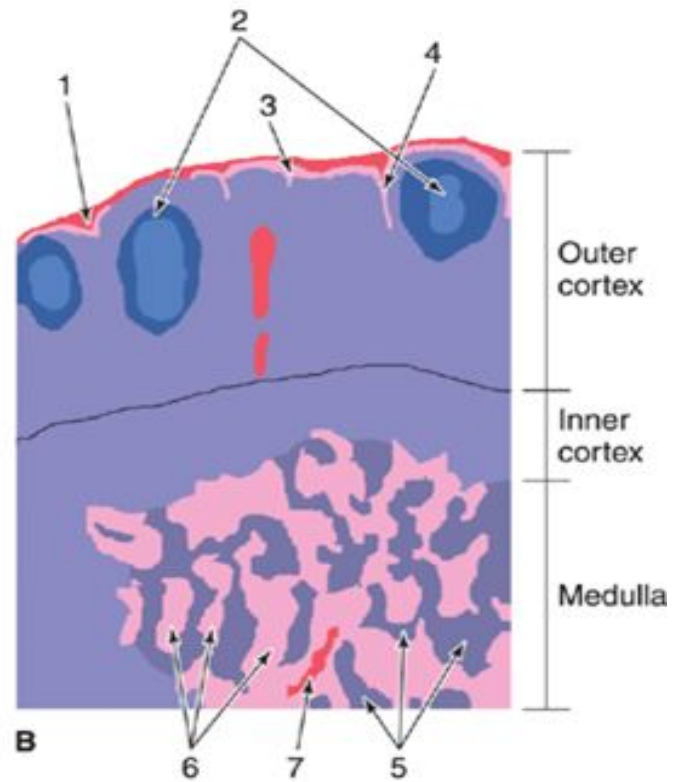

Diffuse lymphoid tissue



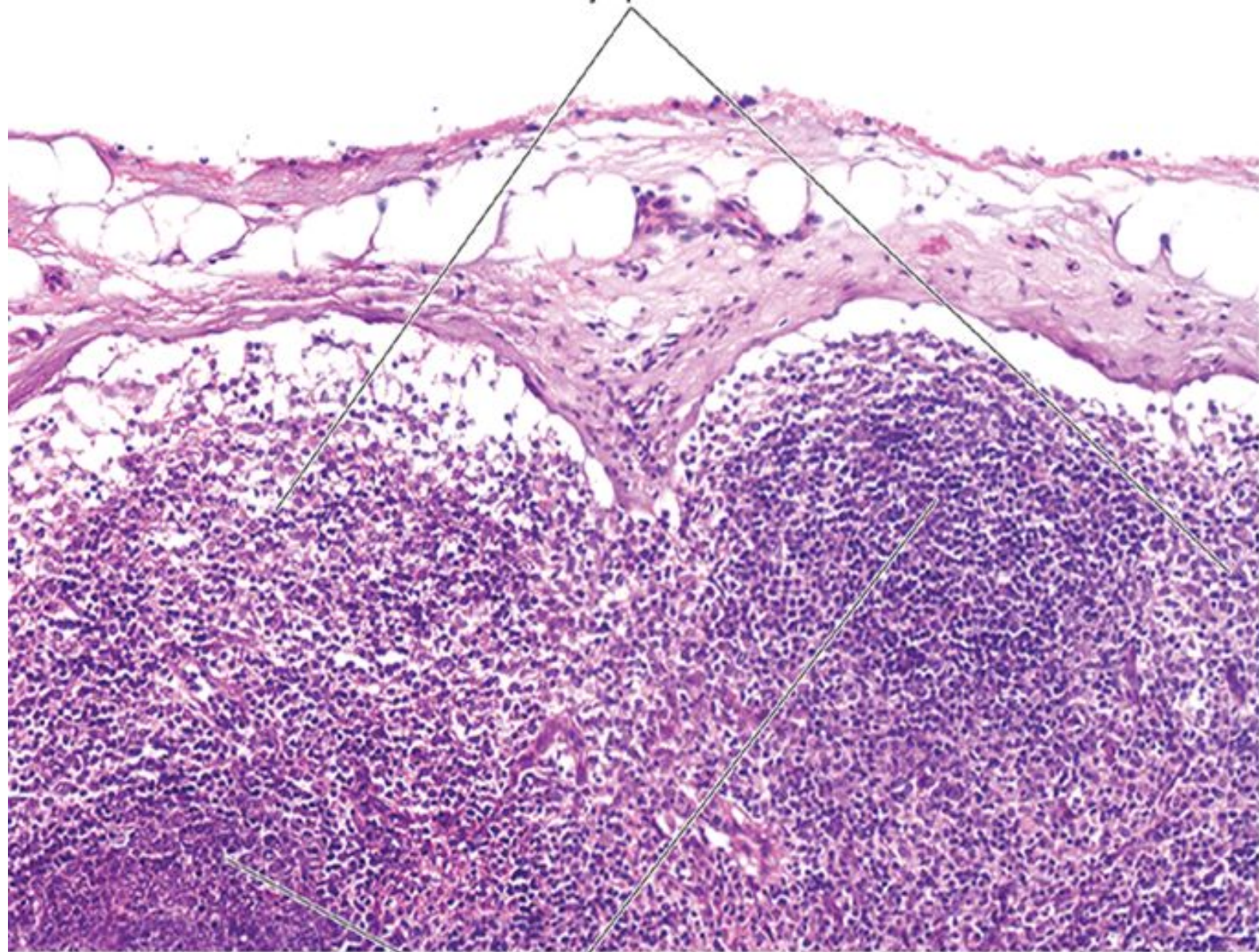

Capsule

Subcapsular
sinus

Outer cortex



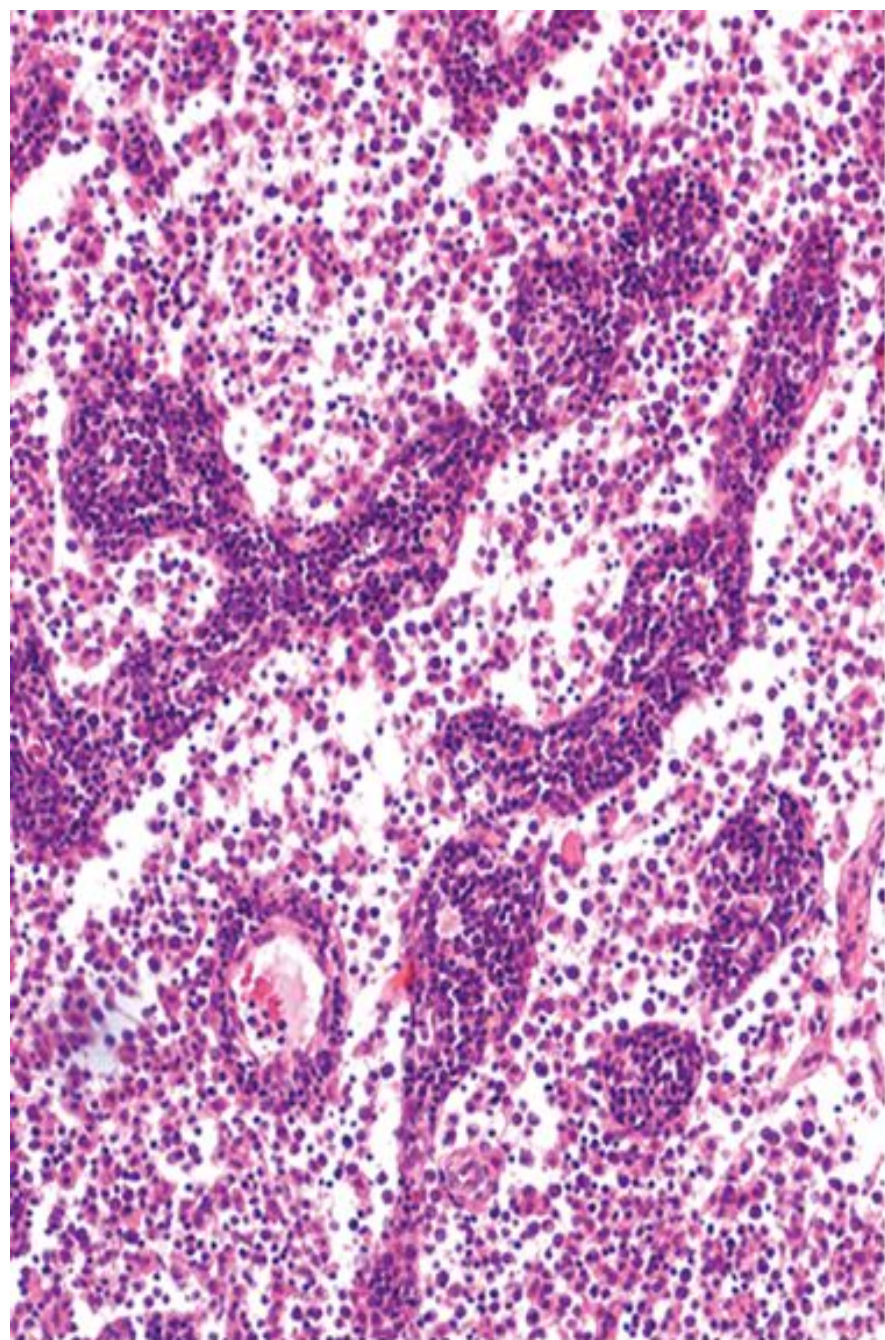

A



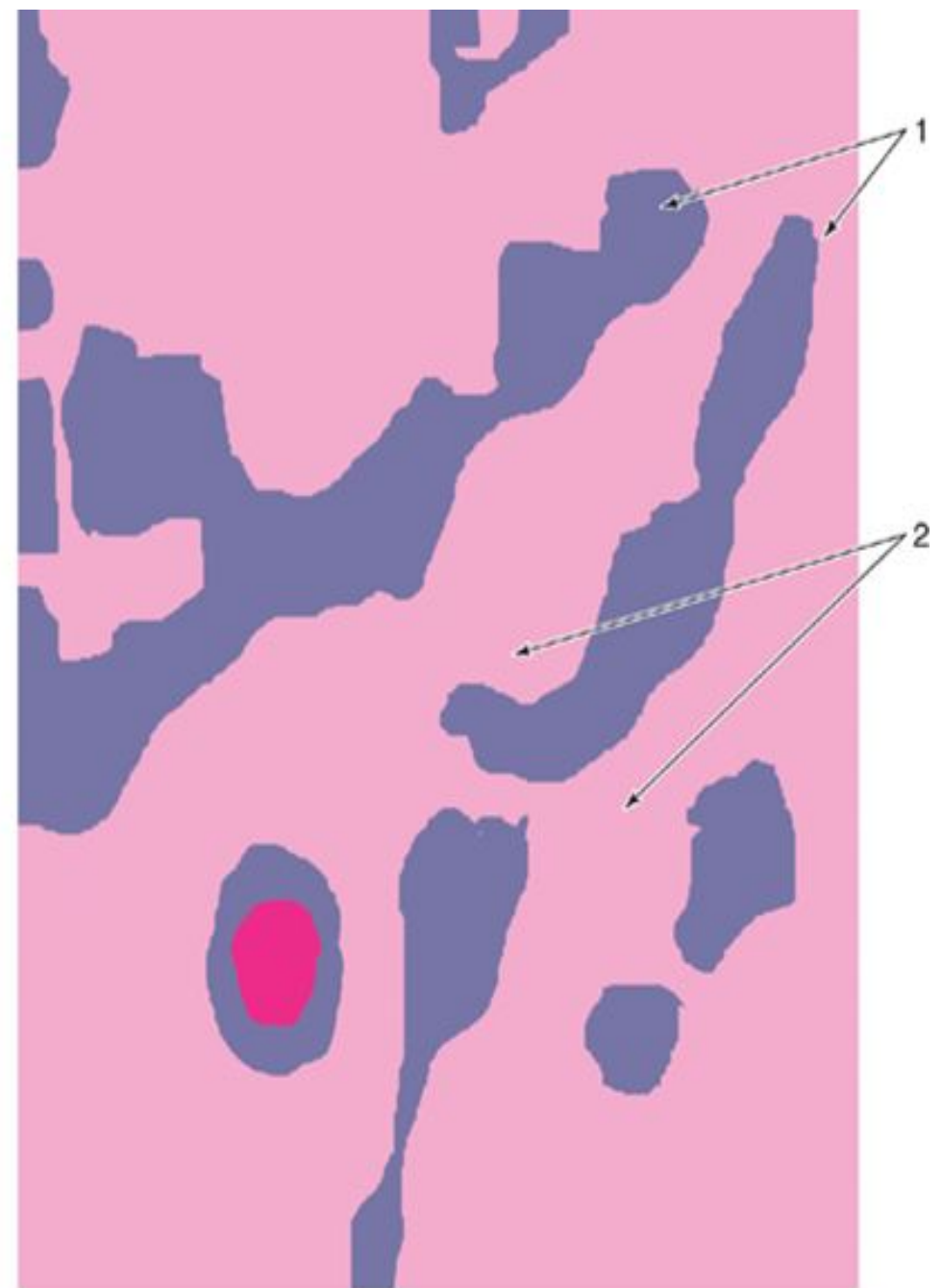

B



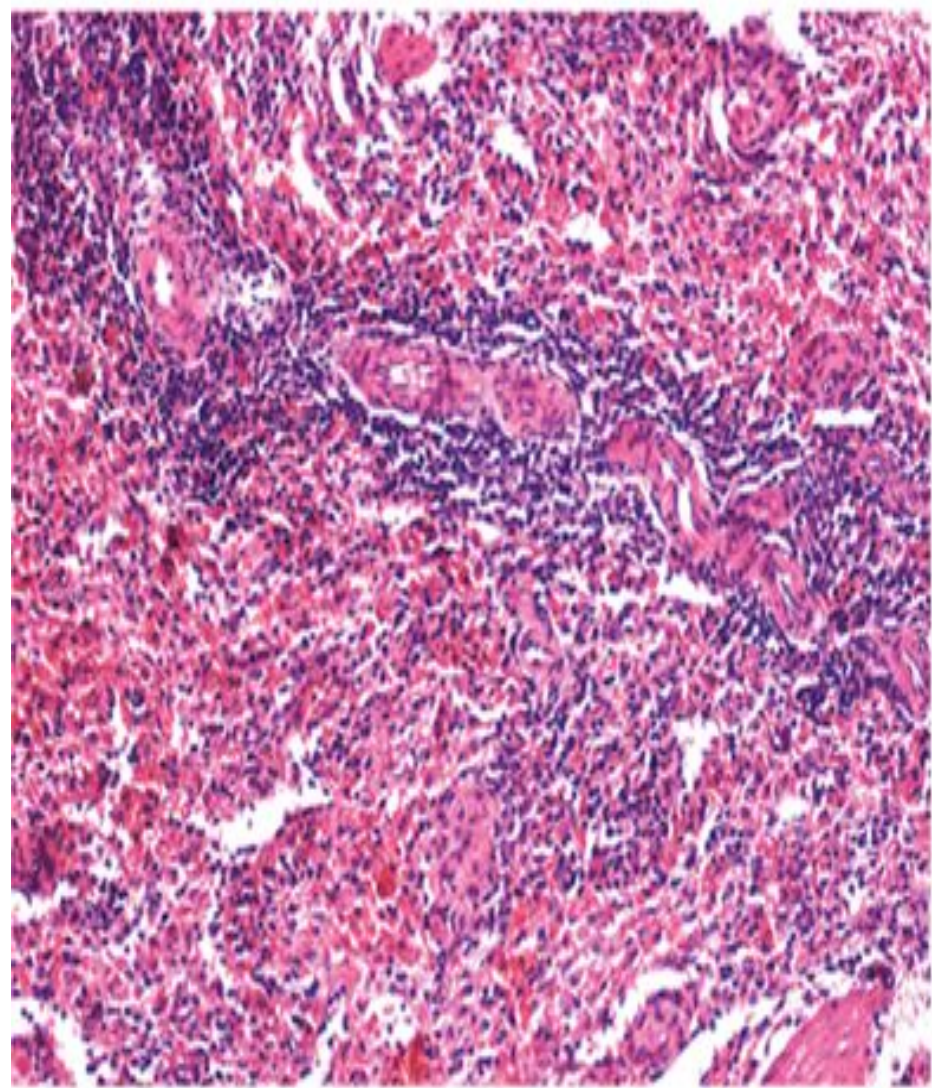

A



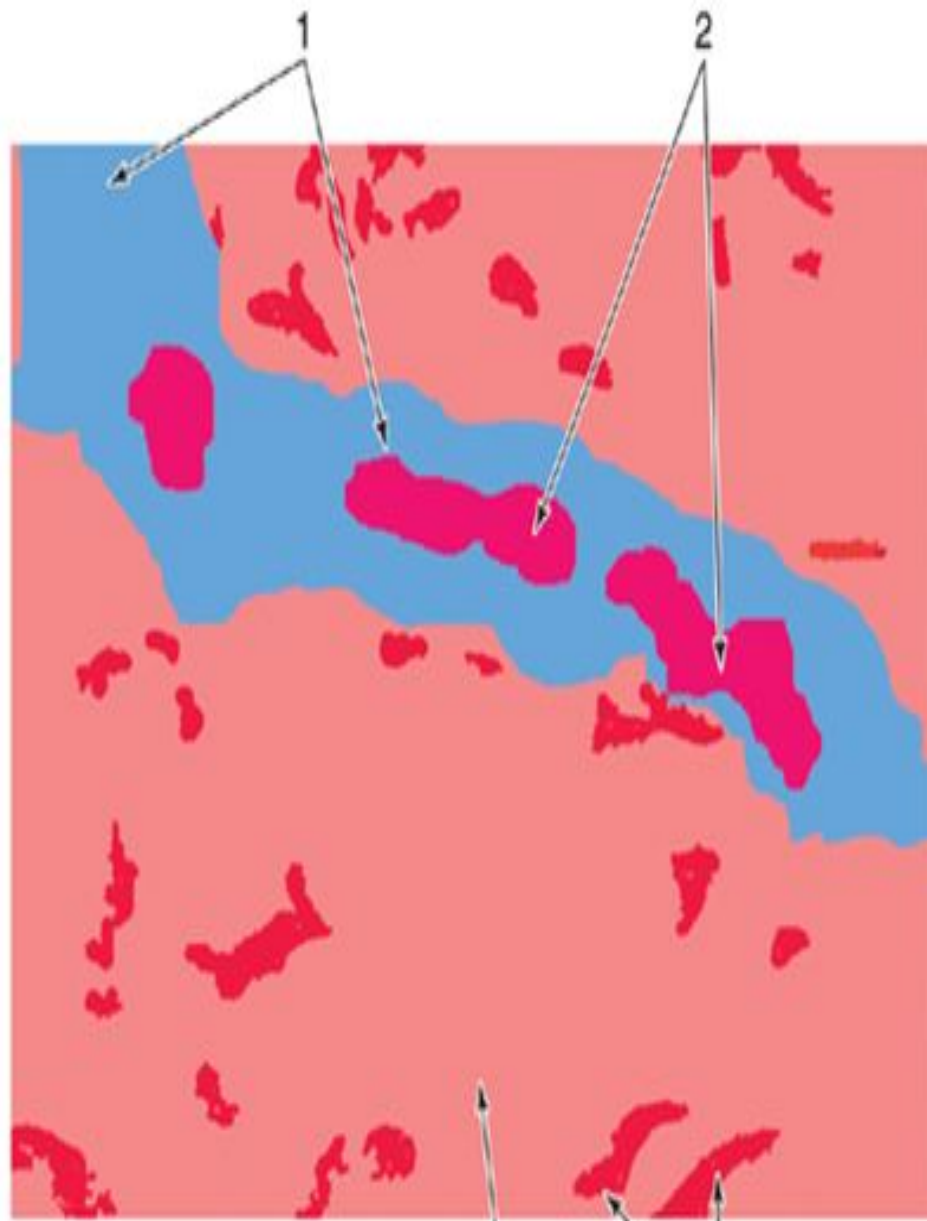

B

3

4

Capsule

Trabeculae

White pulp

Red pulp





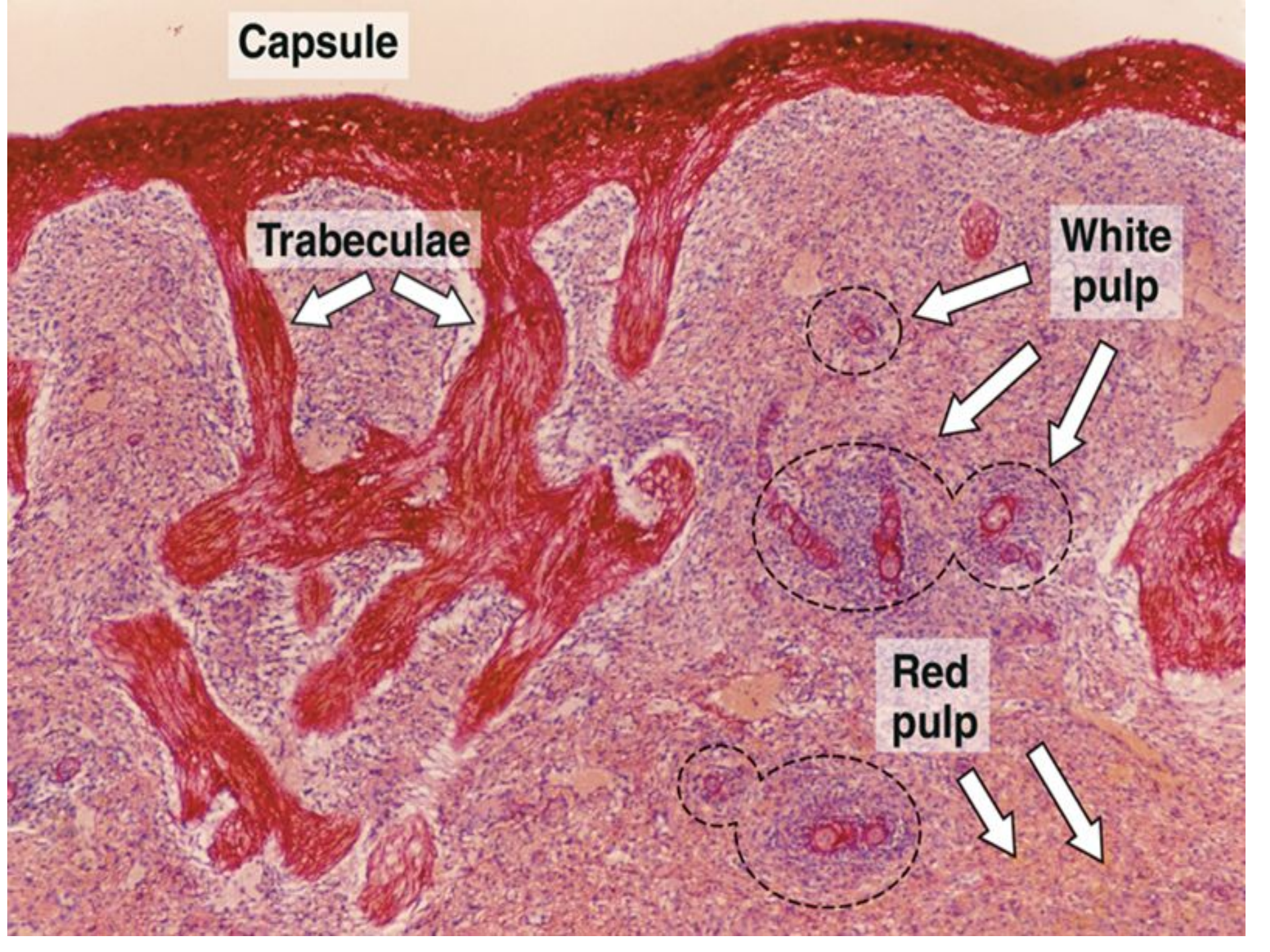

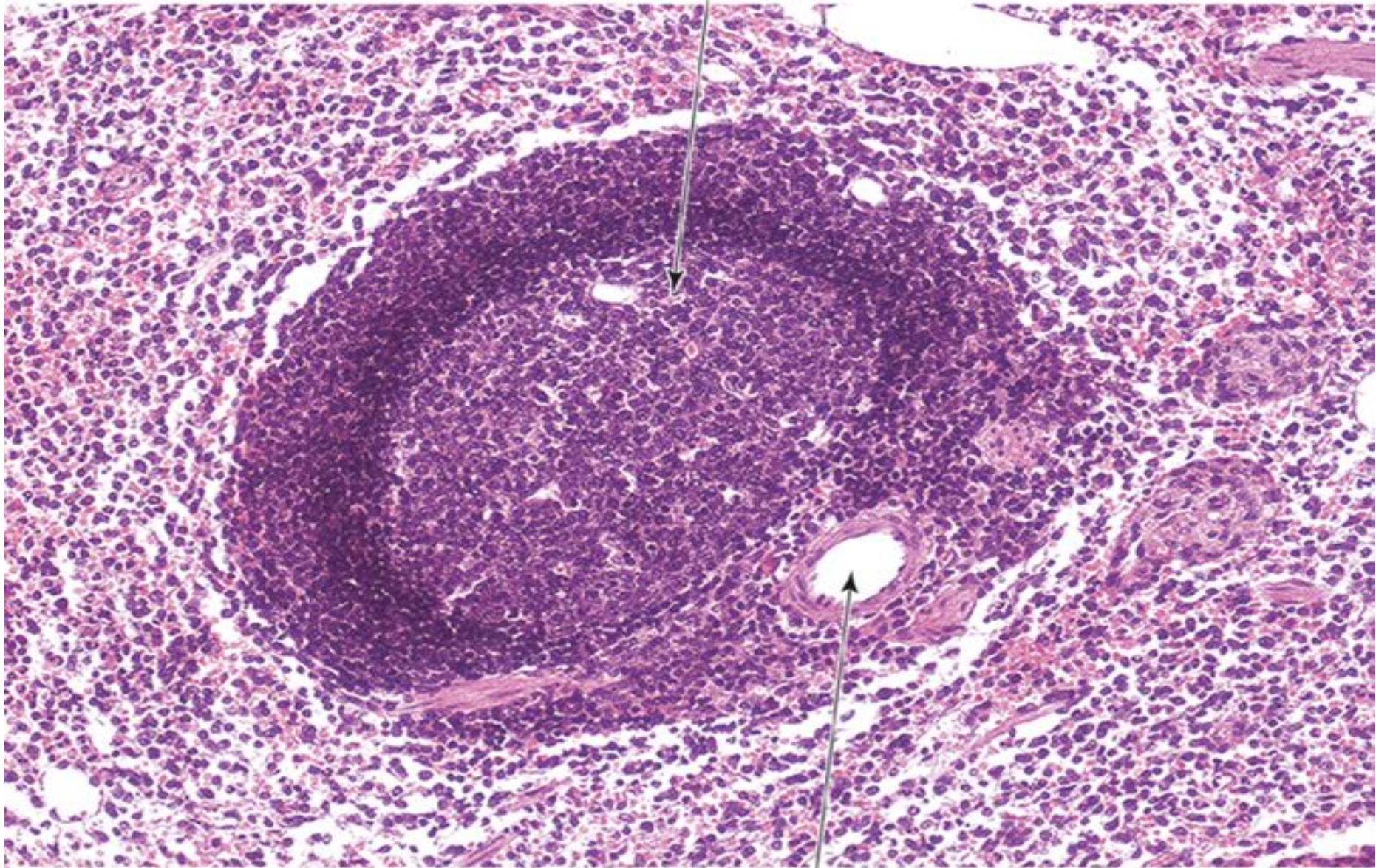

2

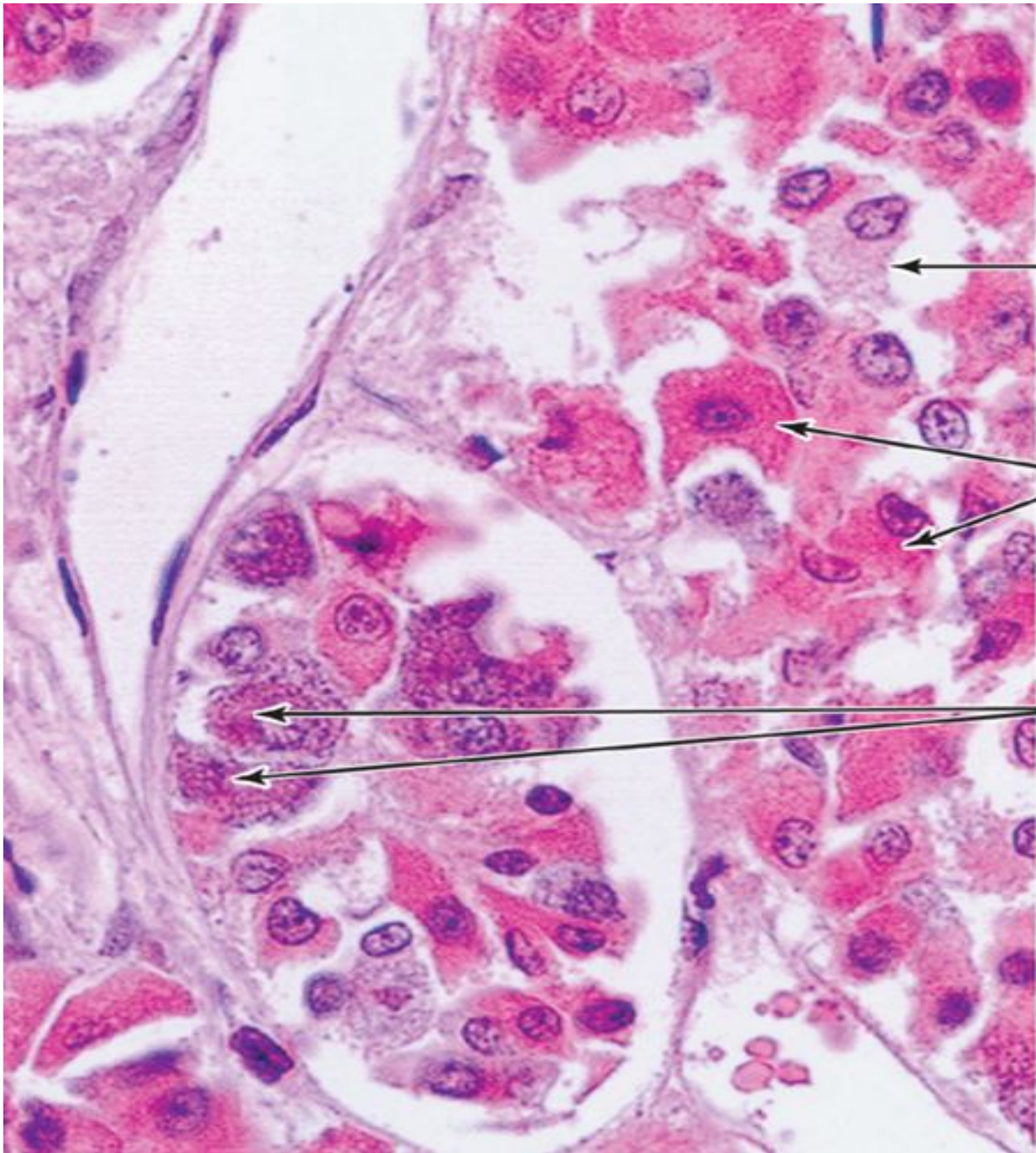

Chromophobe

Acidophils

Basophils

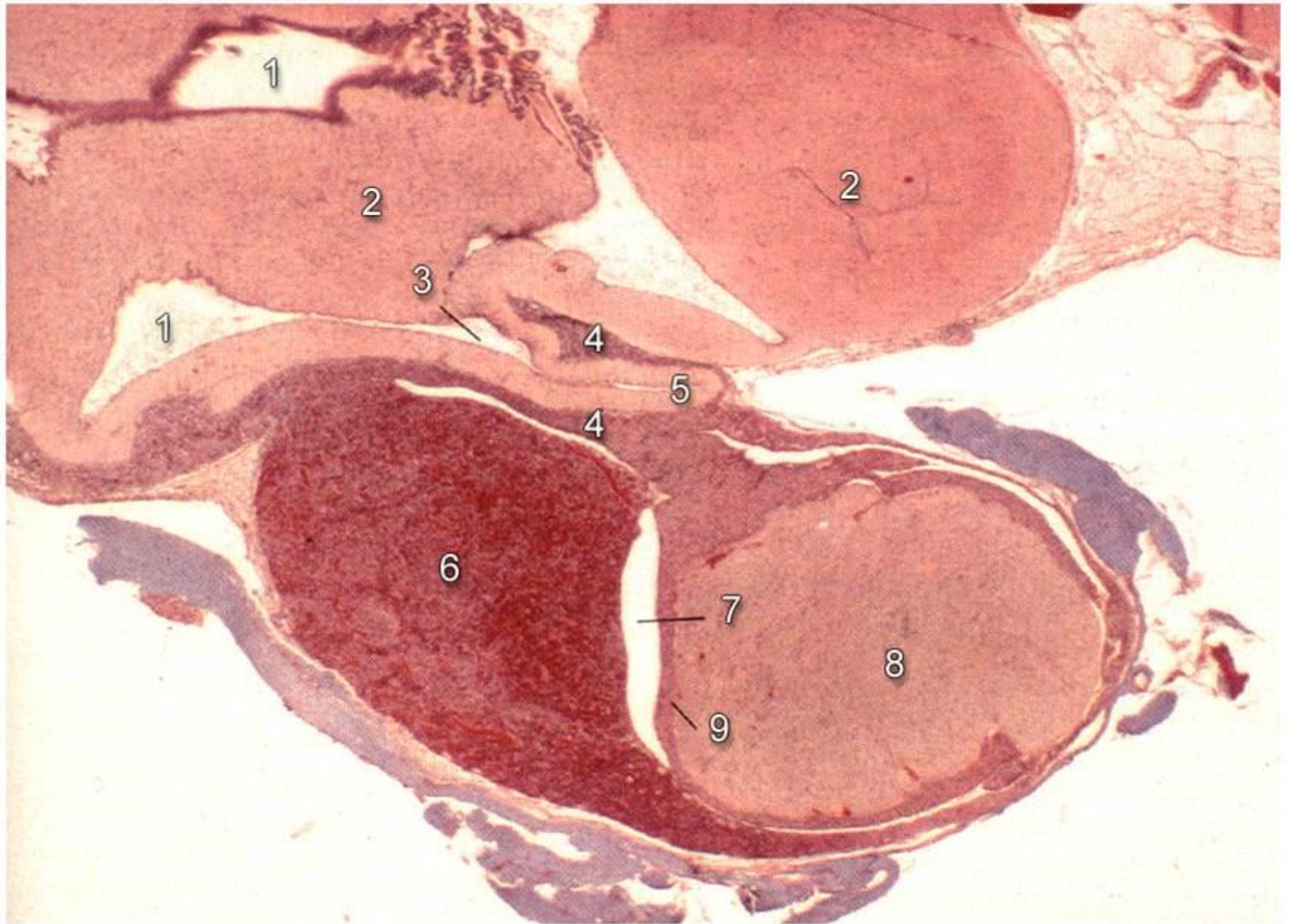

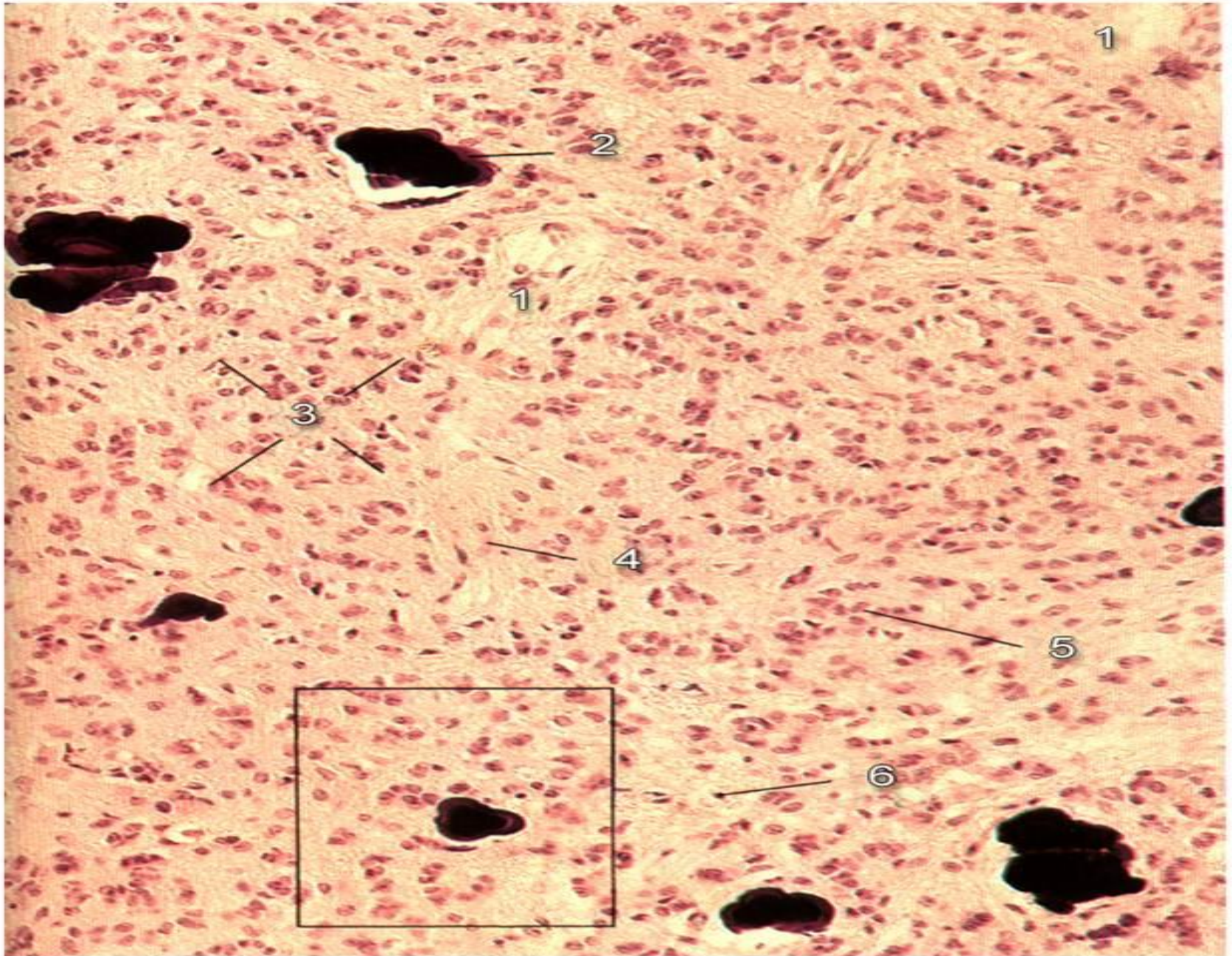

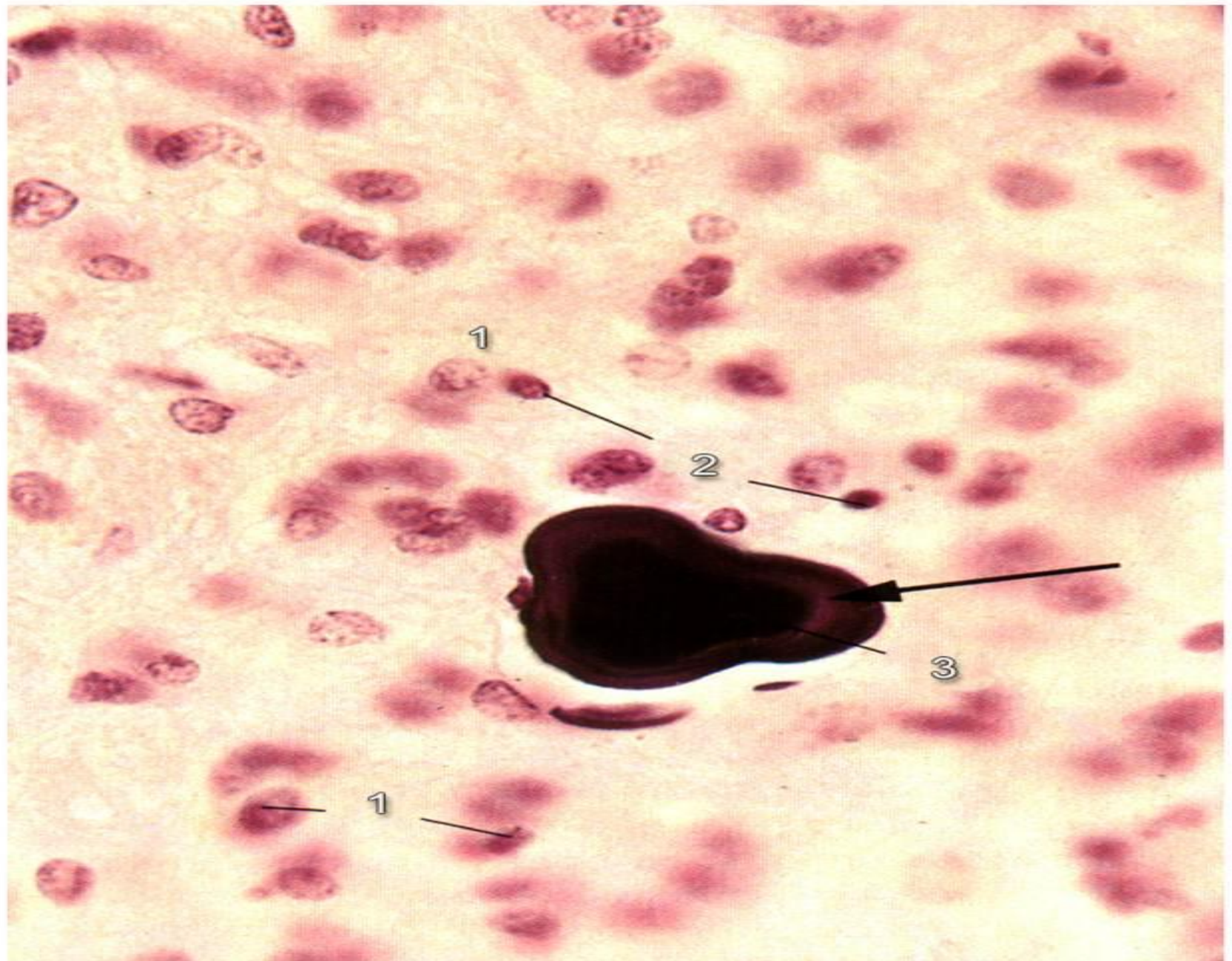

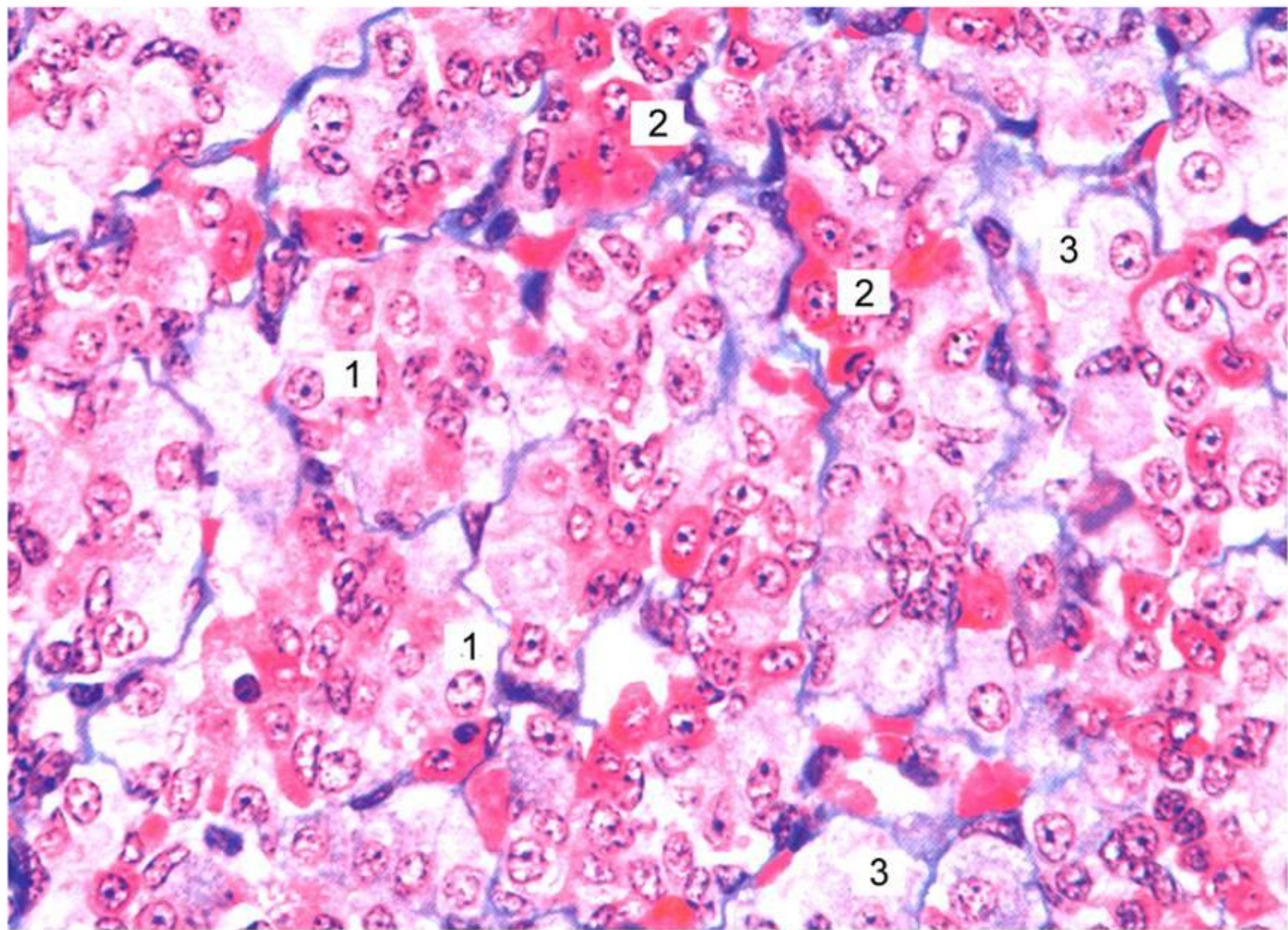

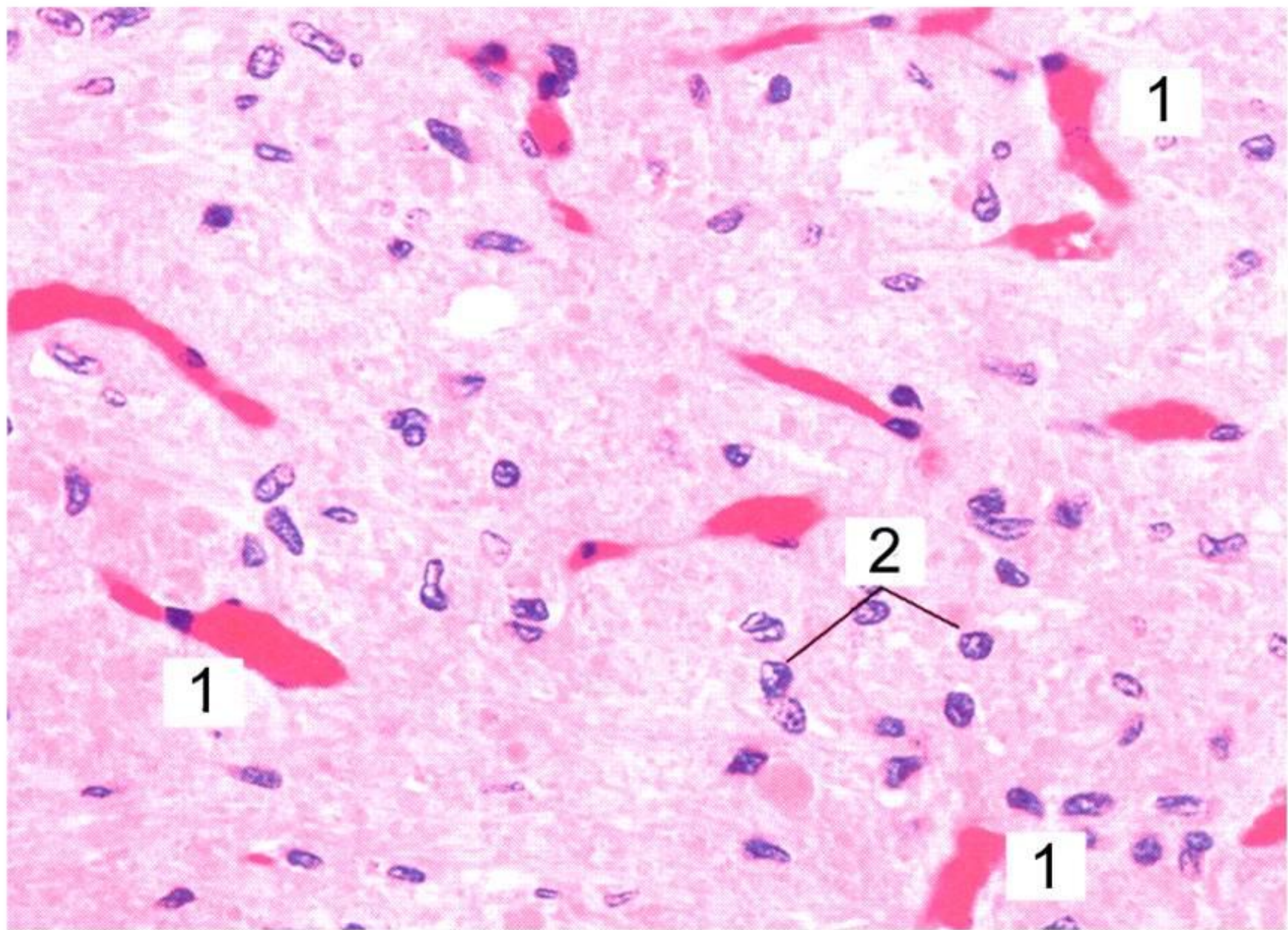

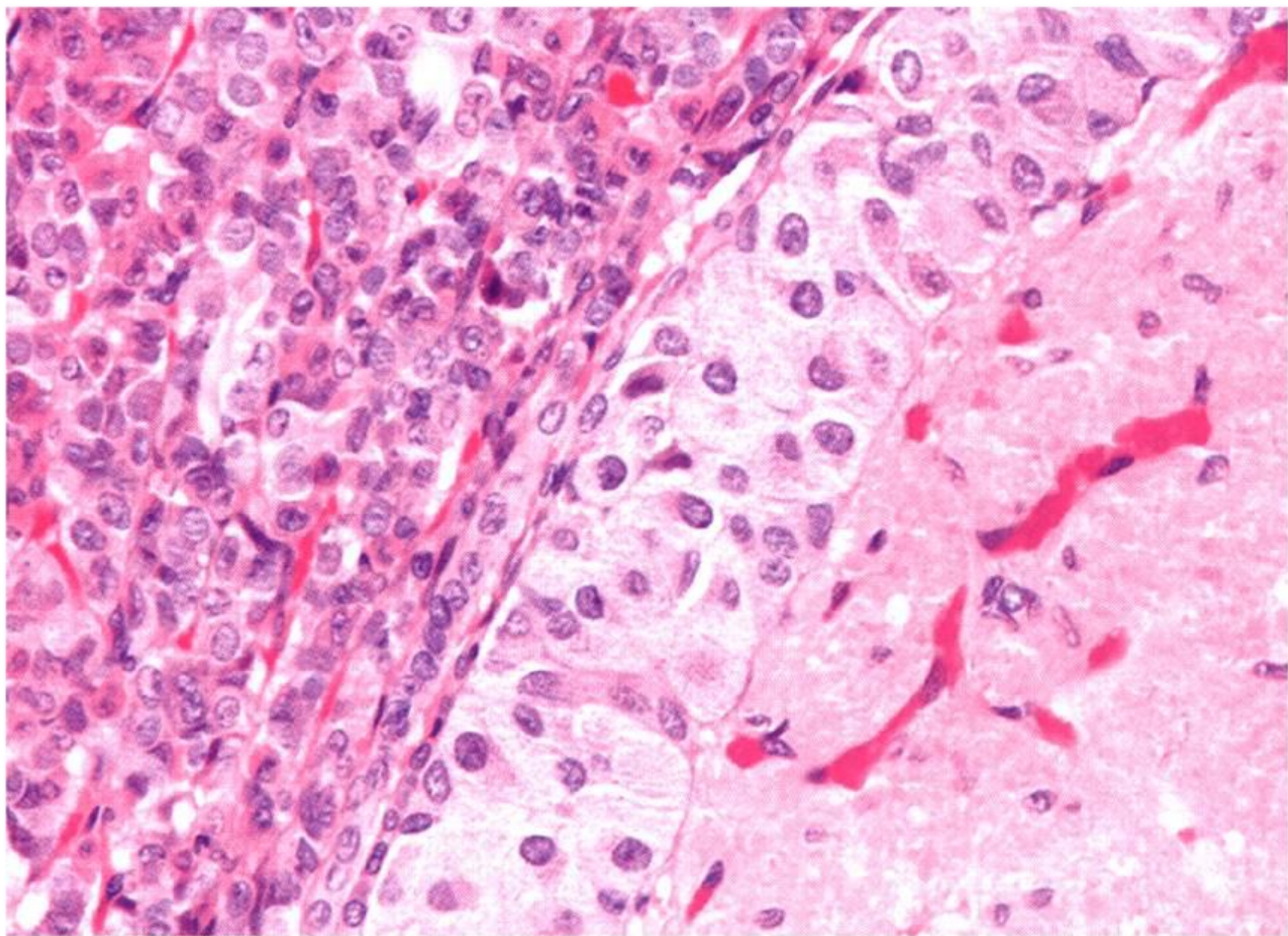

Golgi complex

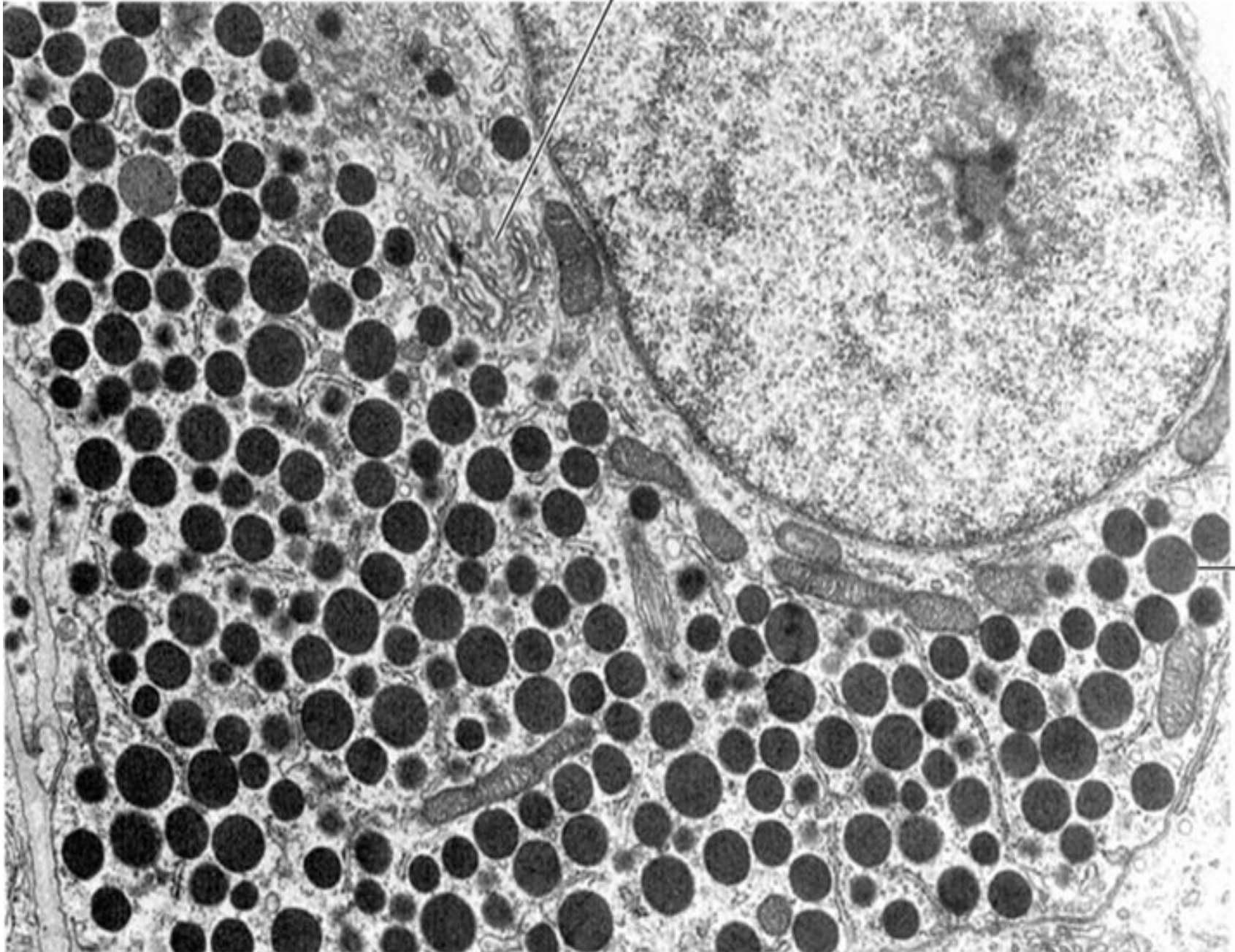

Secretory granules

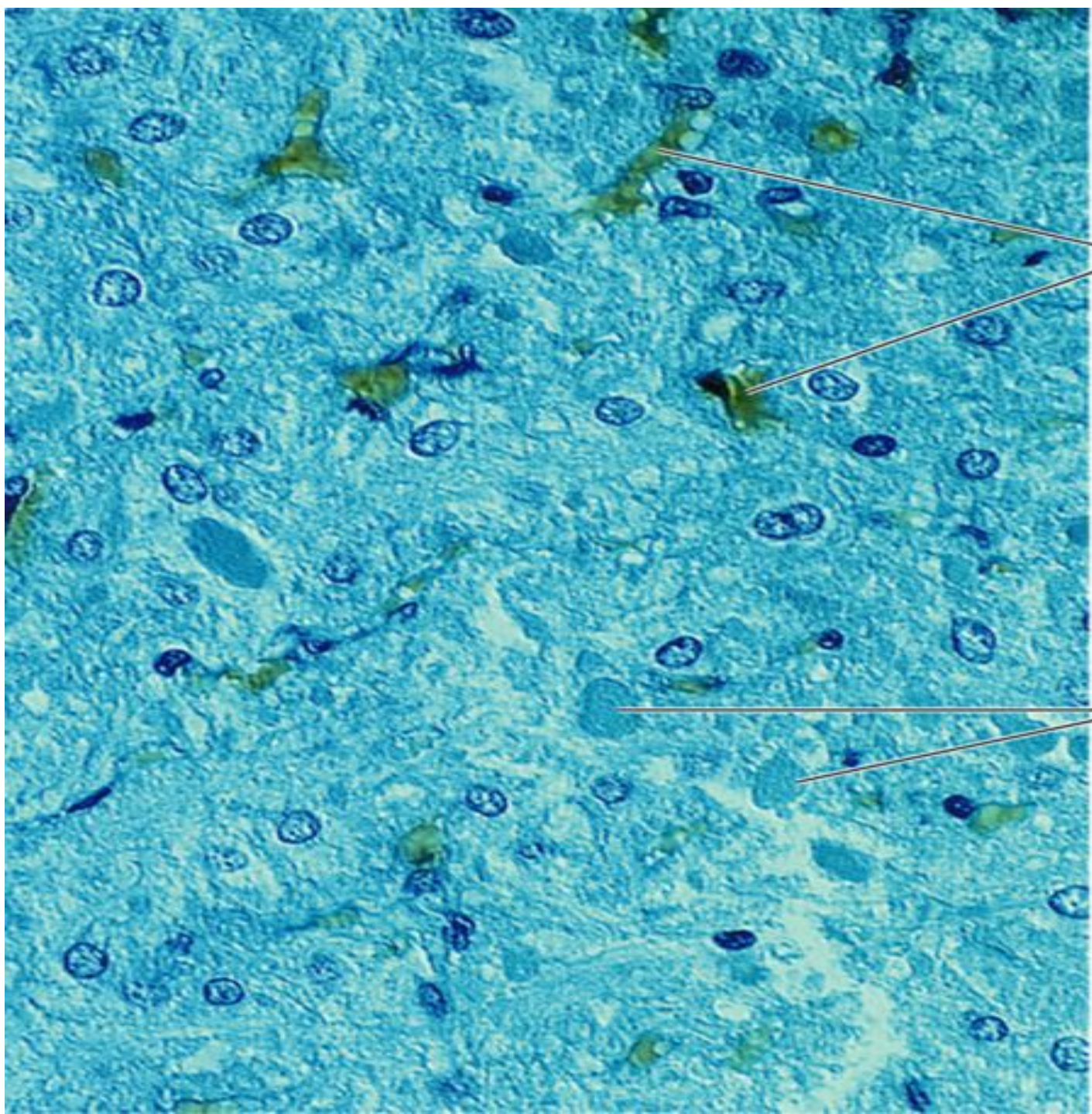

Blood capillaries

Herring bodies

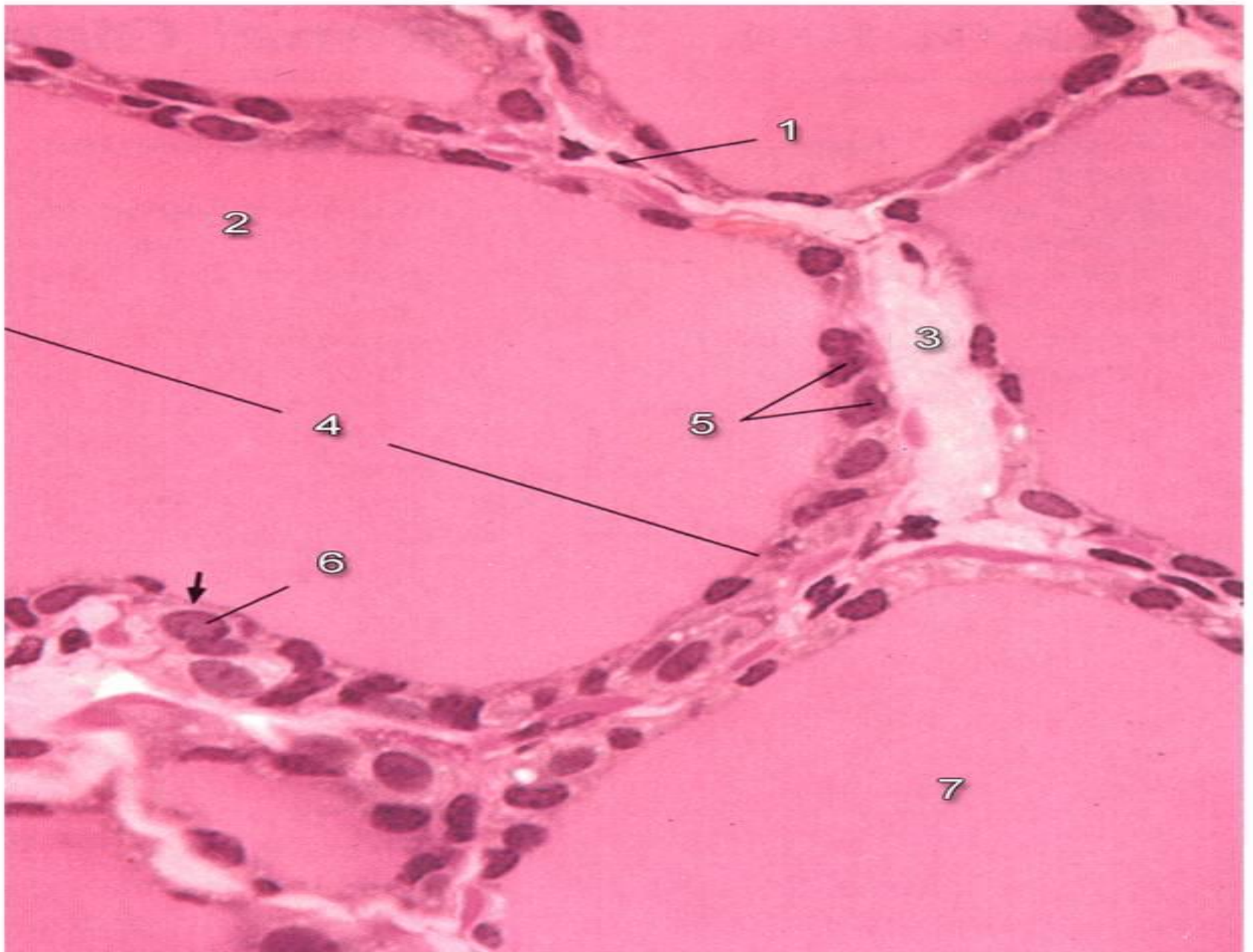

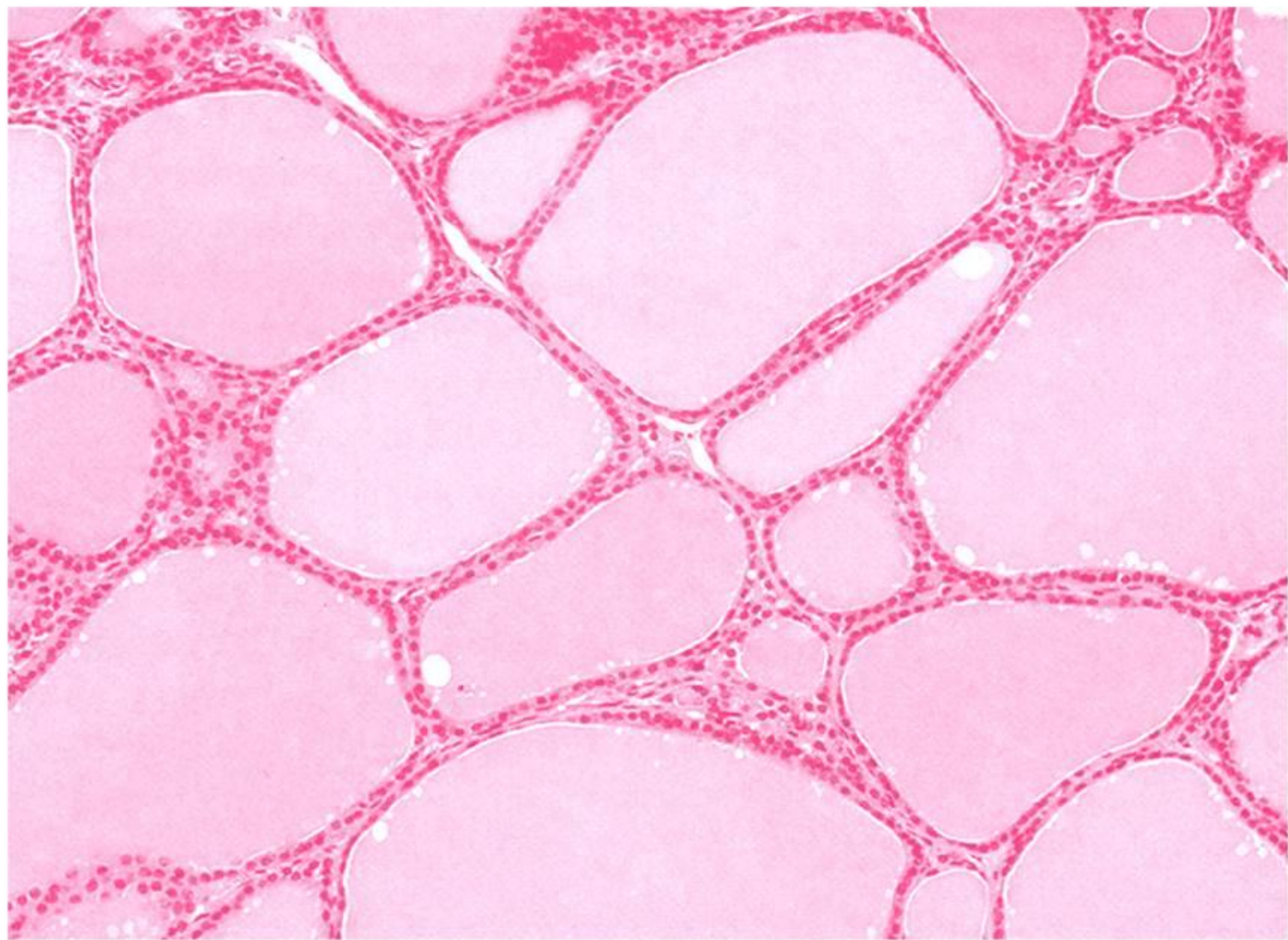

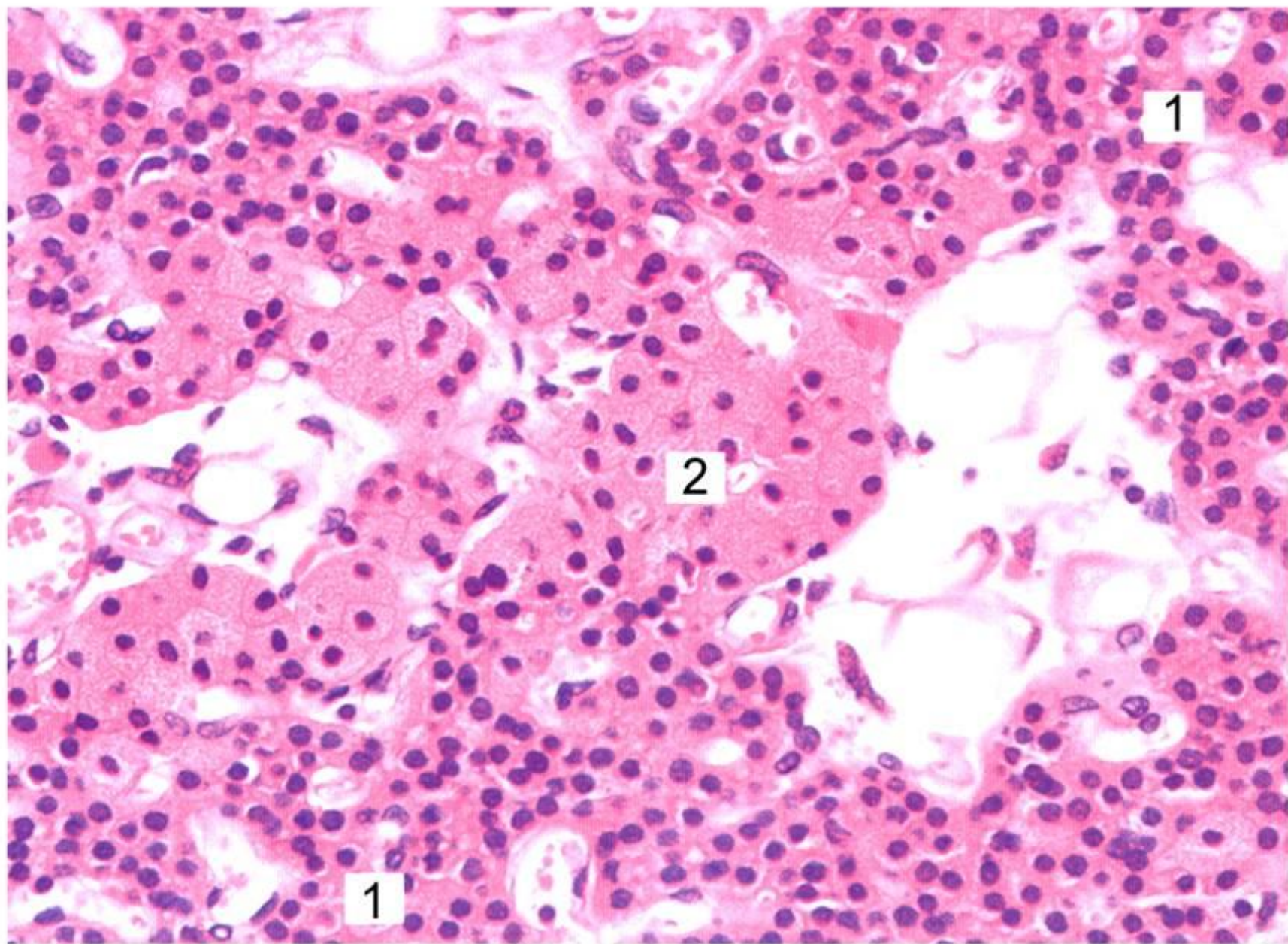

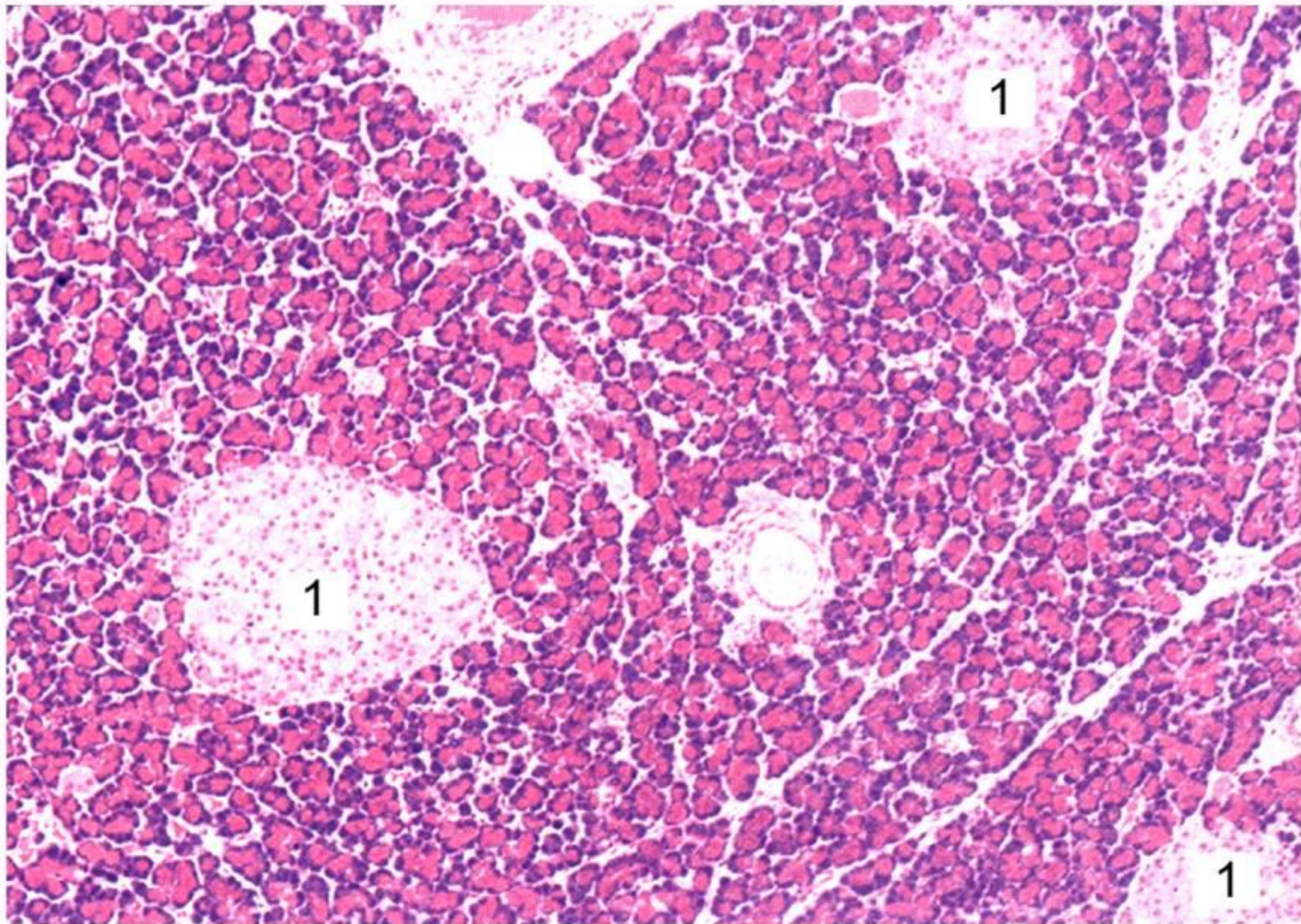

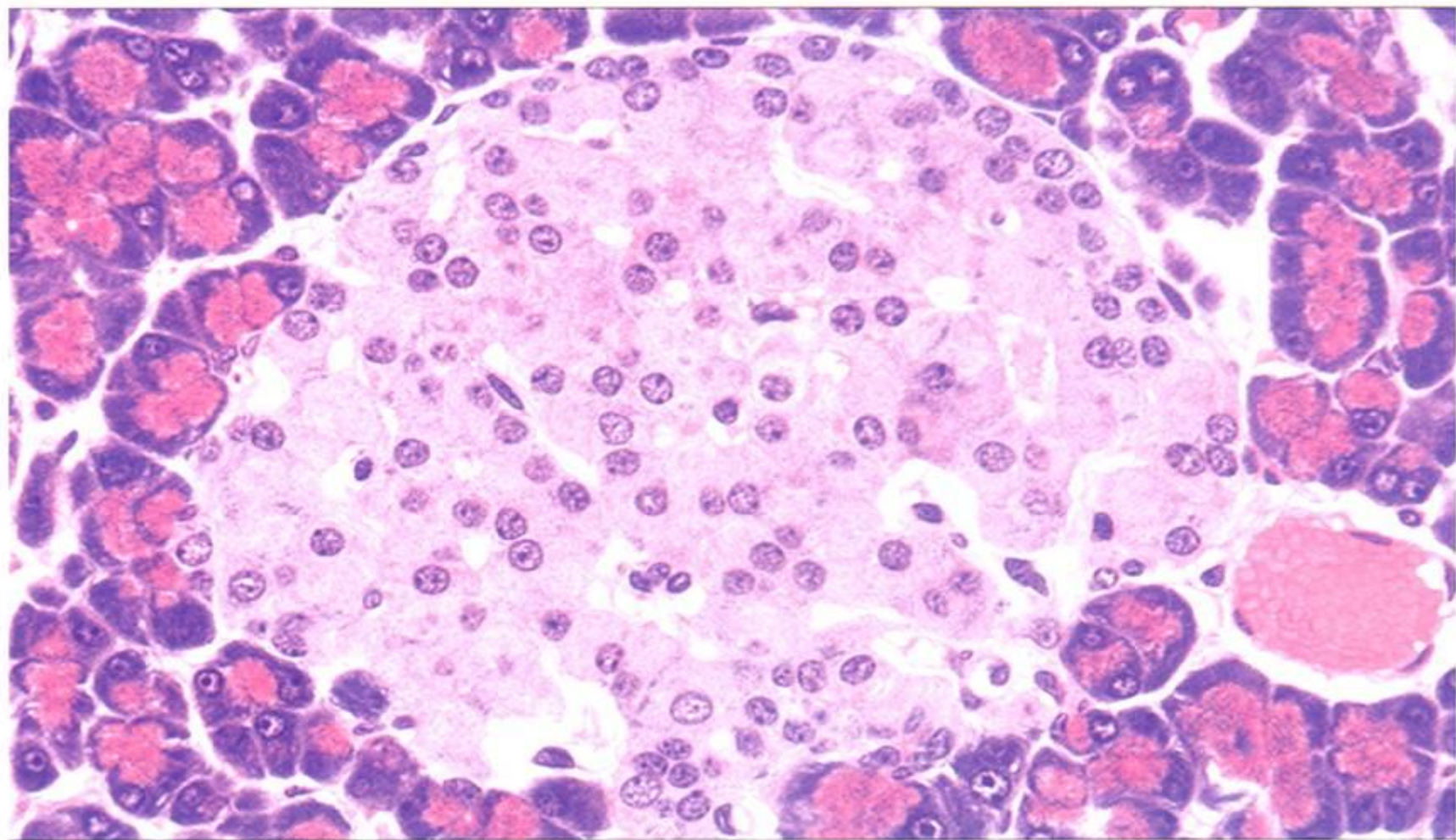

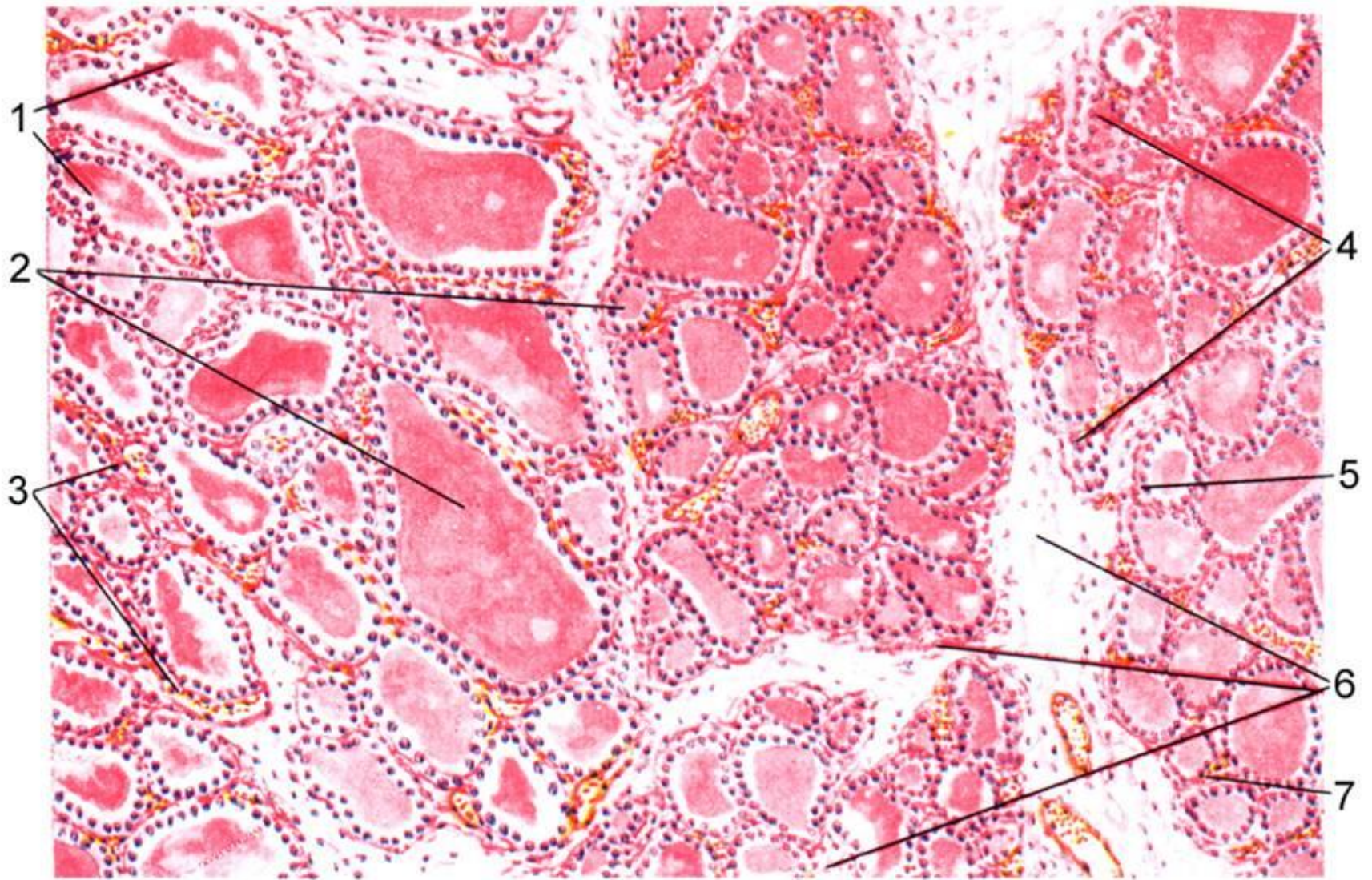

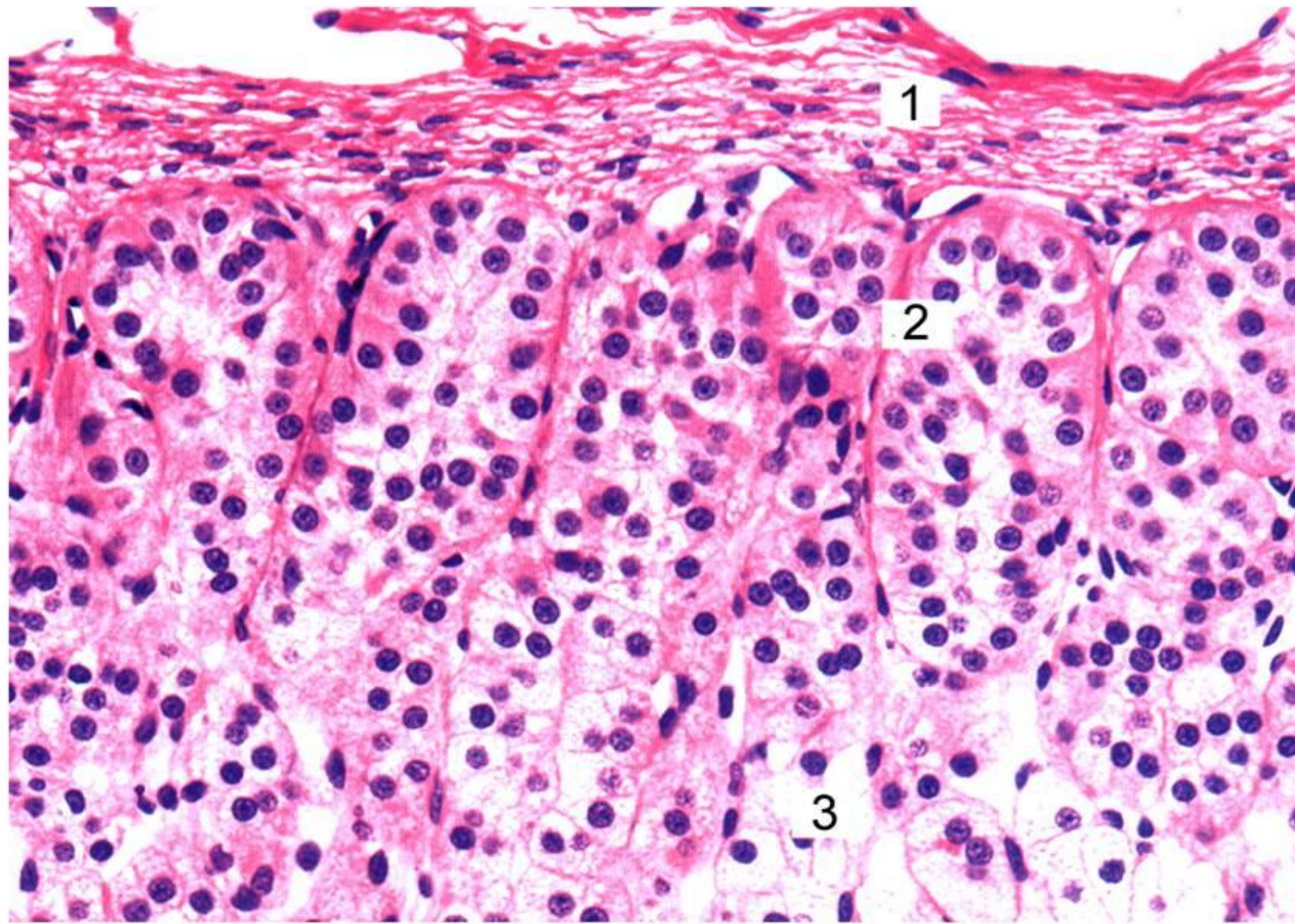

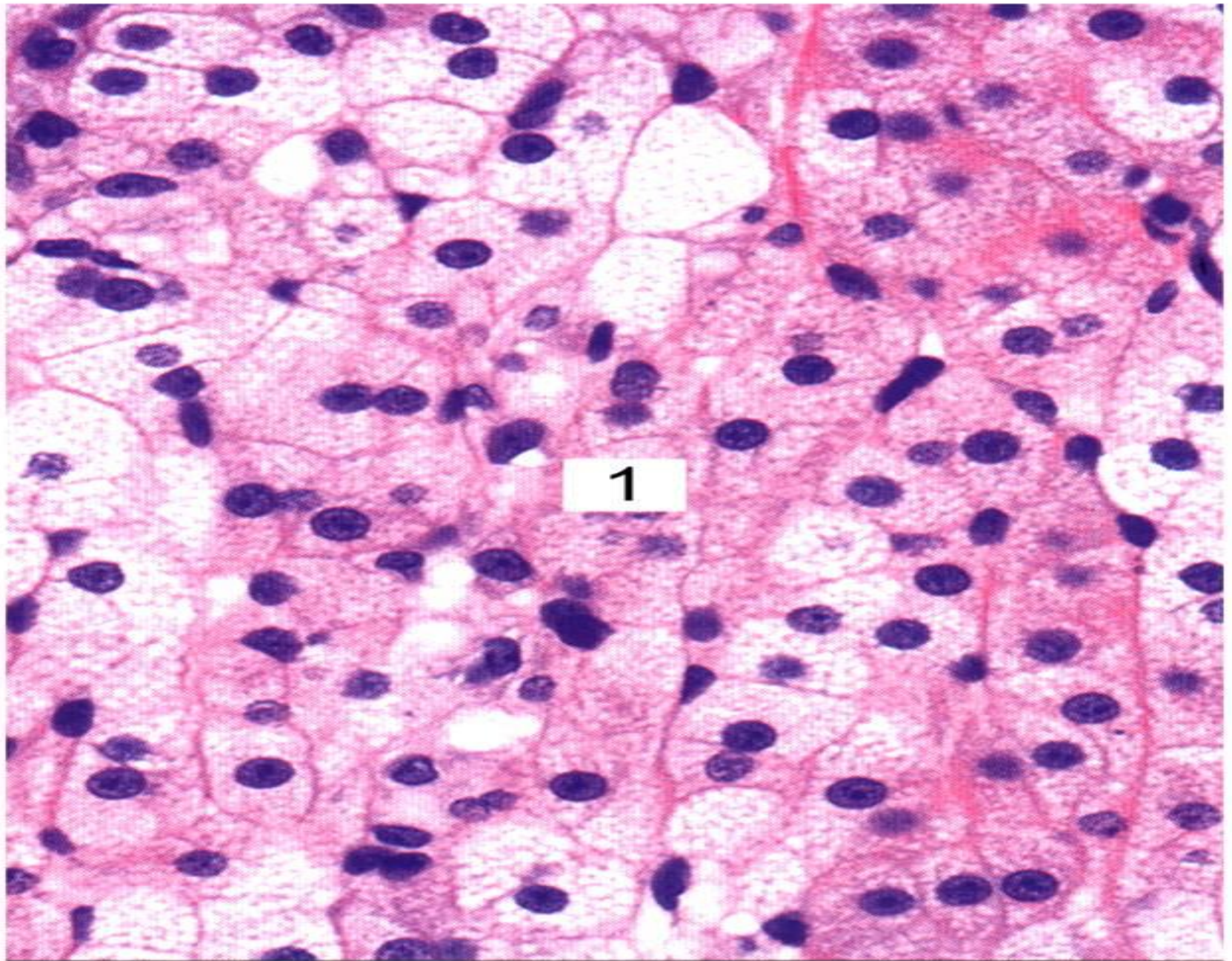

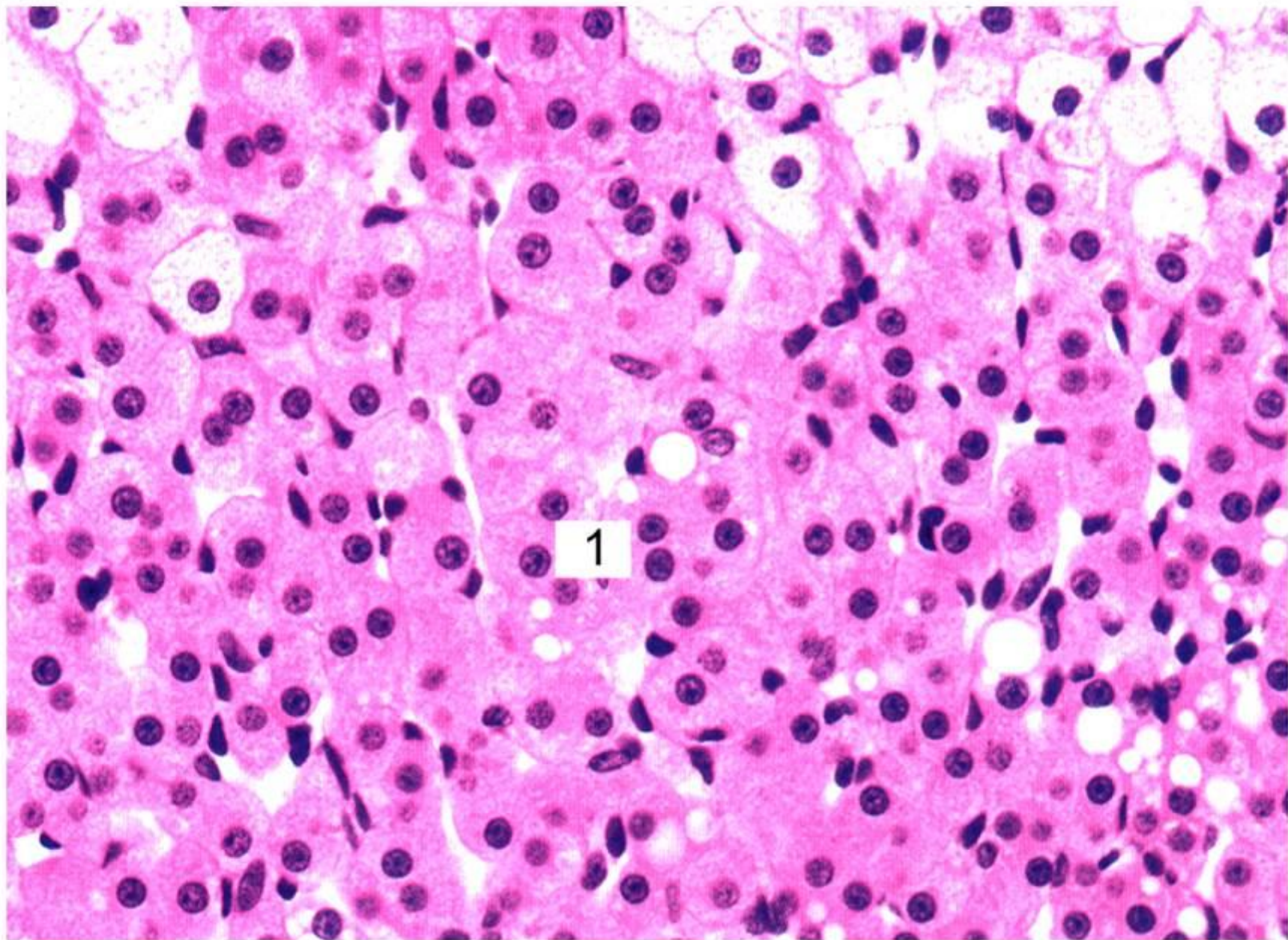

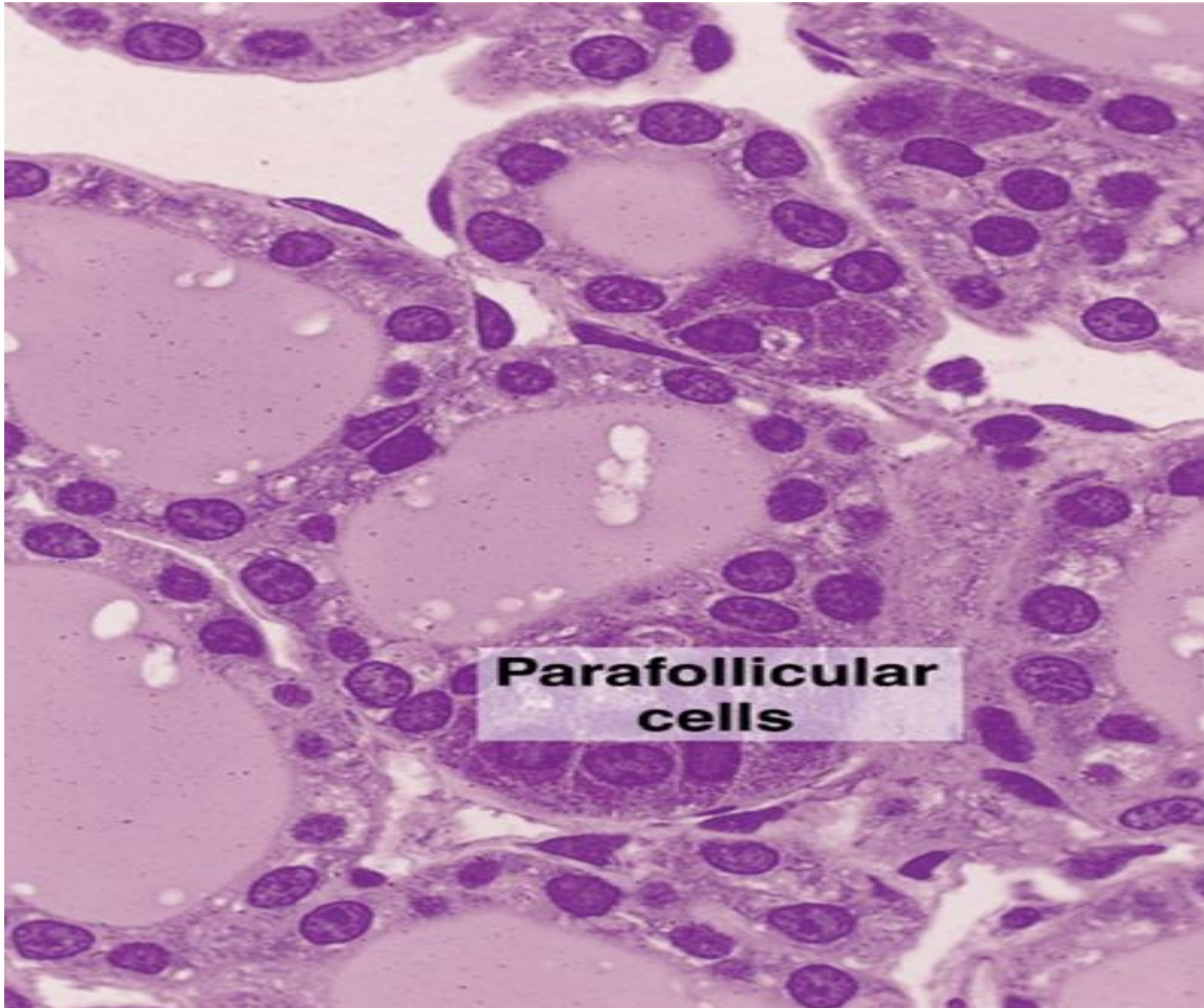

**Parafollicular
cells**



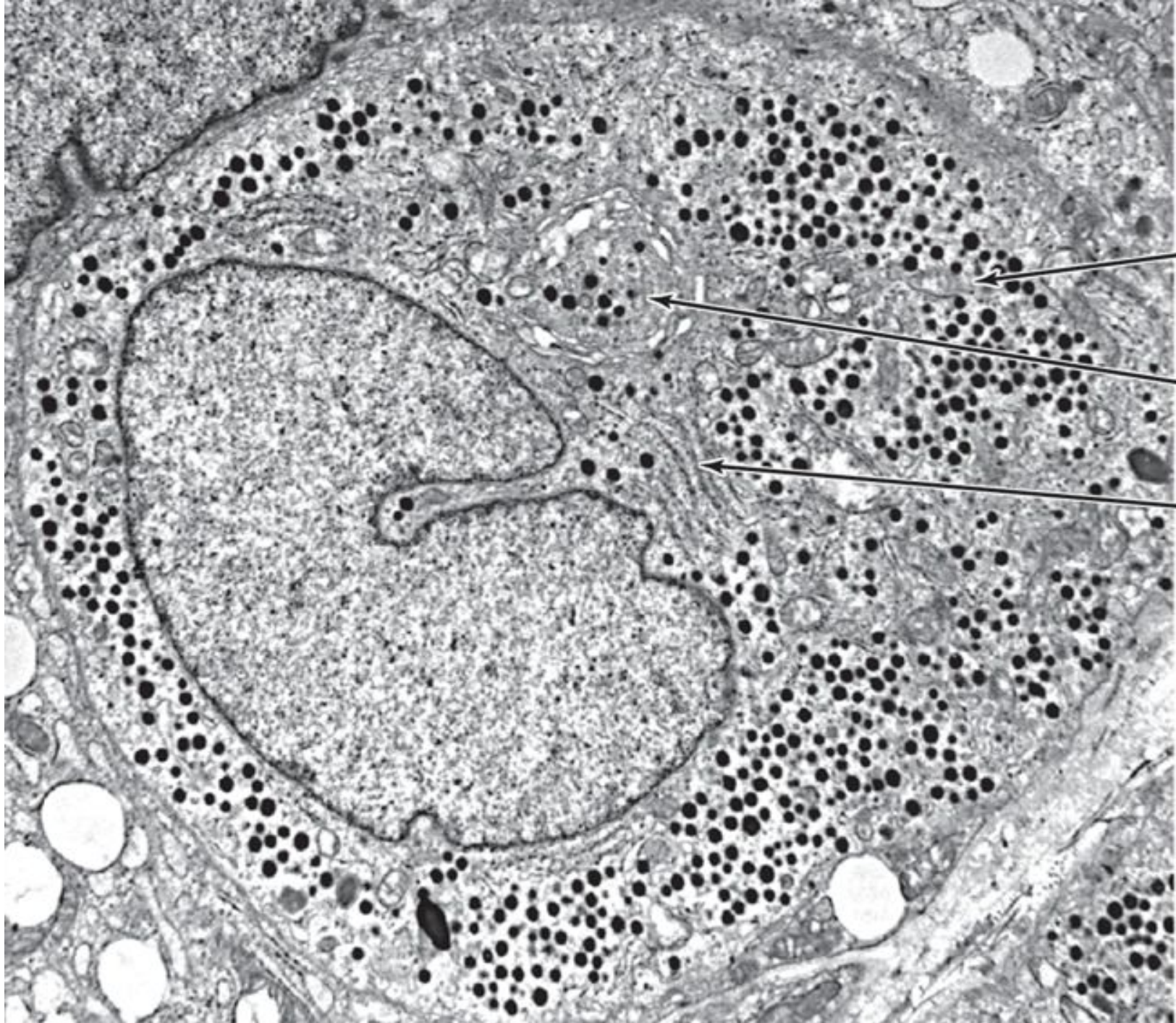

SG

G

RER



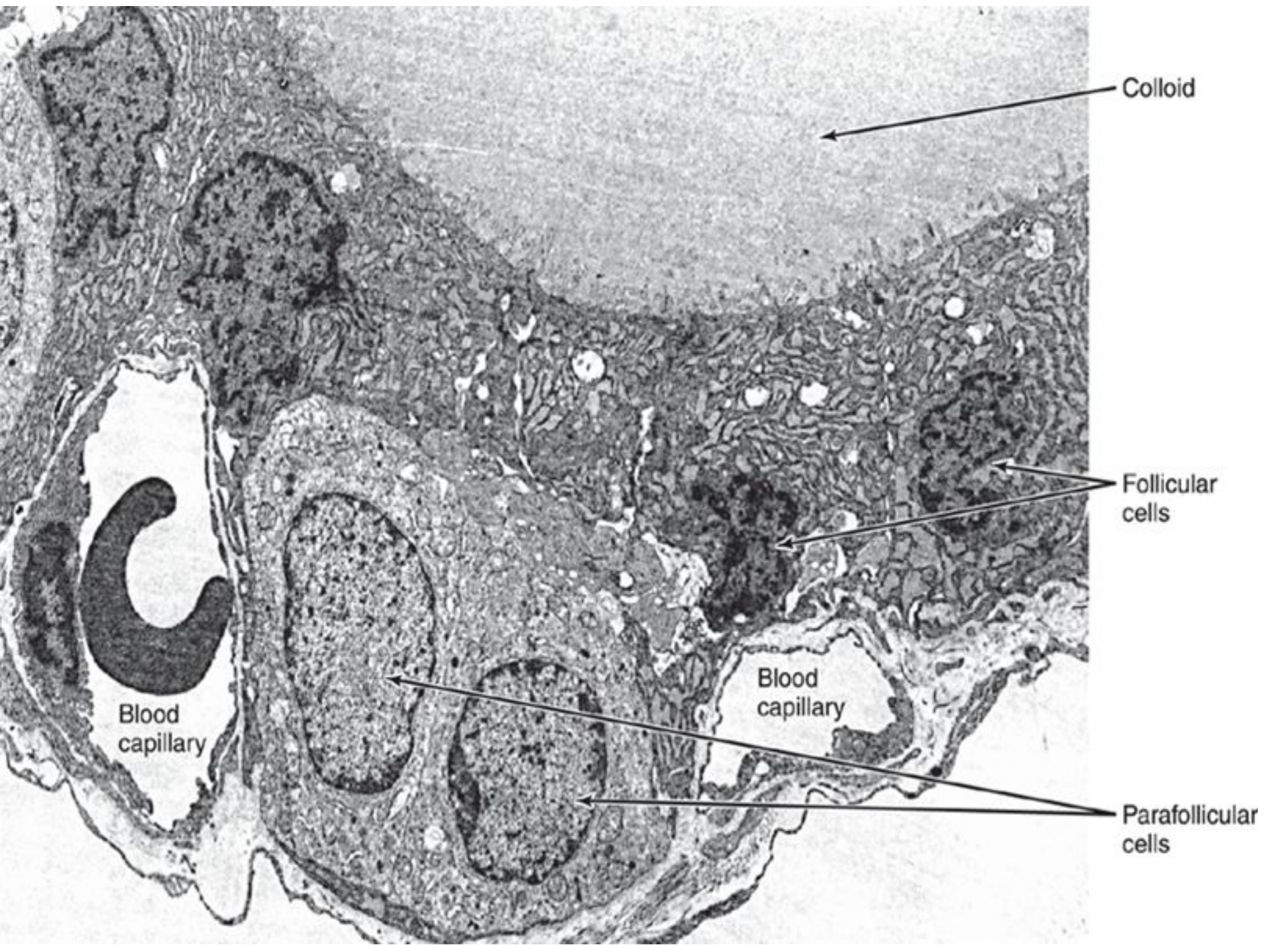

Colloid

Follicular cells

Parafollicular cells

Blood capillary

Blood capillary