# Кости черепа

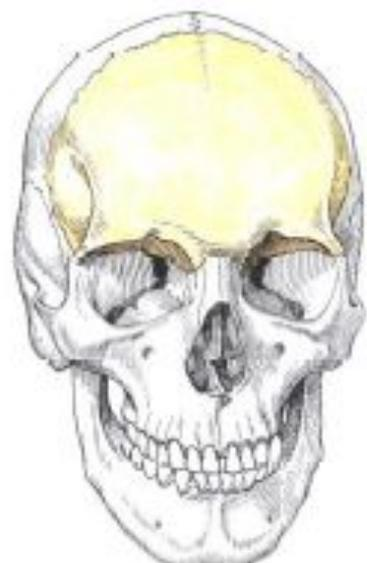

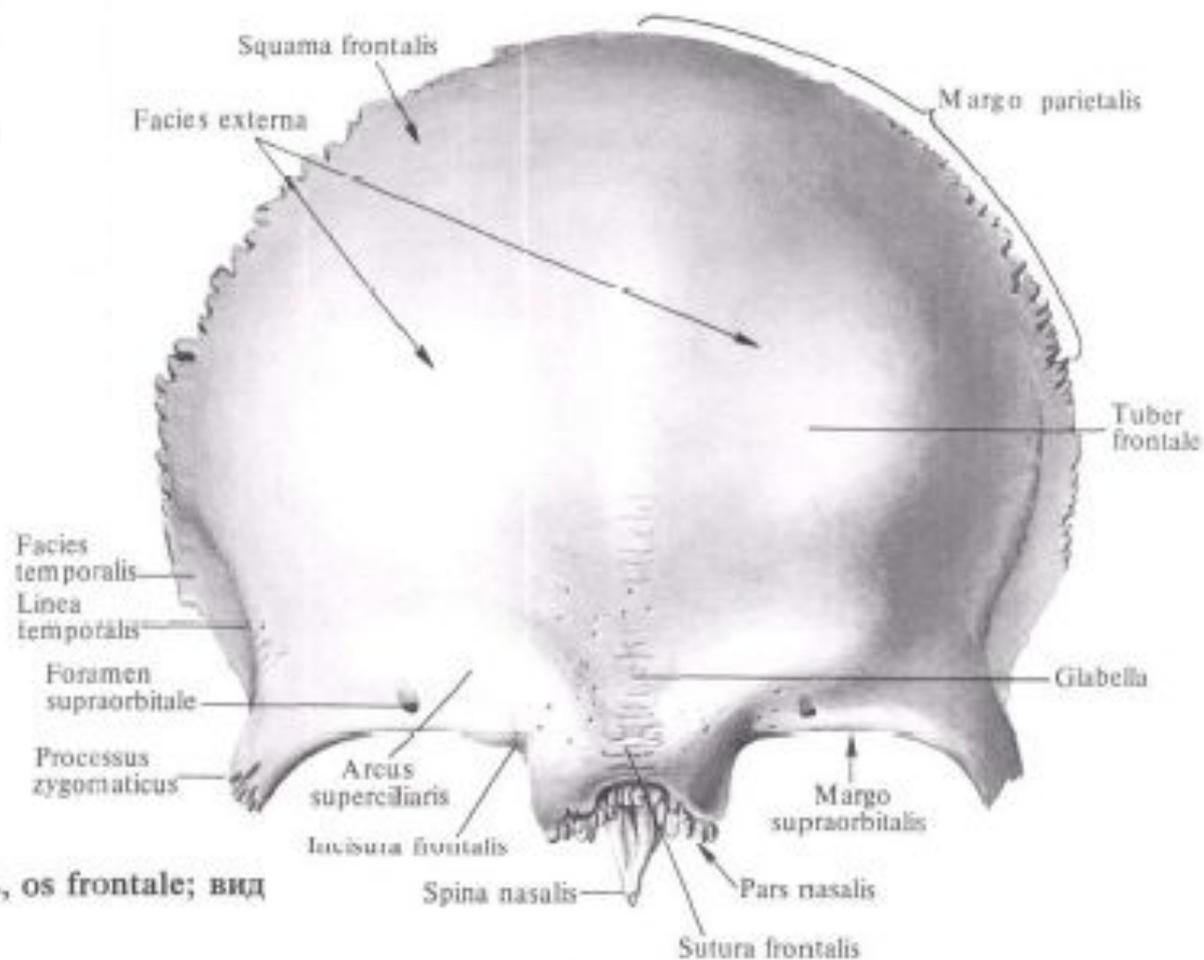

59. Лобная кость, os frontale; вид снаружи.

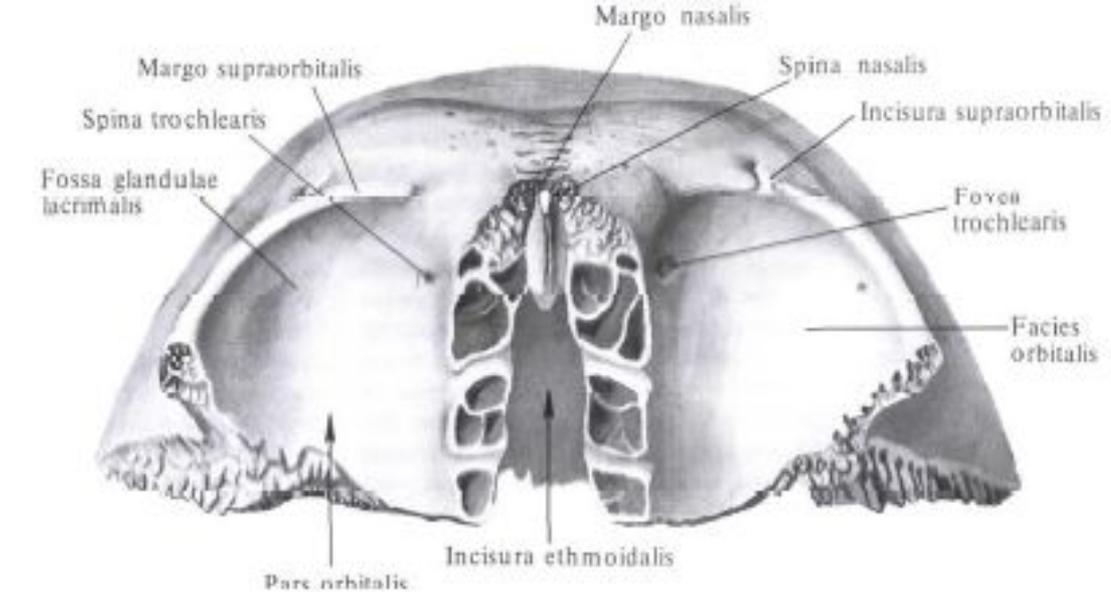

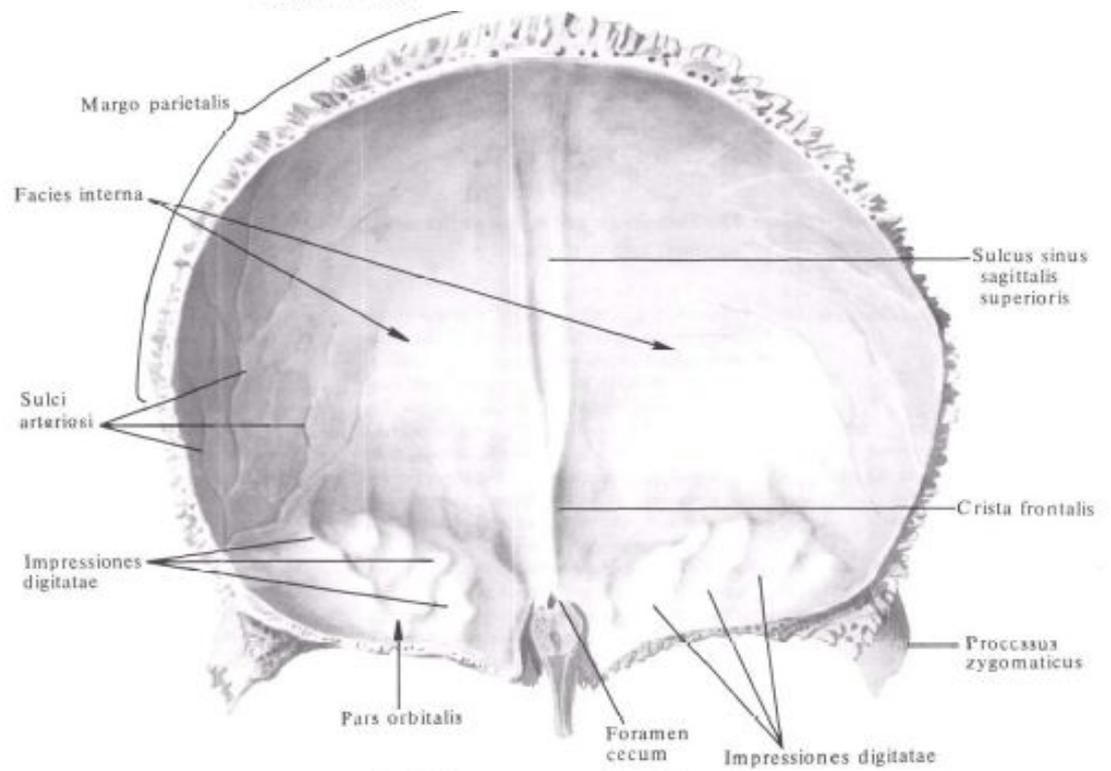

60. Лобная кость, os frontale; вид изнутри.

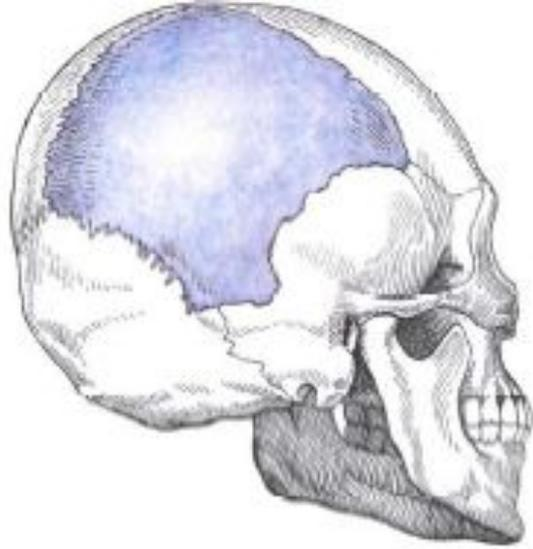

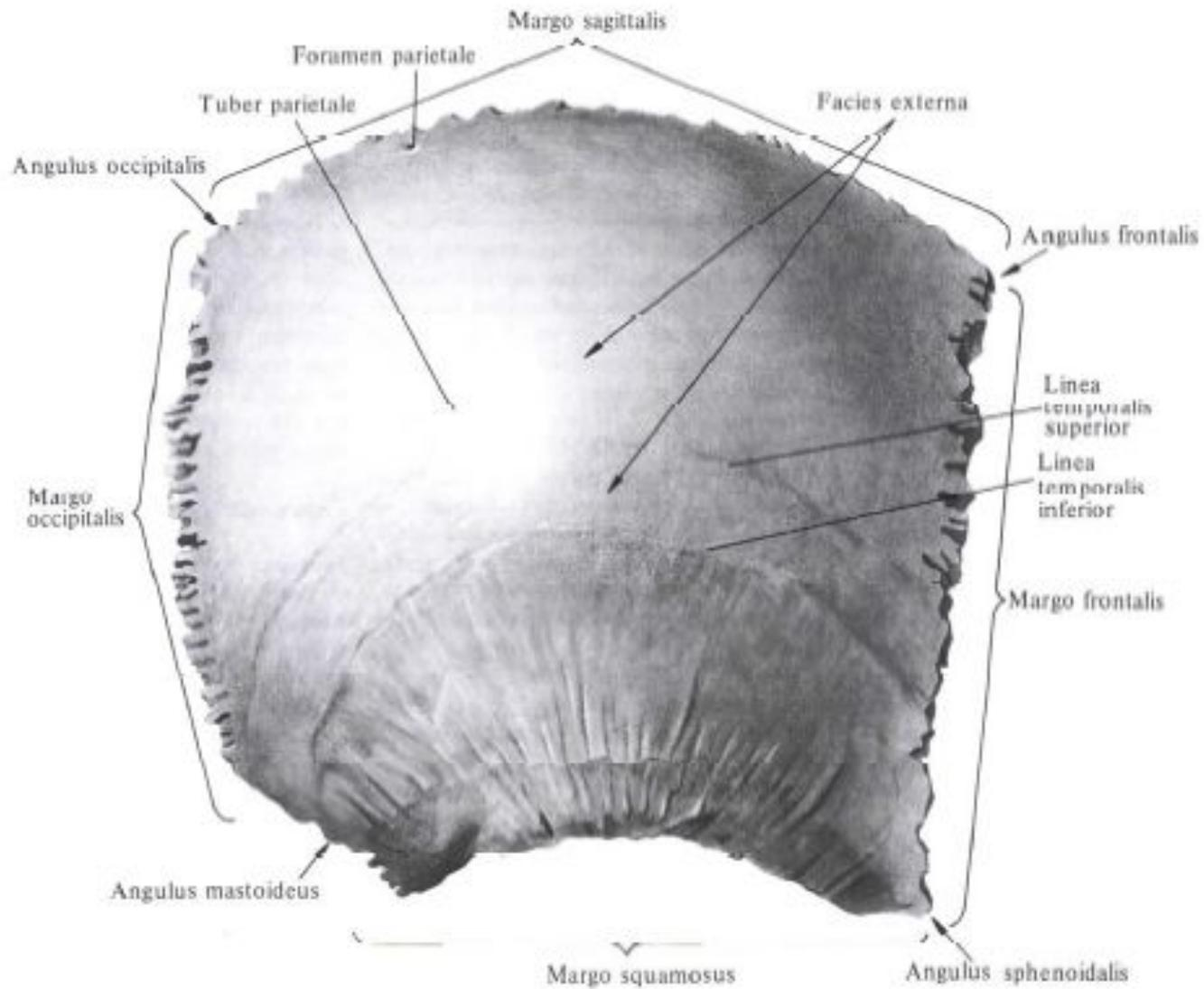

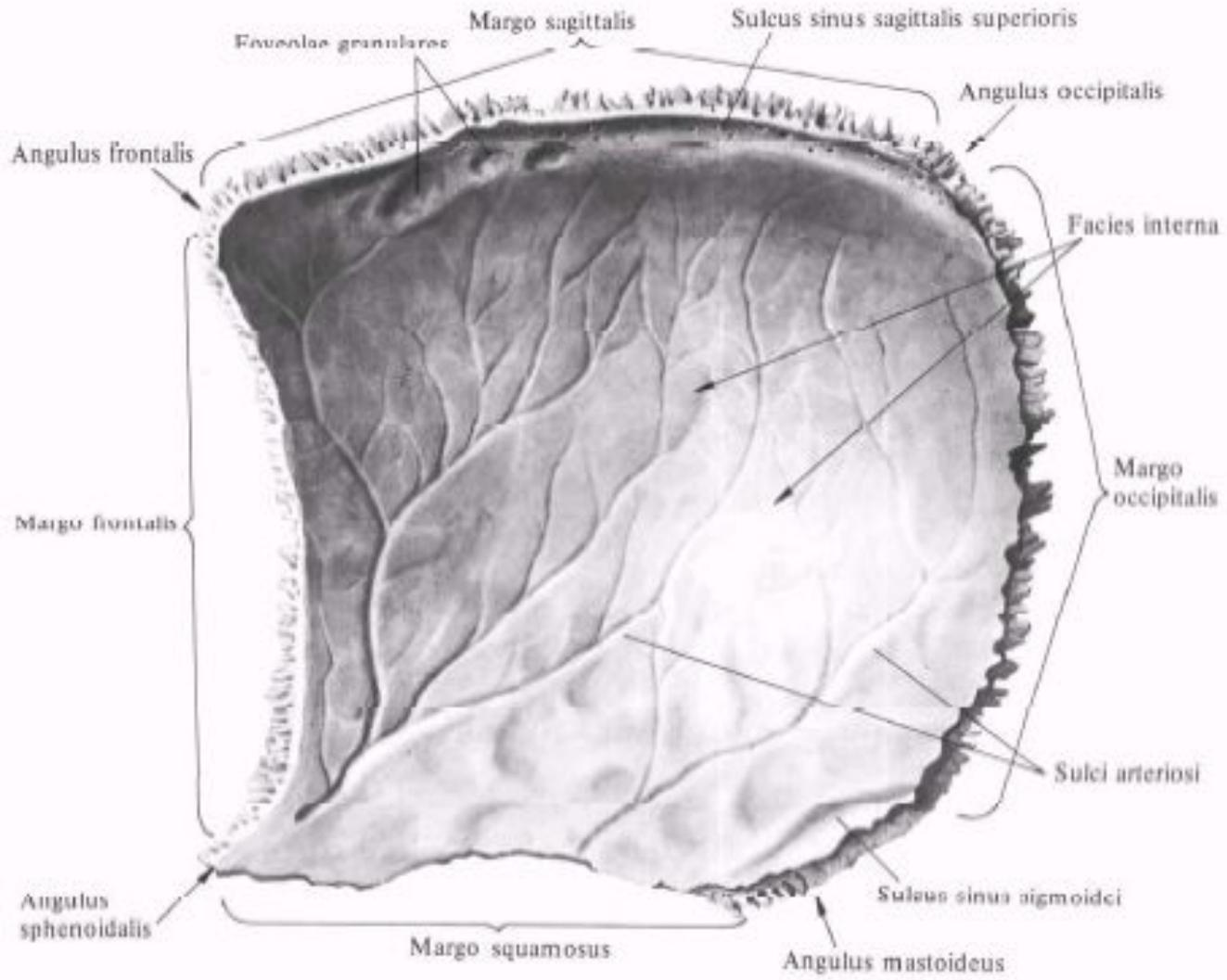

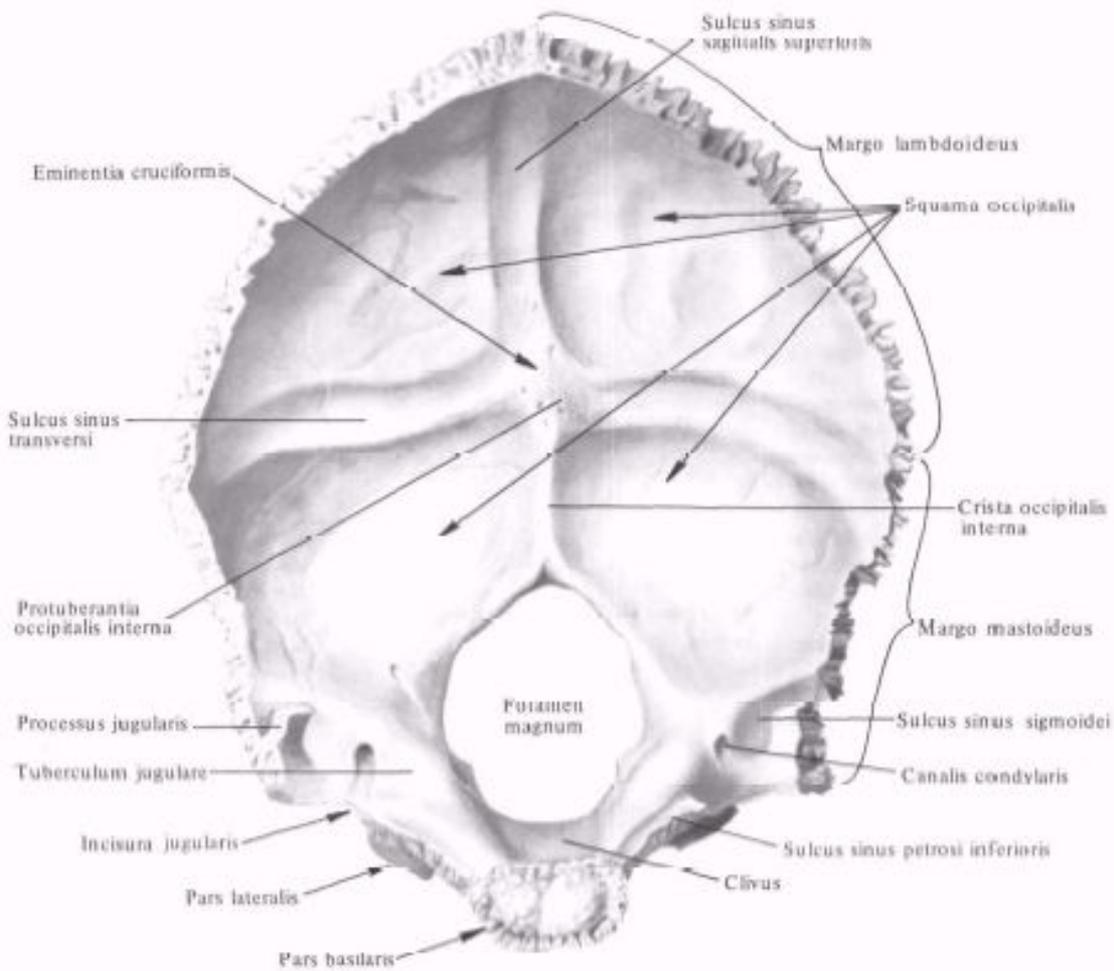

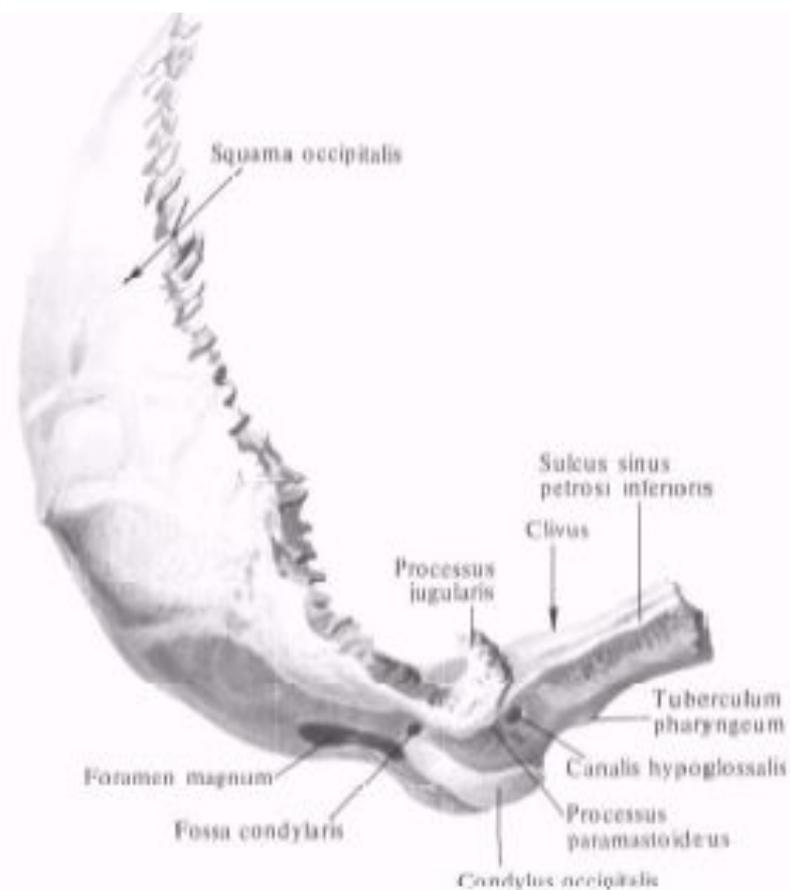

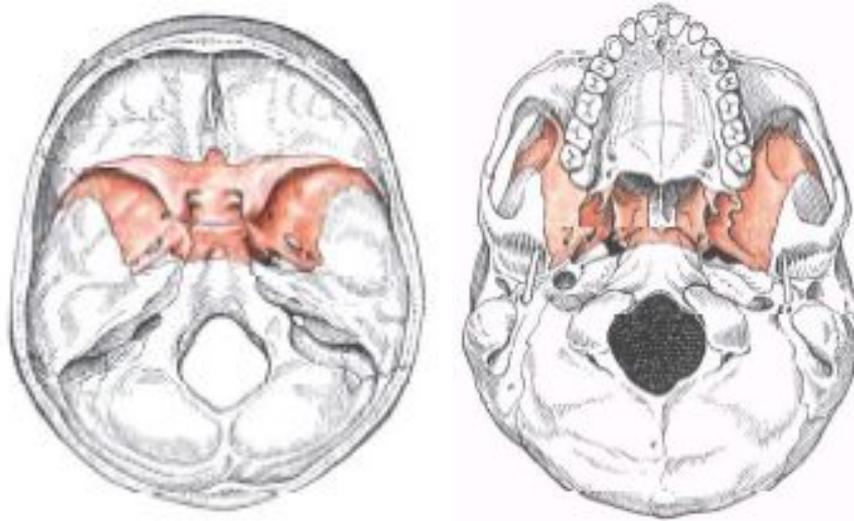

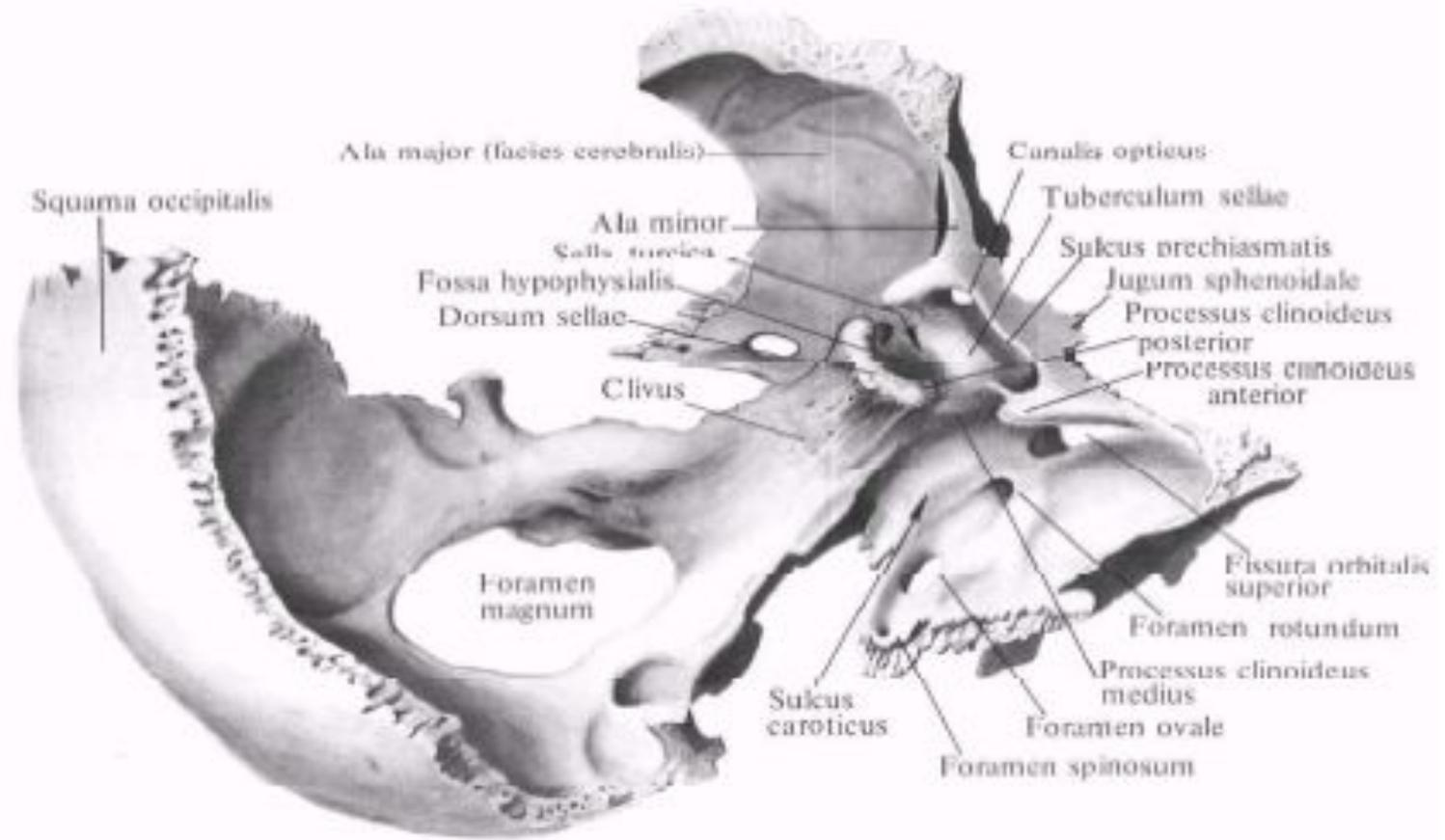

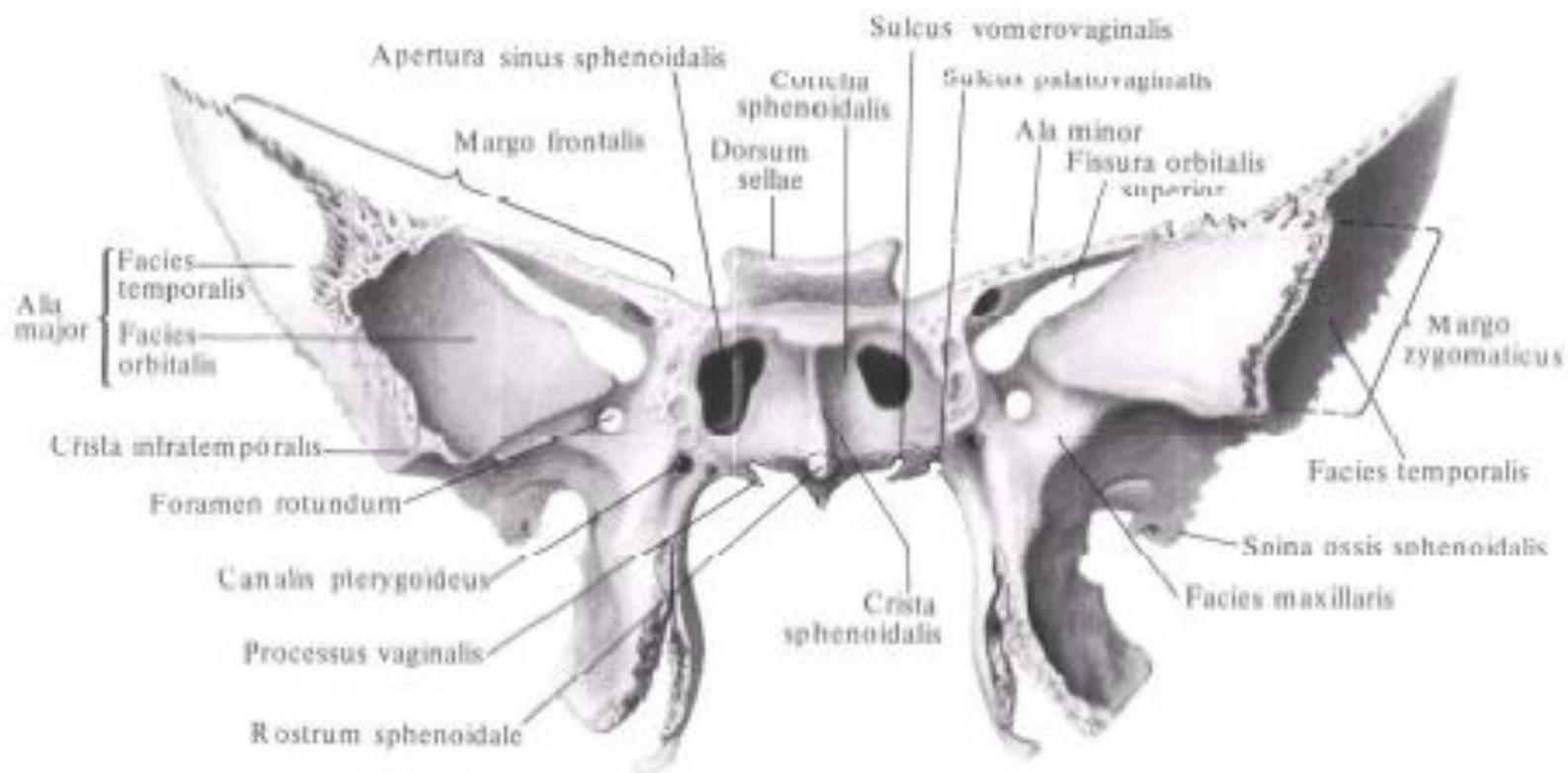

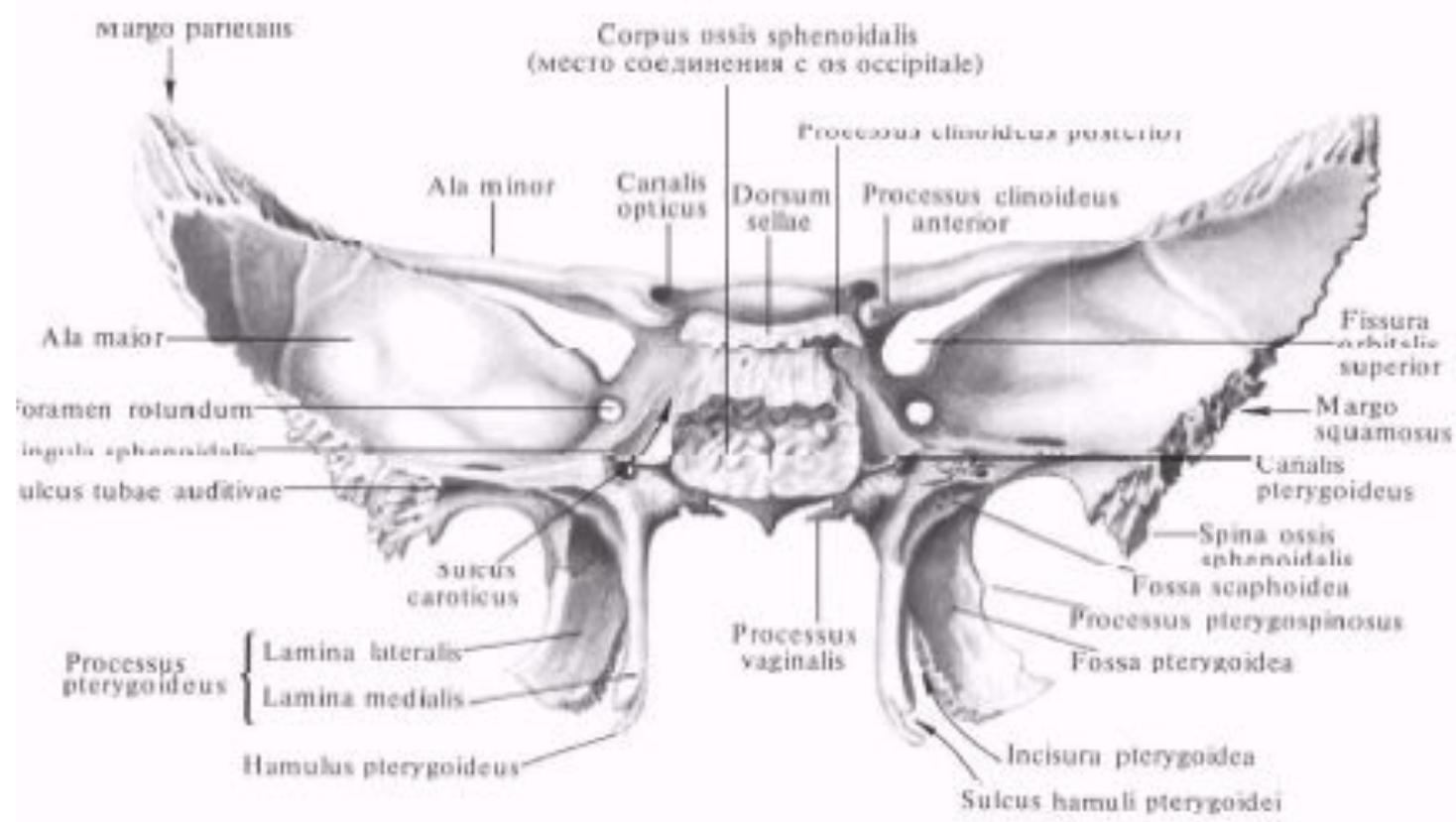

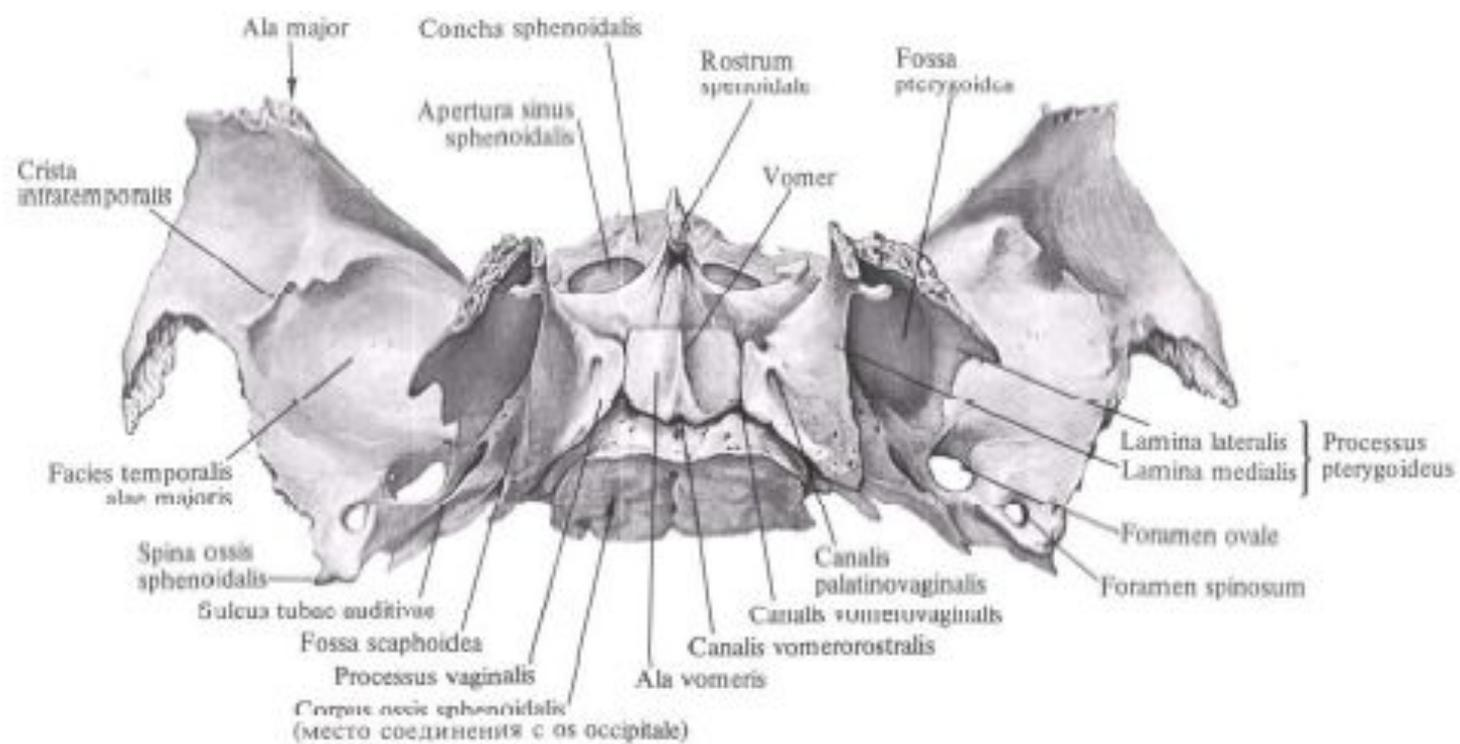

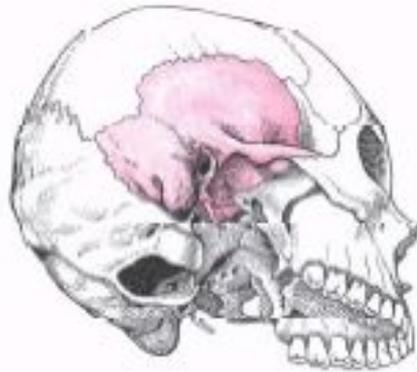

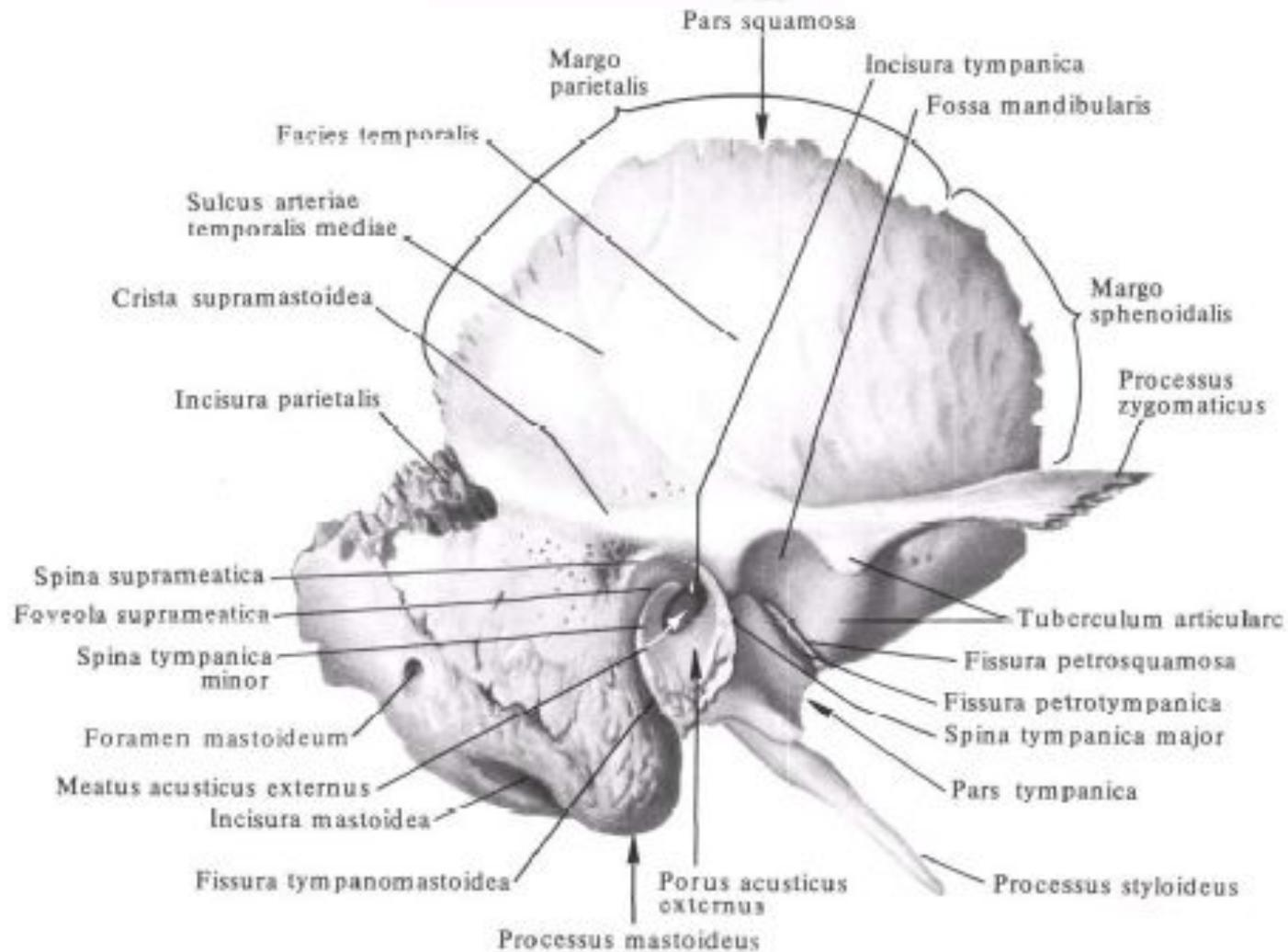

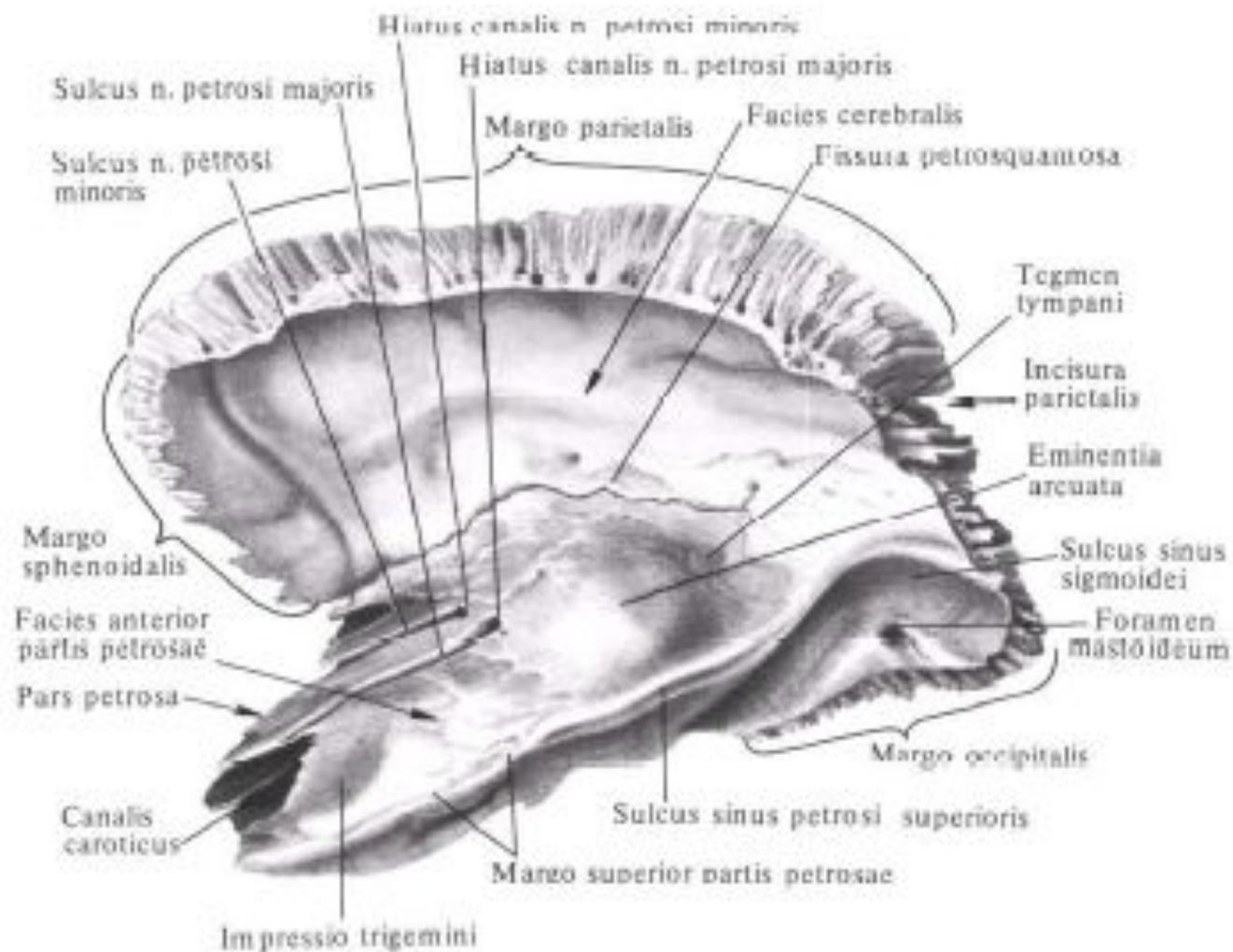

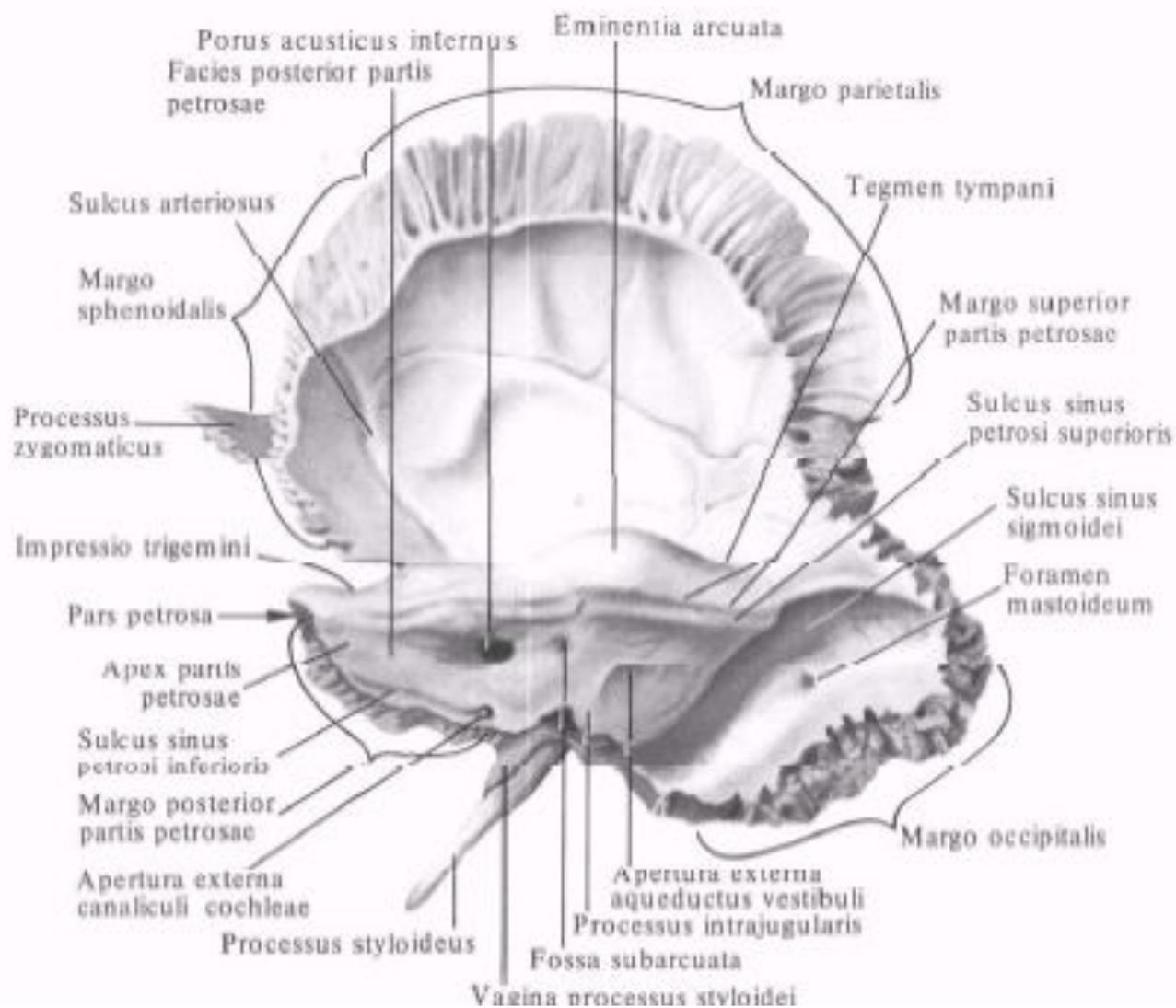

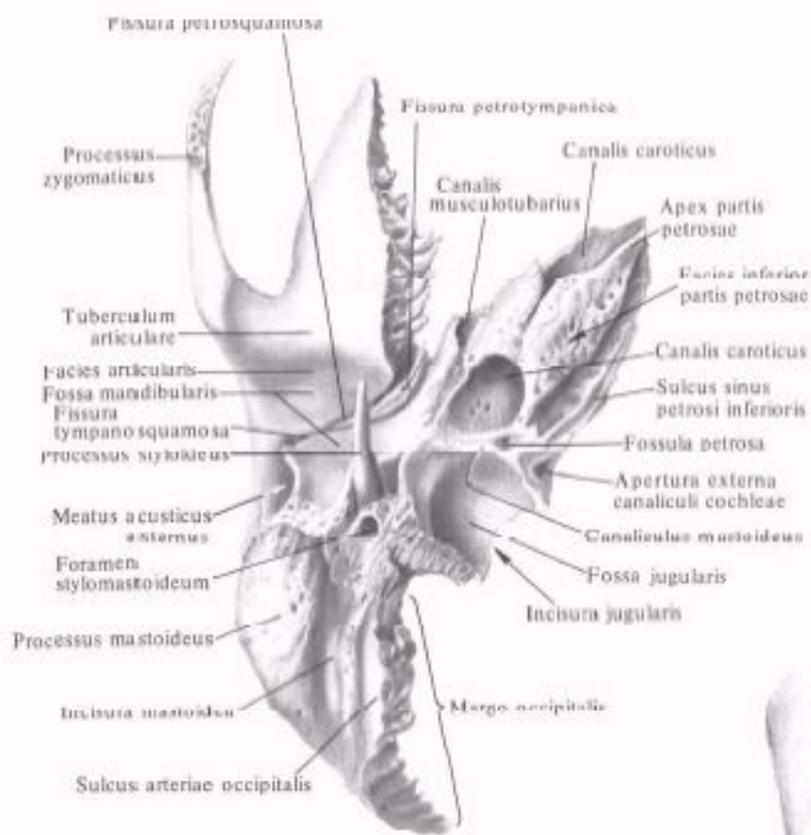

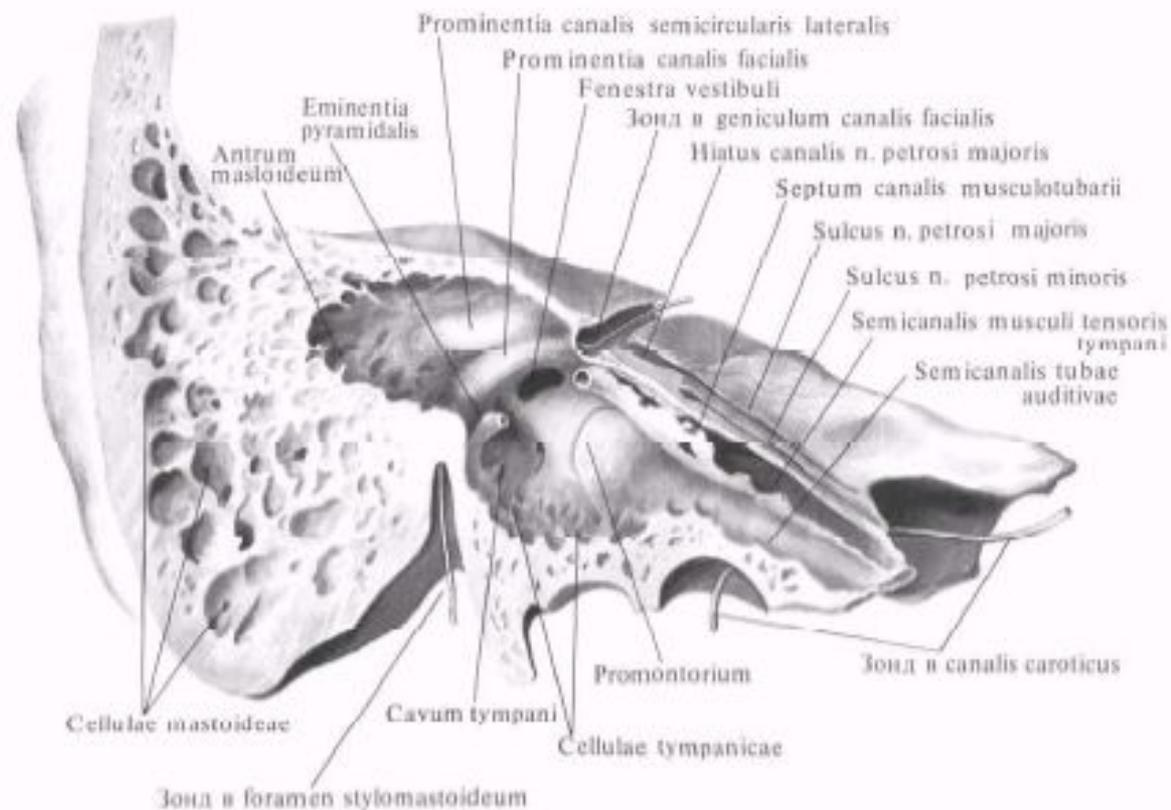

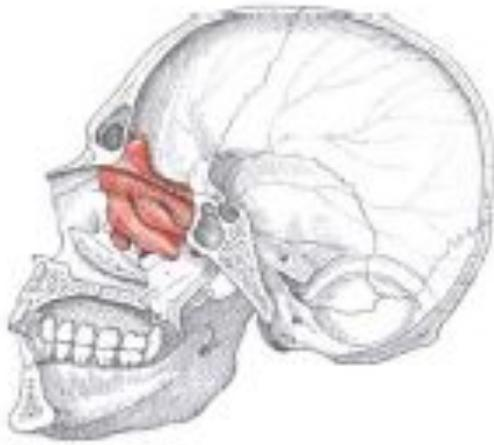

77



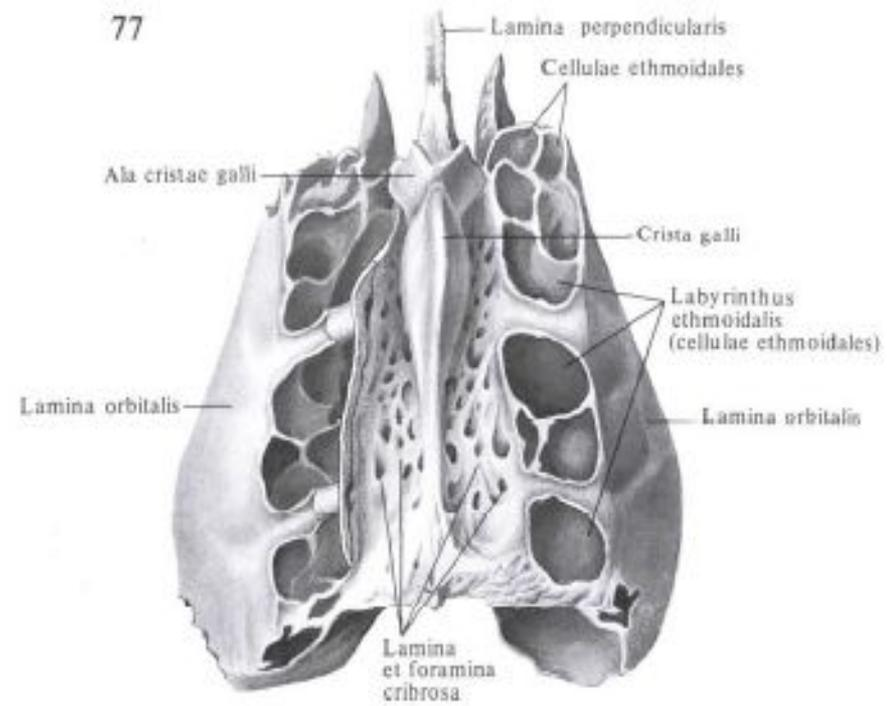

78





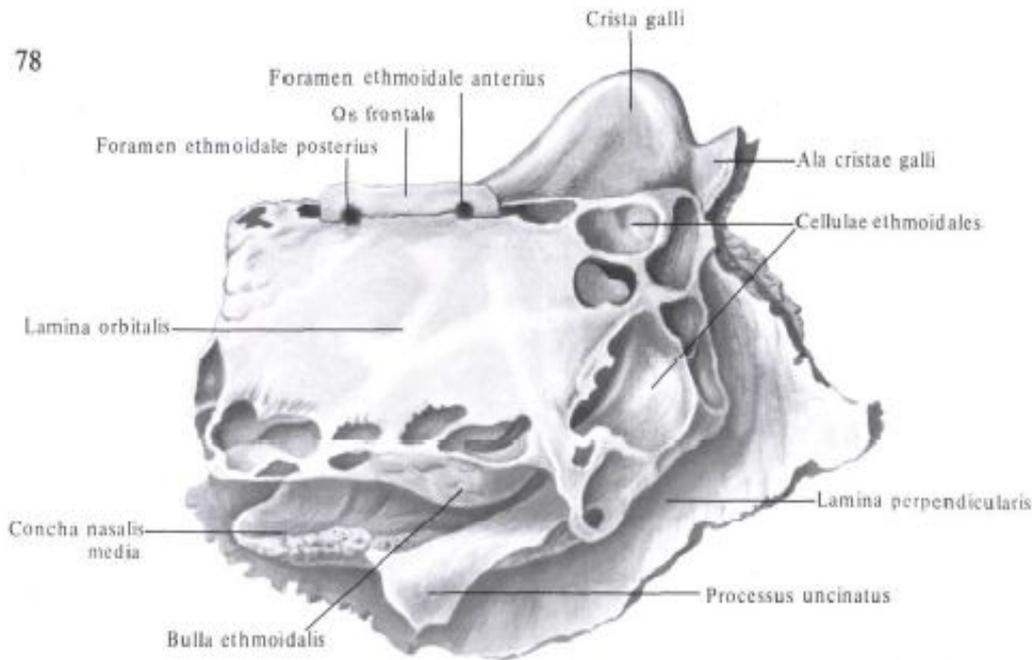

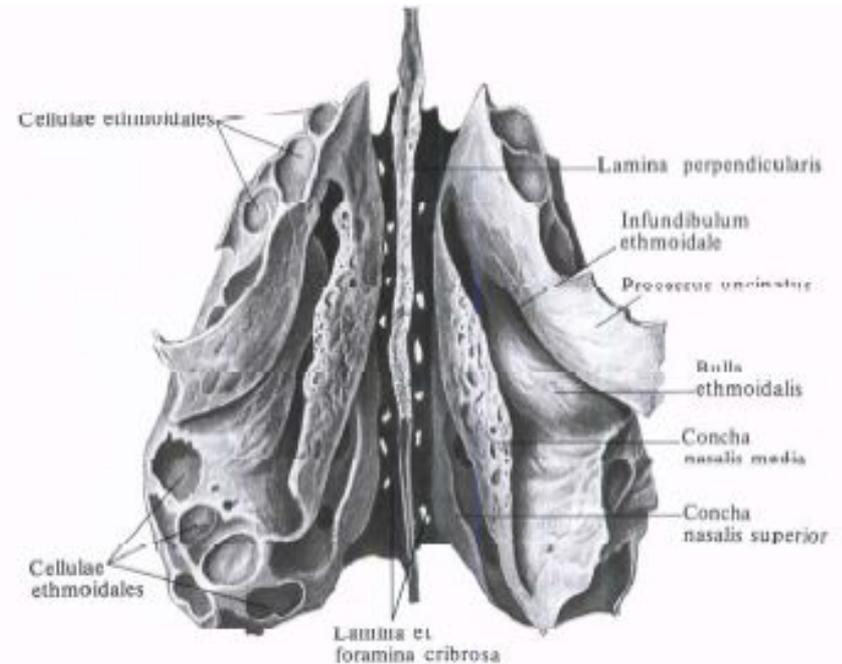

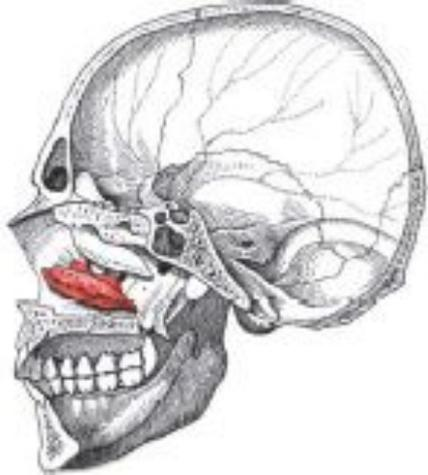

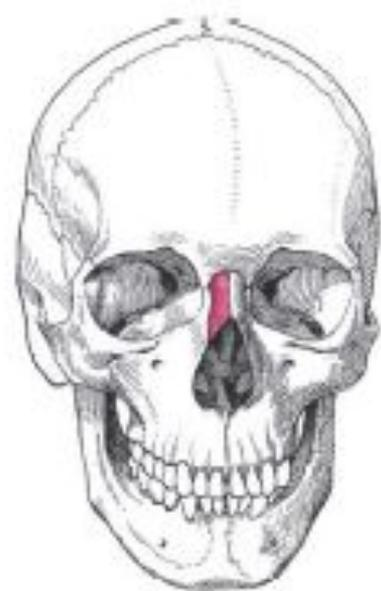

Processus lacrimalis

Processus ethmoidalis



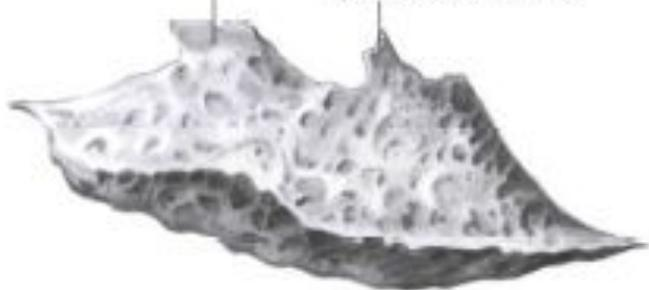

A

Processus lacrimalis  
Processus ethmoidalis



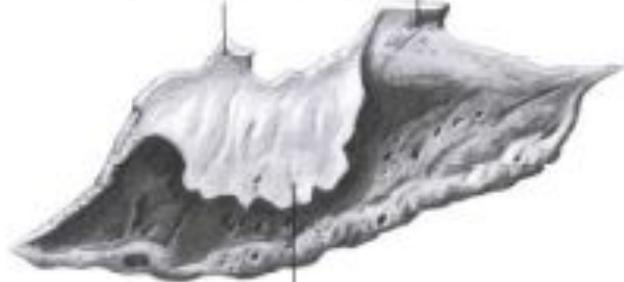

Processus maxillaris



Sulcus  
ethmoidalis



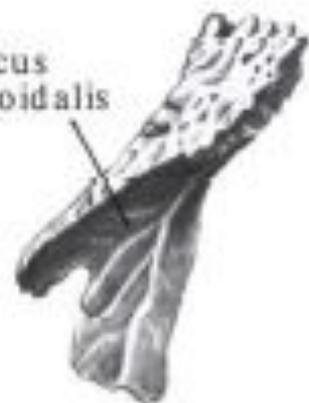

87



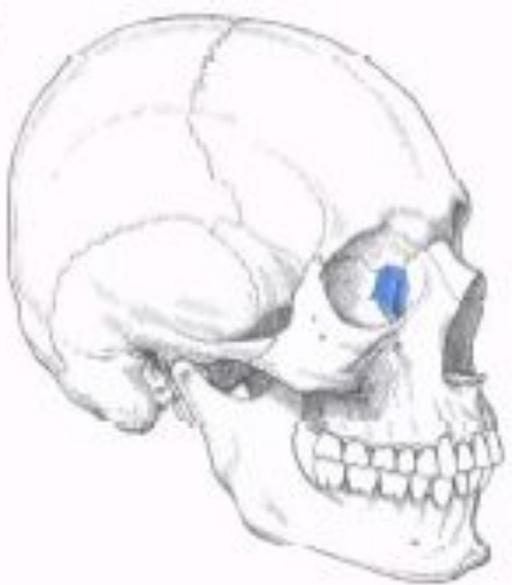

89

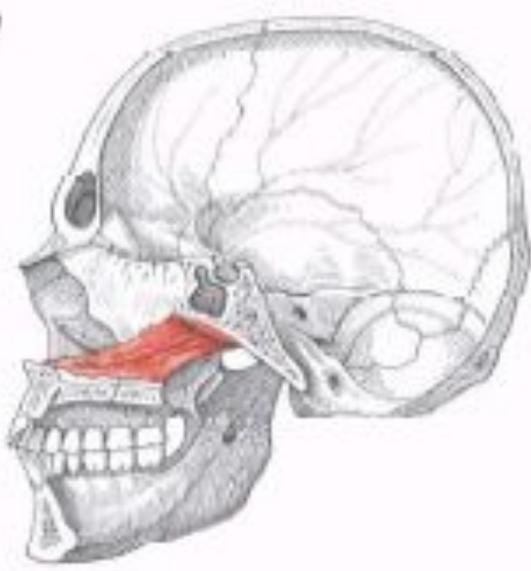

86



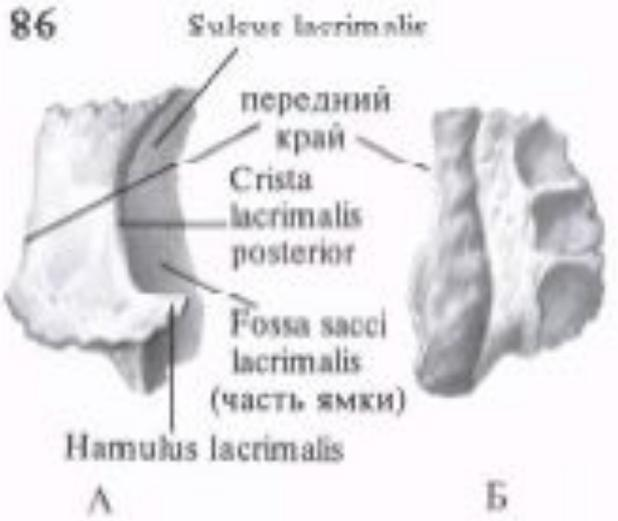

88

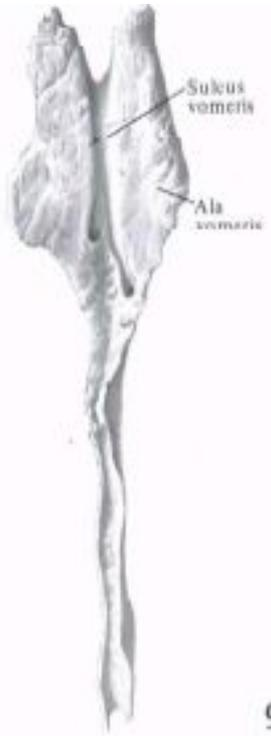

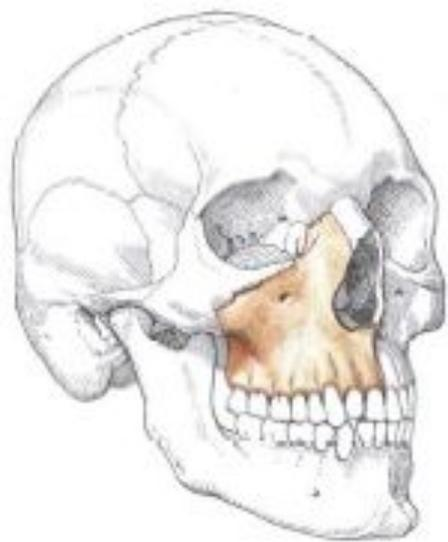

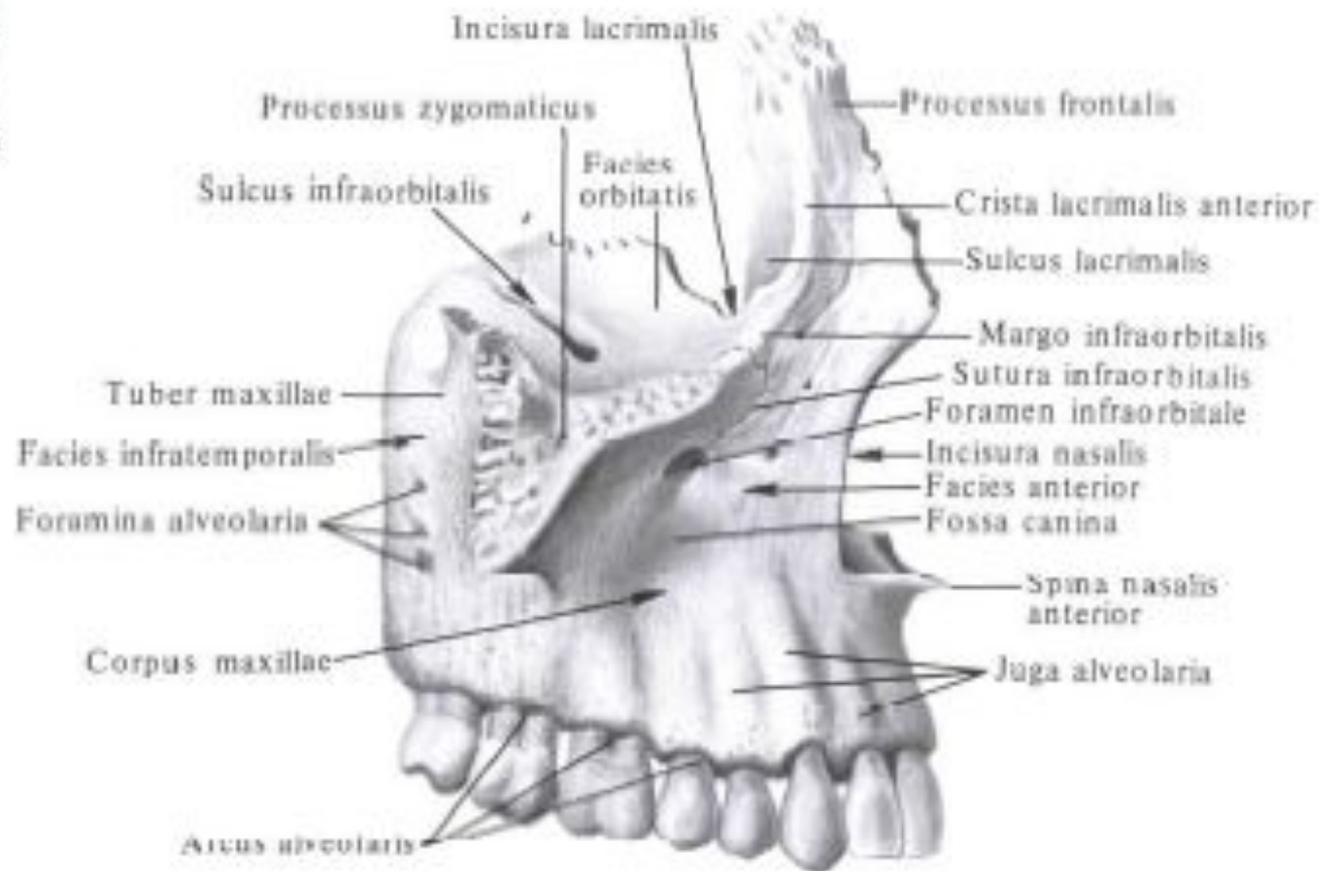

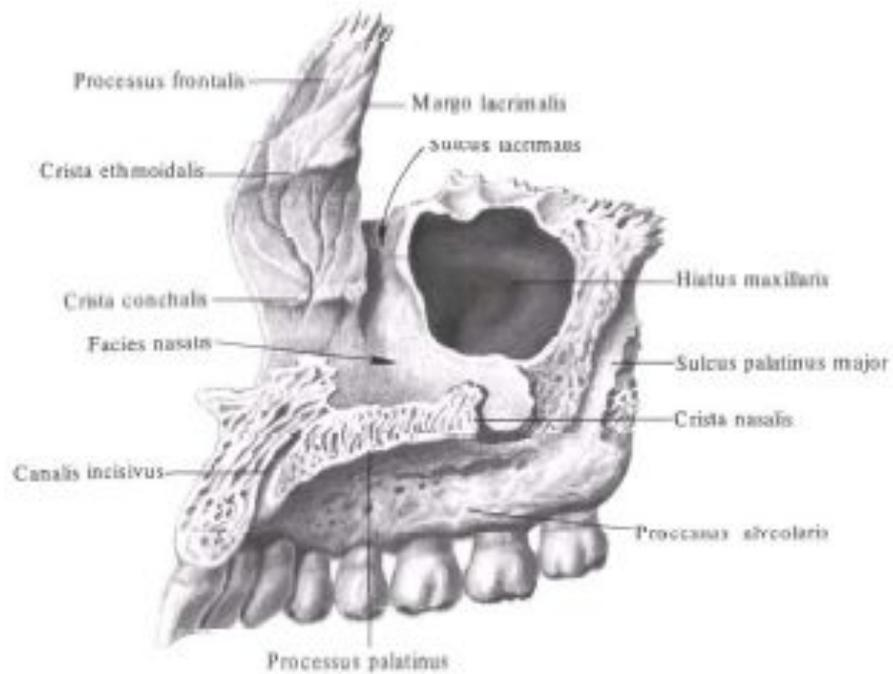

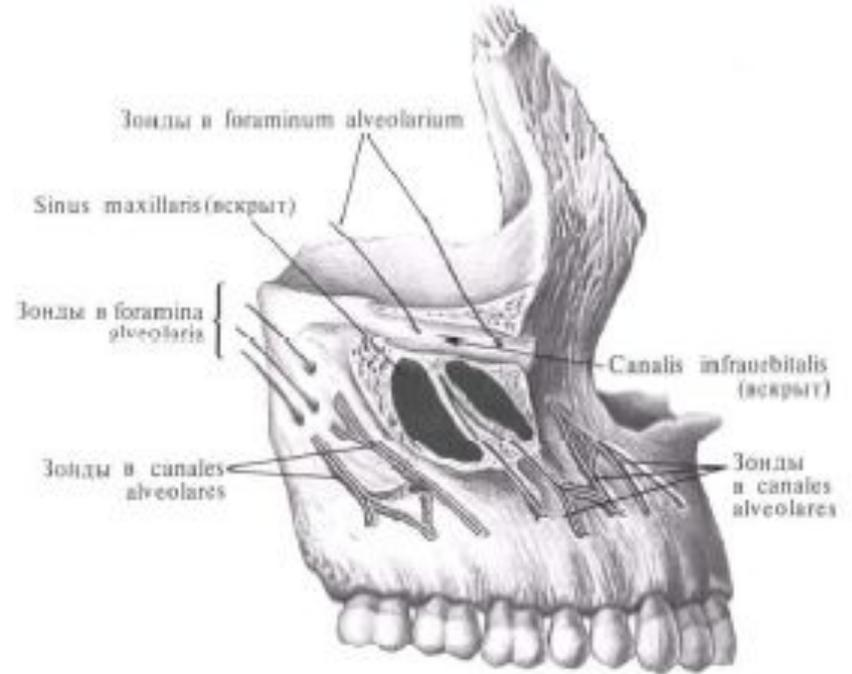

95

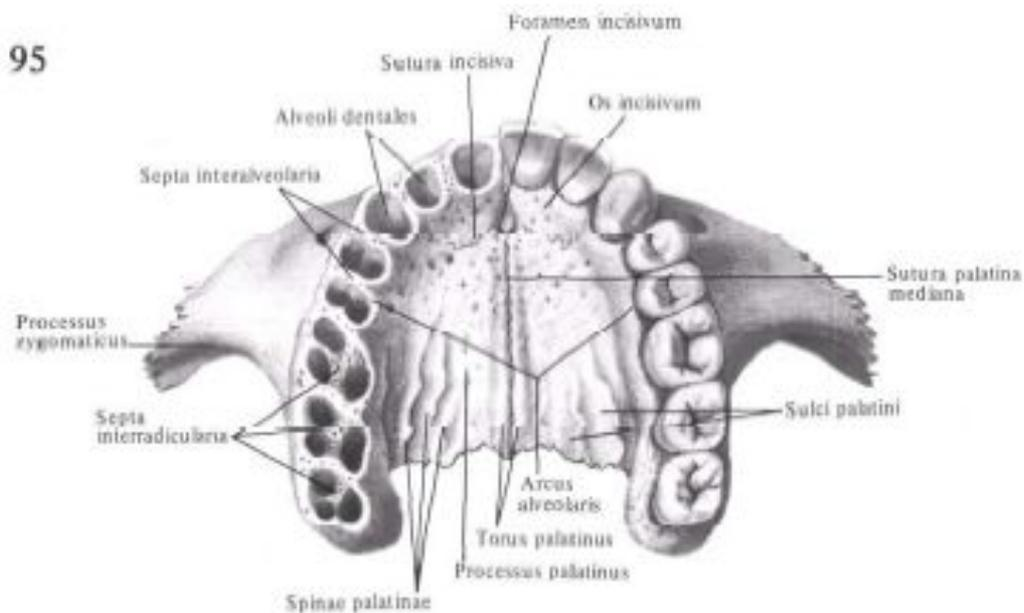

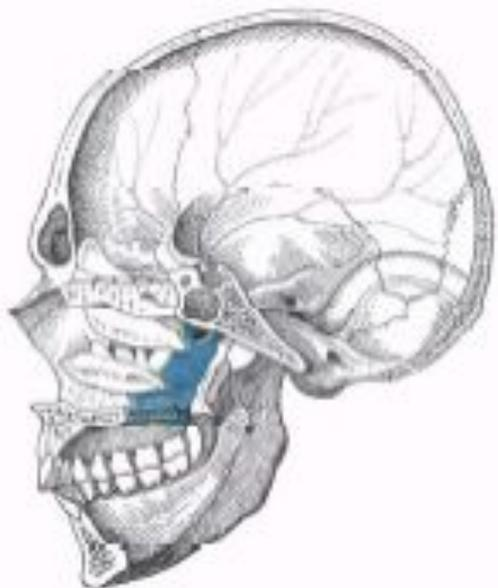

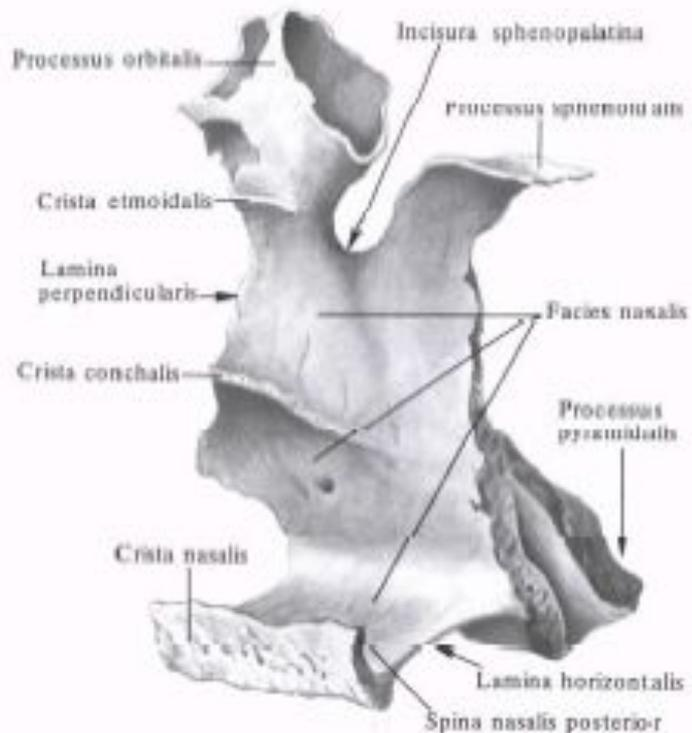

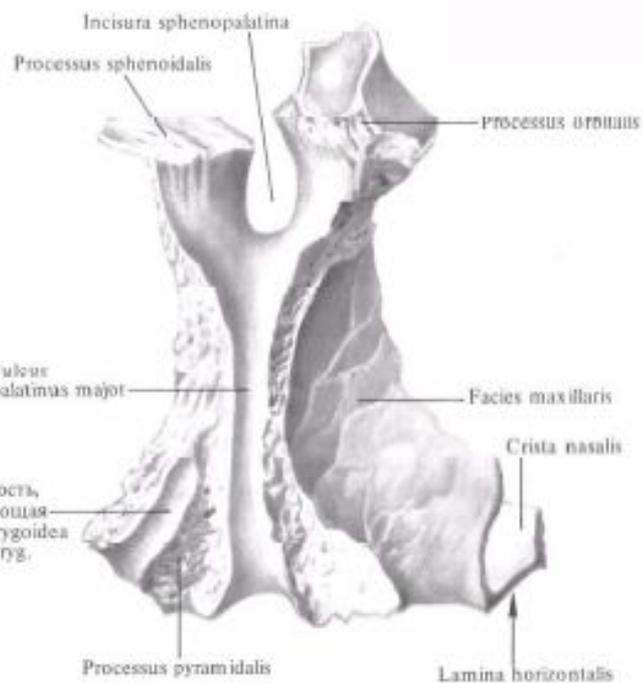

Поверхности, дополняющая fossa pterygoidea -proc. pteryg.

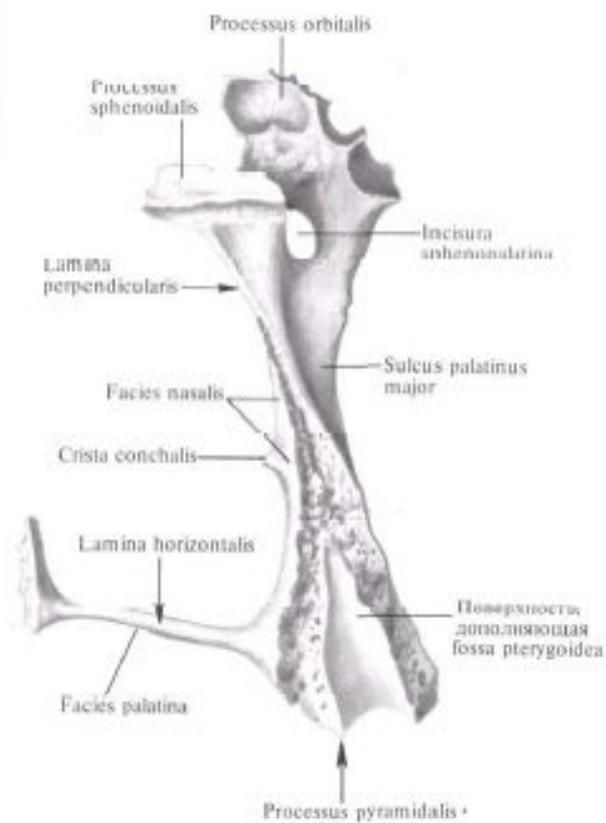

Поверхности дополняющая fossa pterygoidea

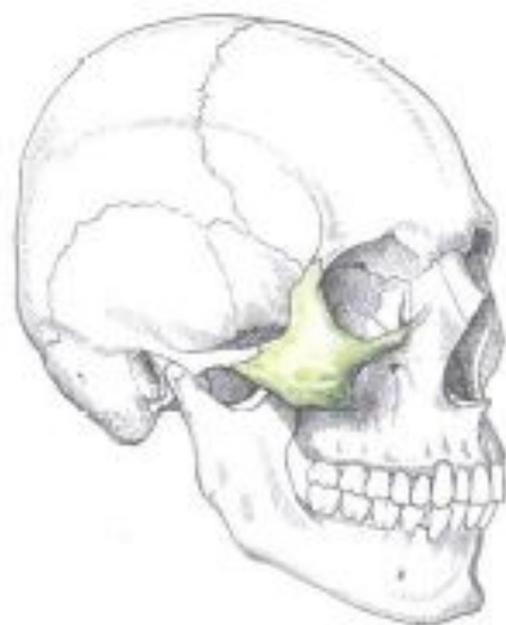

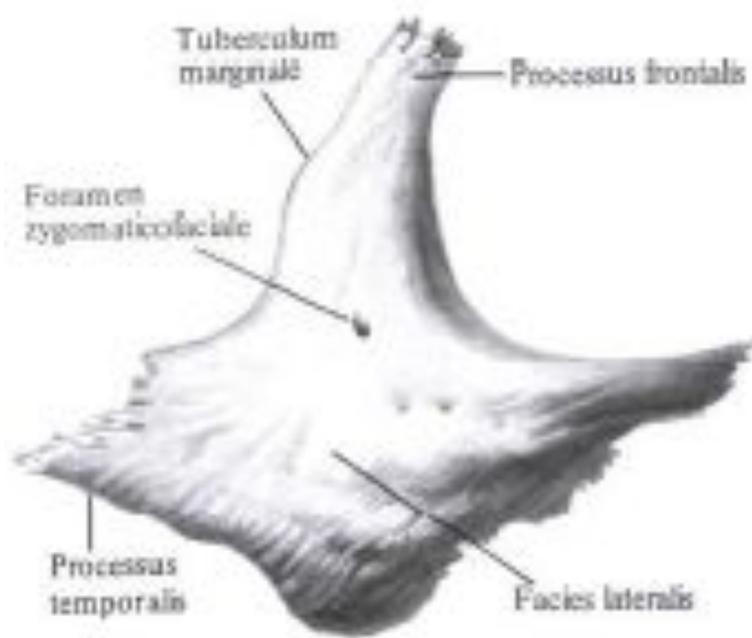

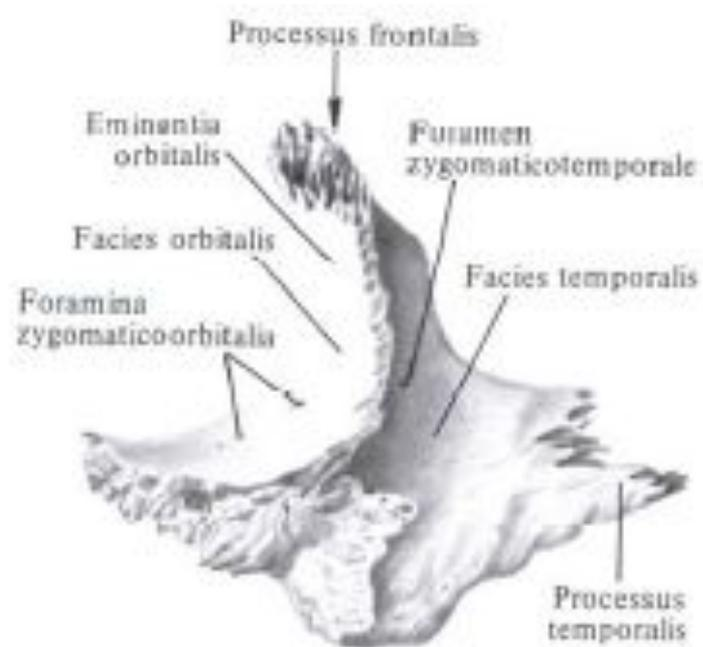

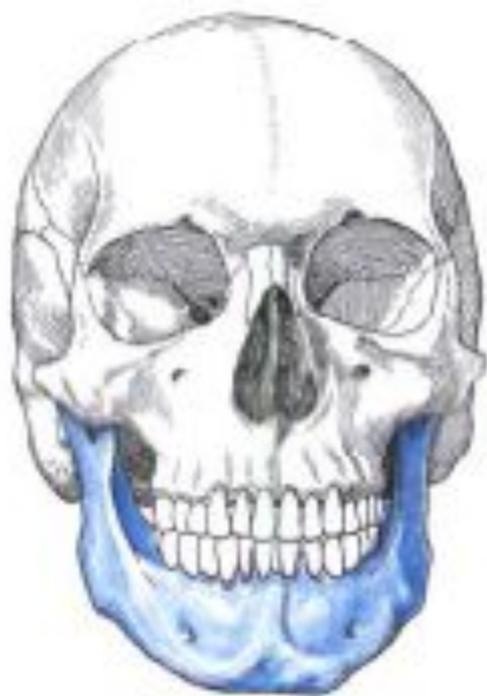

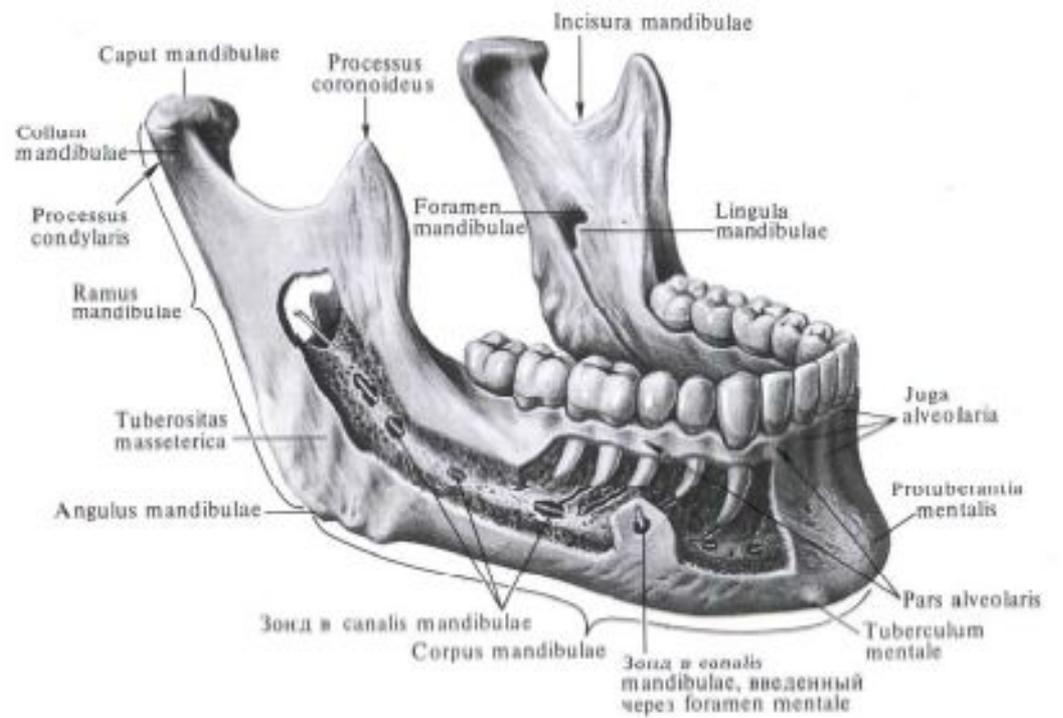

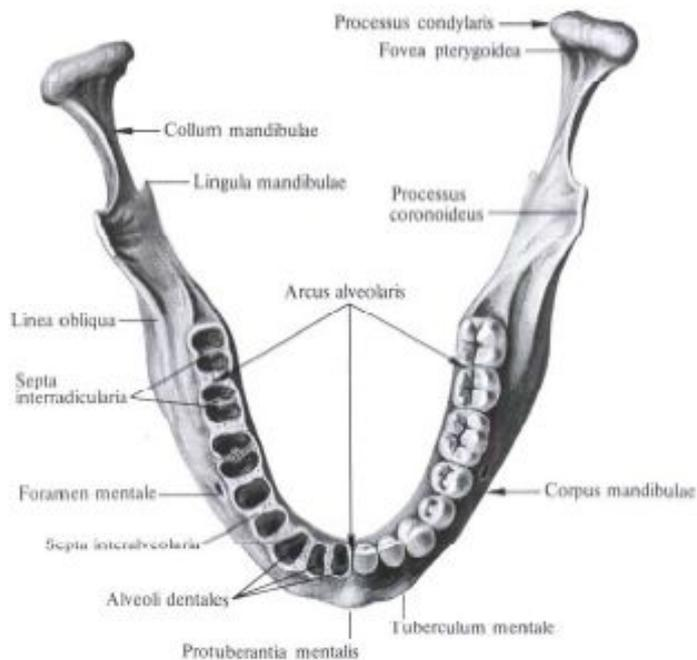

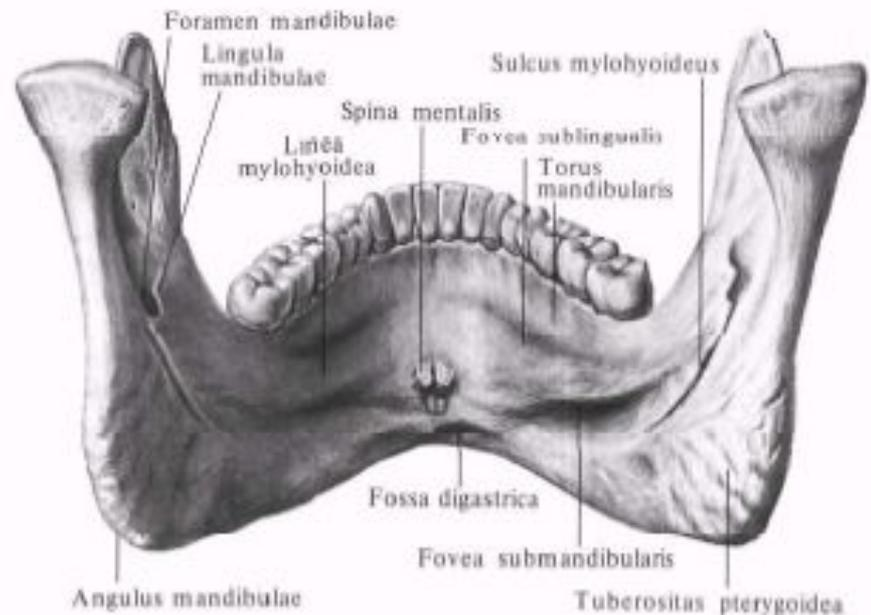

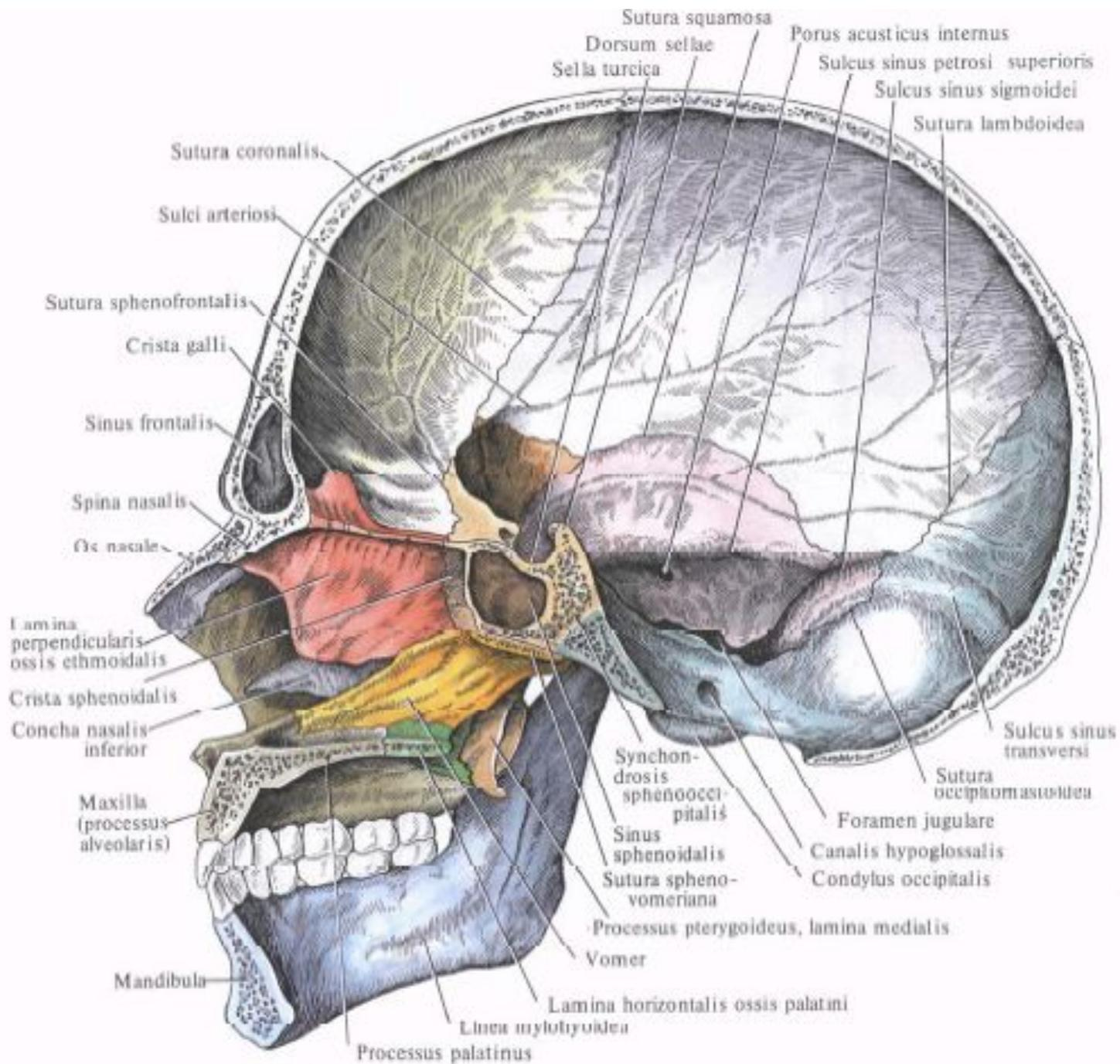

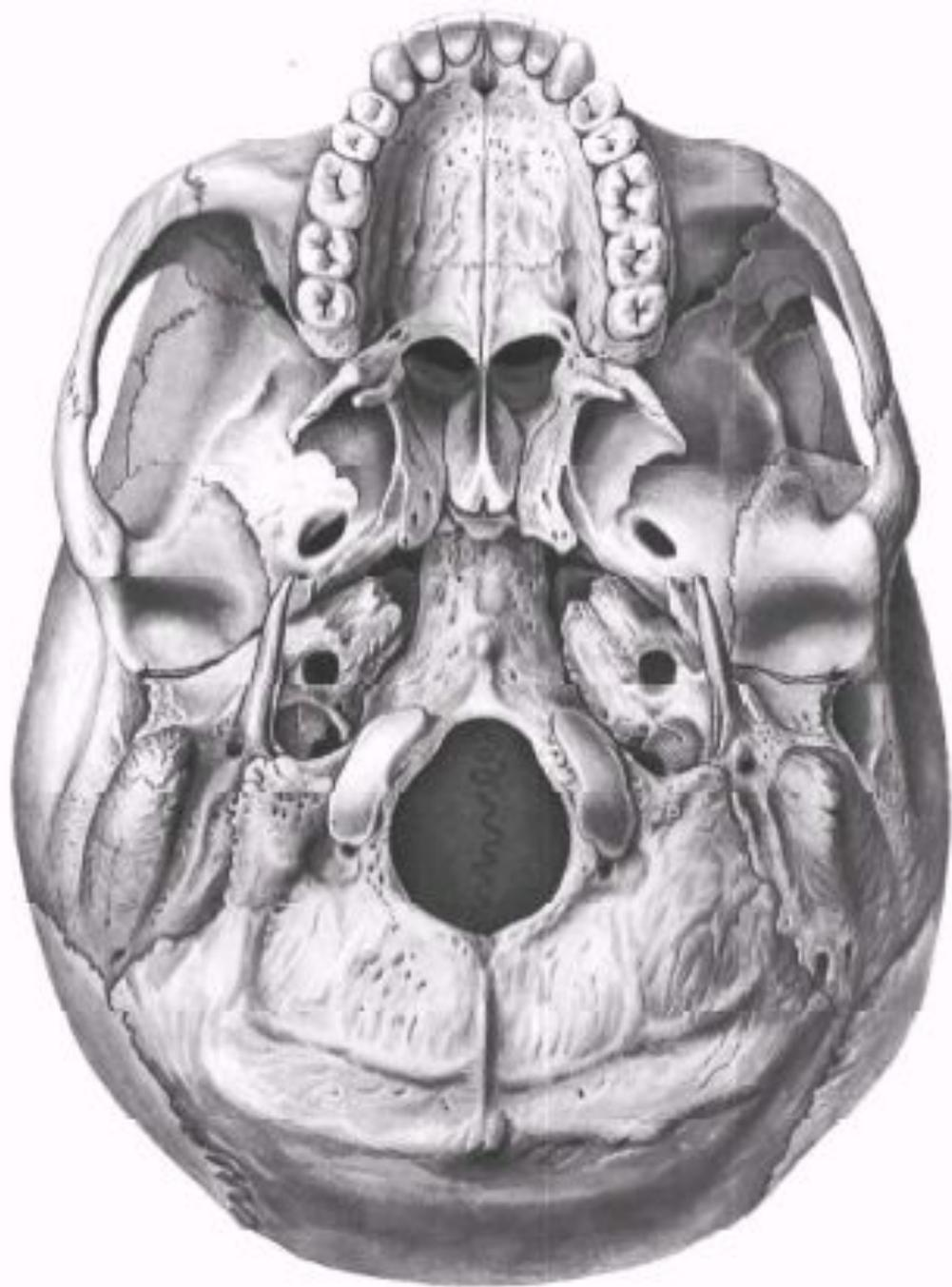

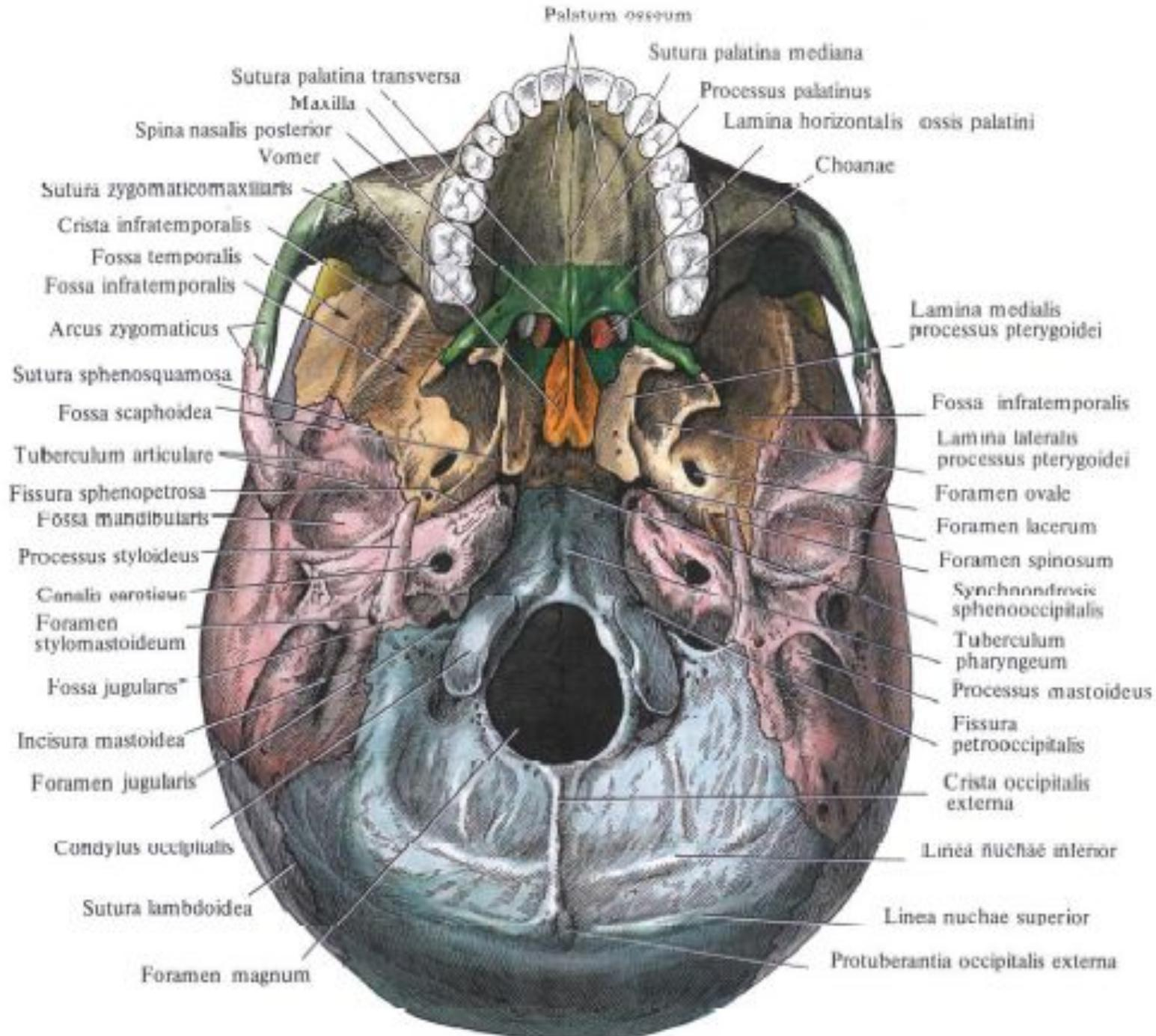

Palatum osseum

Sutura palatina mediana

Sutura palatina transversa

Maxilla

Processus palatinus

Spina nasalis posterior

Lamina horizontalis ossis palatini

Vomer

Choanae

Sutura zygomaticomaxillaris

Crista infratemporalis

Fossa temporalis

Fossa infratemporalis

Arcus zygomaticus

Lamina medialis processus pterygoidei

Sutura sphenosquamosa

Fossa scaphoidea

Fossa infratemporalis

Tuberculum articulare

Lamina lateralis processus pterygoidei

Fissura sphenopetrosa

Foramen ovale

Fossa mandibularis

Foramen lacerum

Processus styloideus

Foramen spinosum

Canalis caroticus

Synchondrosi sphenooccipitalis

Foramen stylomastoideum

Tuberculum pharyngeum

Fossa jugularis

Processus mastoideus

Incisura mastoidea

Fissura petrooccipitalis

Foramen jugularis

Crista occipitalis externa

Condylus occipitalis

Linea nuchae interior

Sutura lambdoidea

Linea nuchae superior

Foramen magnum

Protuberantia occipitalis externa











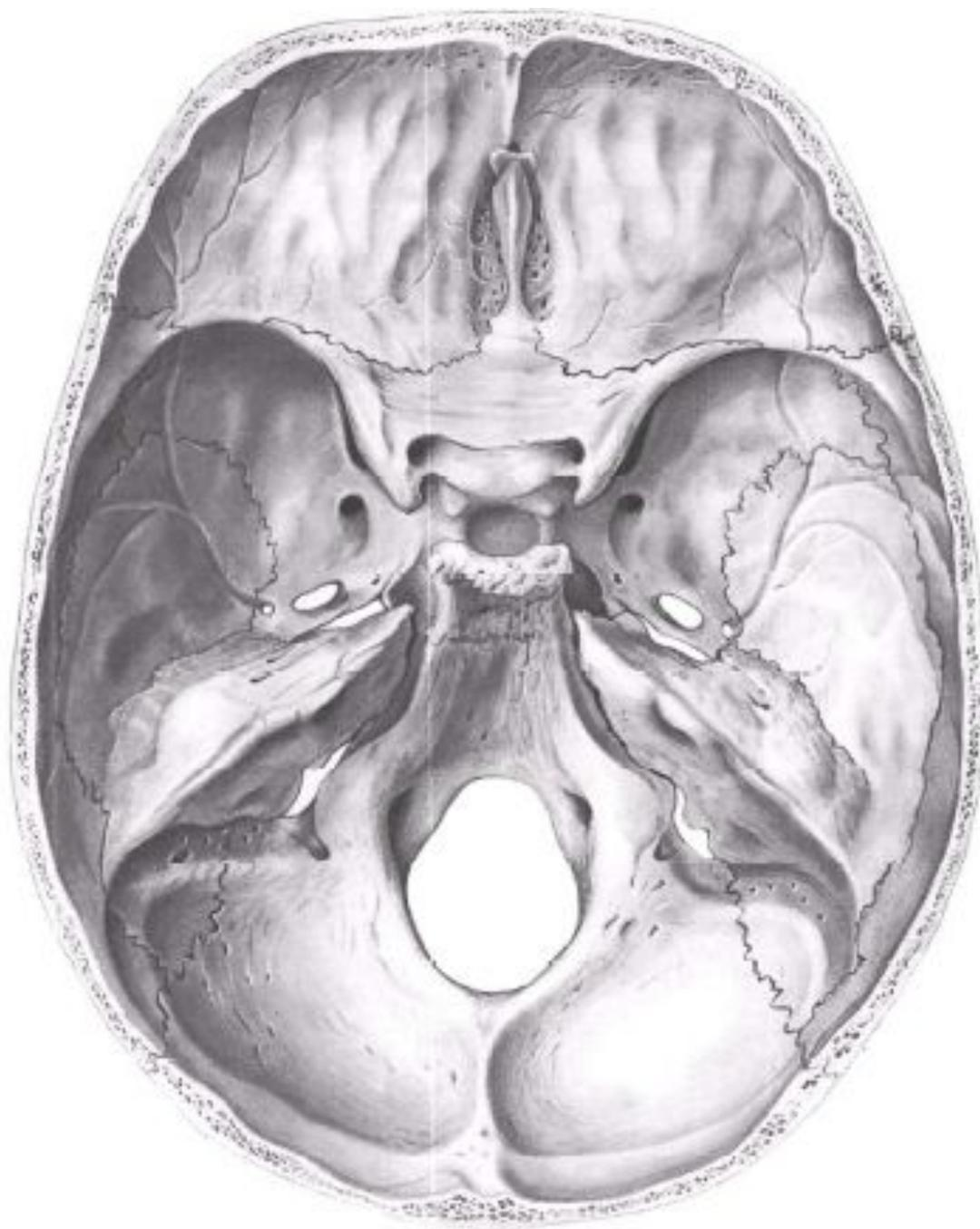

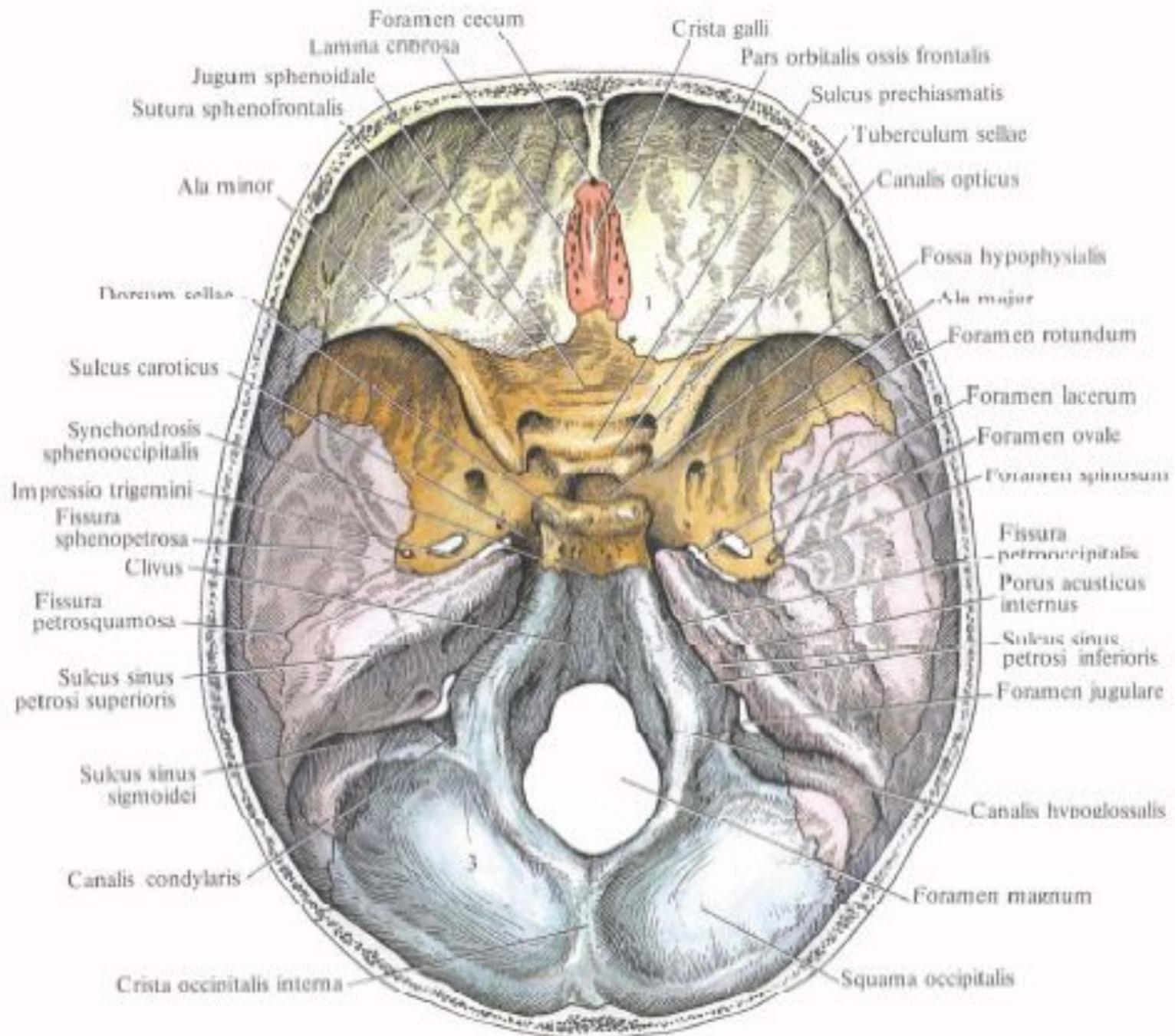

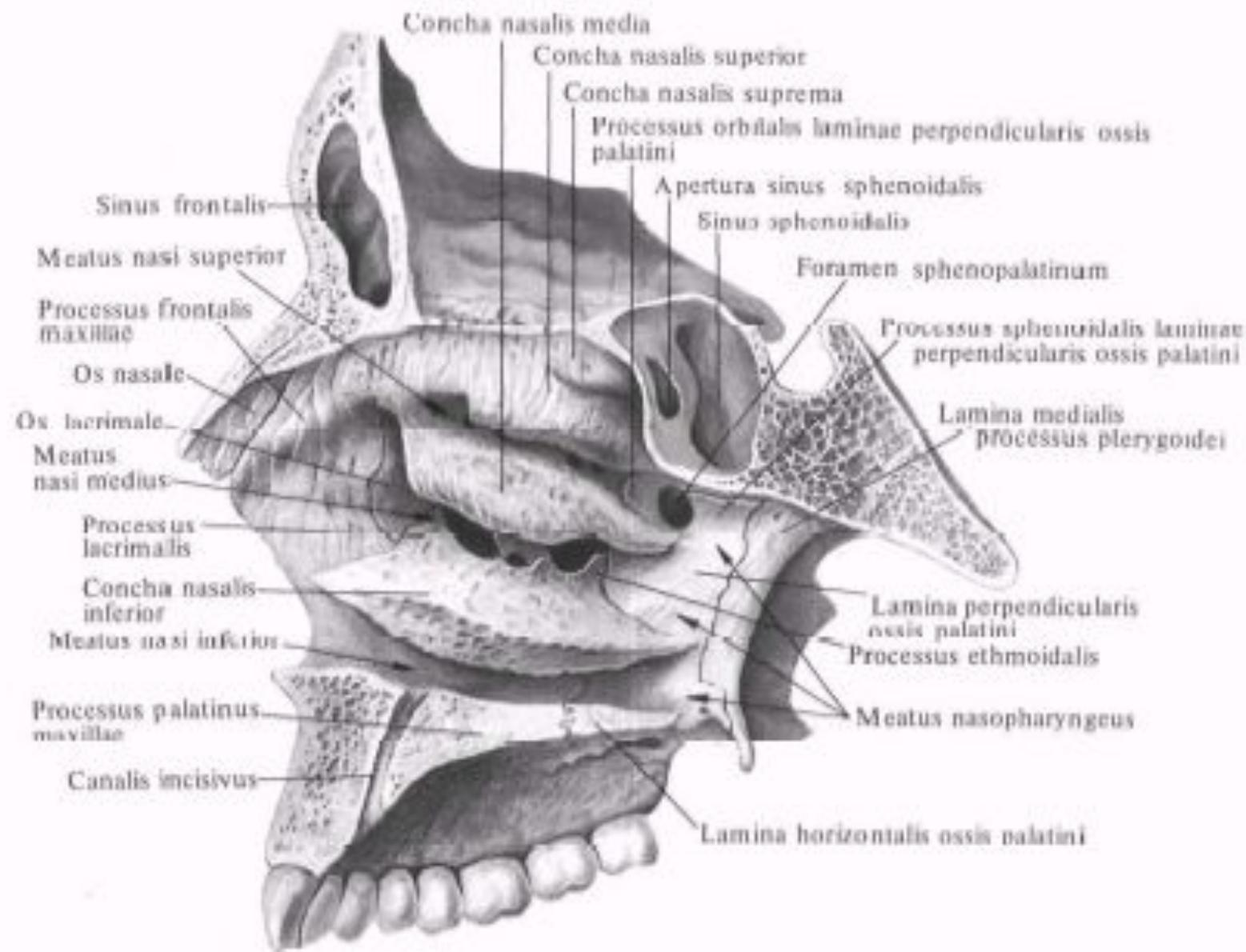

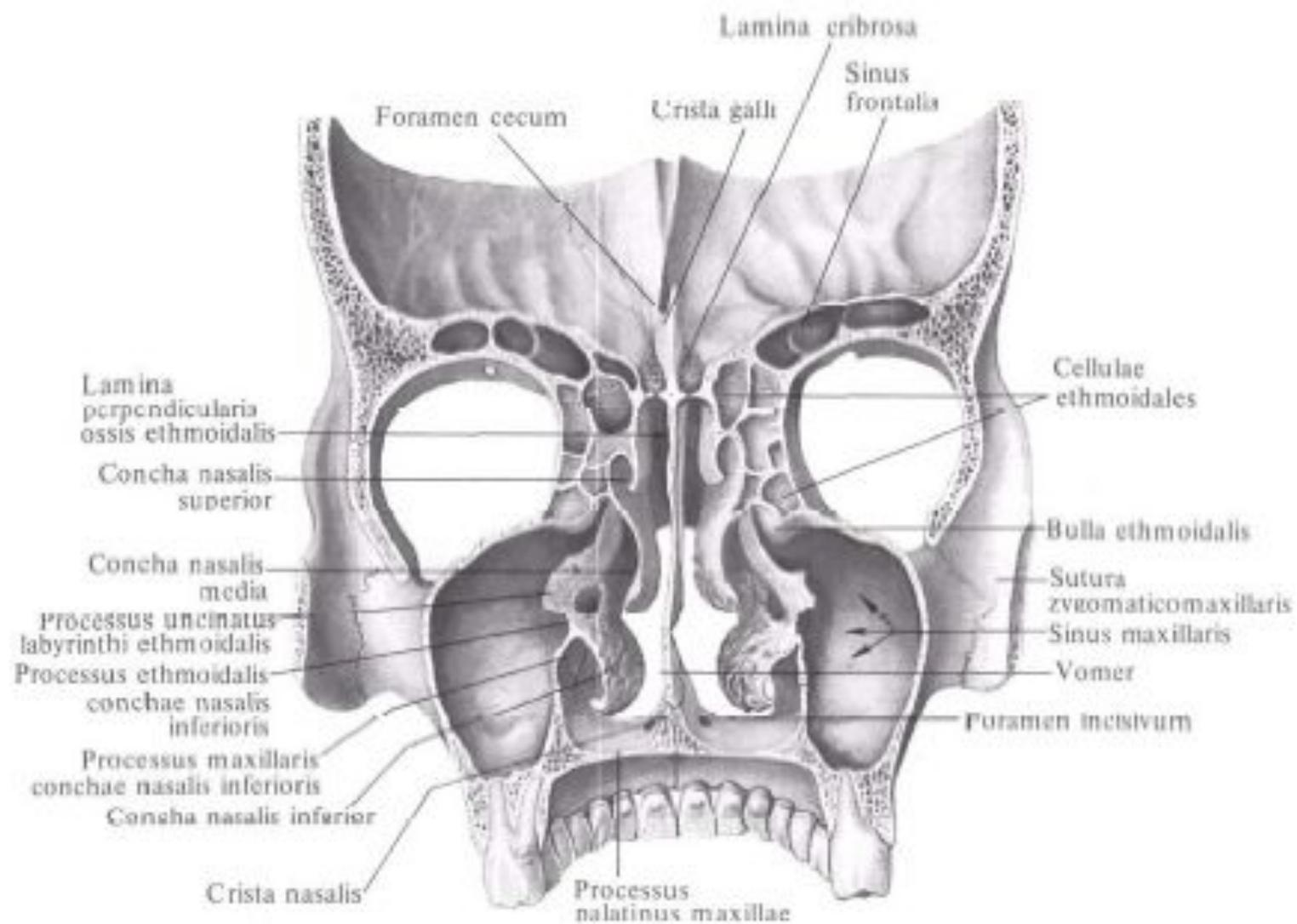

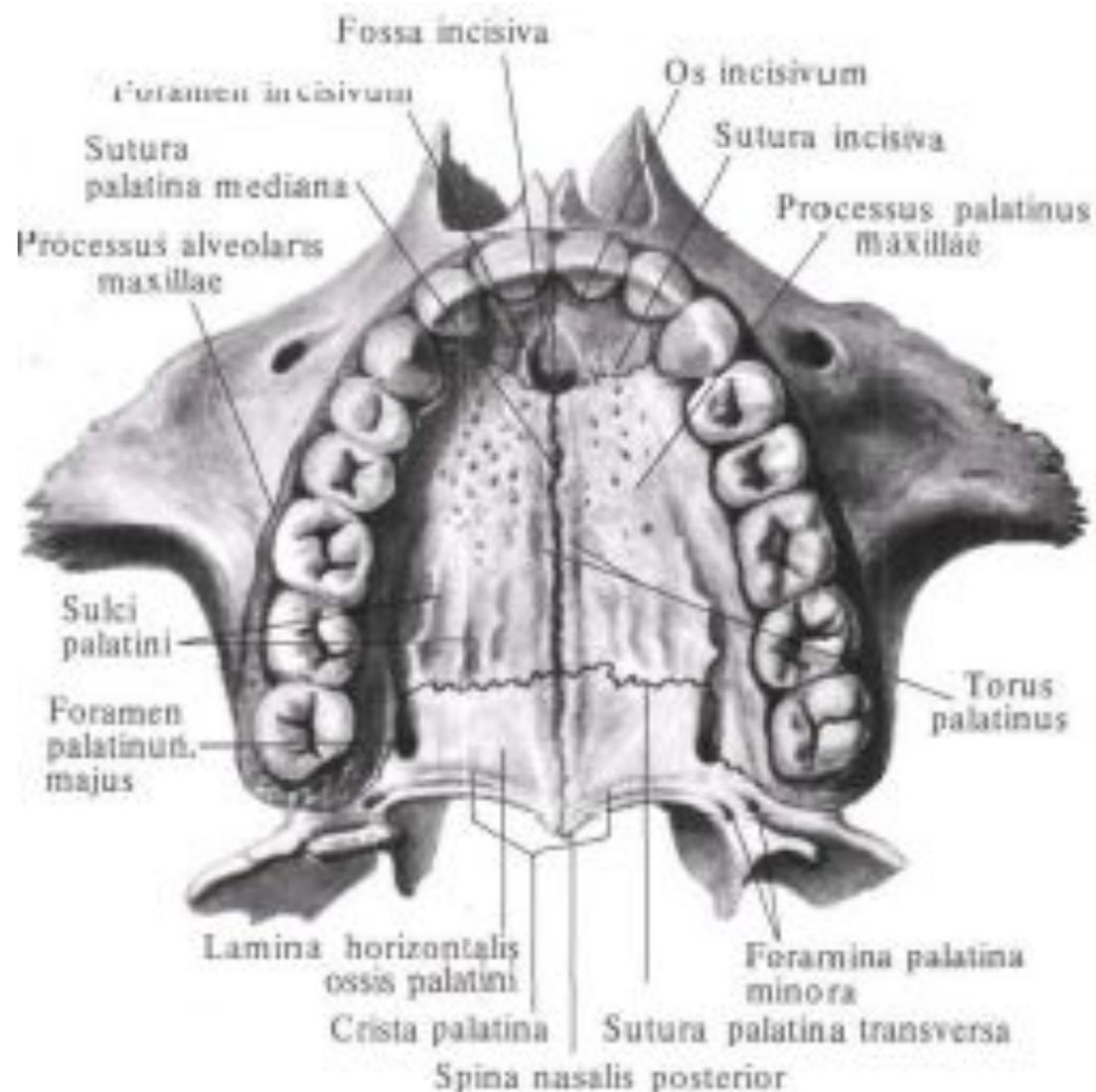

123. Костное небо, palatum osseum; вид снизу.

