Cardiovascular system

Histology. Staining with hematoxylin and eosin. Infectious (bacterial) endocarditis



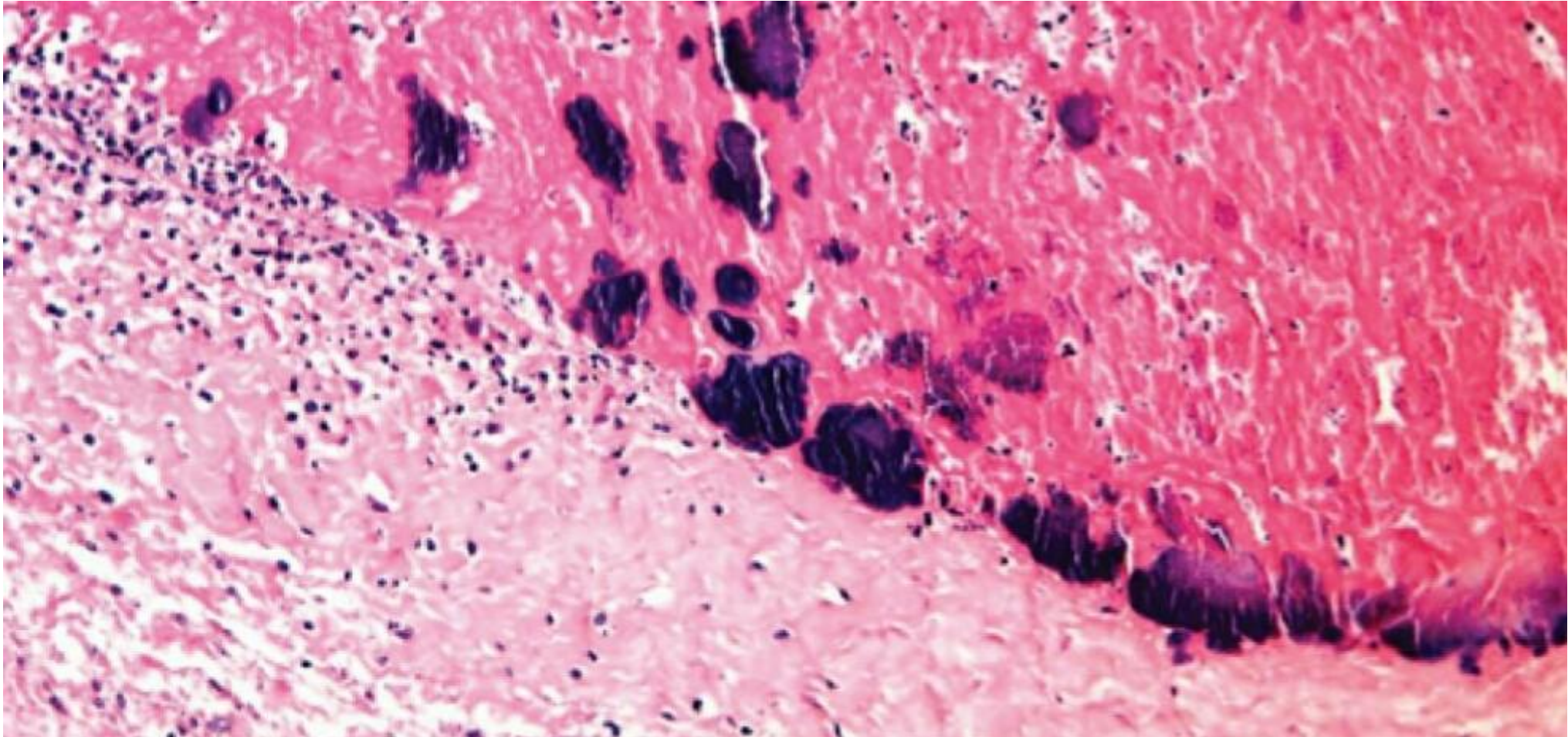

Aneurysm of the abdominal aorta



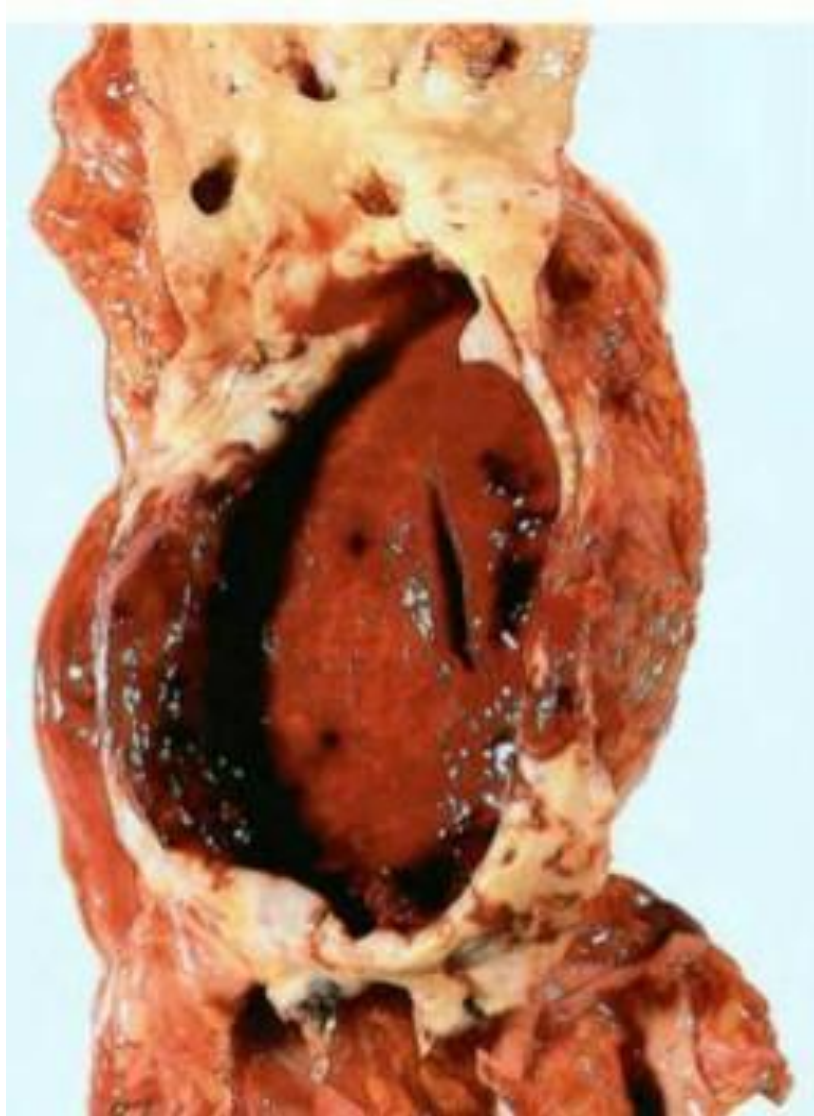

Restored aneurysm of the abdominal aorta



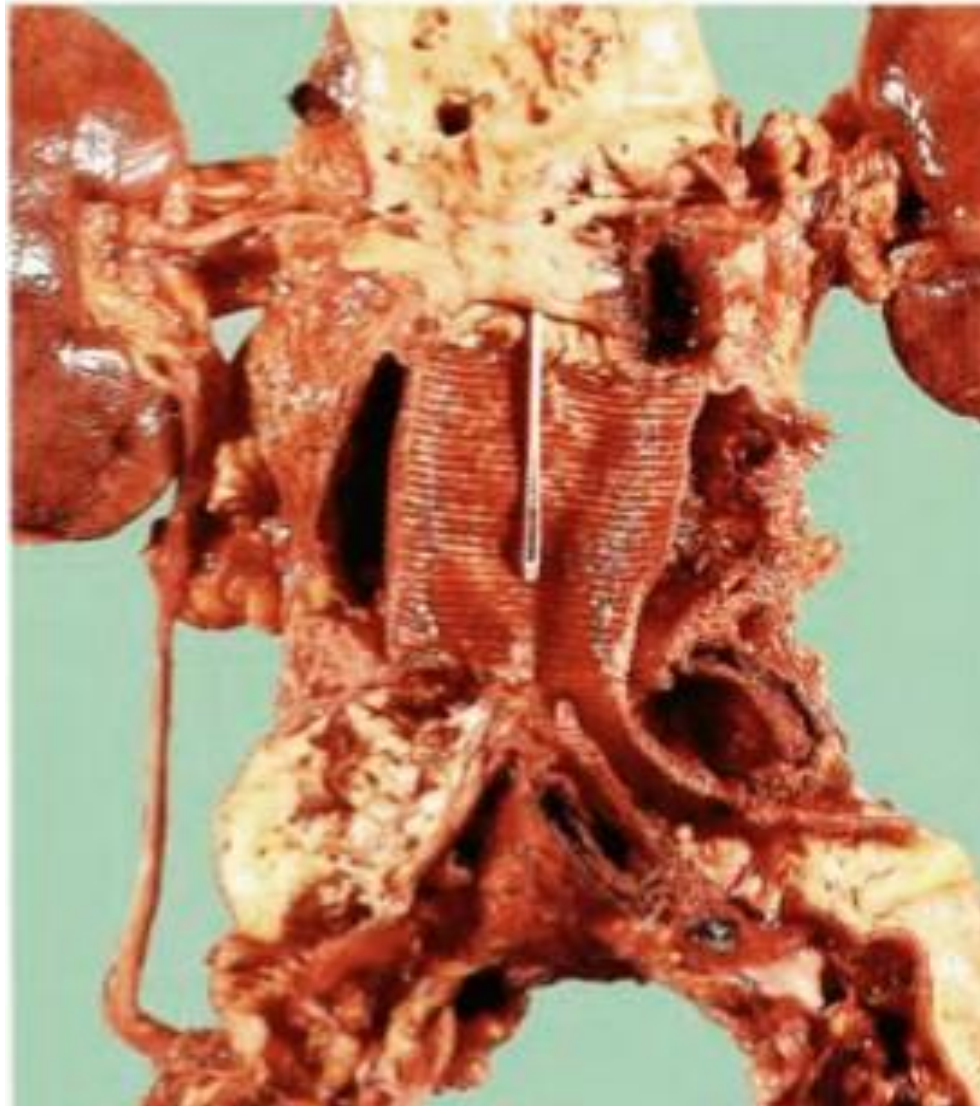

Organization of fibrinous pericarditis



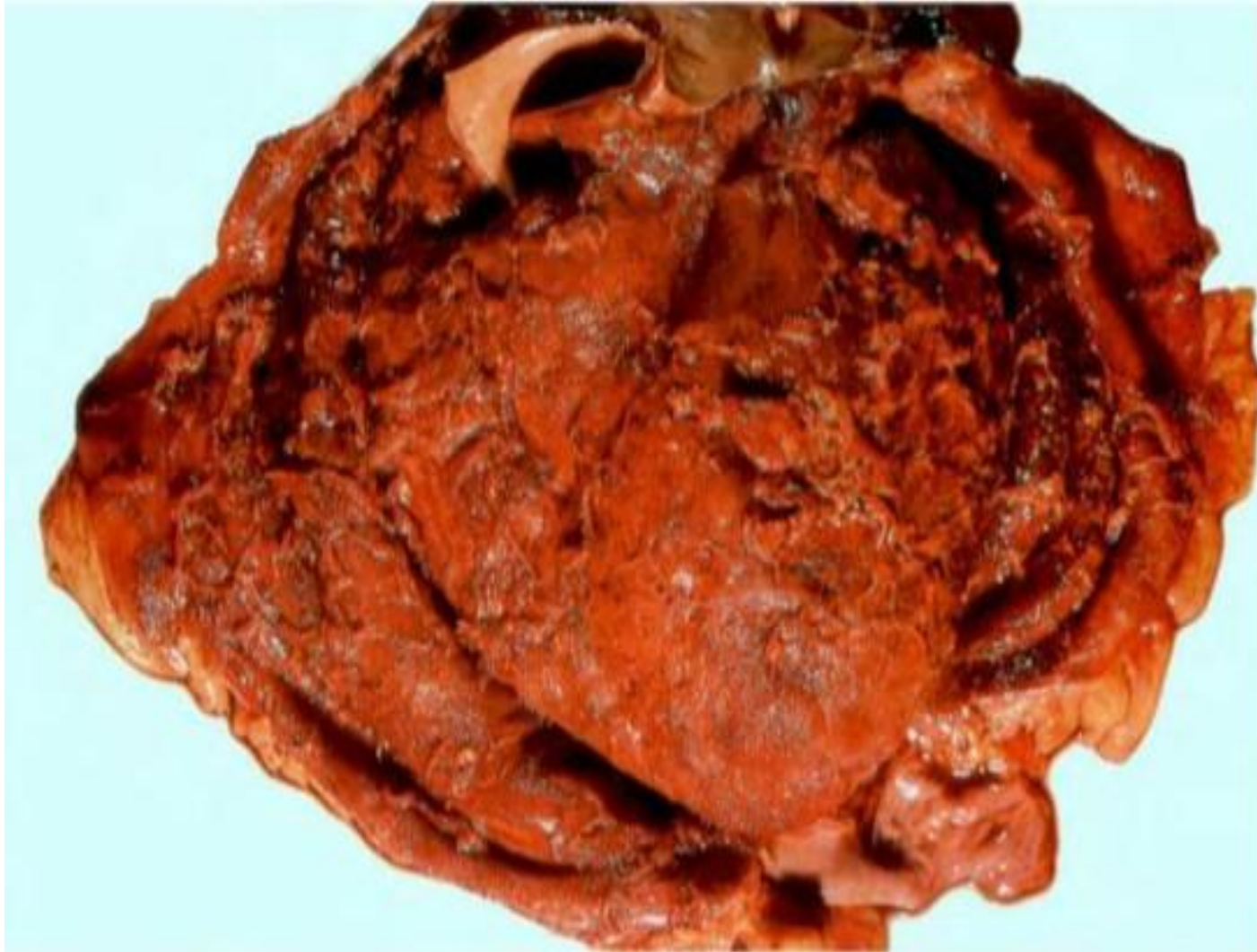

Mitral stenosis



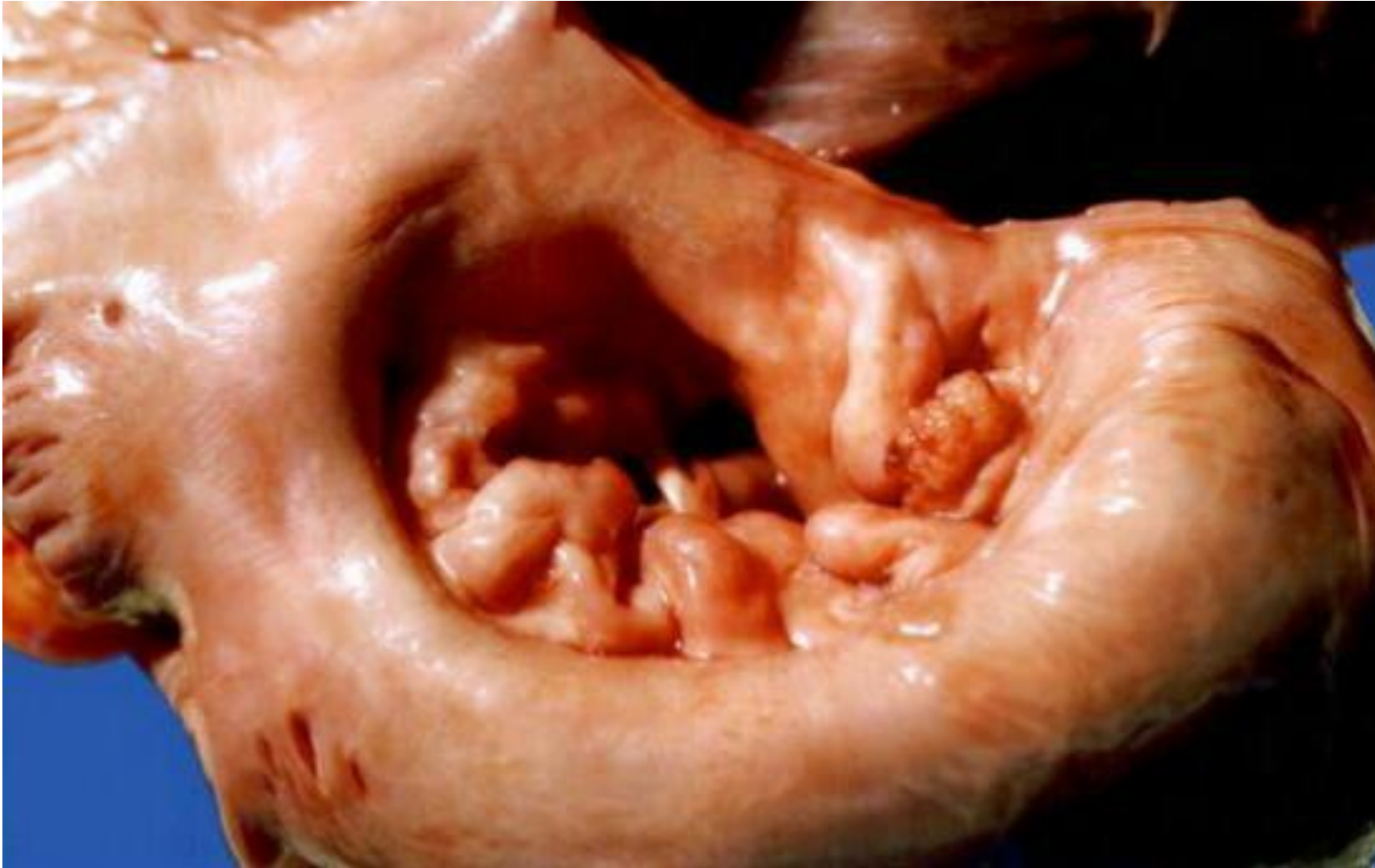

Stenosis of the aorta



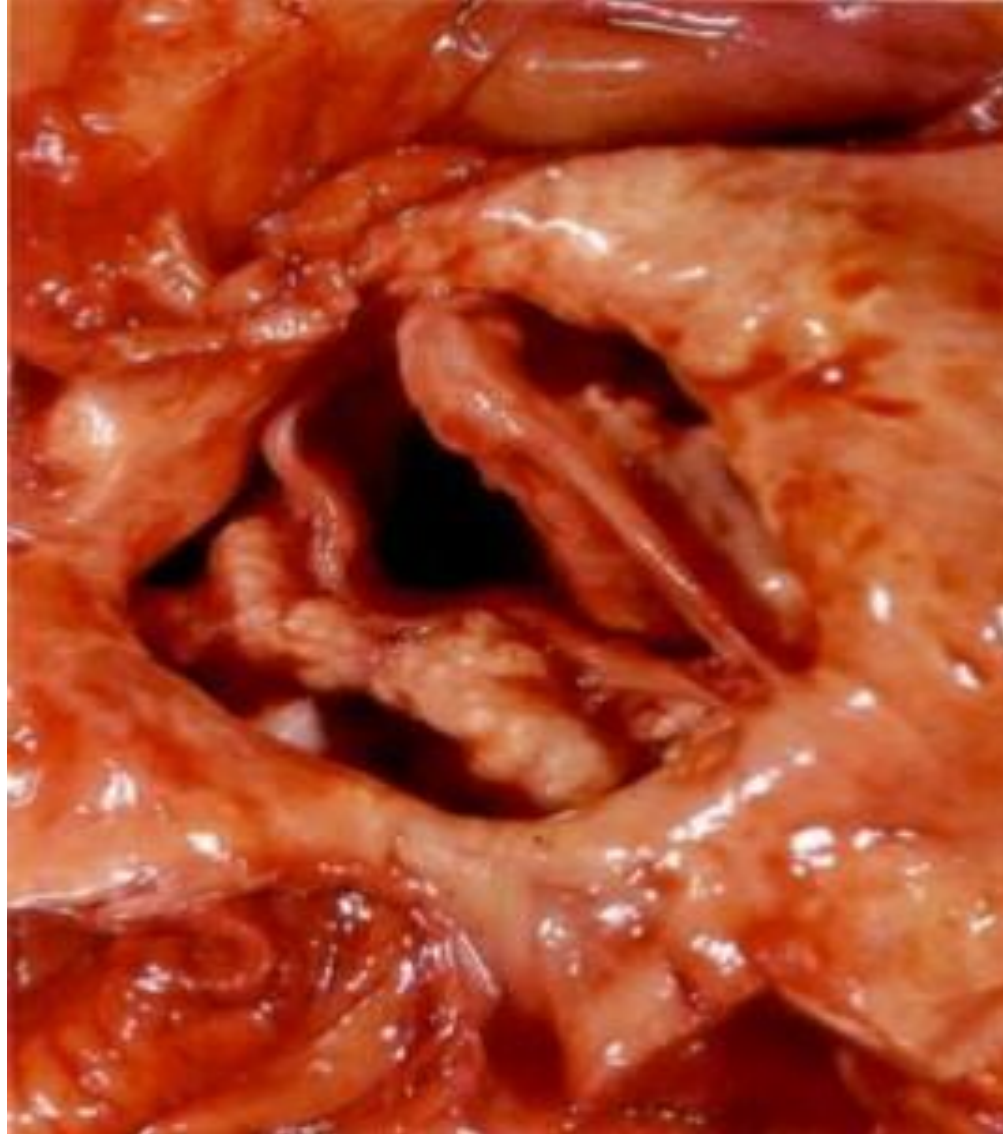

Ball thrombus in the left atrium



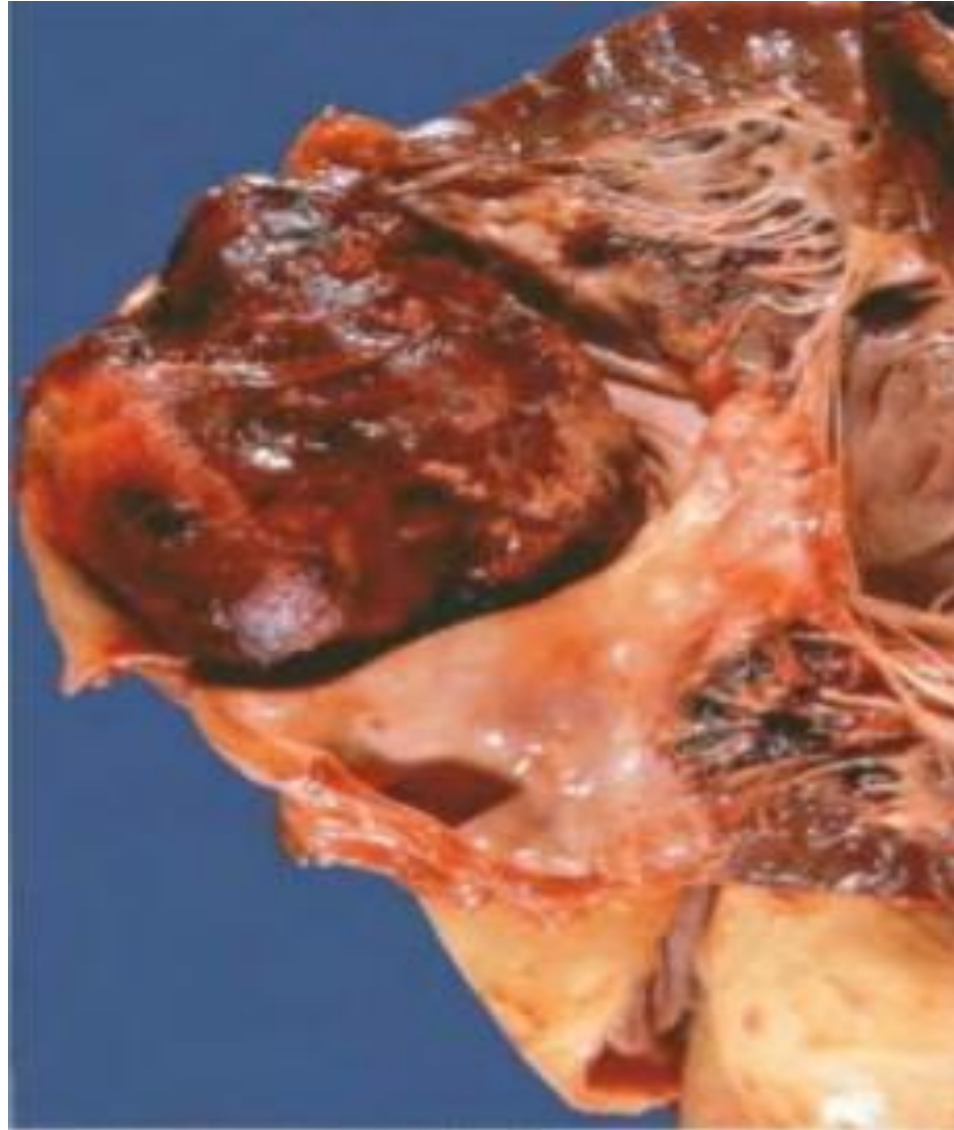

Patent ductus arteriosus



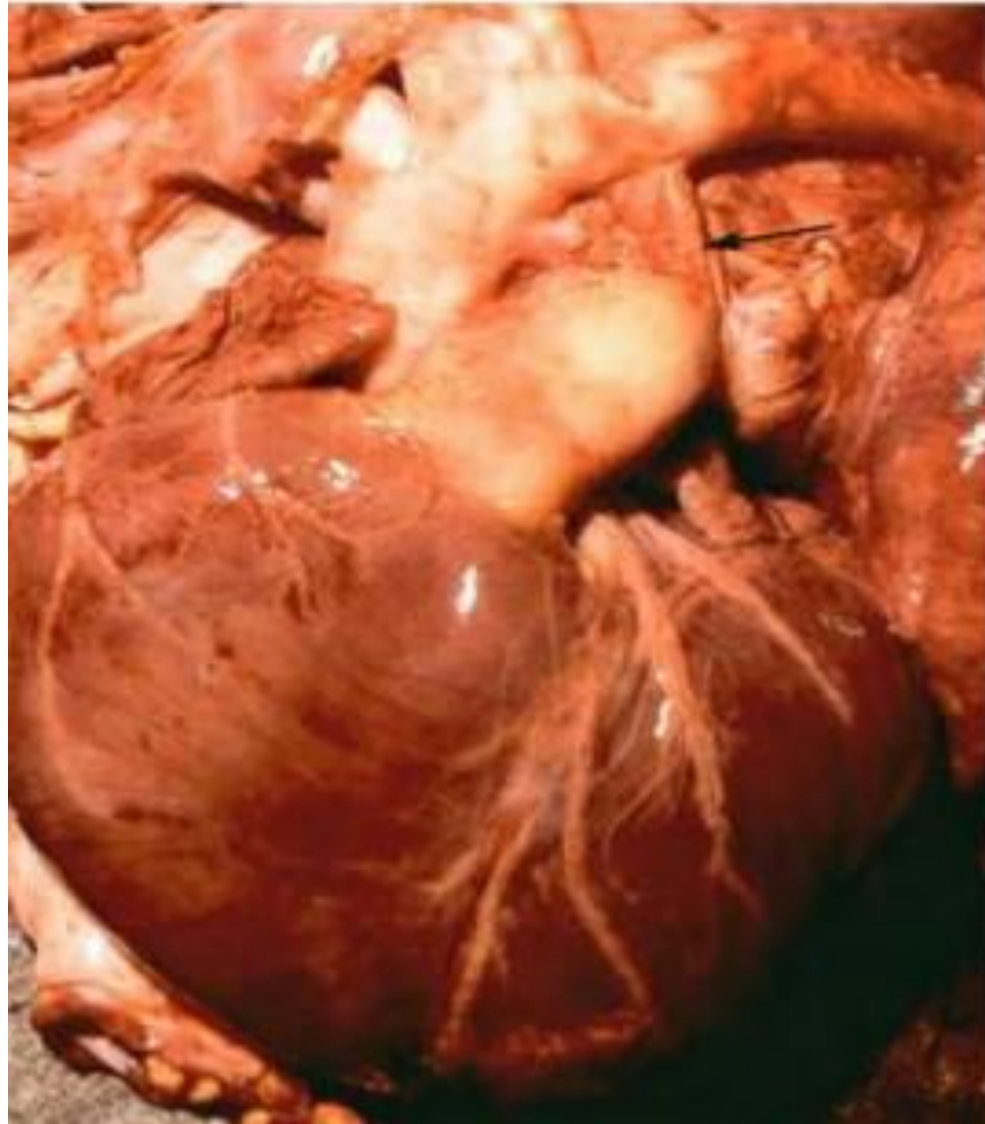

Transposition of large vessels



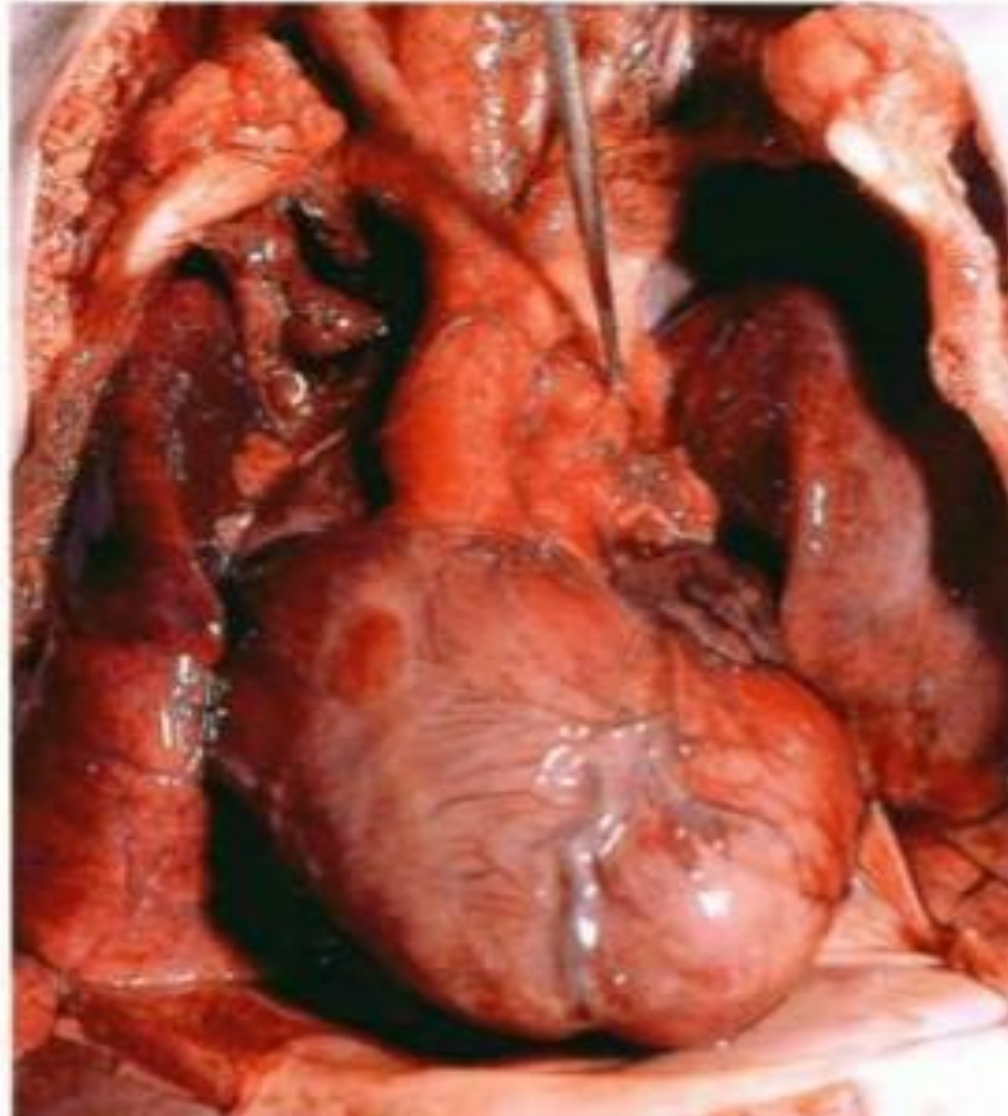

Defect of interventricular septum



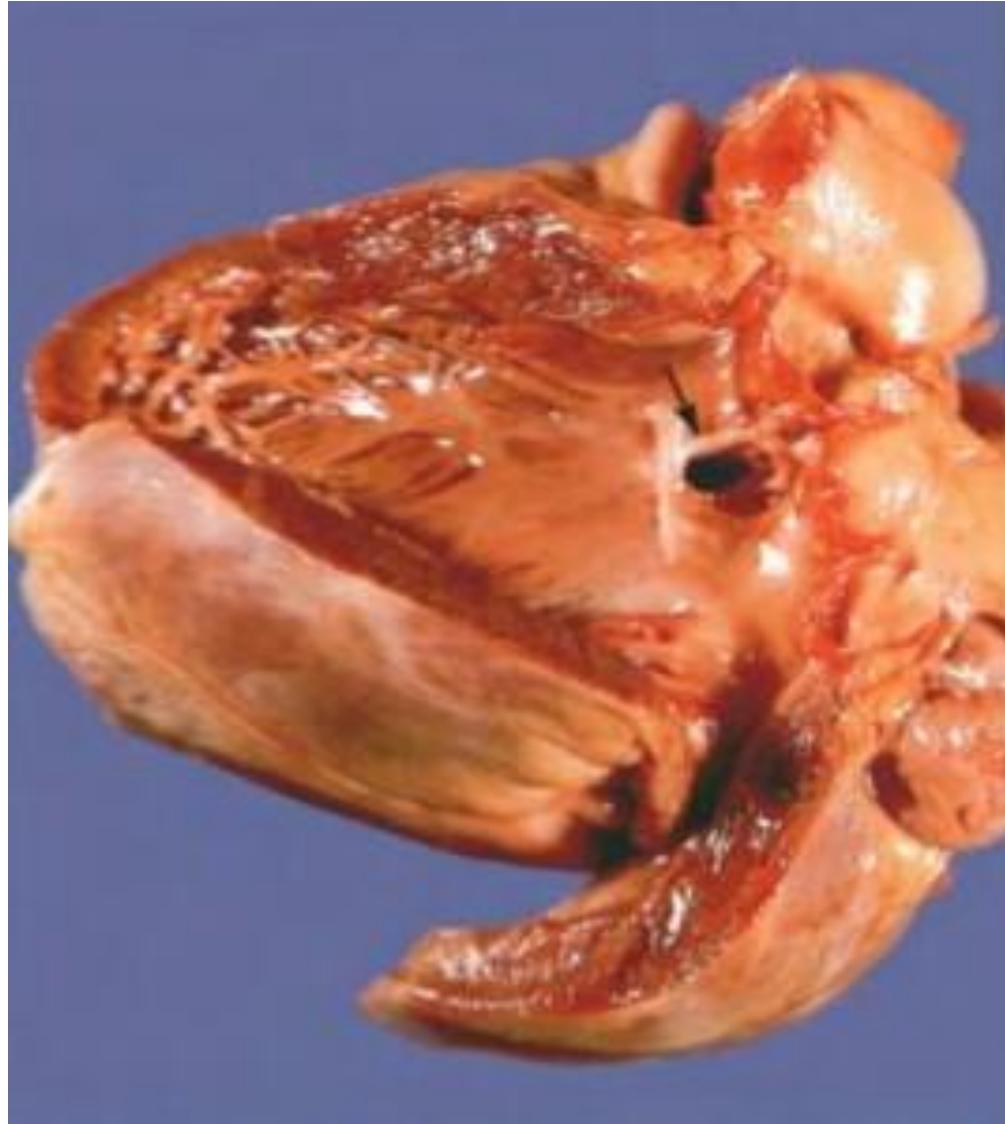

Atrial septal defect



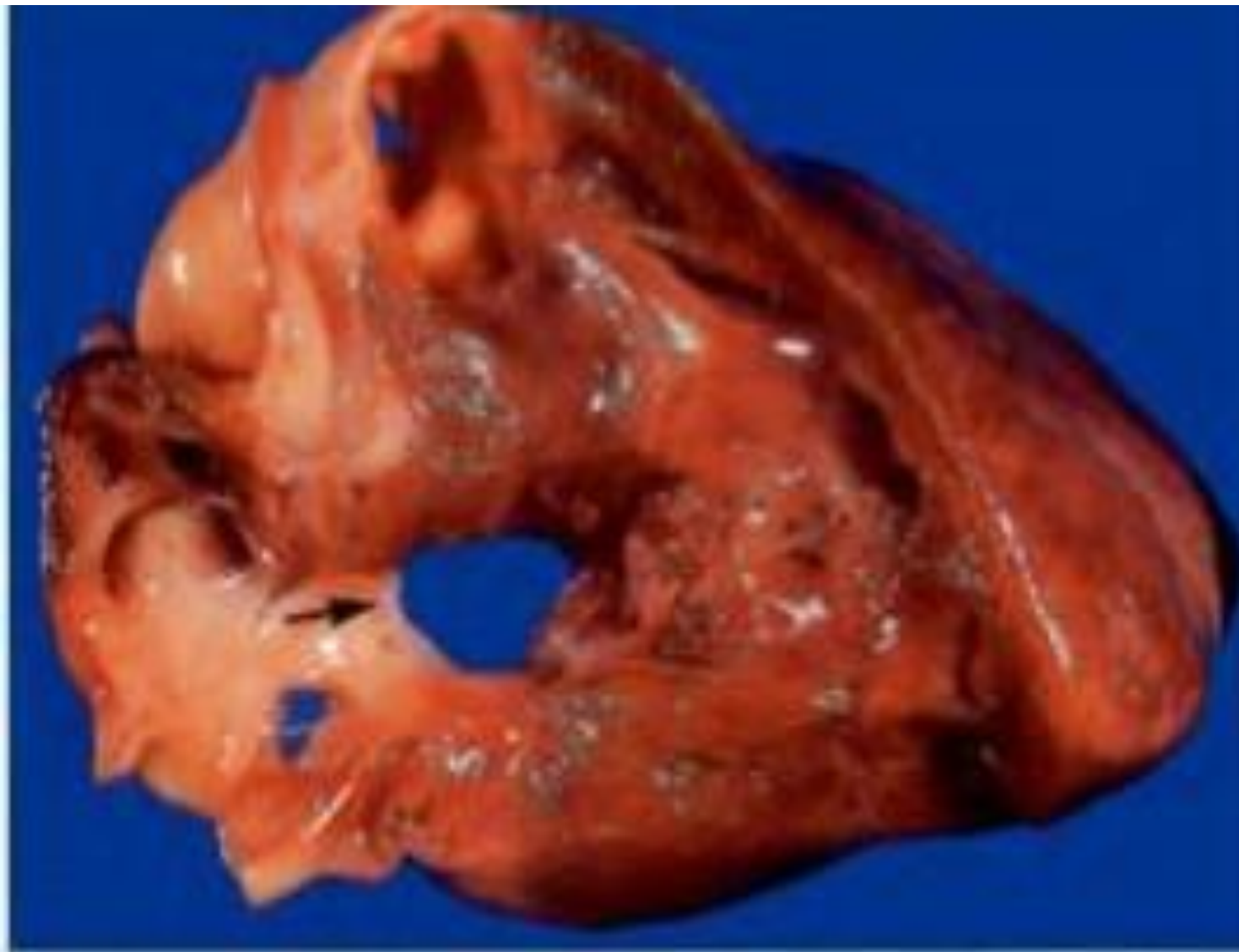

atrial septal defect plus a cleft in the anterior cusp of the mitral valve



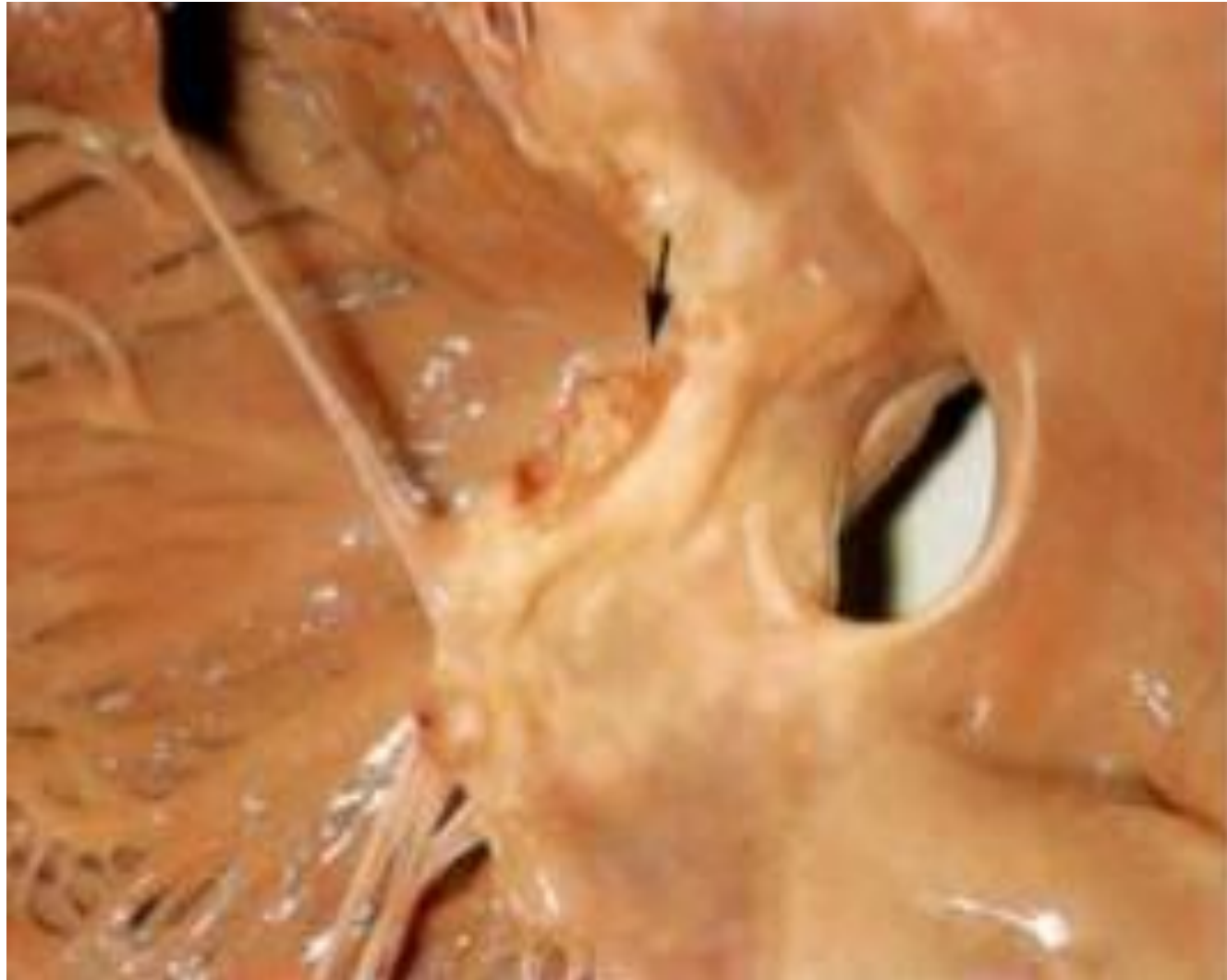

Fibroelastosis of the left ventricle

