Кожа пальца



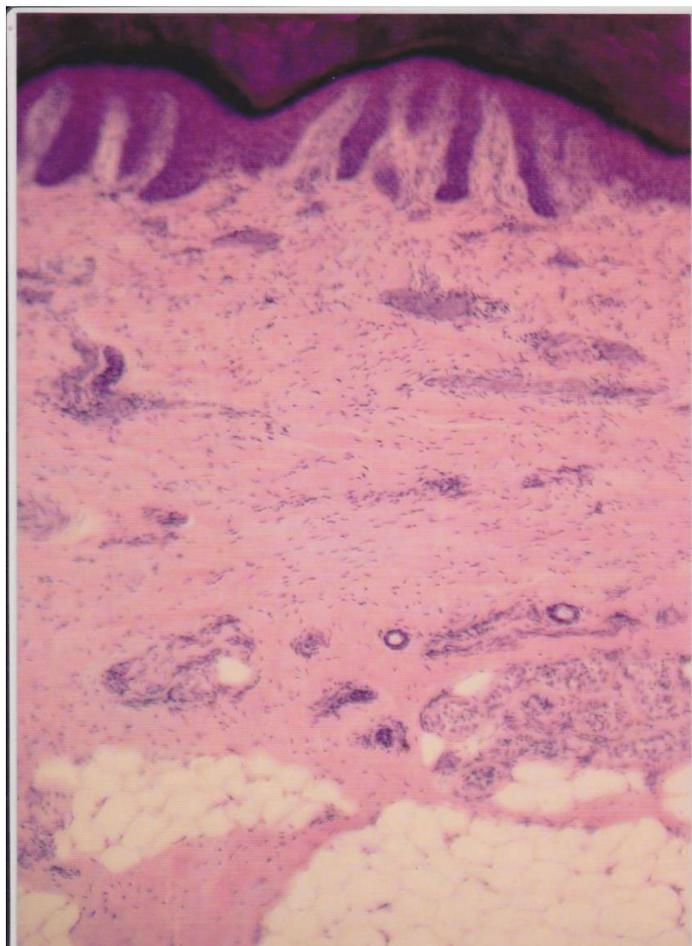

Кожа пальца



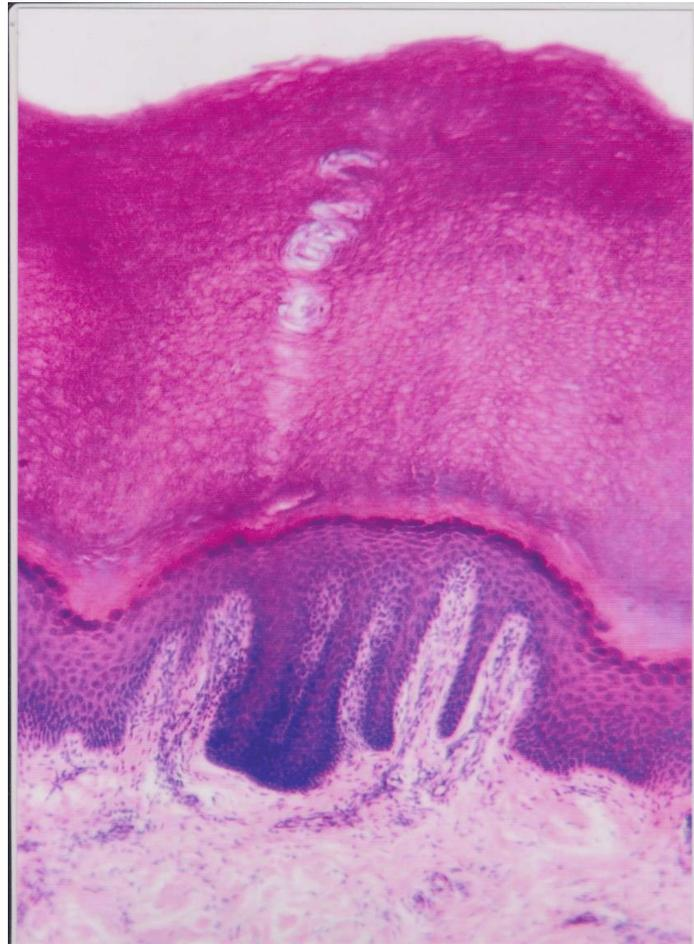

Кожа пальца



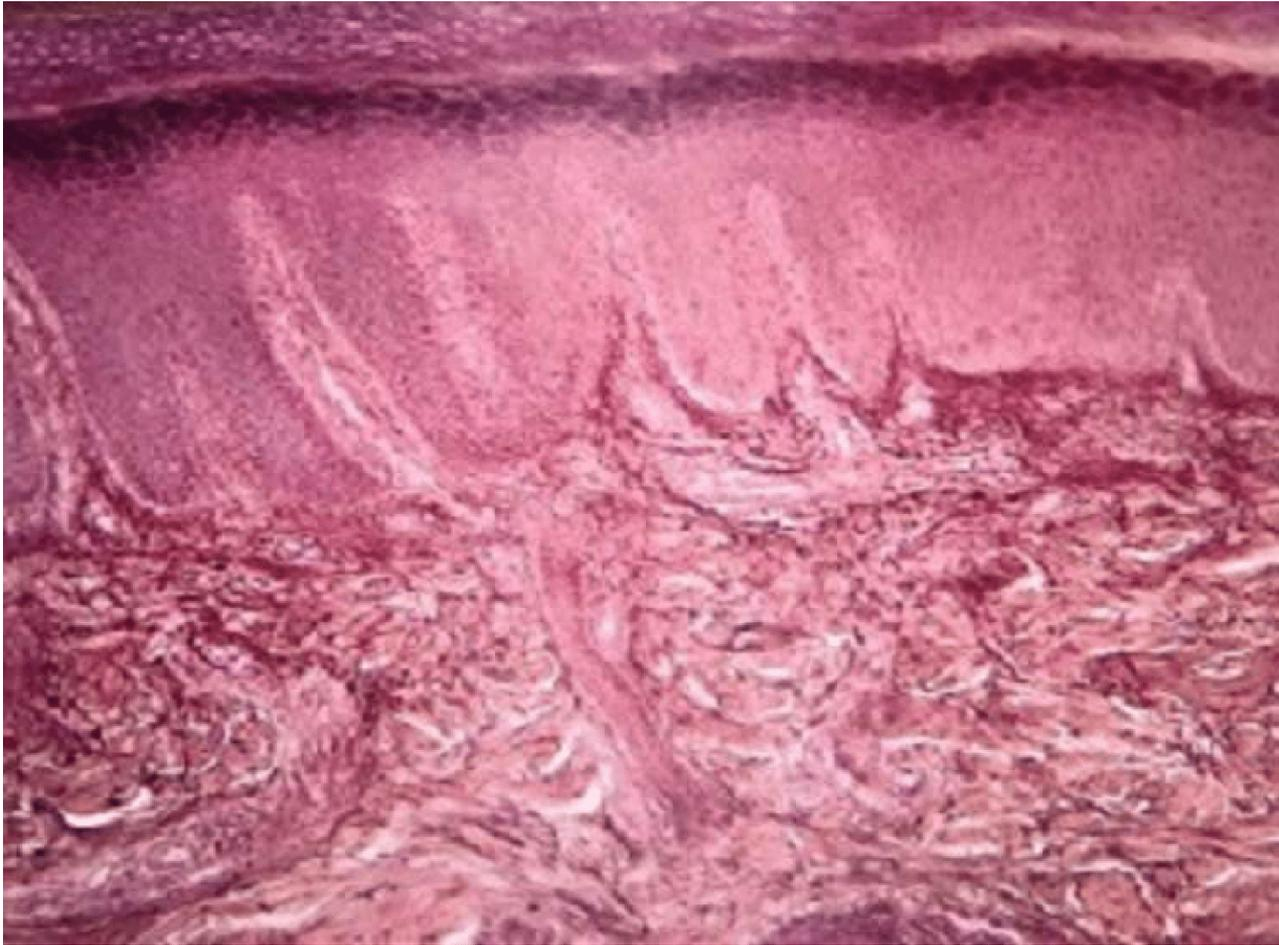

Кожа пальца



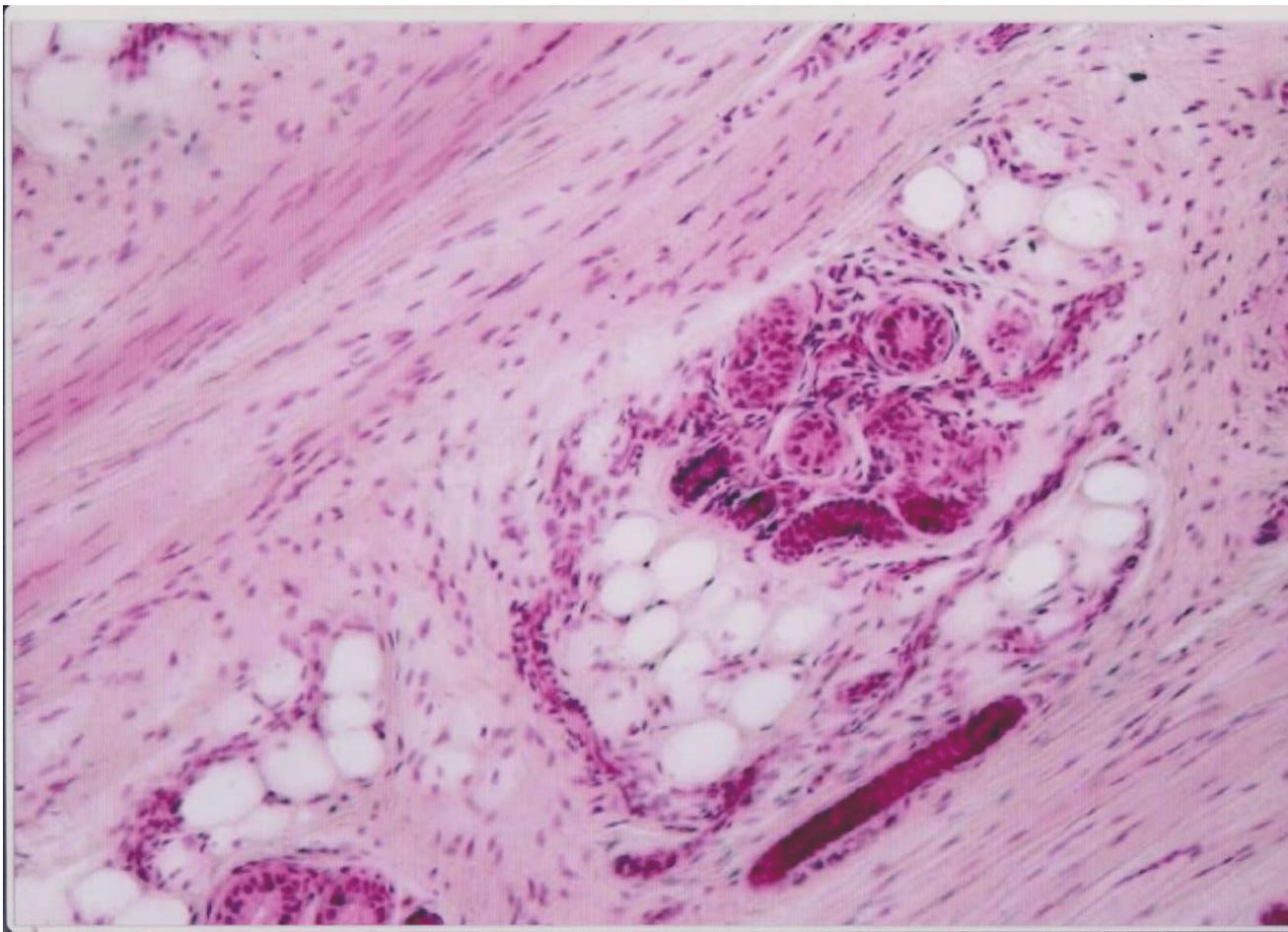

Кожа пальца с волосяным фолликулом

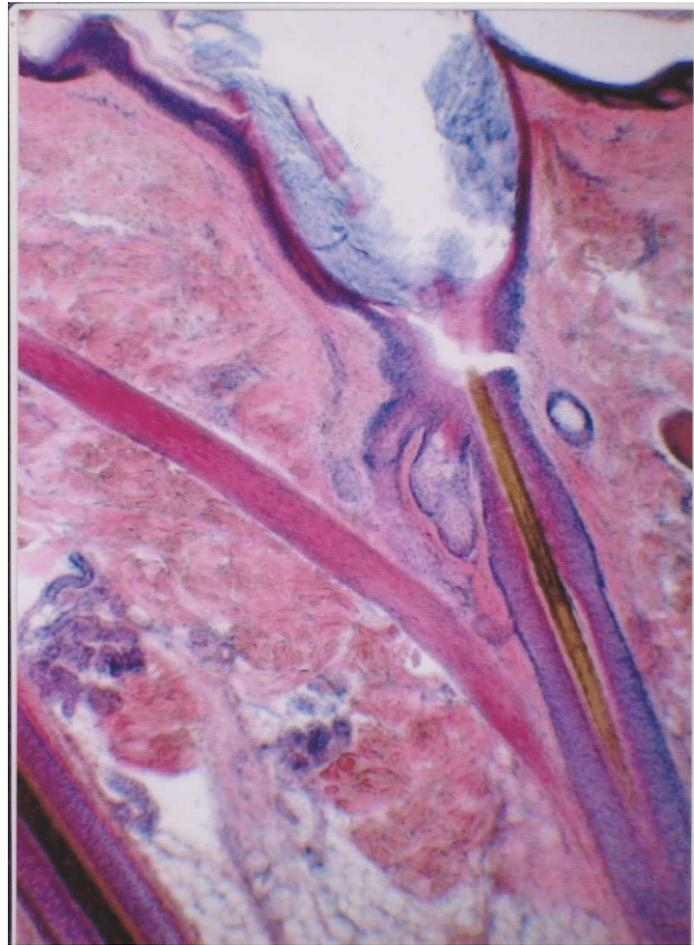

Кожа пальца с волосяным фолликулом



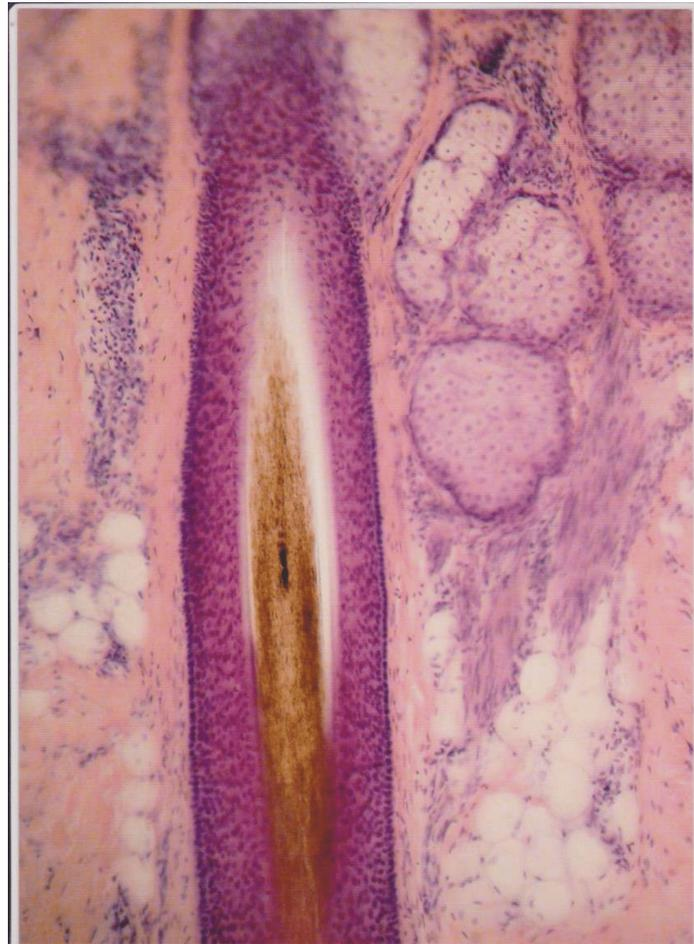

Волосяной фолликул







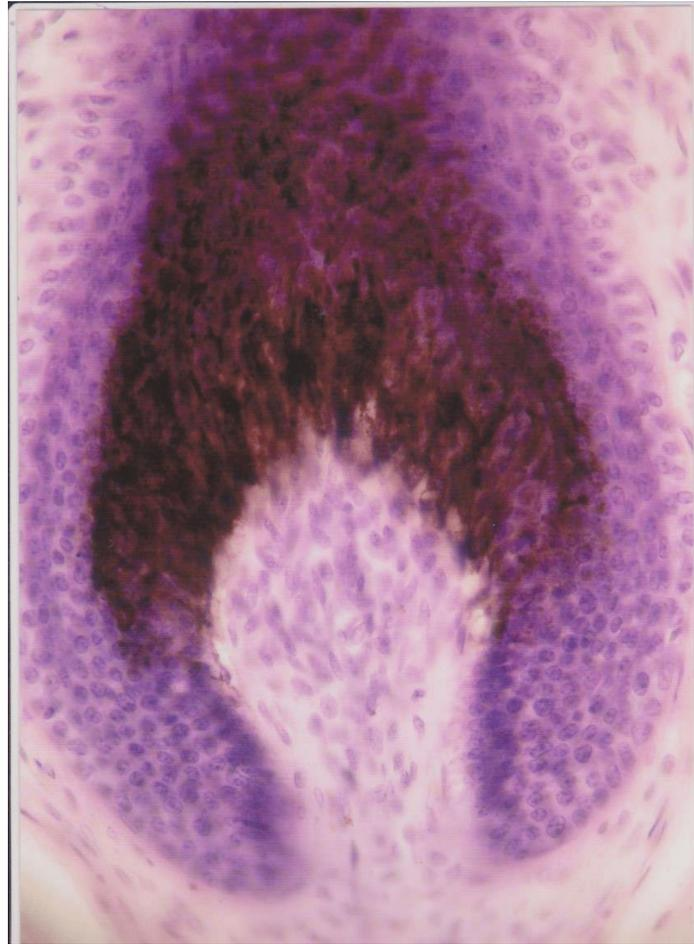

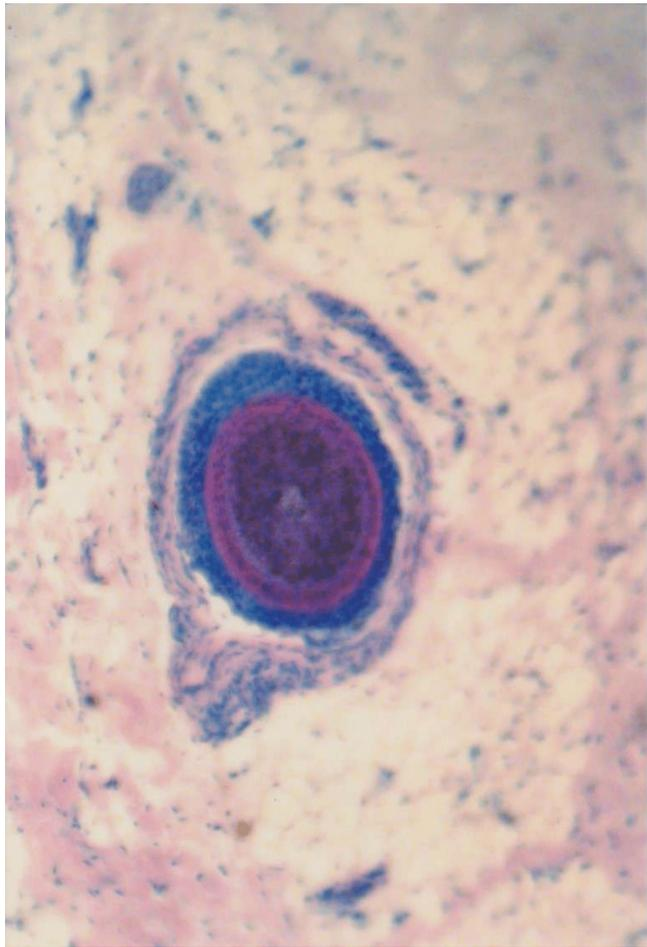

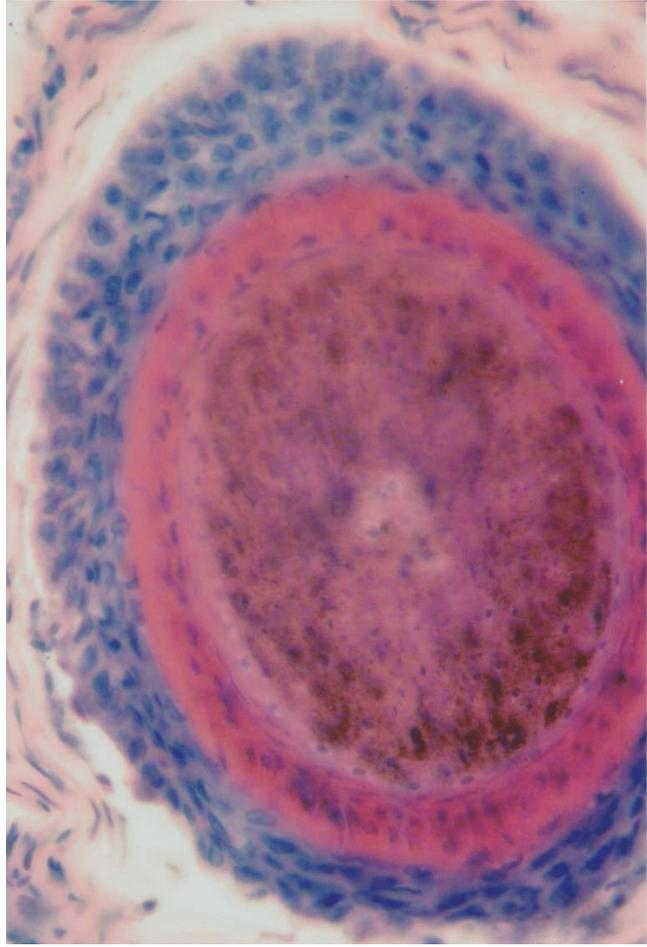

Лактирующая молочная железа

