МУЖСКИЕ ПОЛОВЫЕ ОРГАНЫ



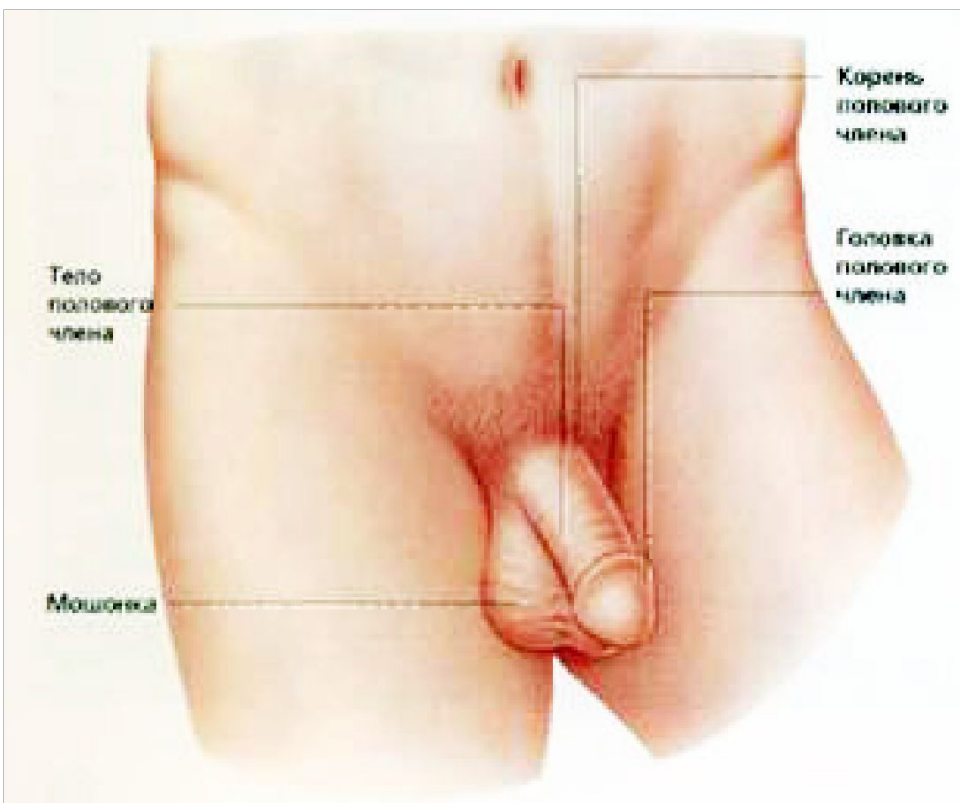

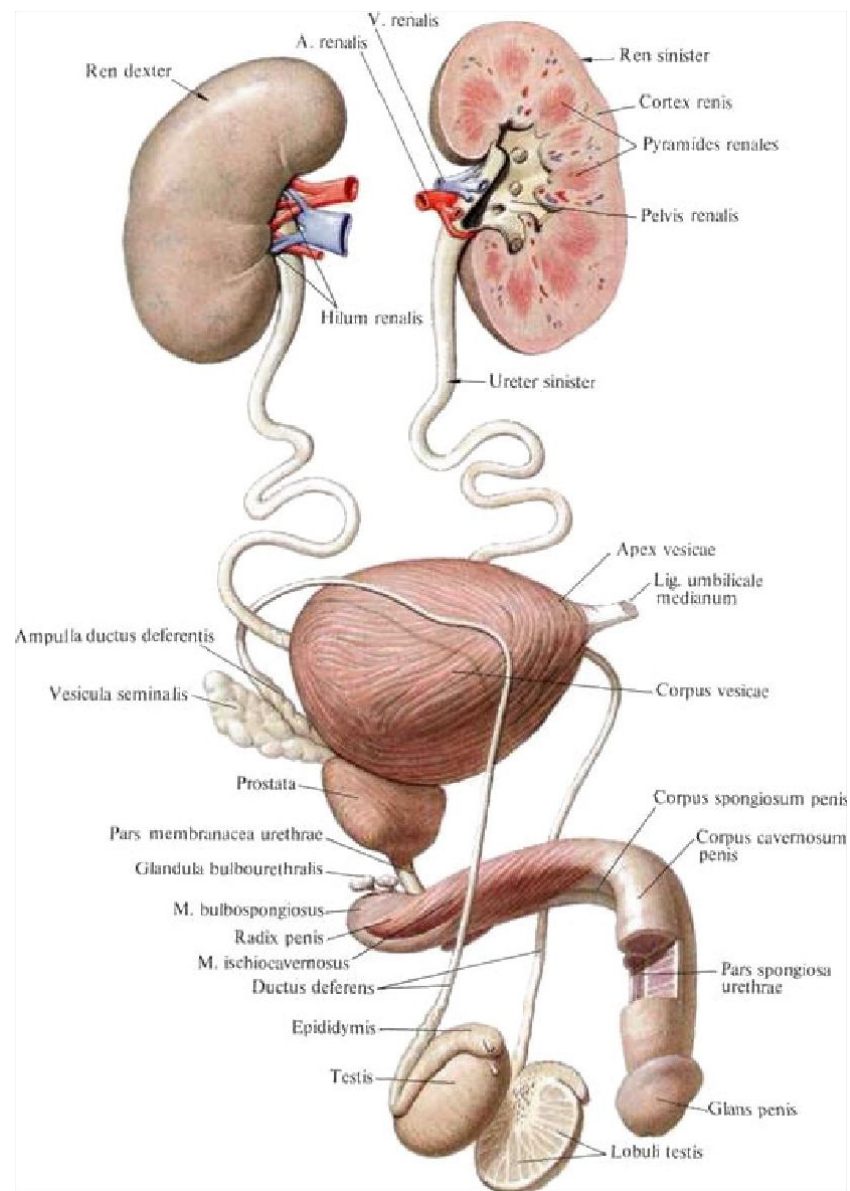

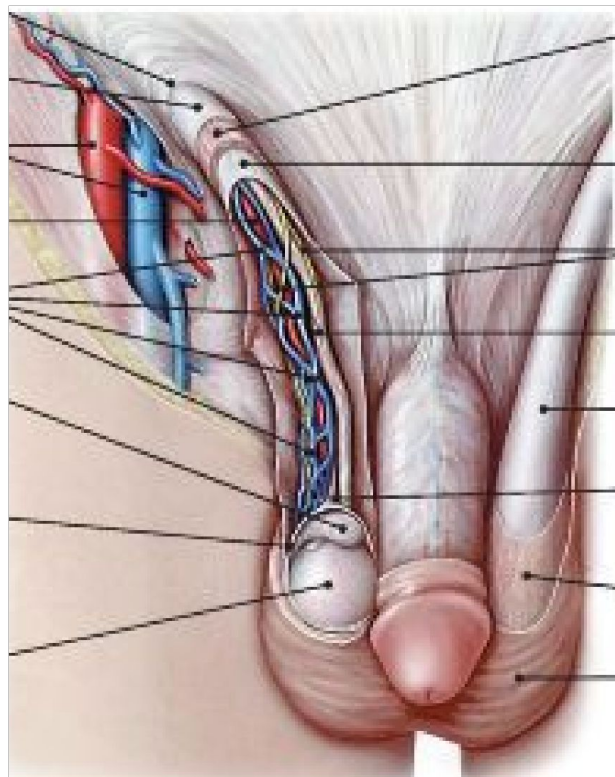

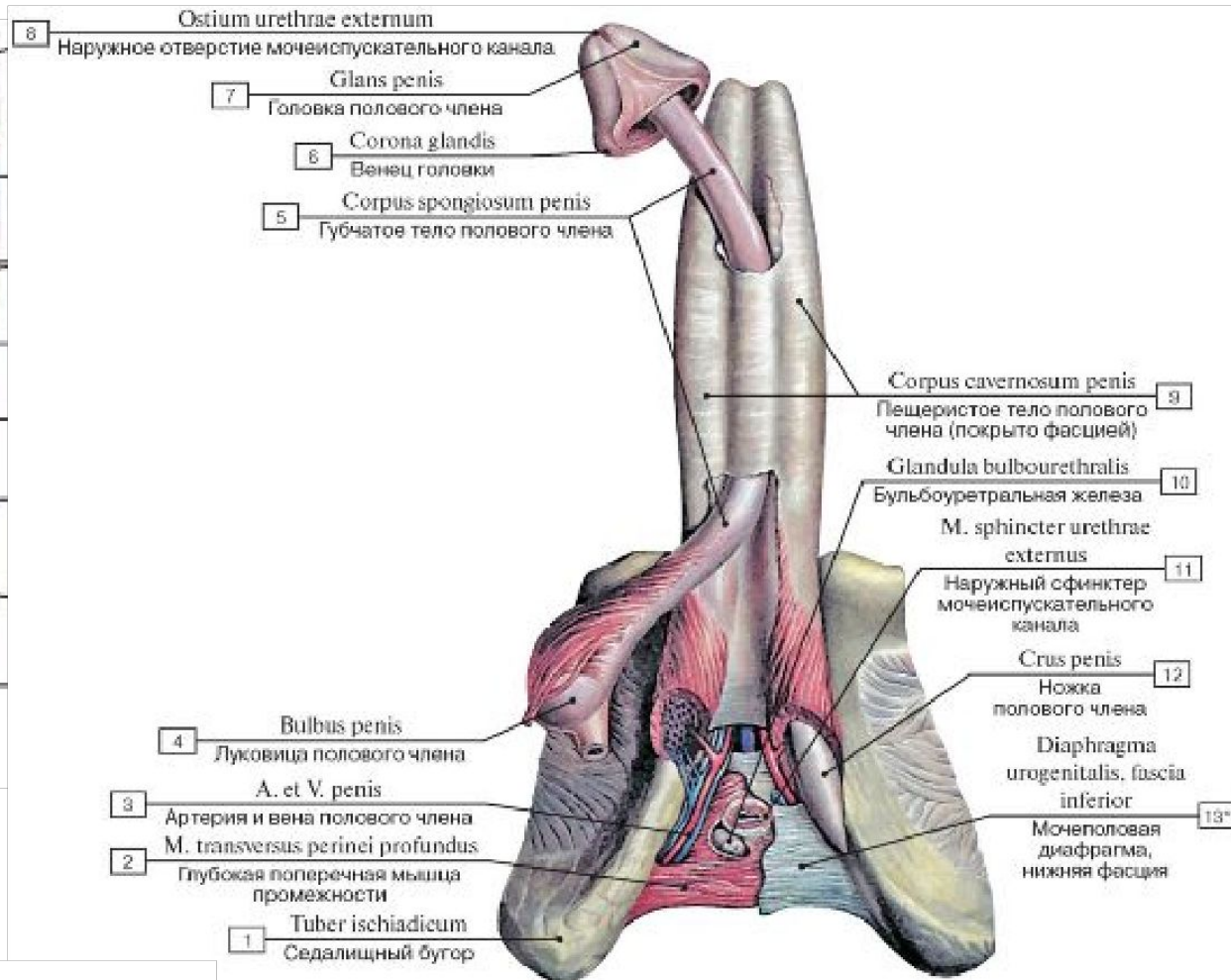

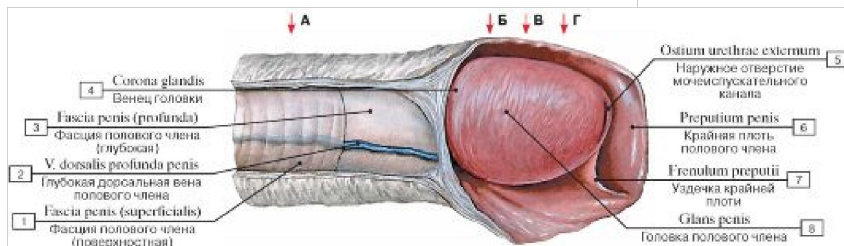

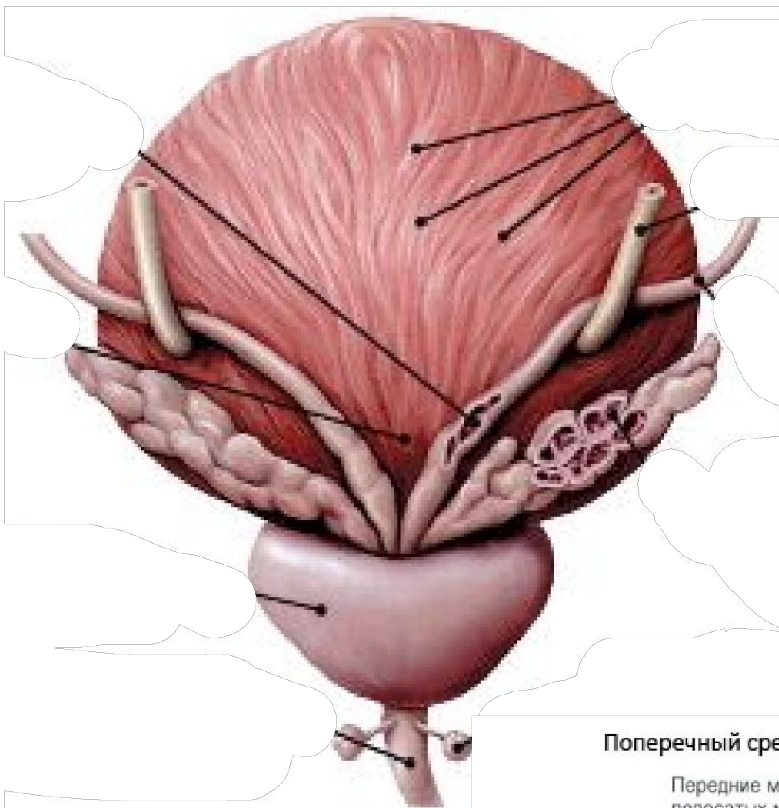

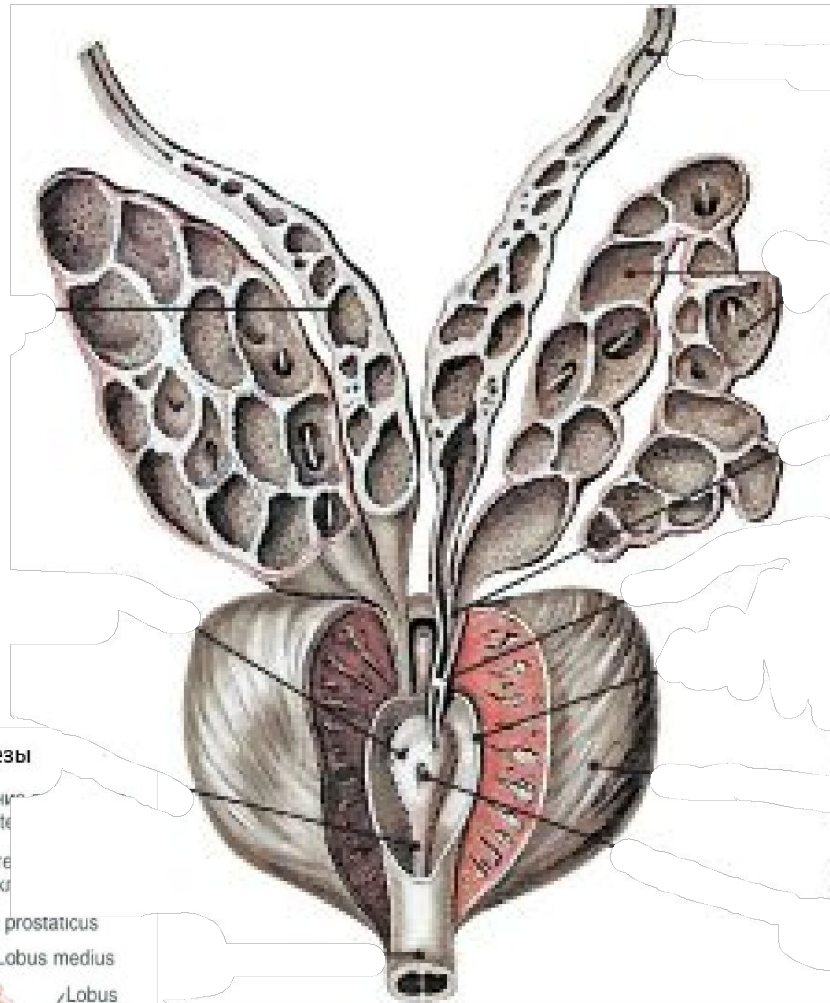

Поперечный срез предстательной железы



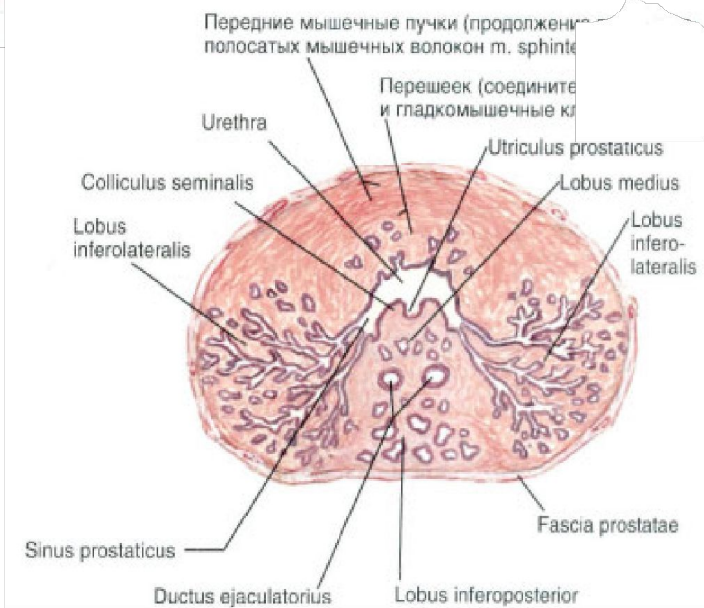

Предстательная железа и семенные пузырьки (фронтальный срез)



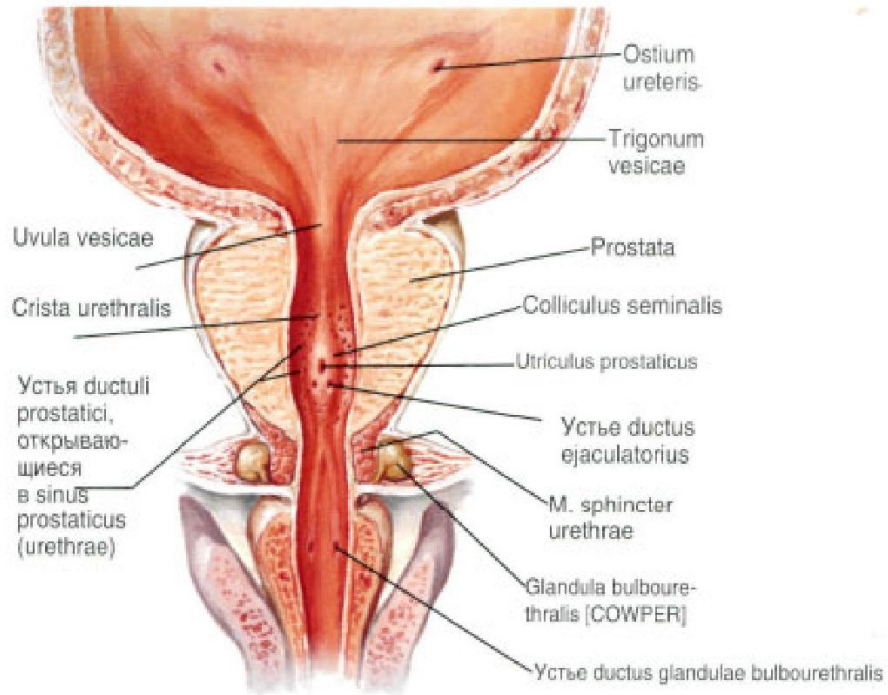

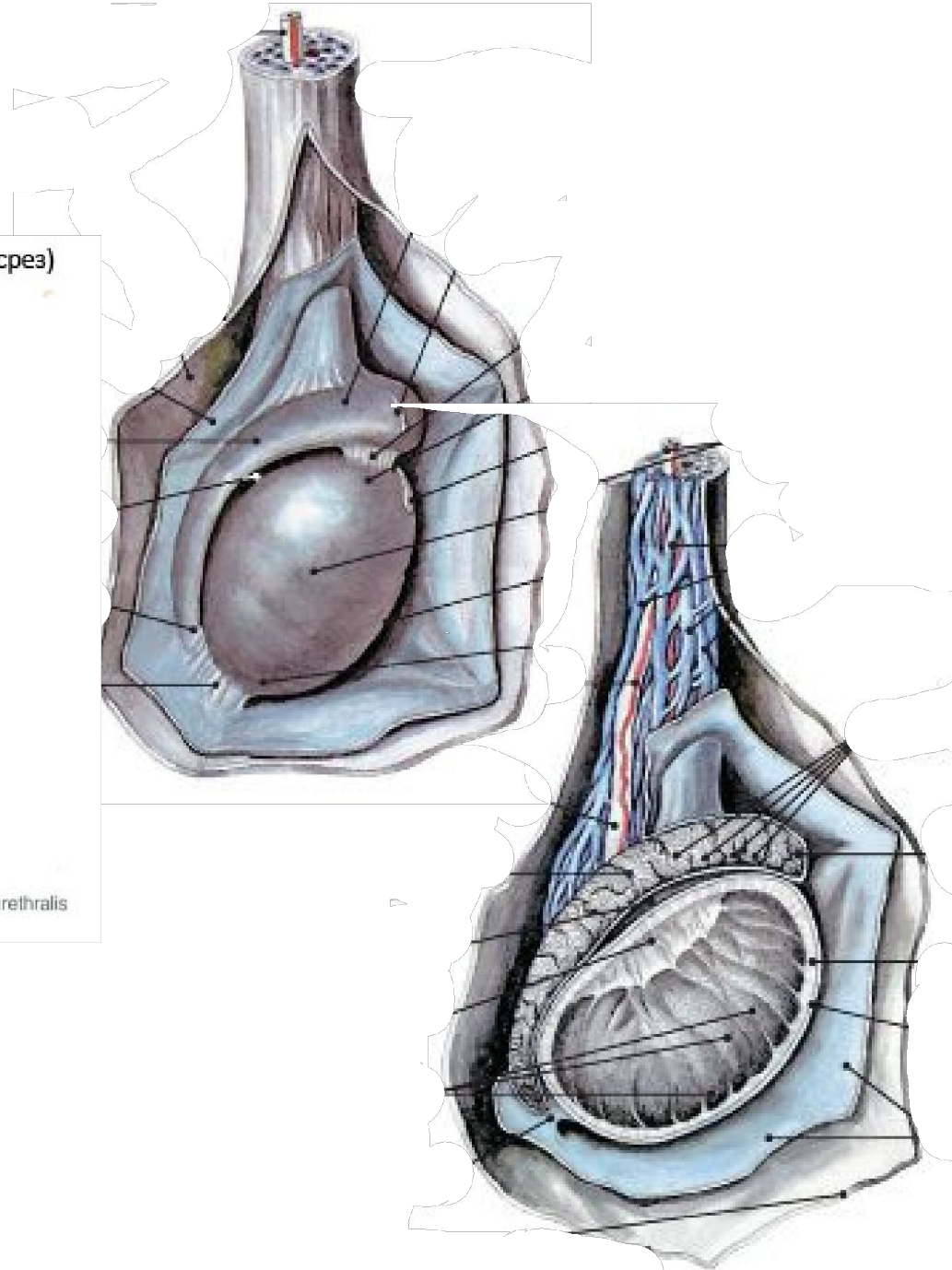

Яичко, придаток яичка и семявыносящий проток



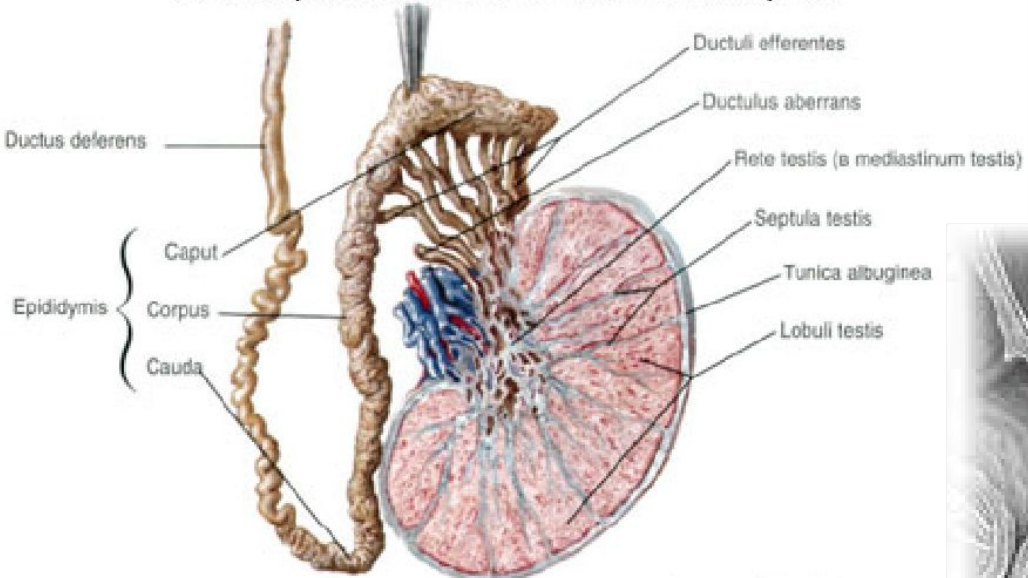

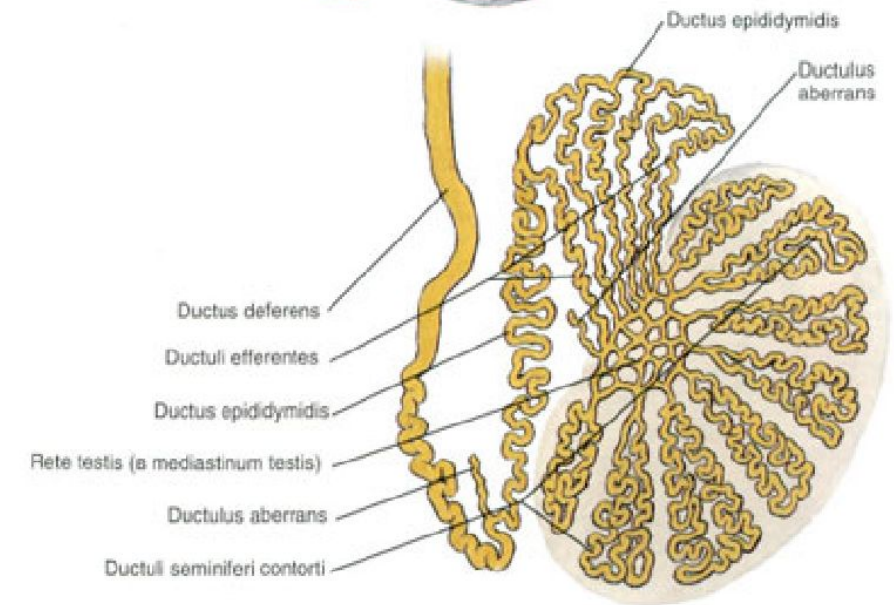

Схема

