# . Стенка сердца

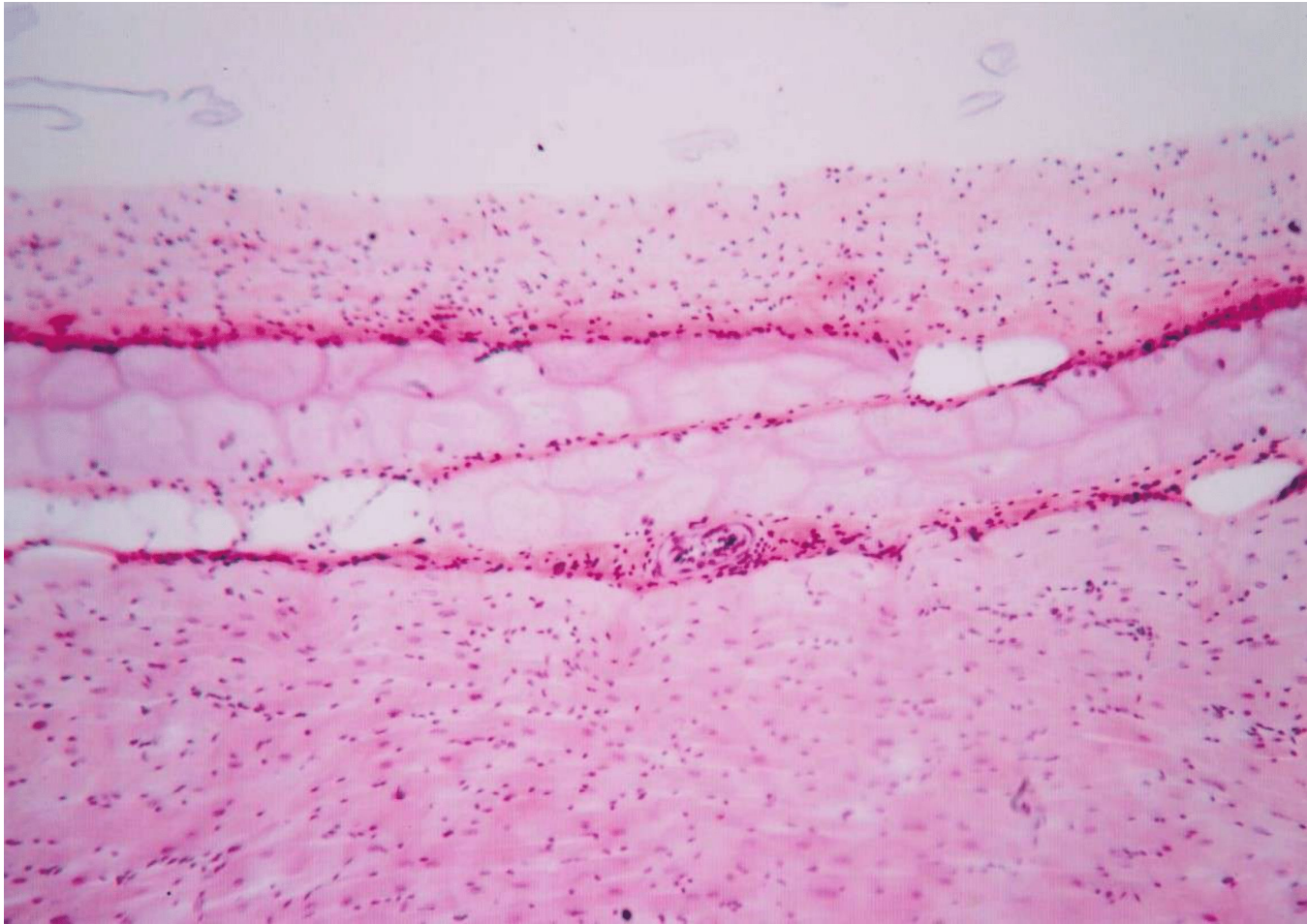

# Лимфатический узел

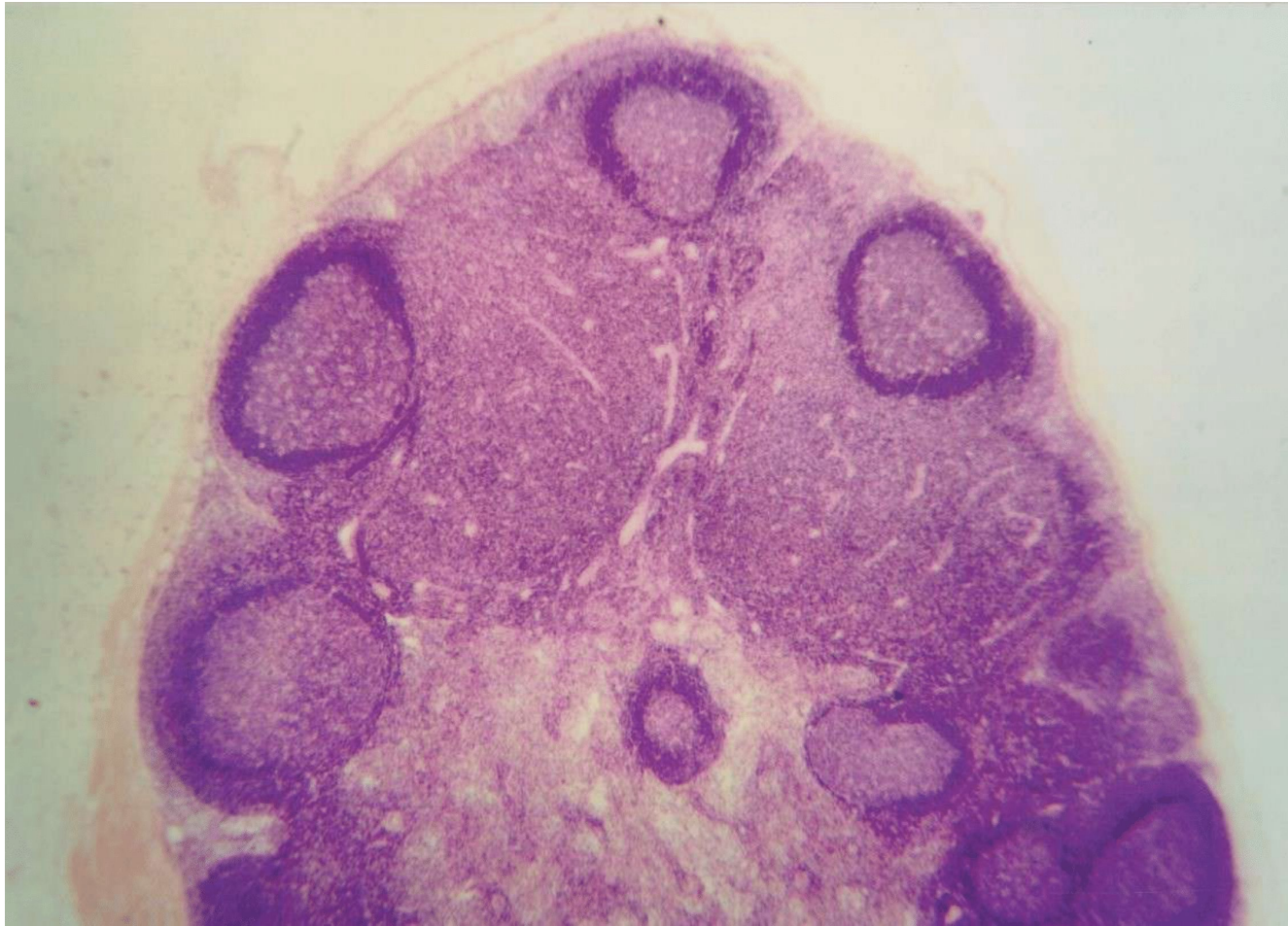

# Лимфатический узел

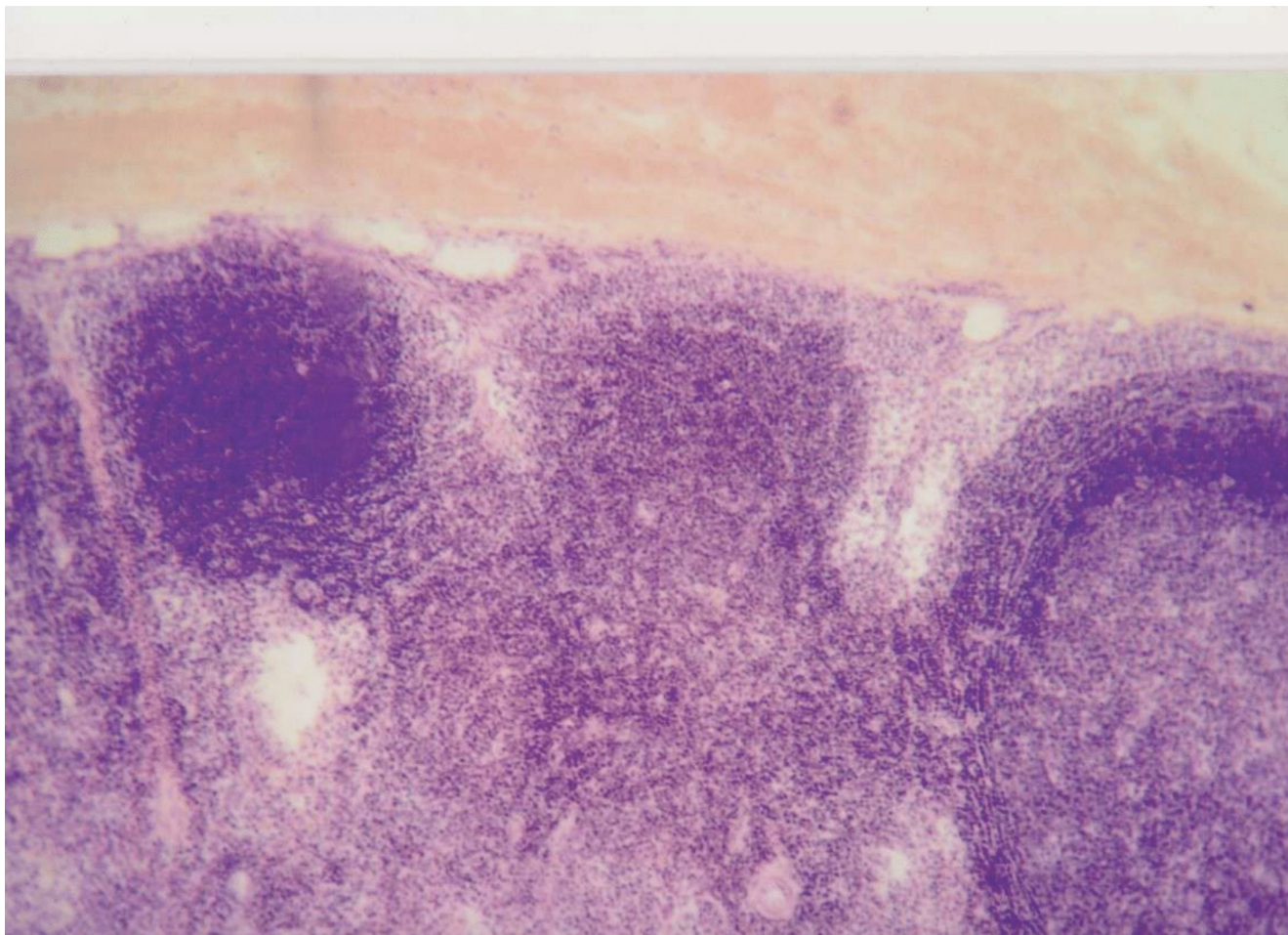

# Лимфатический узел

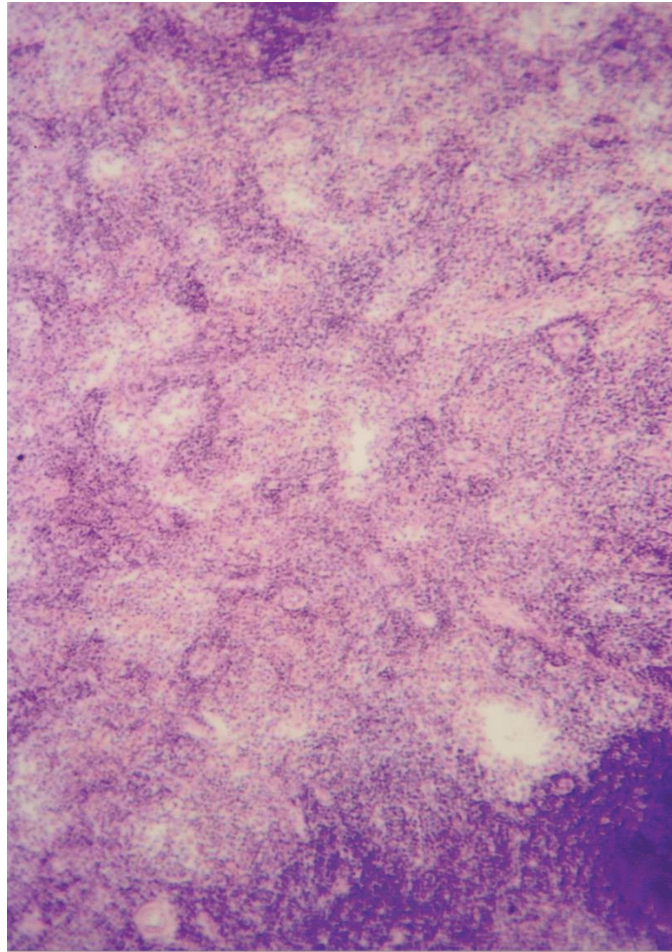

# Селезенка

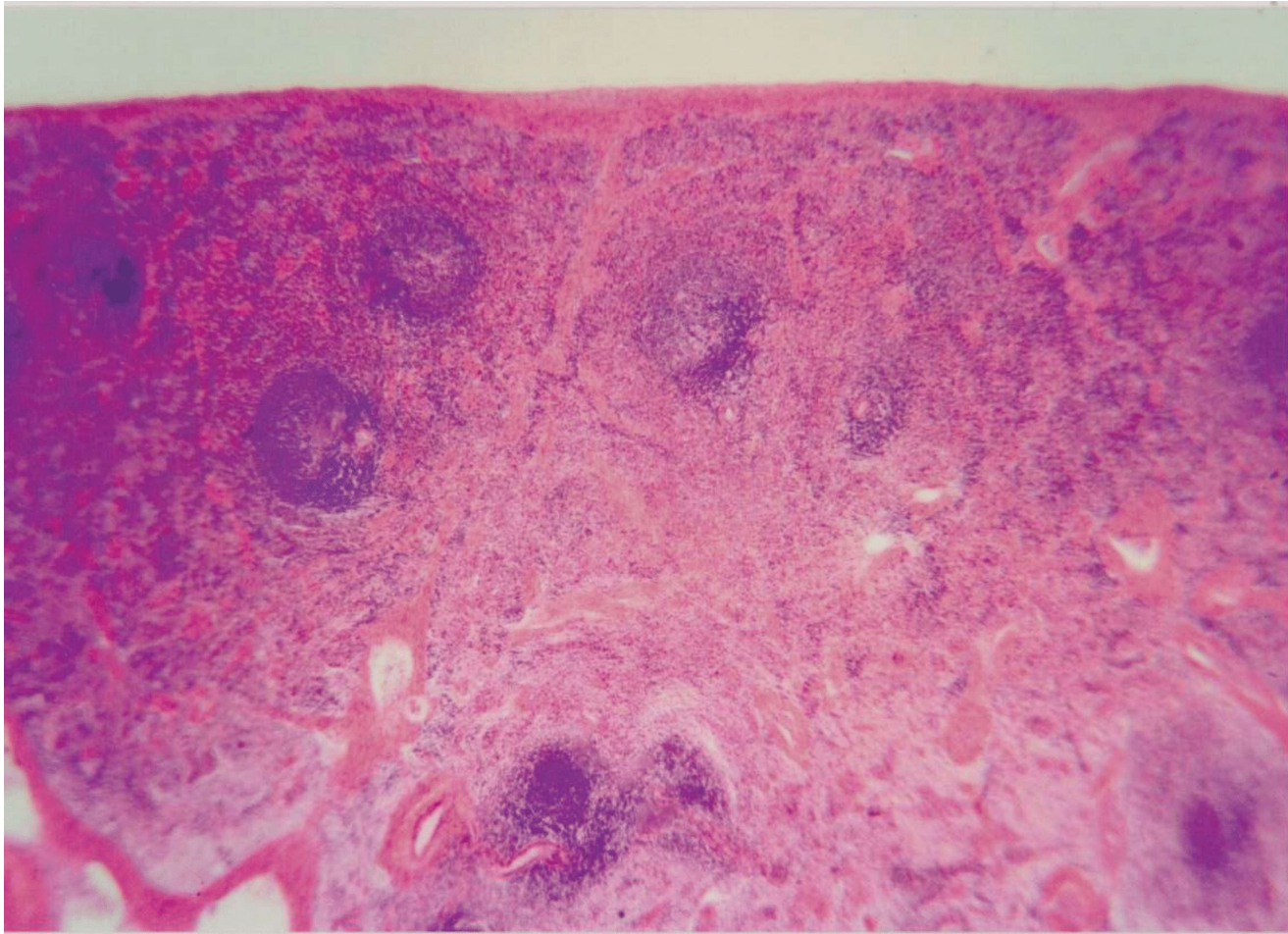

# Селезенка

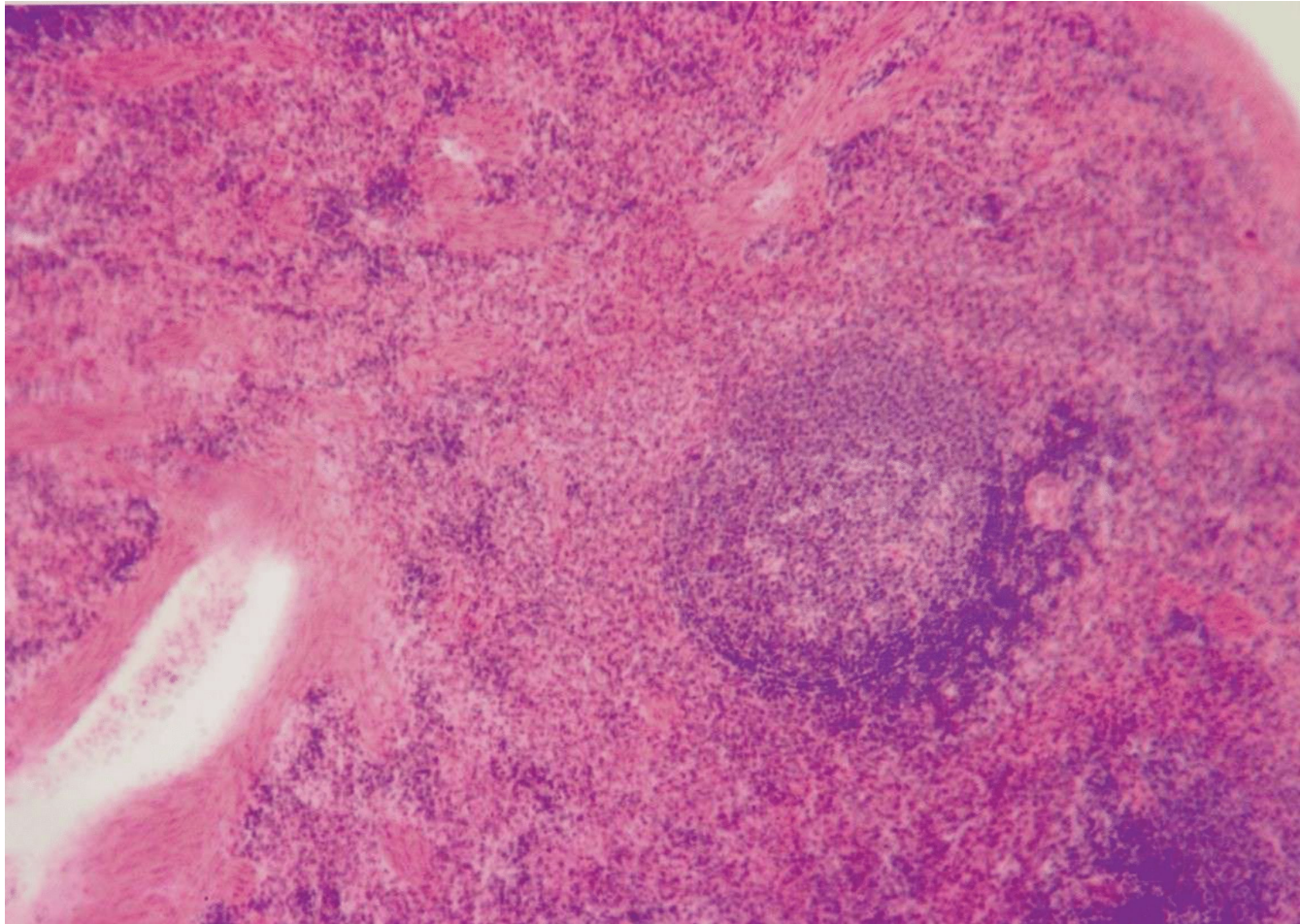

# Селезенка

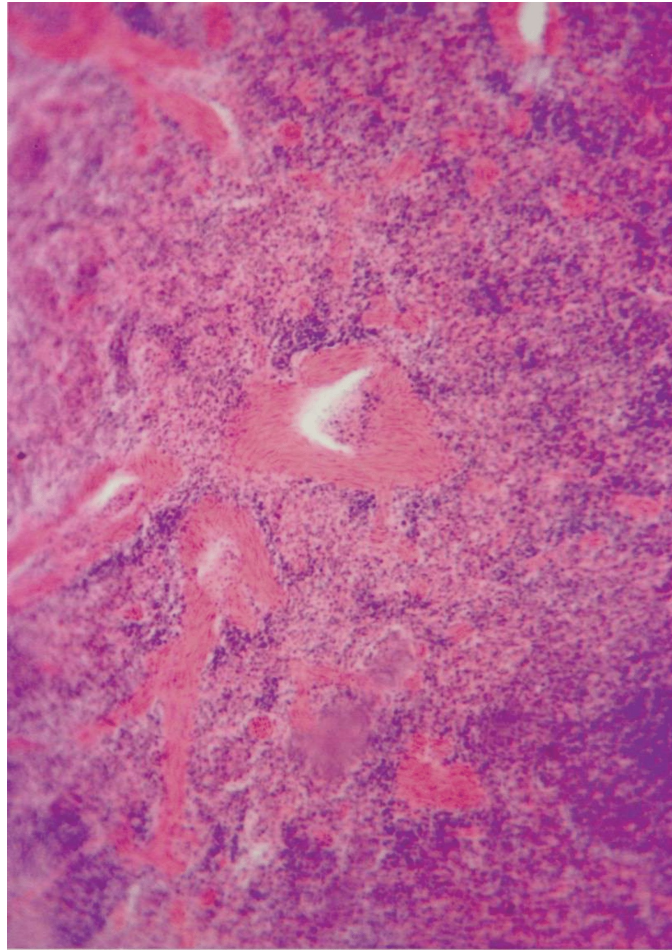

# Селезенка





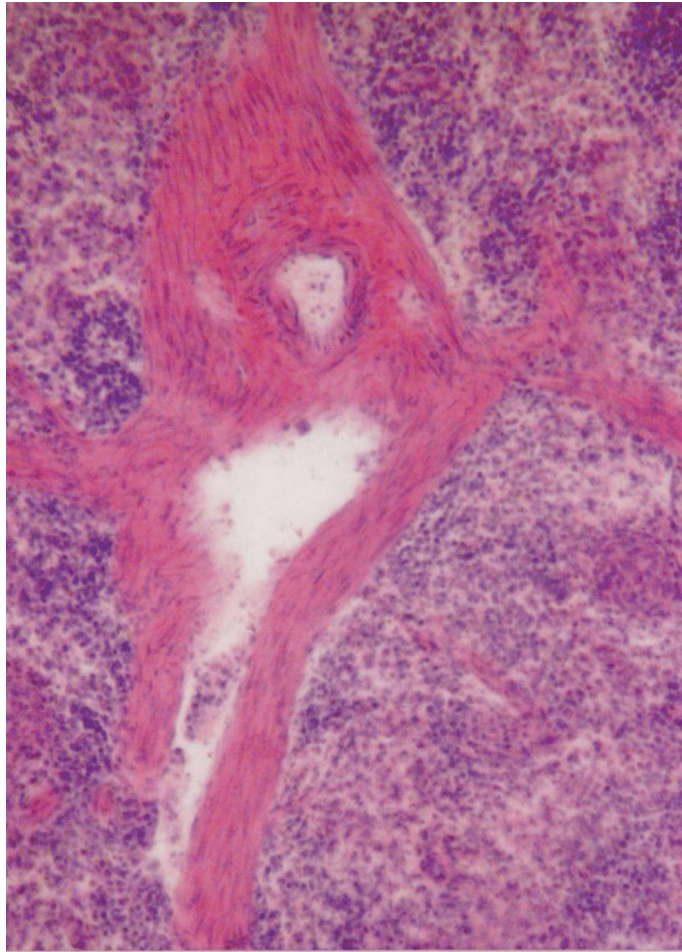

# Красный костный мозг



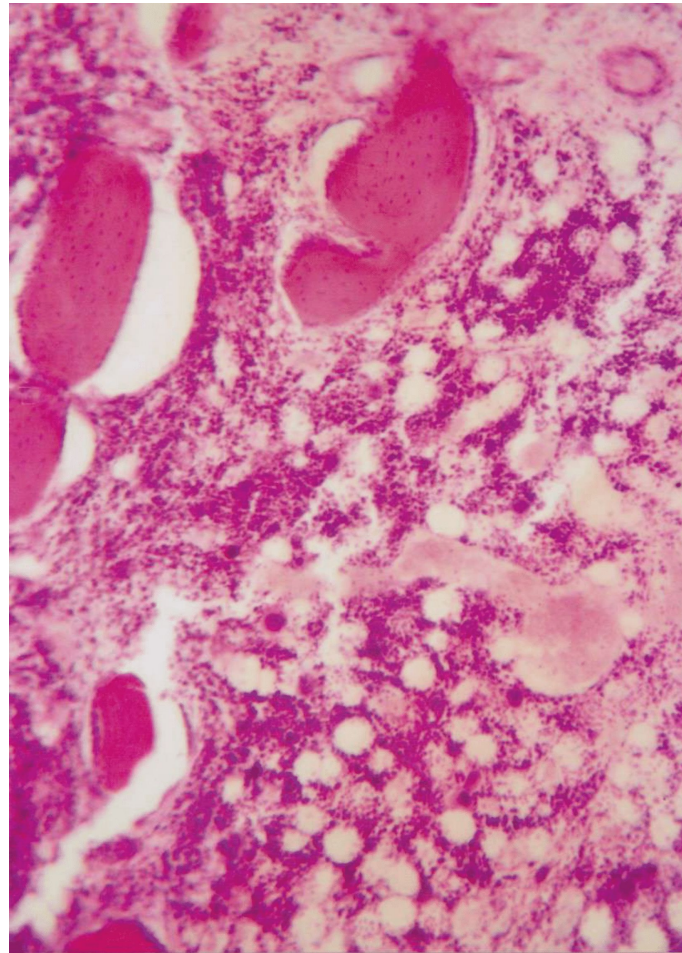

# Красный костный мозг

