



Павловск

Кафедра анатомии человека имени профессора М.Г.Привеса

Функциональная анатомия мышц туловища

Доцент М.В.НИКИТИН





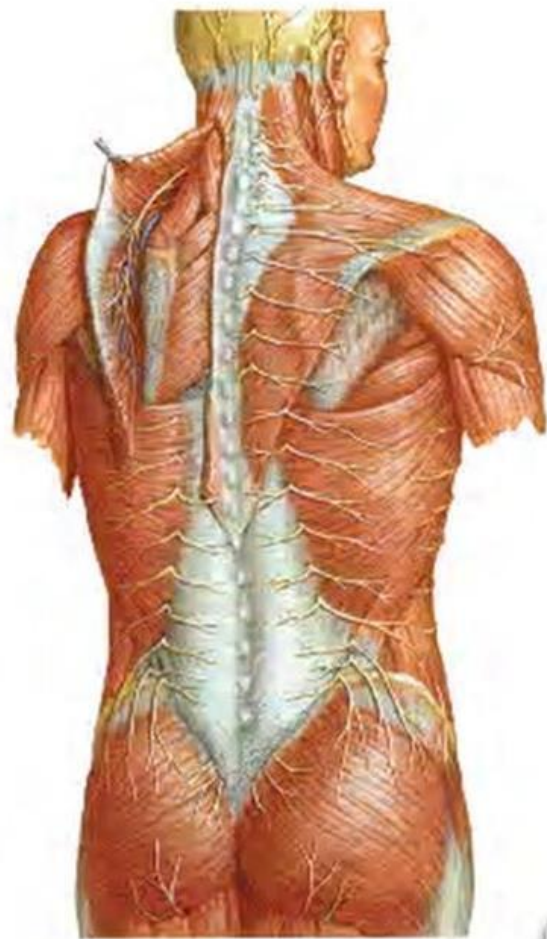

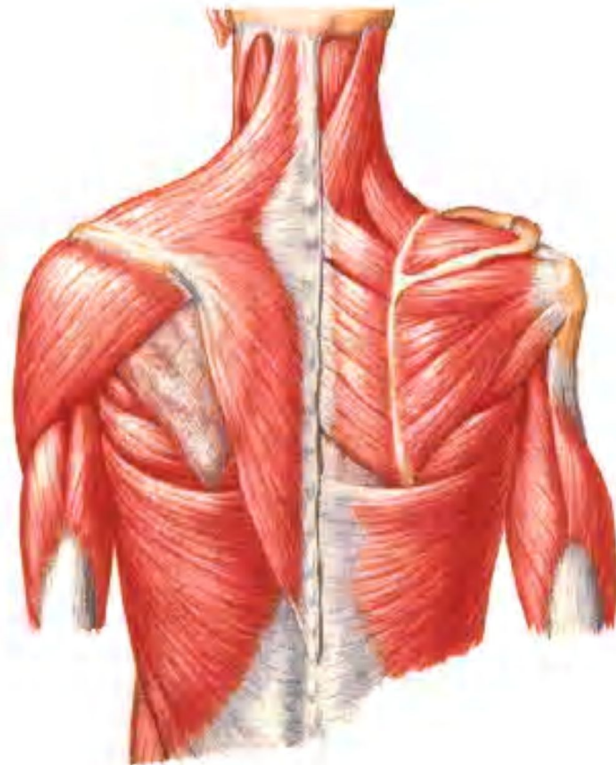

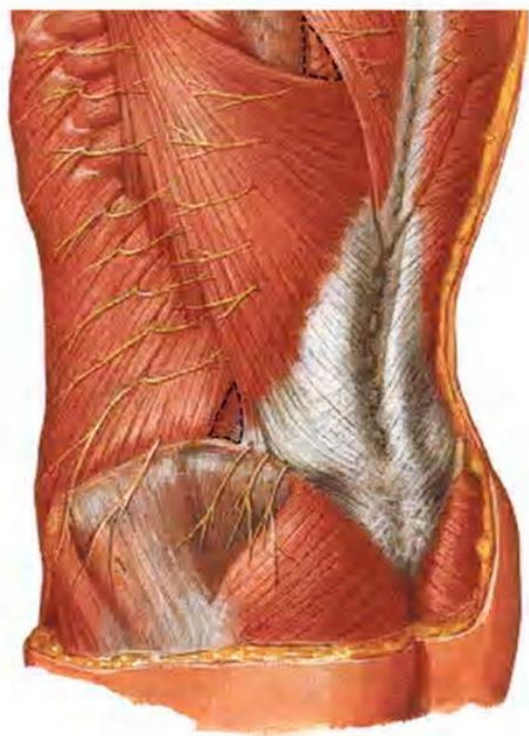

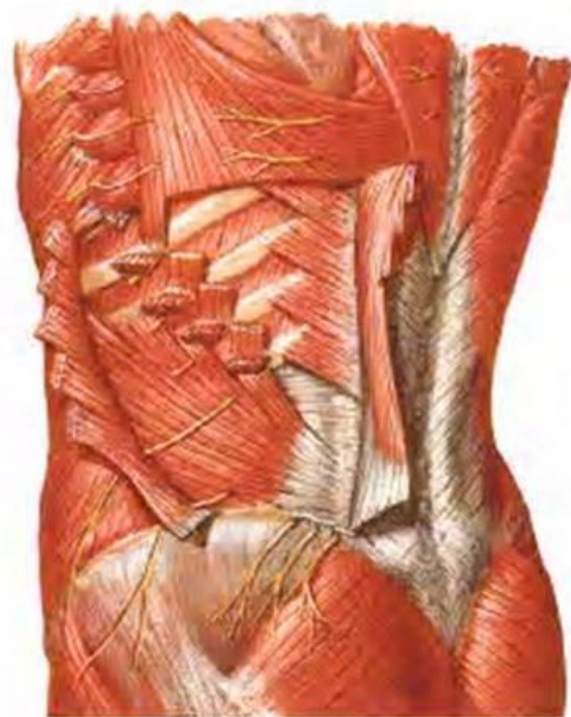

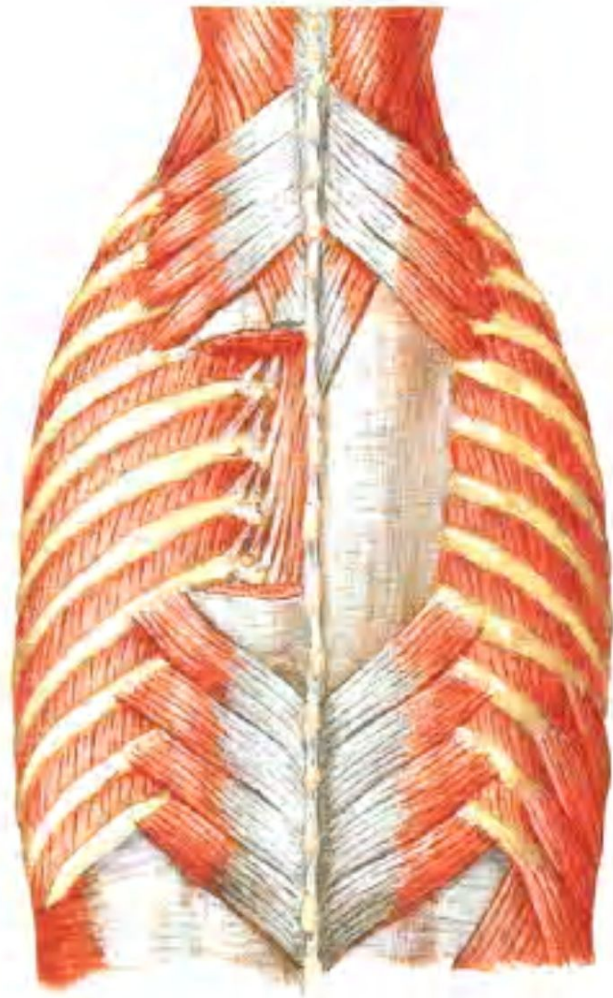

FIG. 1. The intercostal muscles and internal intercostal muscles.

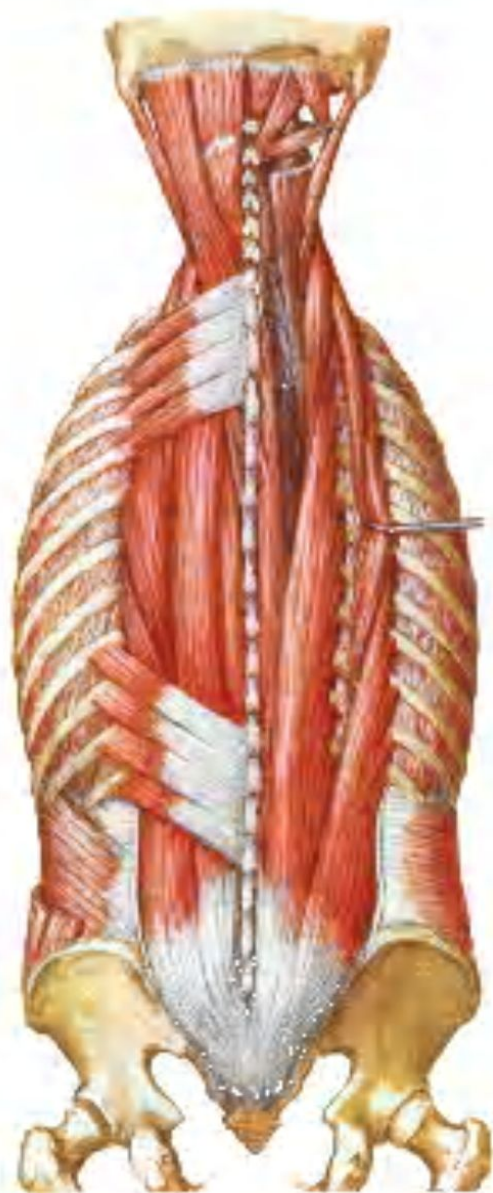

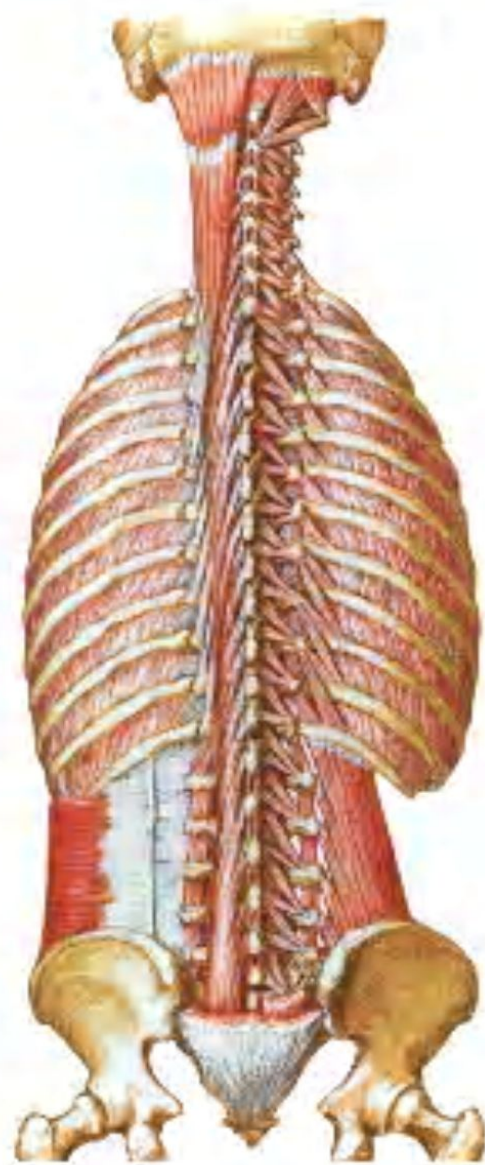

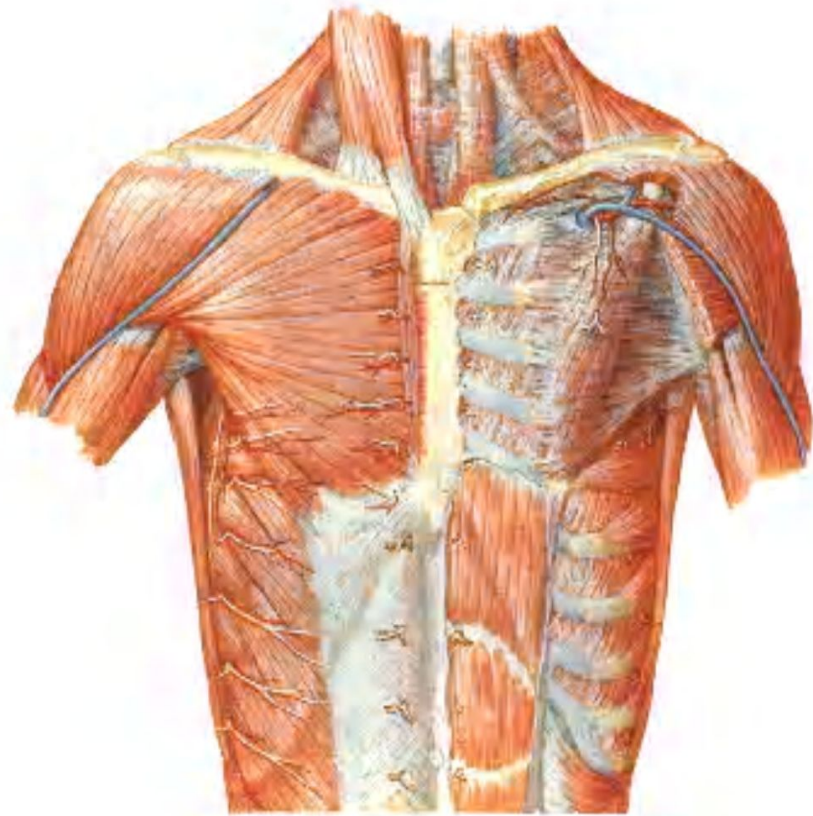

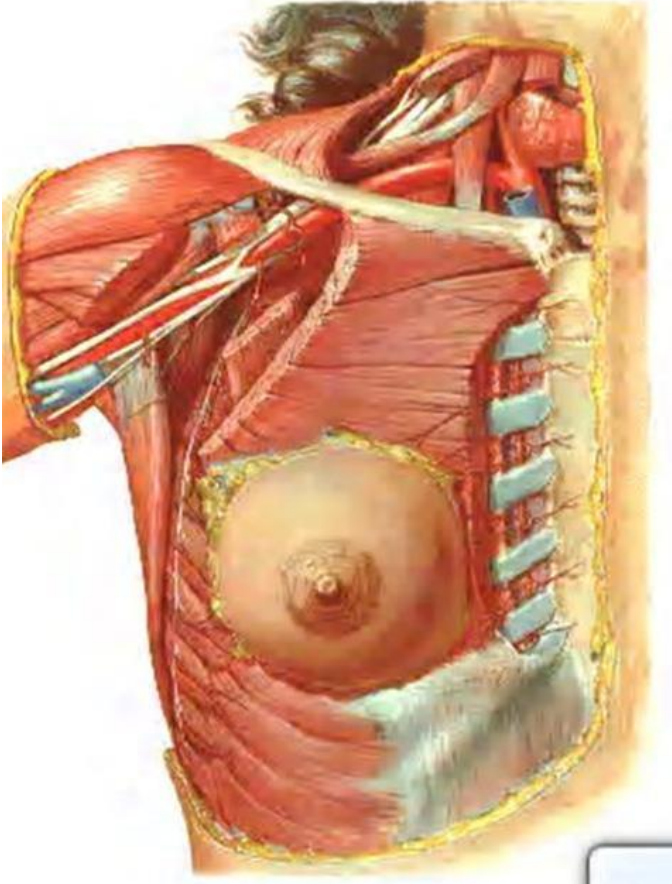

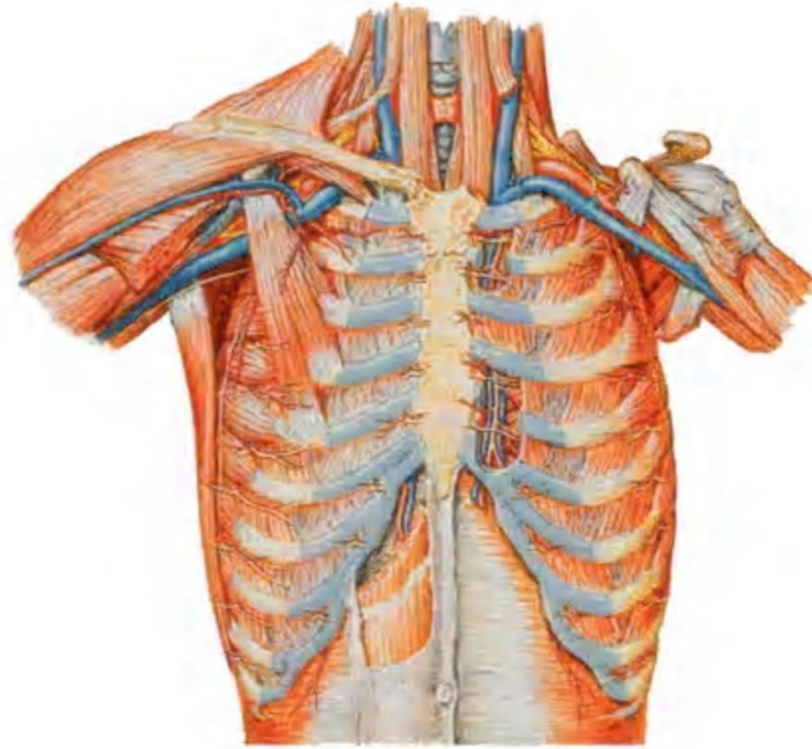

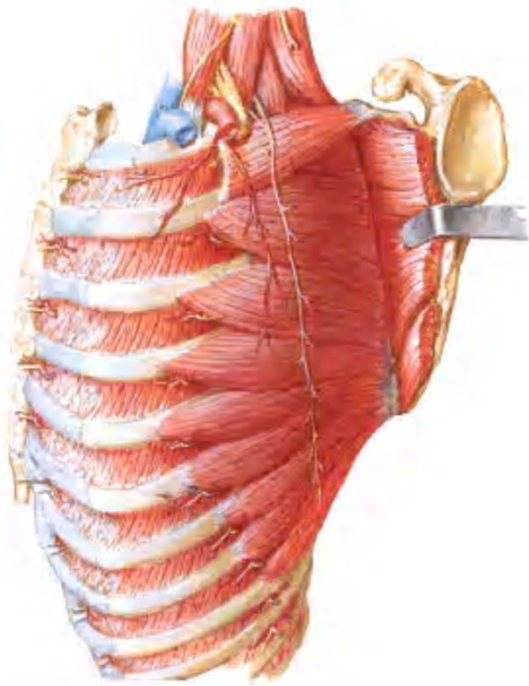

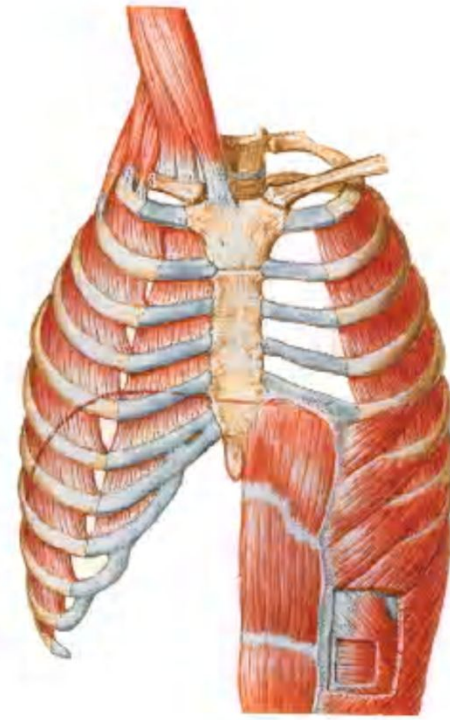

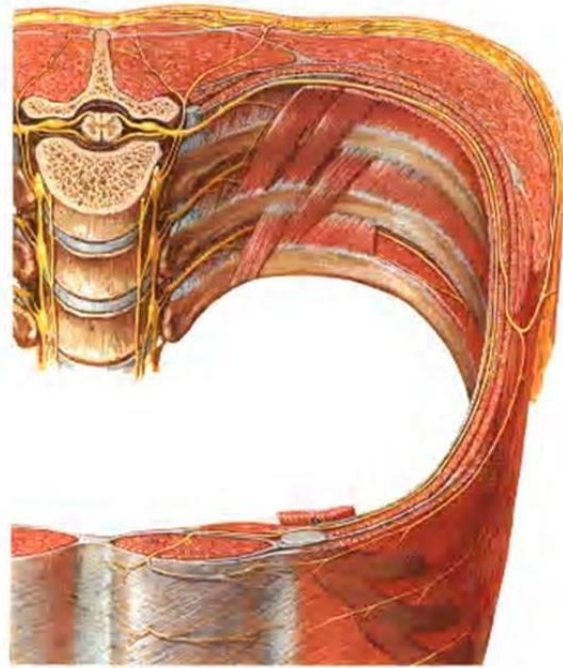

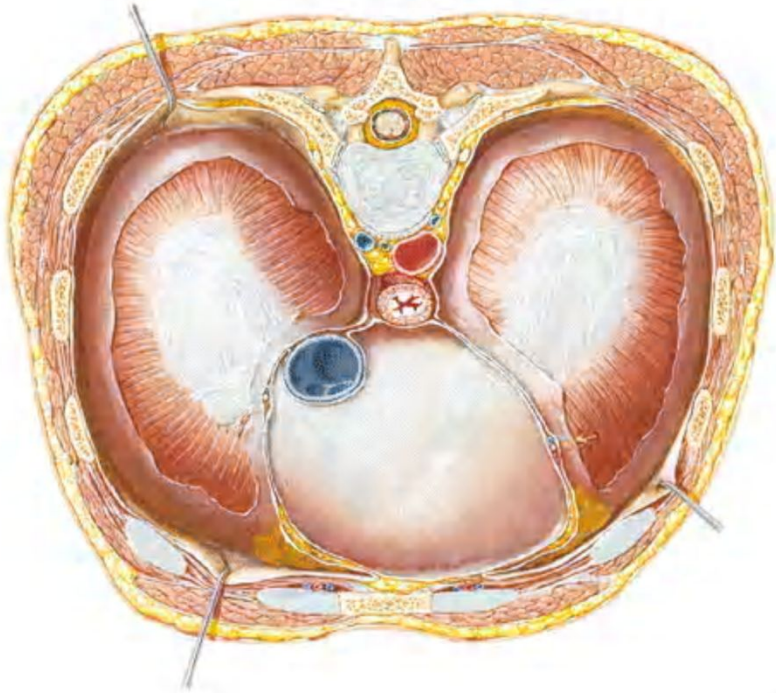

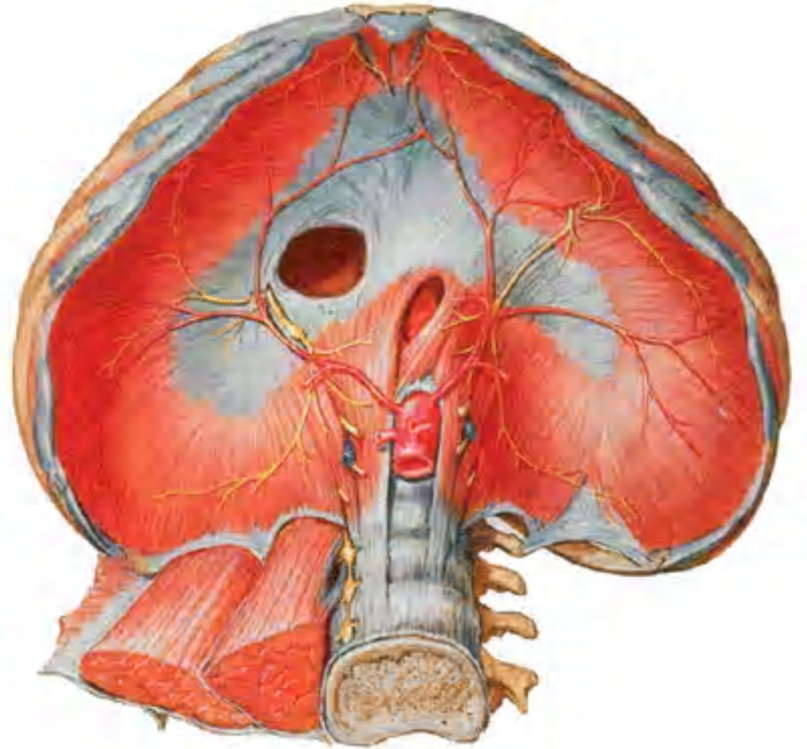

17
©







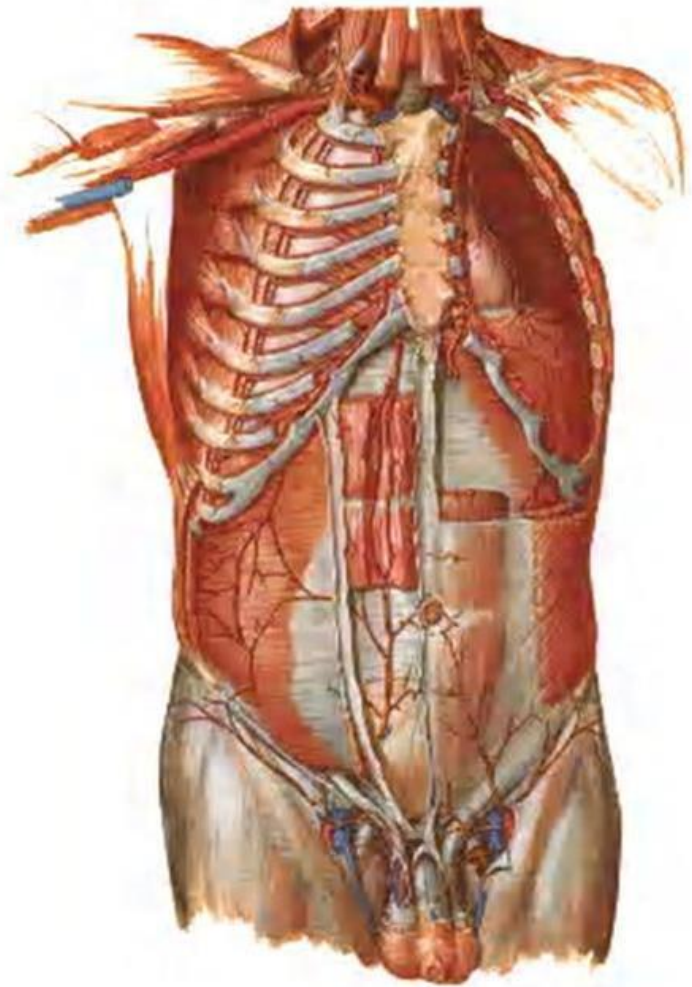

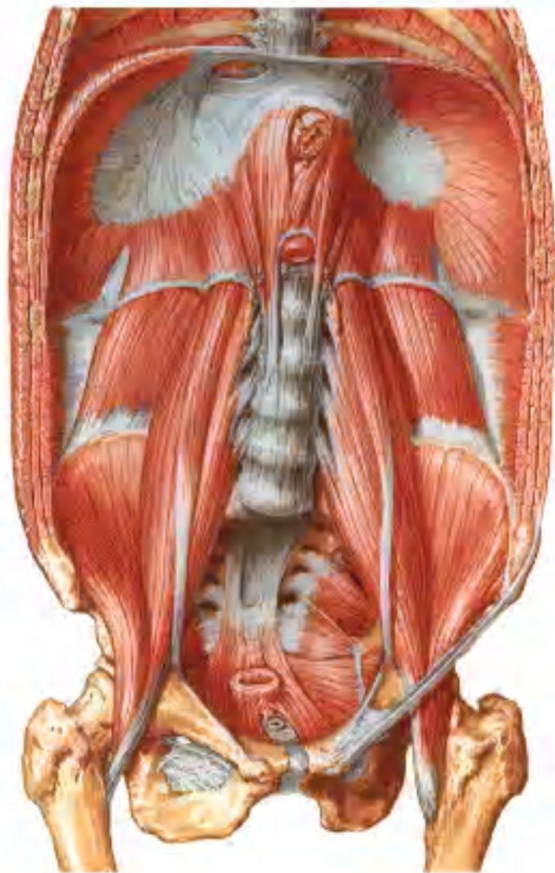

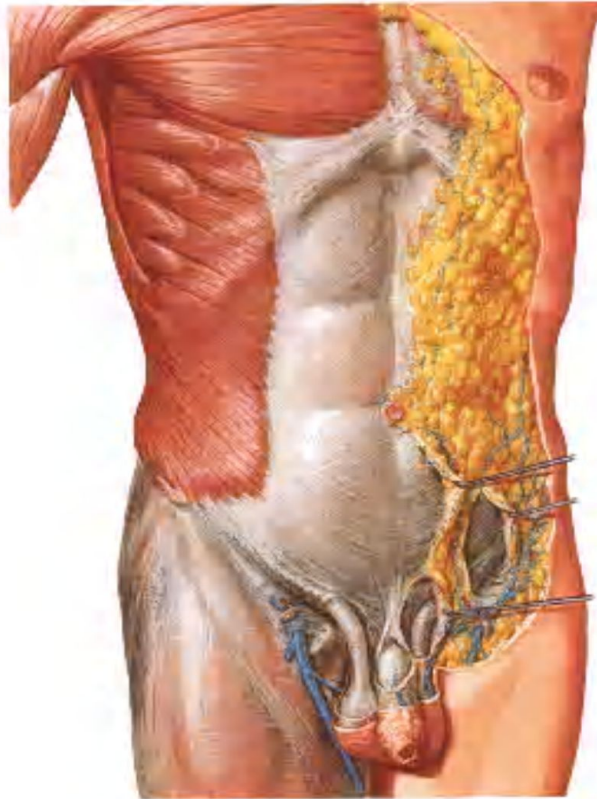

Copyright © 1998 Icon Learning Systems, LLC All rights reserved.

