

*Кафедра анатомии человека имени профессора М.Г.Привеса  
Медицинский Техникум 9*

## *Функциональная анатомия мышц конечностей*

*Доцент М.В.НИКИТИН*



  
 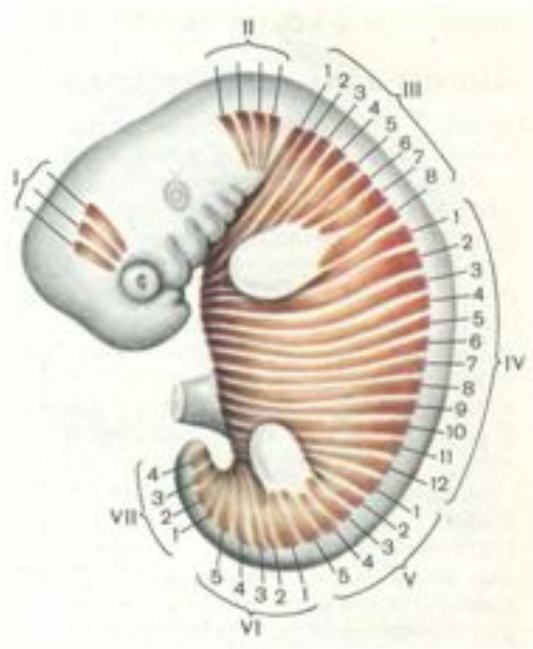 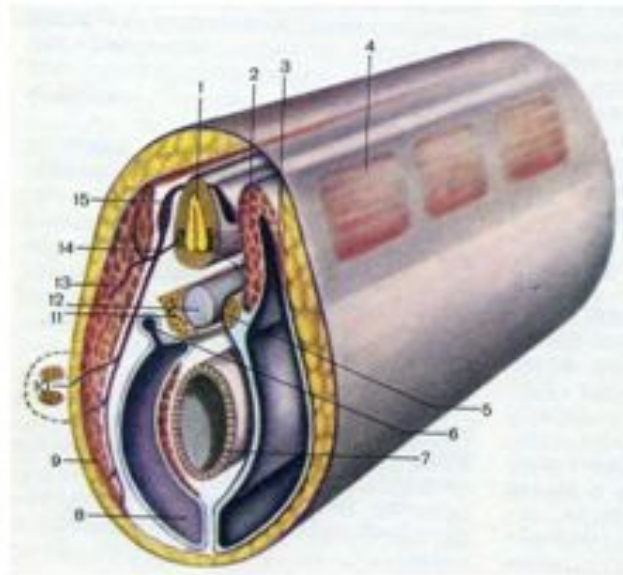 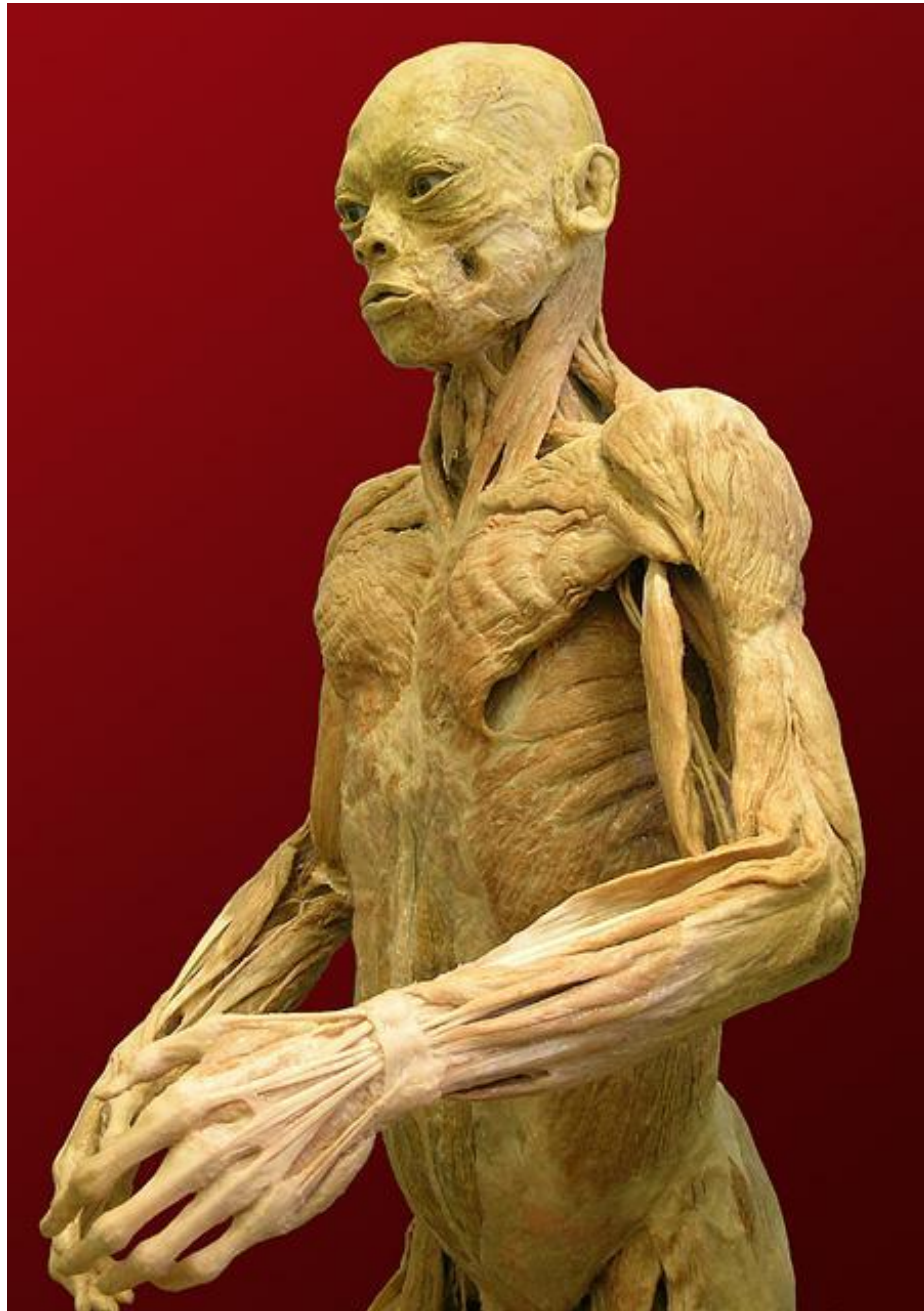 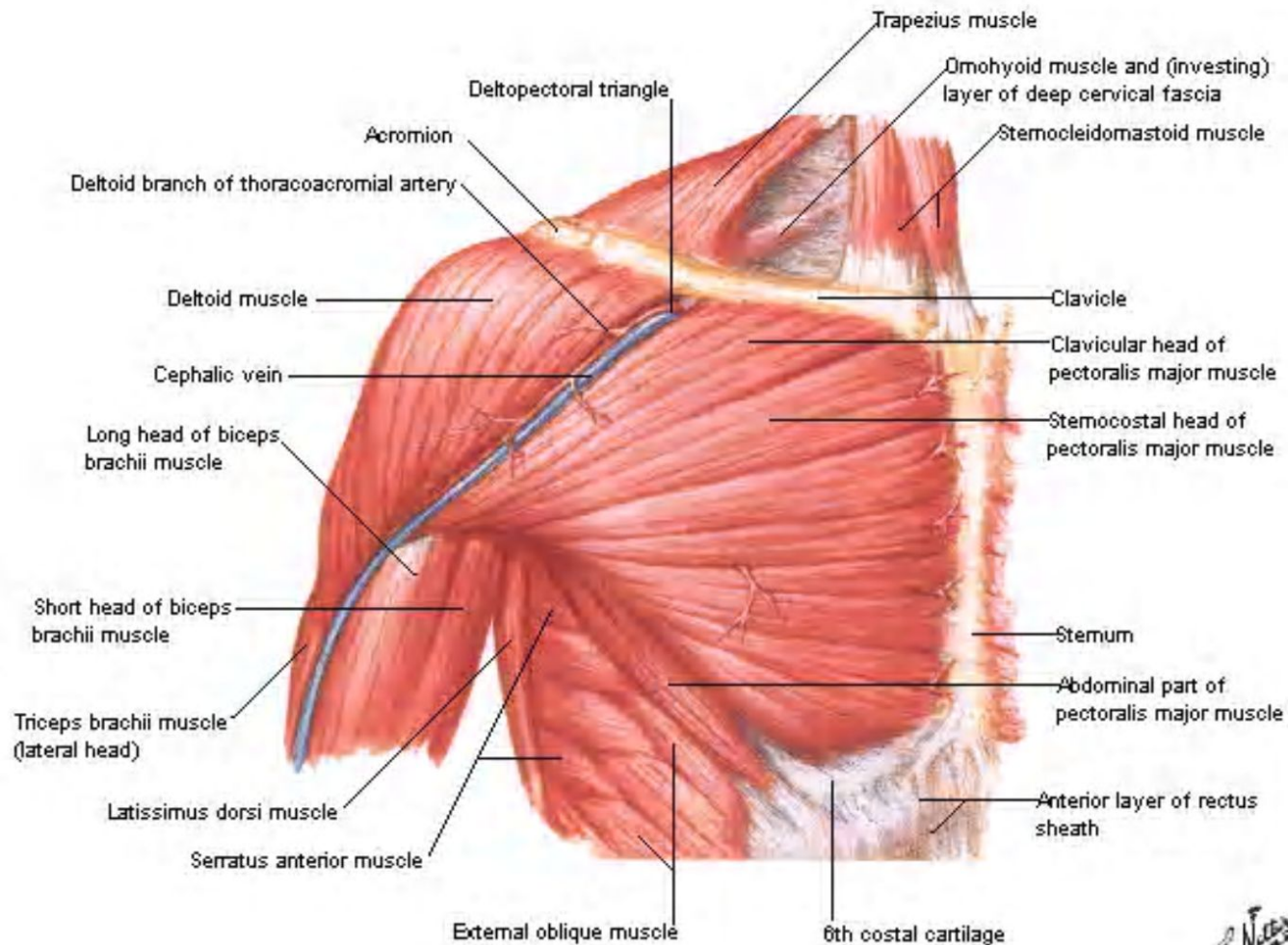 ©Hovartis

## МЫШЦЫ ПЛЕЧЕВОГО ПОЯСА (ВИД СПЕРЕДИ)



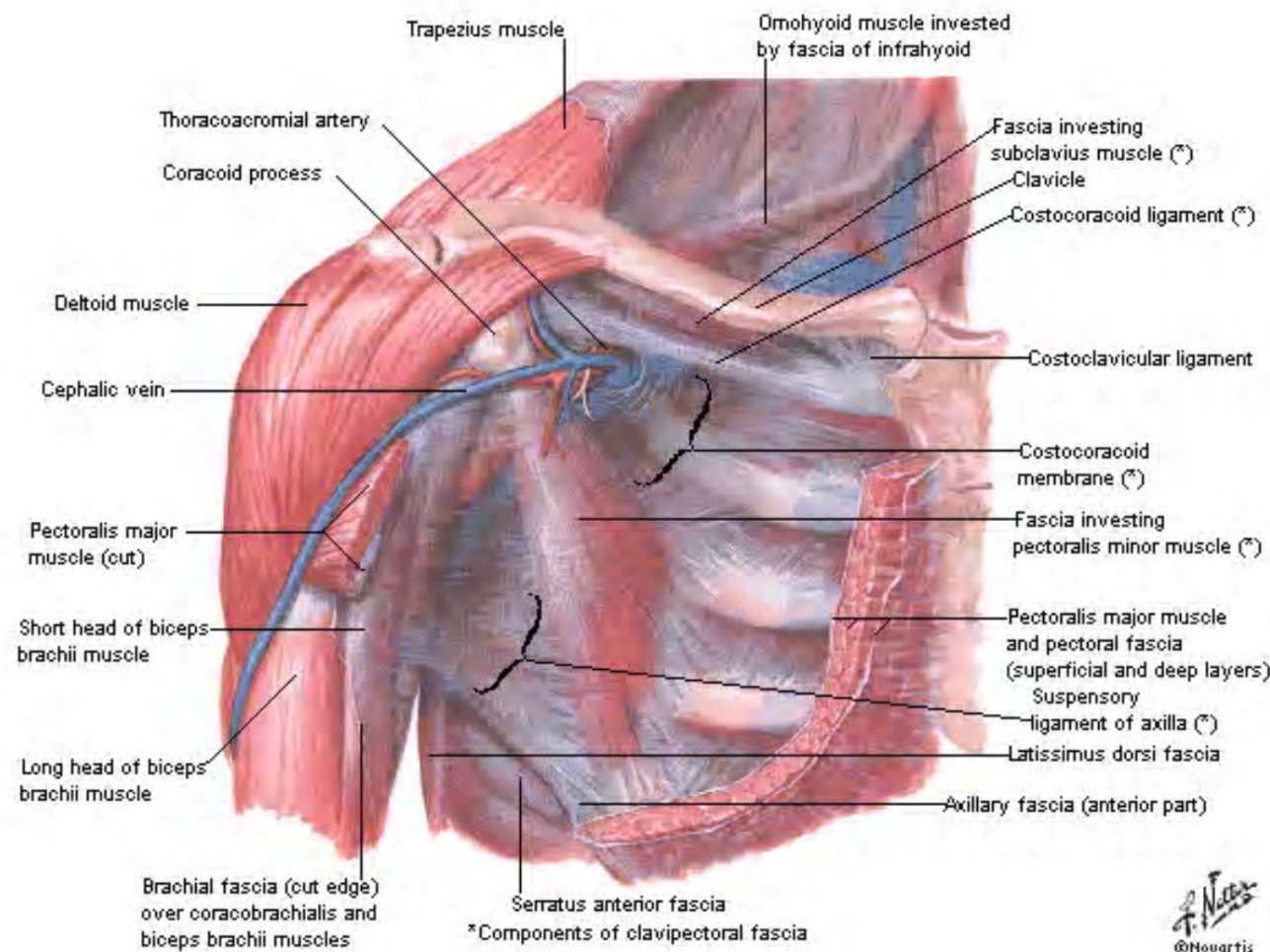

*F. Netter*  
©Novartis

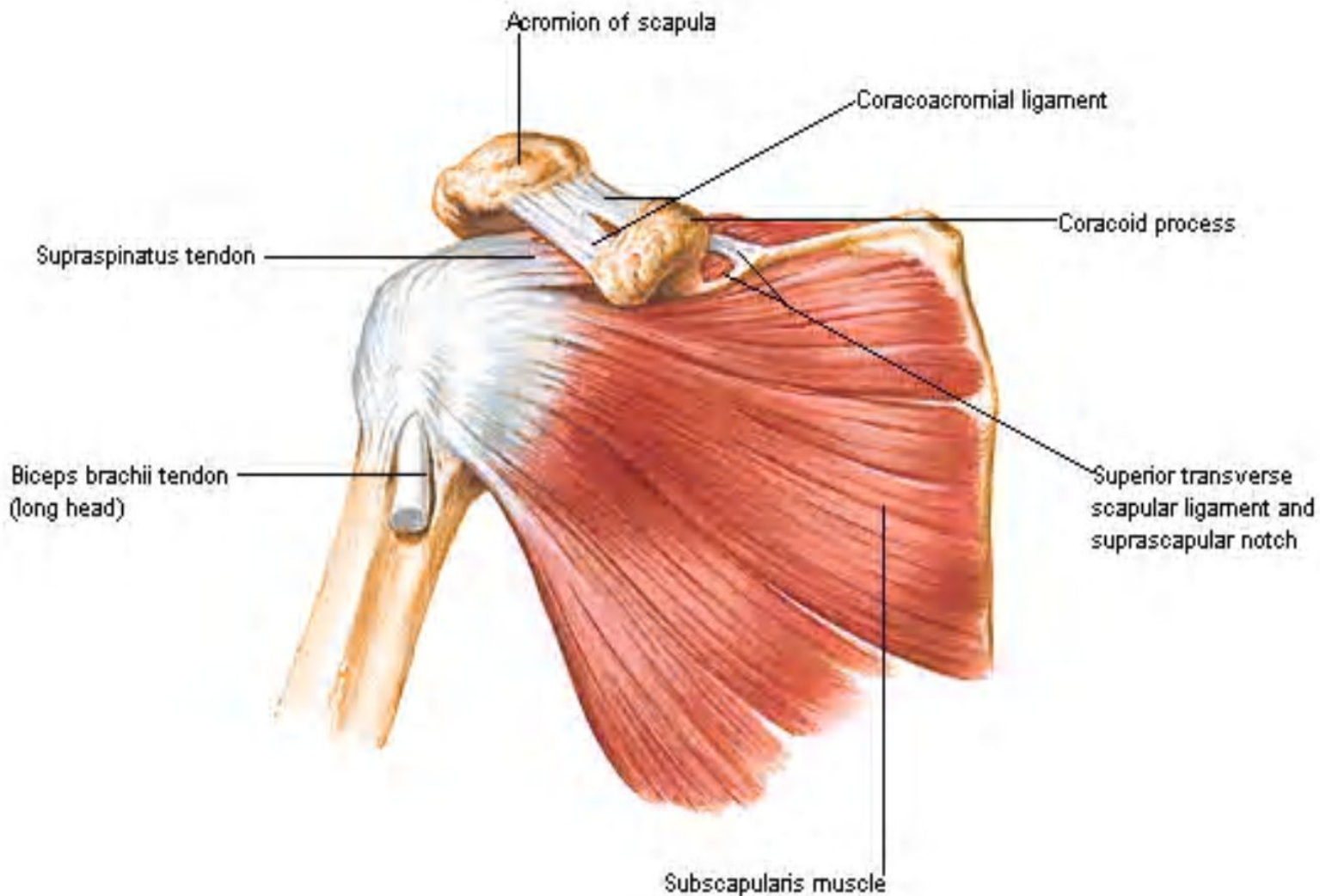

## МЫШЦЫ ПЛЕЧЕВОГО ПОЯСА (ВИД ИЗНУТРИ)

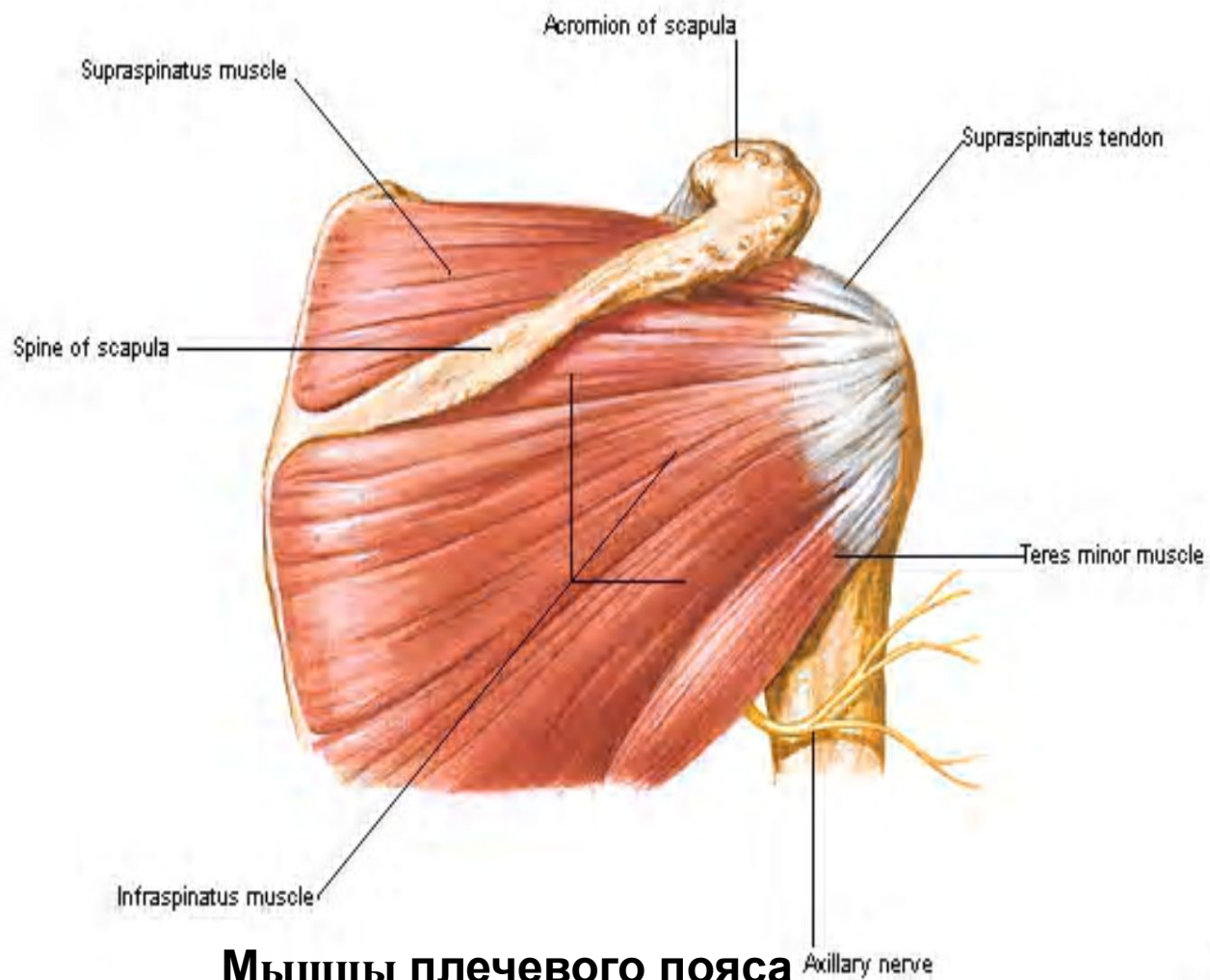

**Мышцы плечевого пояса  
(вид сзади)**





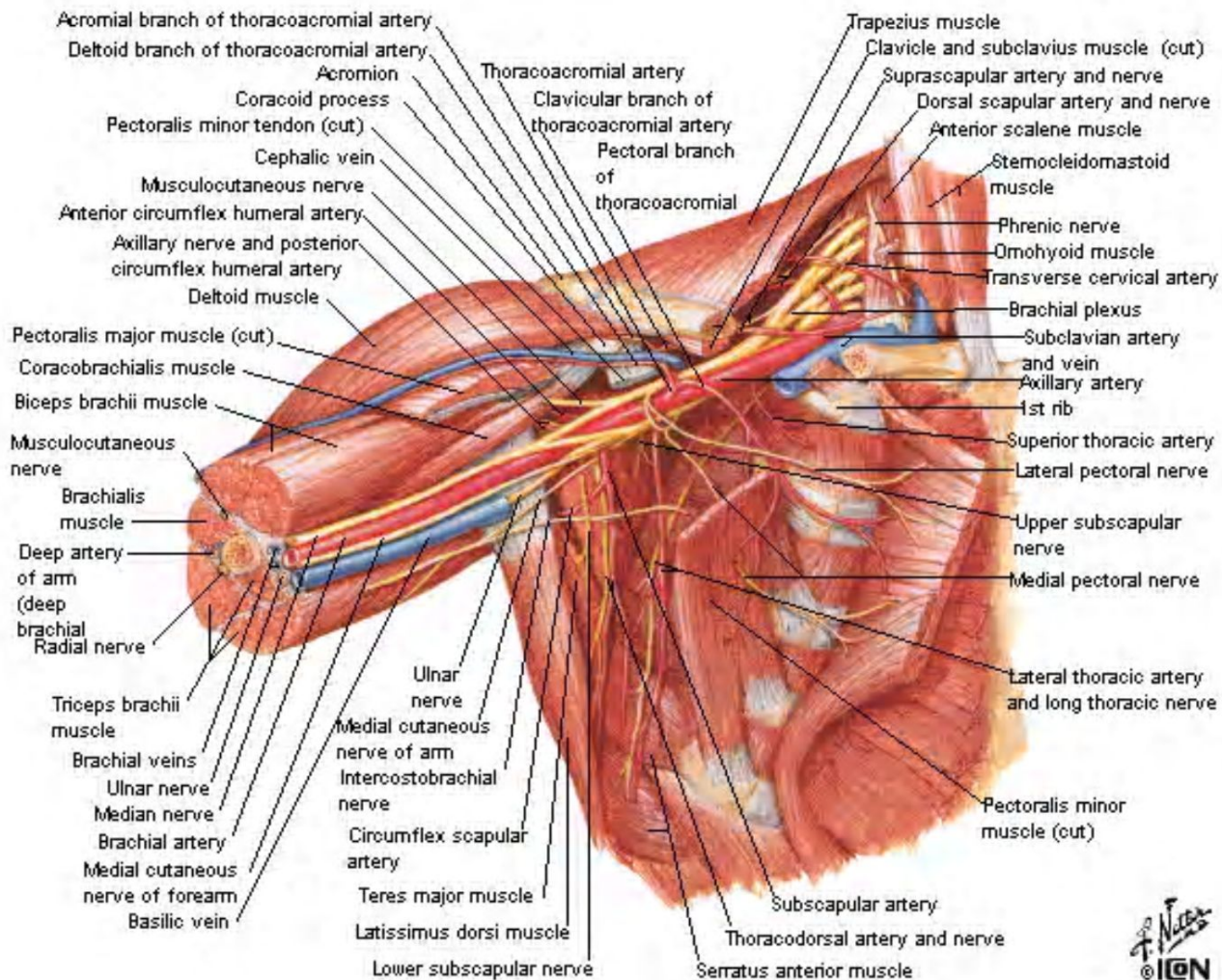

## ПОДМЫШЕЧНАЯ ВПАДИНА

  
 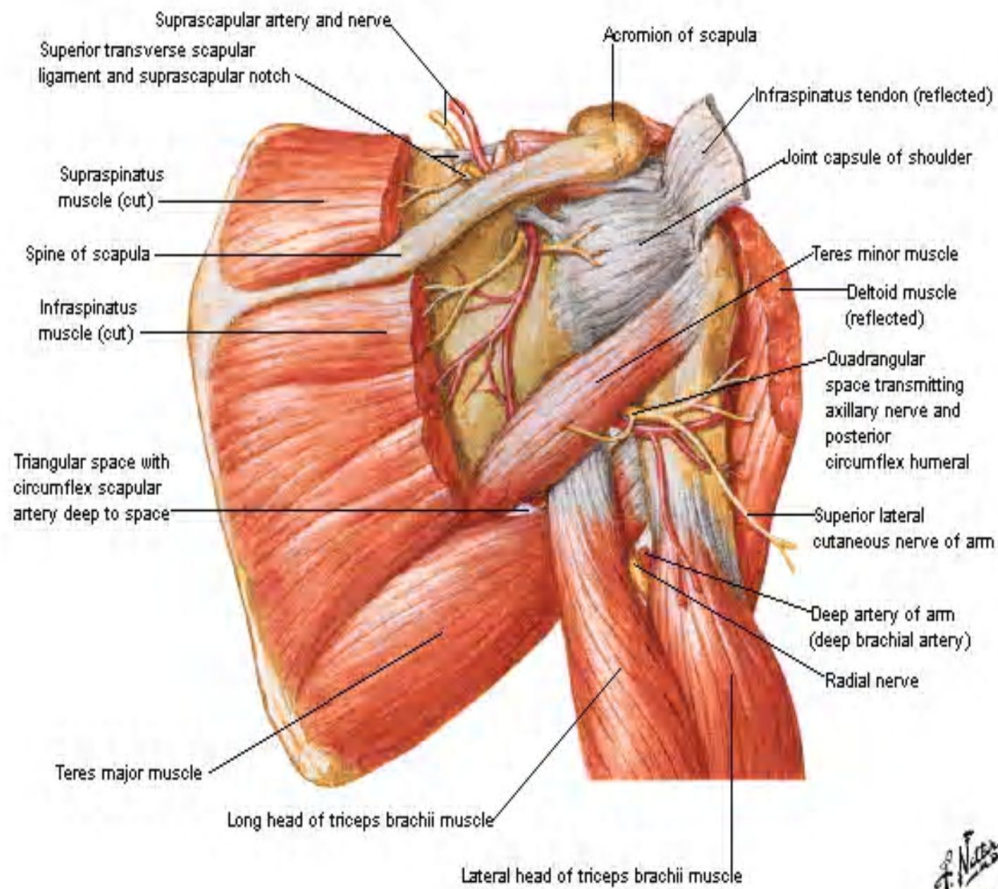 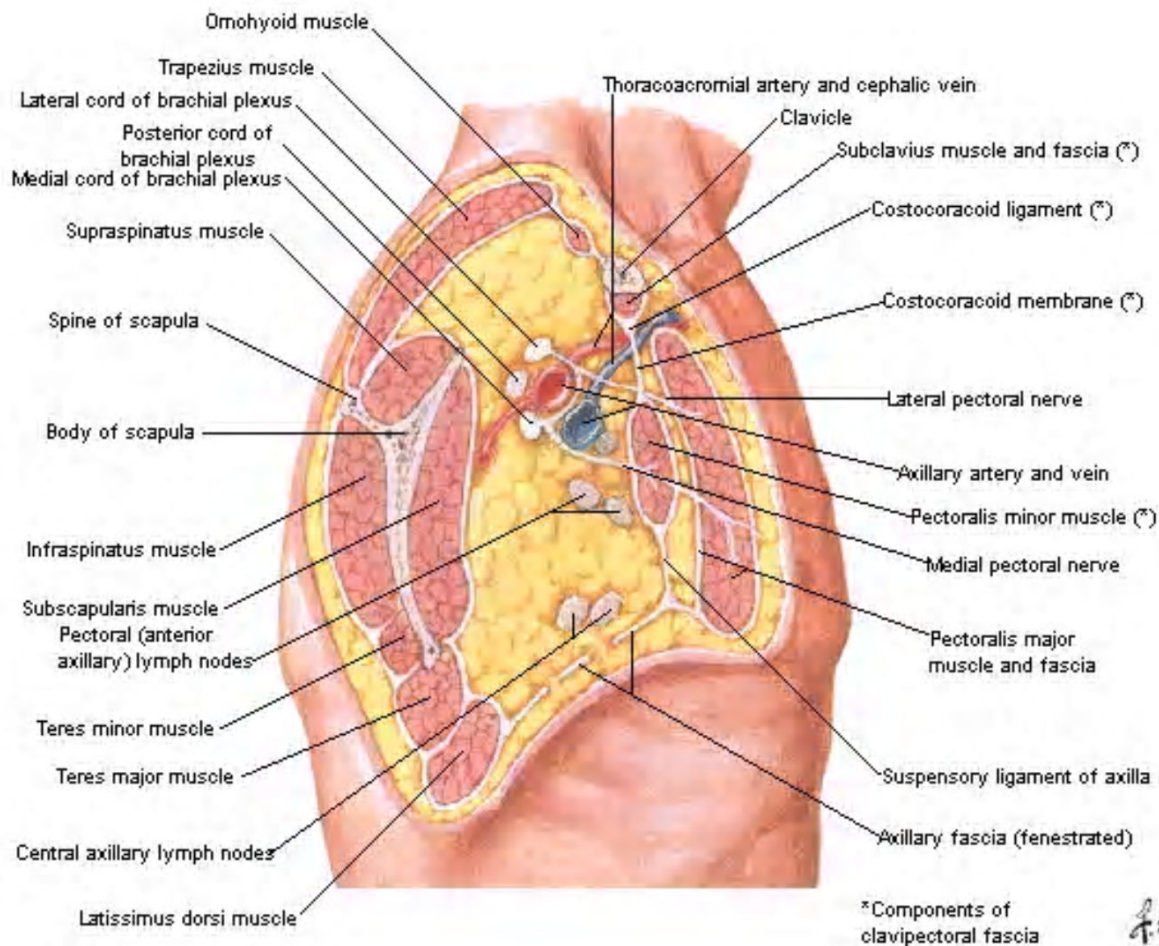 ©Novartis

Oblique parasagittal section





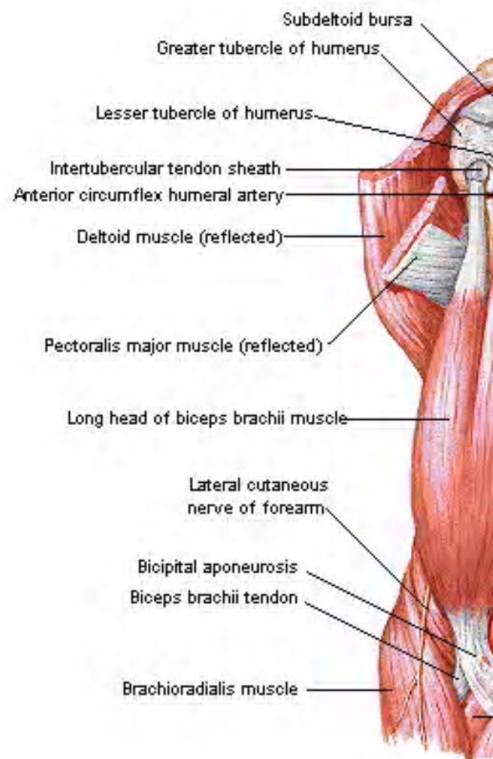

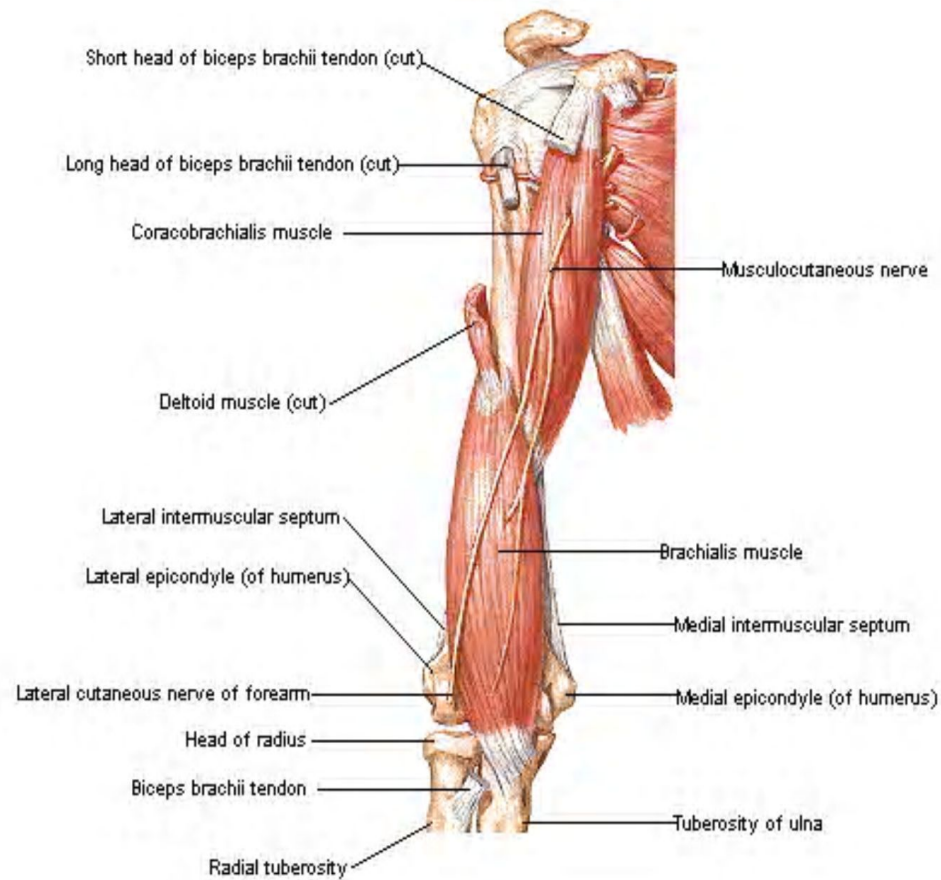

## Мышцы плеча (вид спереди)





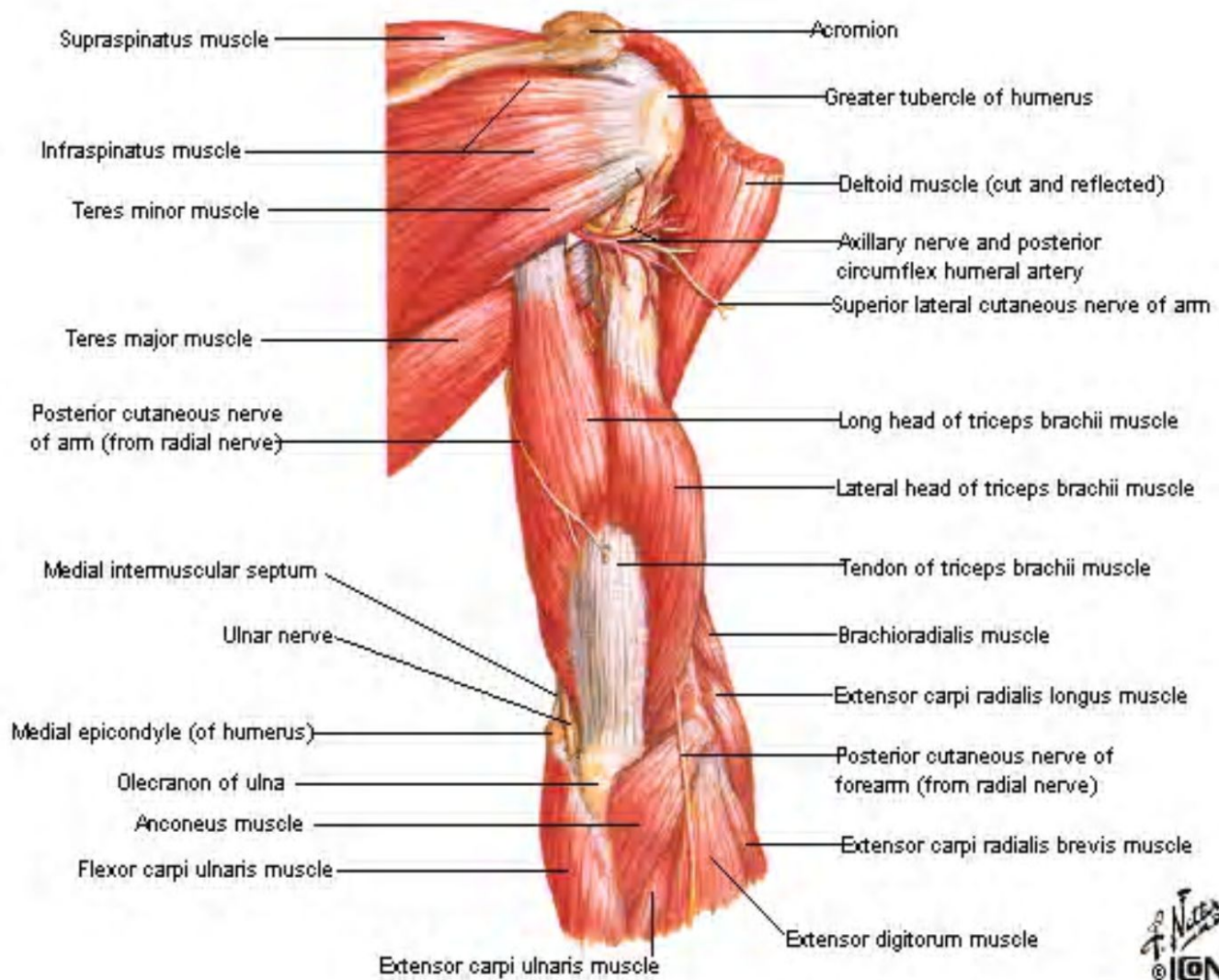

**Мышцы плеча (вид сзади)**

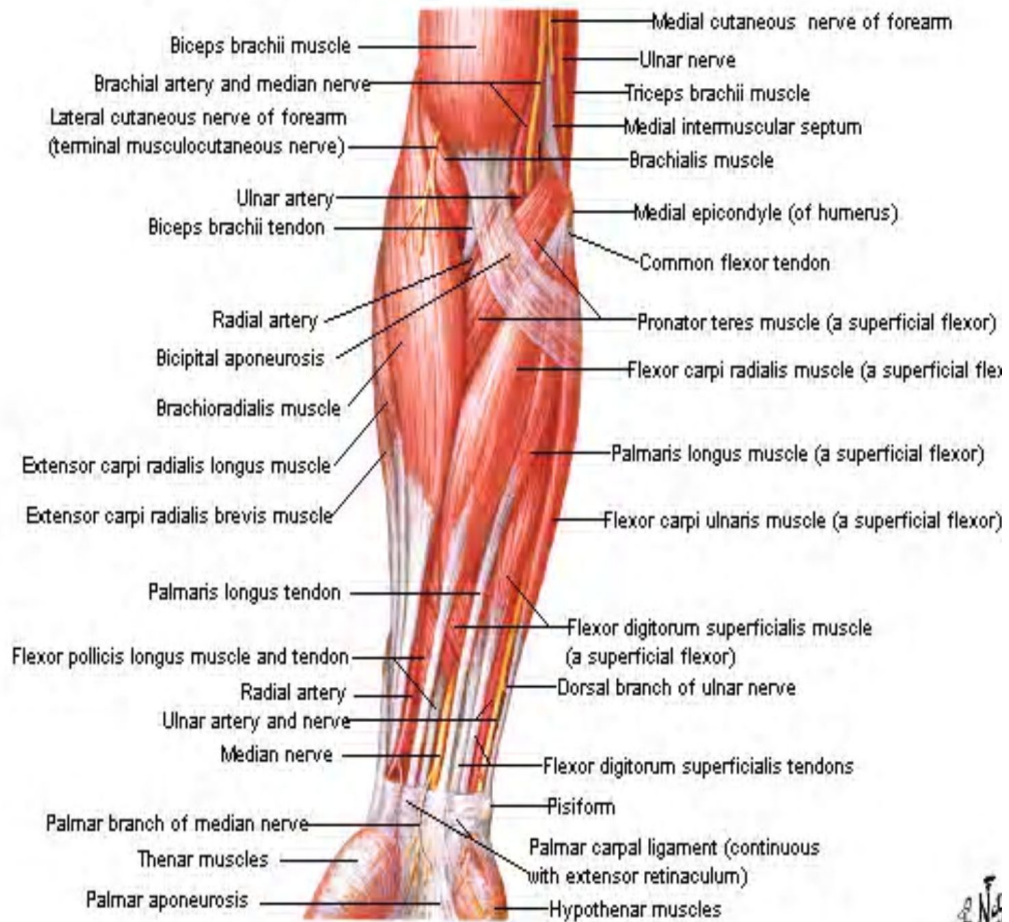

**Мышцы предплечья (вид спереди)**

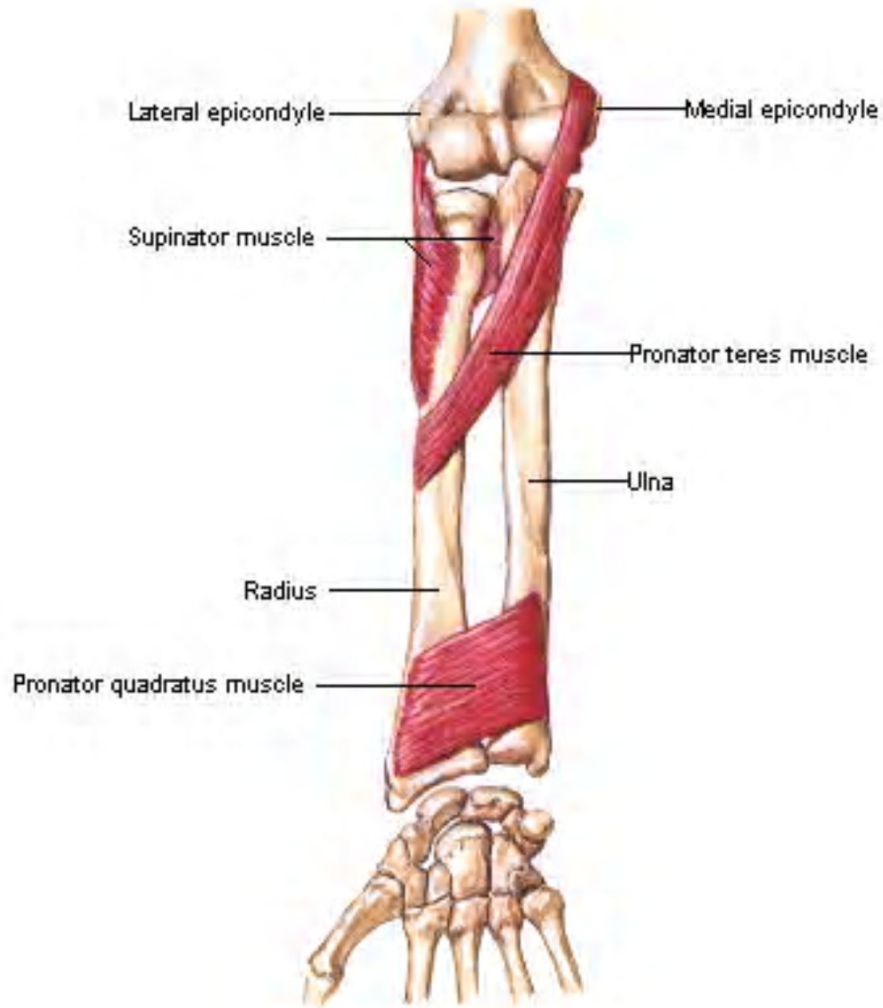

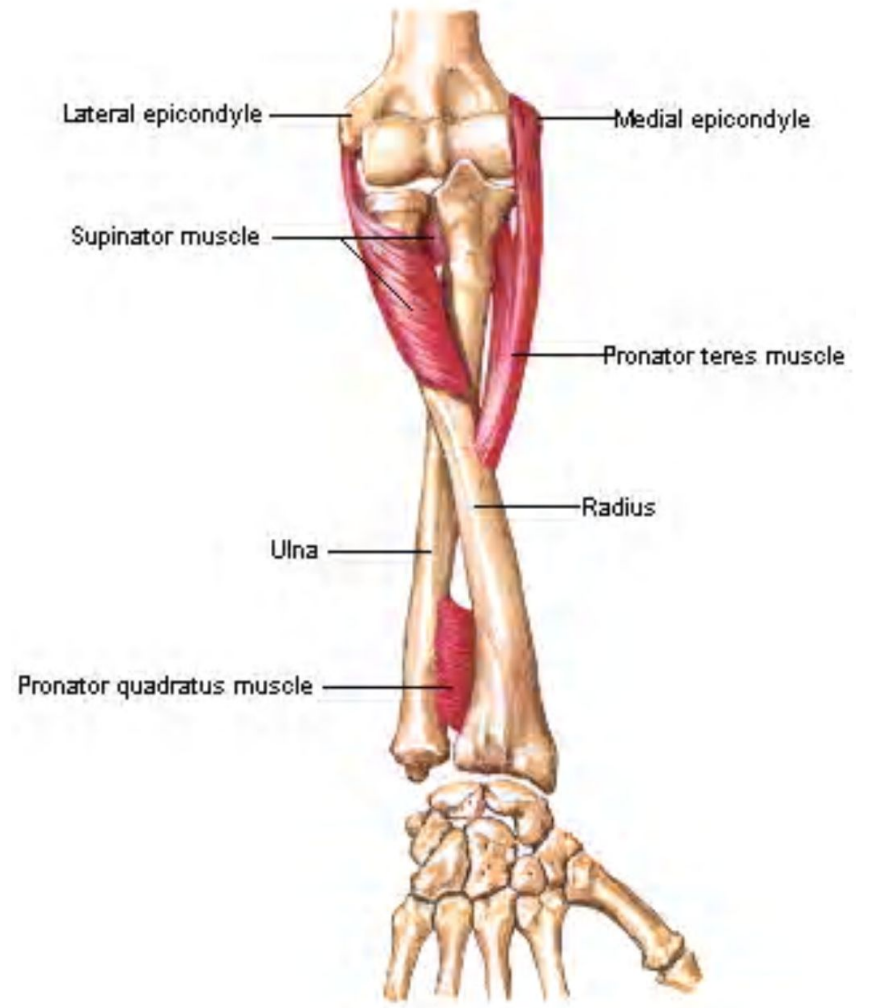

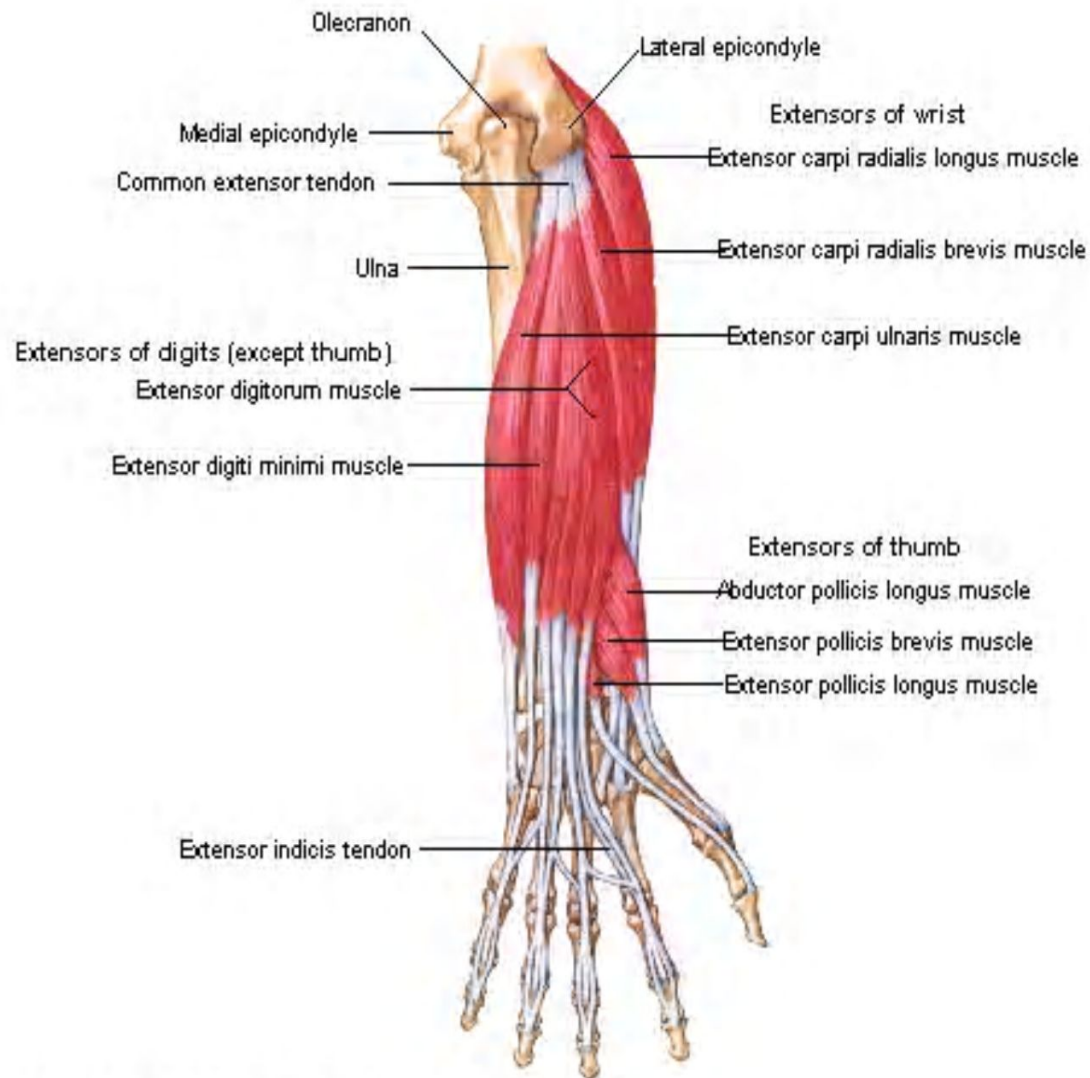

Note: Anconeus muscle not shown because it is extensor of elbow

## **Мышцы предплечья (вид сзади)**







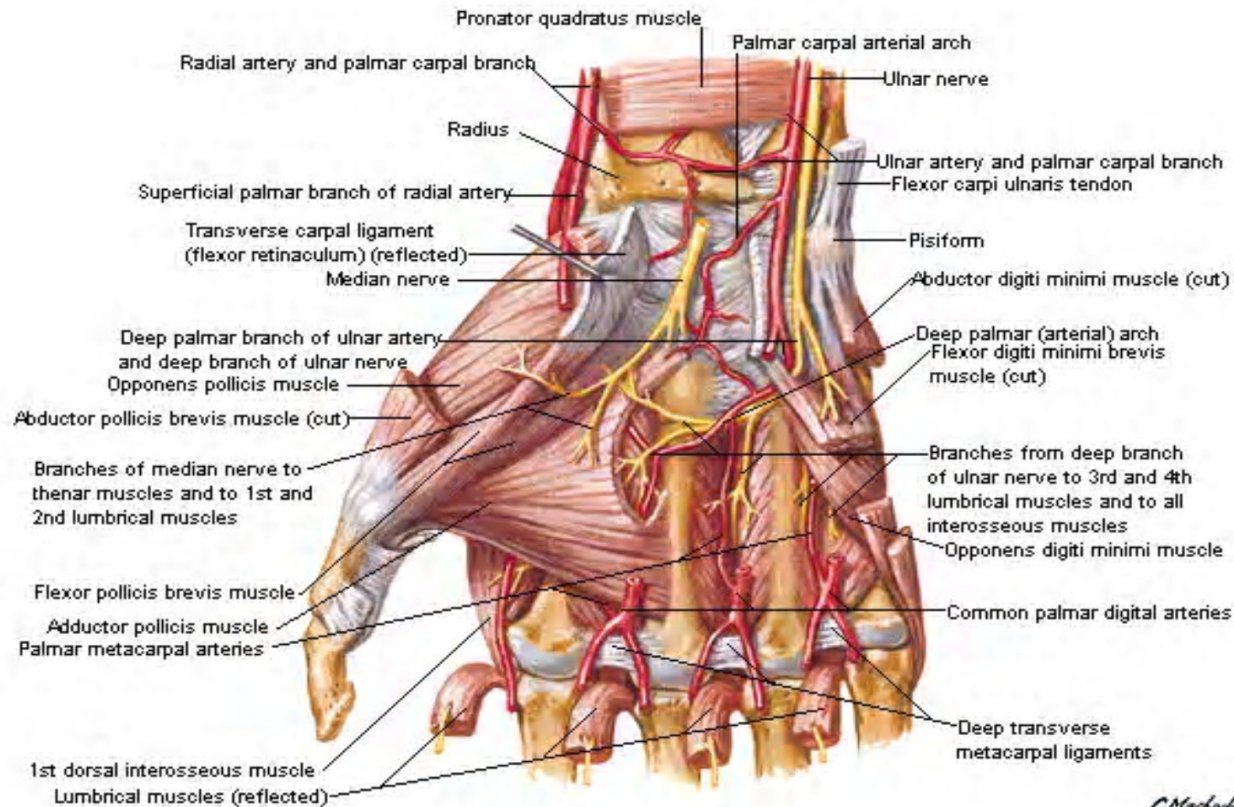

Superficial palmar branch of radial artery and recurrent branch of median nerve to thenar muscles

Fascia of adductor pollicis muscle

Proper palmar digital nerves of thumb

1st dorsal interosseous muscle

Probe in dorsal extension of thenar space deep to adductor pollicis muscle

Thenar space (deep to flexor tendons and 1st lumbrical muscle)

Septum separating thenar from midpalmar space

Proper palmar digital arteries and nerves

Anular and cruciform parts of fibrous sheath over (synovial) flexor tendon

Ulnar artery and nerve

Common palmar digital branches of median nerve

Hypothenar muscles

Common flexor sheath (ulnar bursa)

5th finger tendinous synovial sheath

Probe in midpalmar space

Midpalmar space (deep to flexor tendons and lumbrical muscles)

Common palmar digital artery

Insertion of flexor digitorum superficialis tendon

Insertion of flexor digitorum profundus tendon

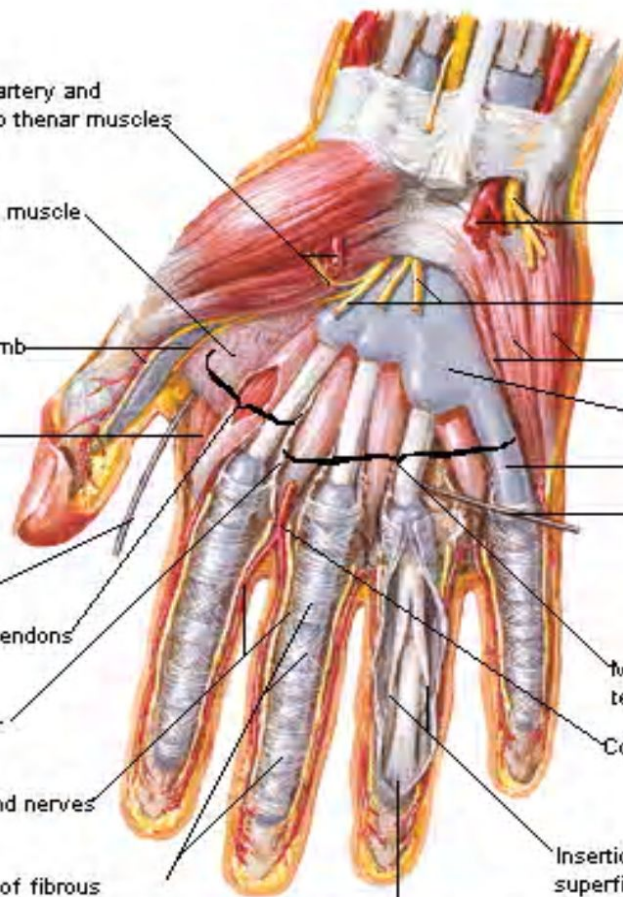

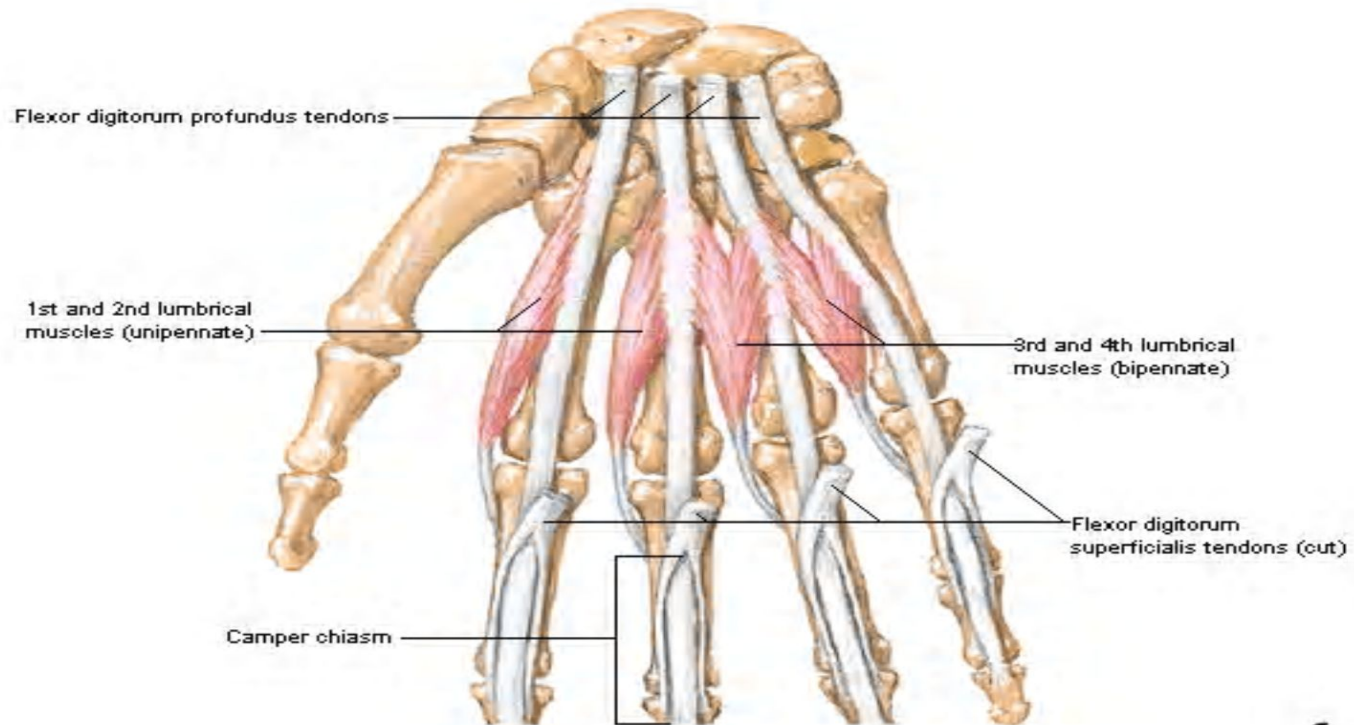

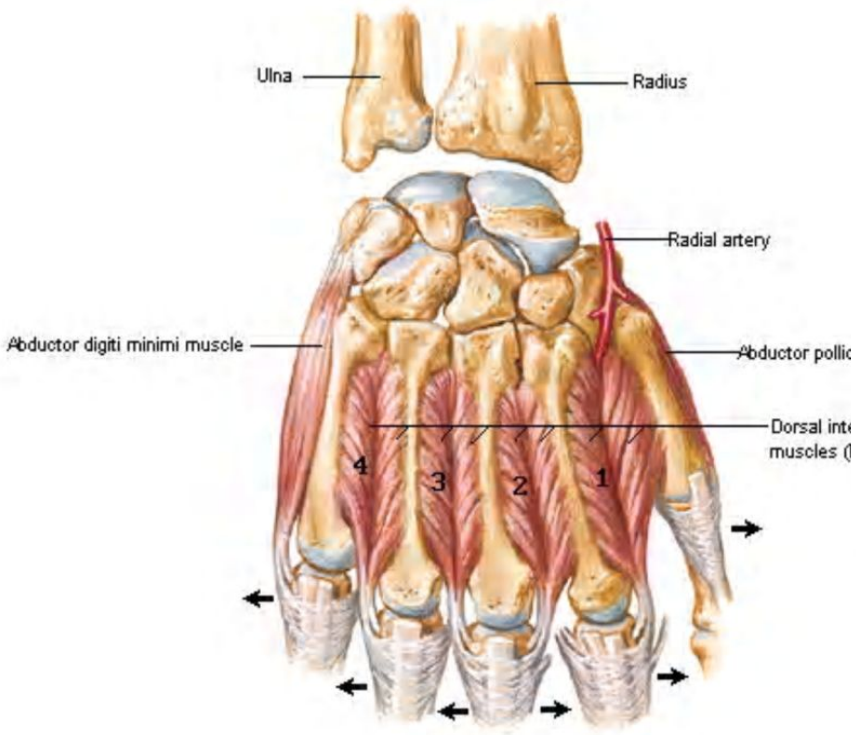

Note: arrows indicate action of muscles

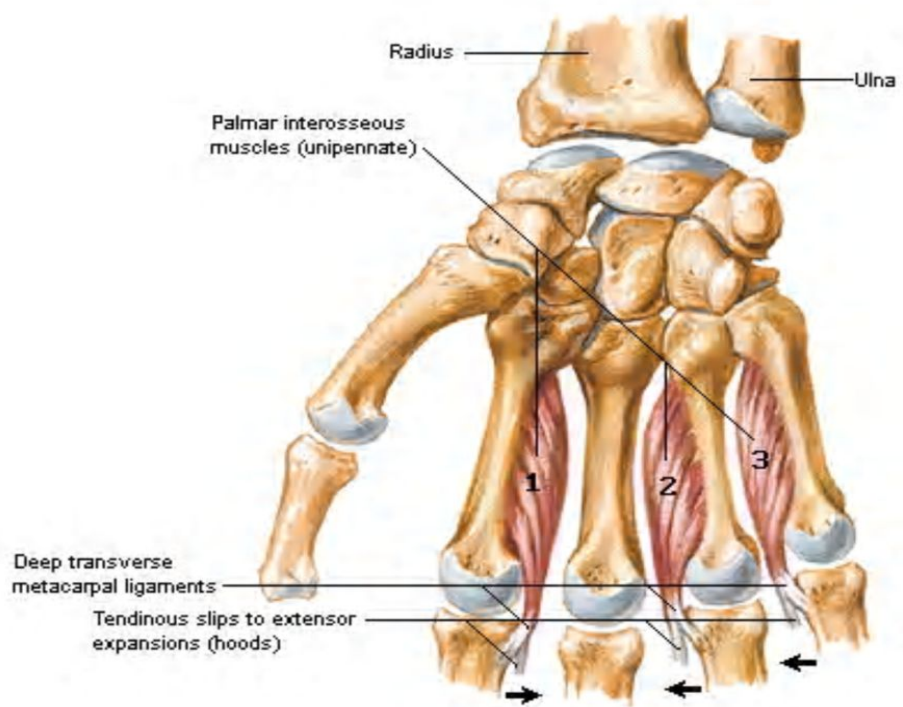

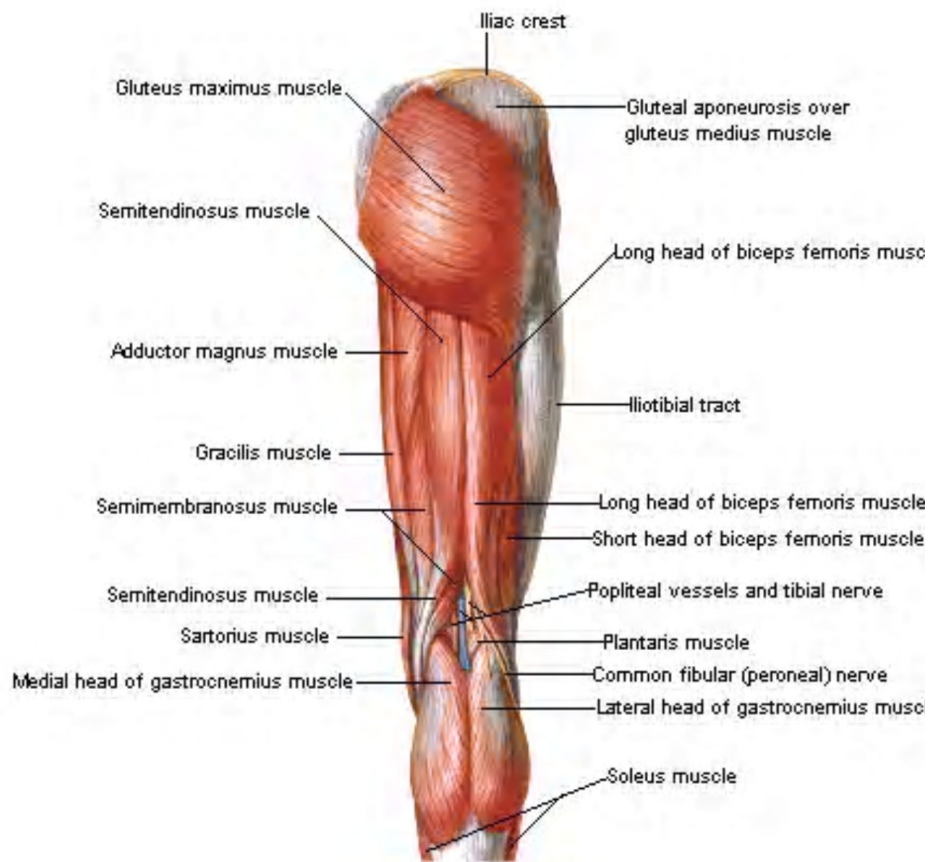

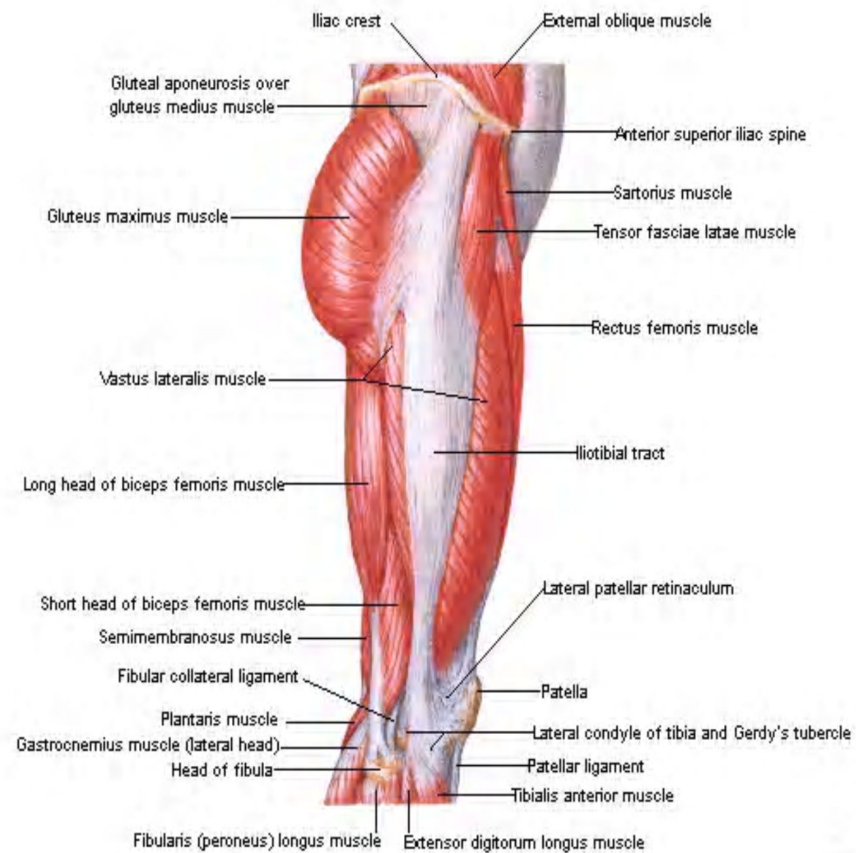

## Мышцы ягодичной области



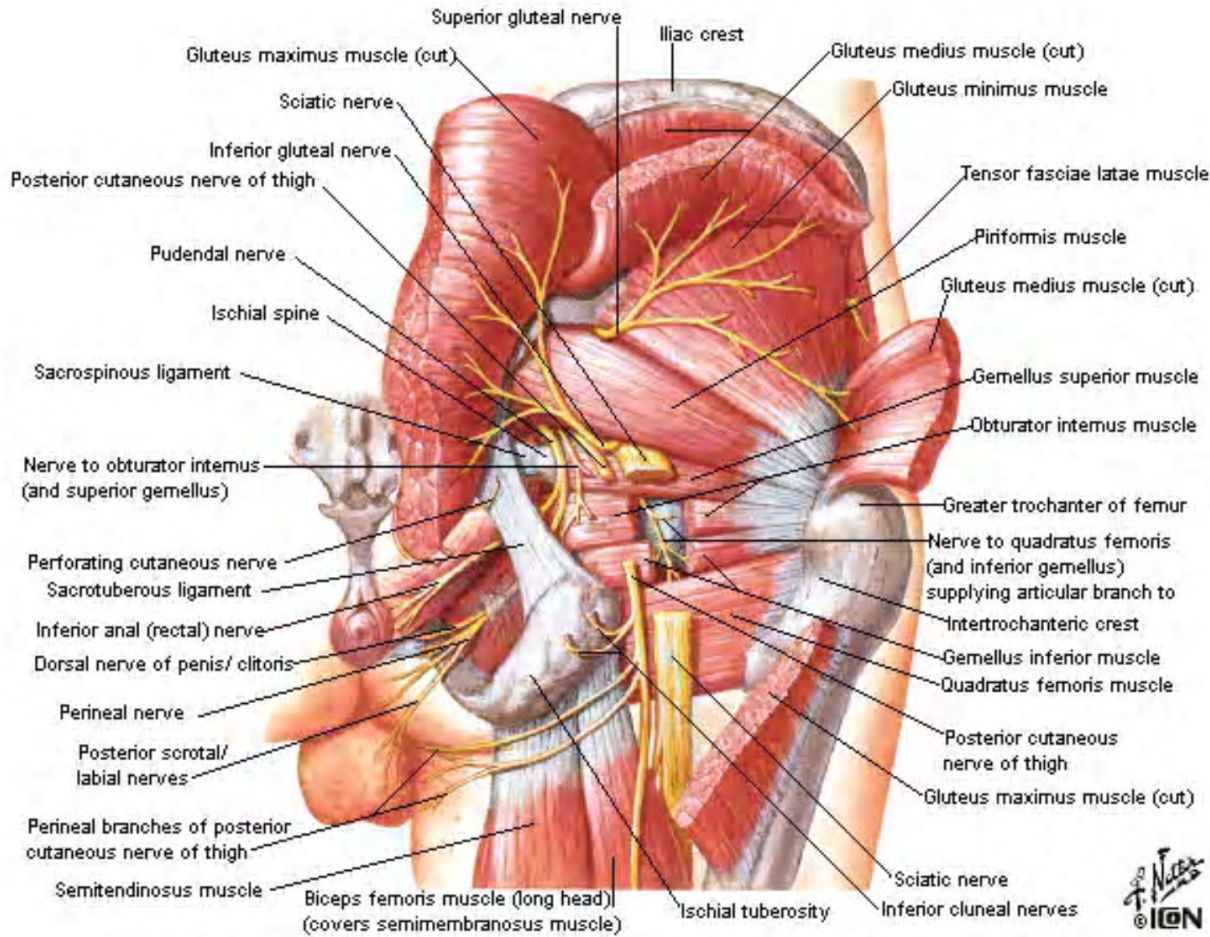

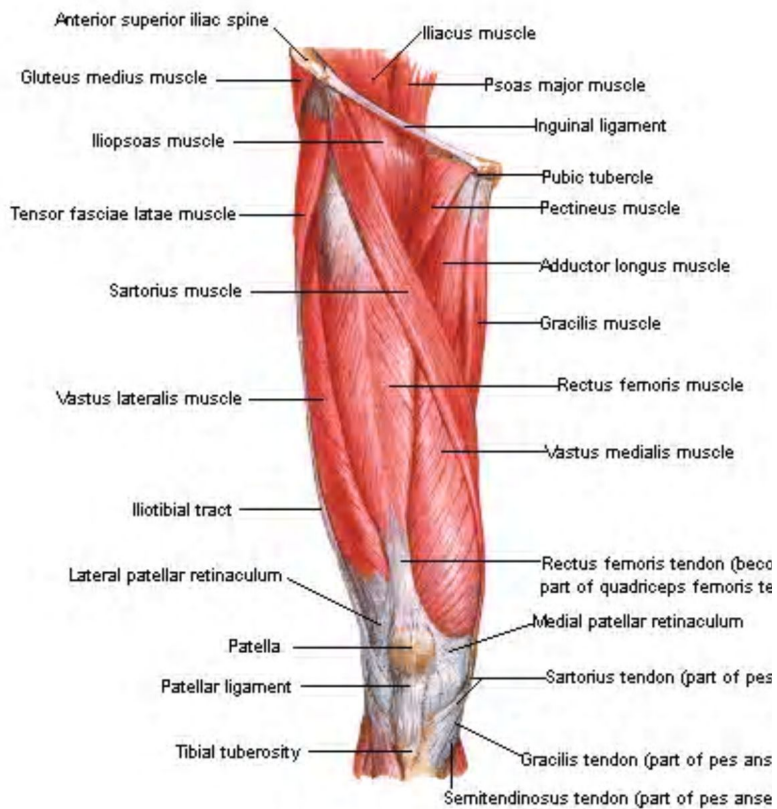

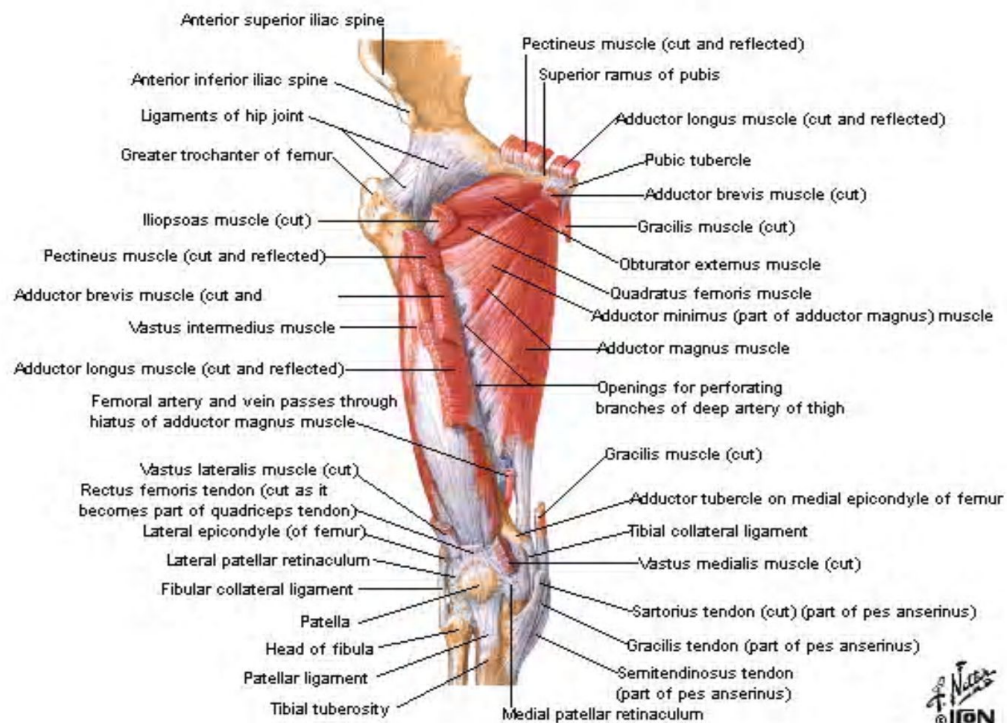

## Мышцы бедра (вид спереди)

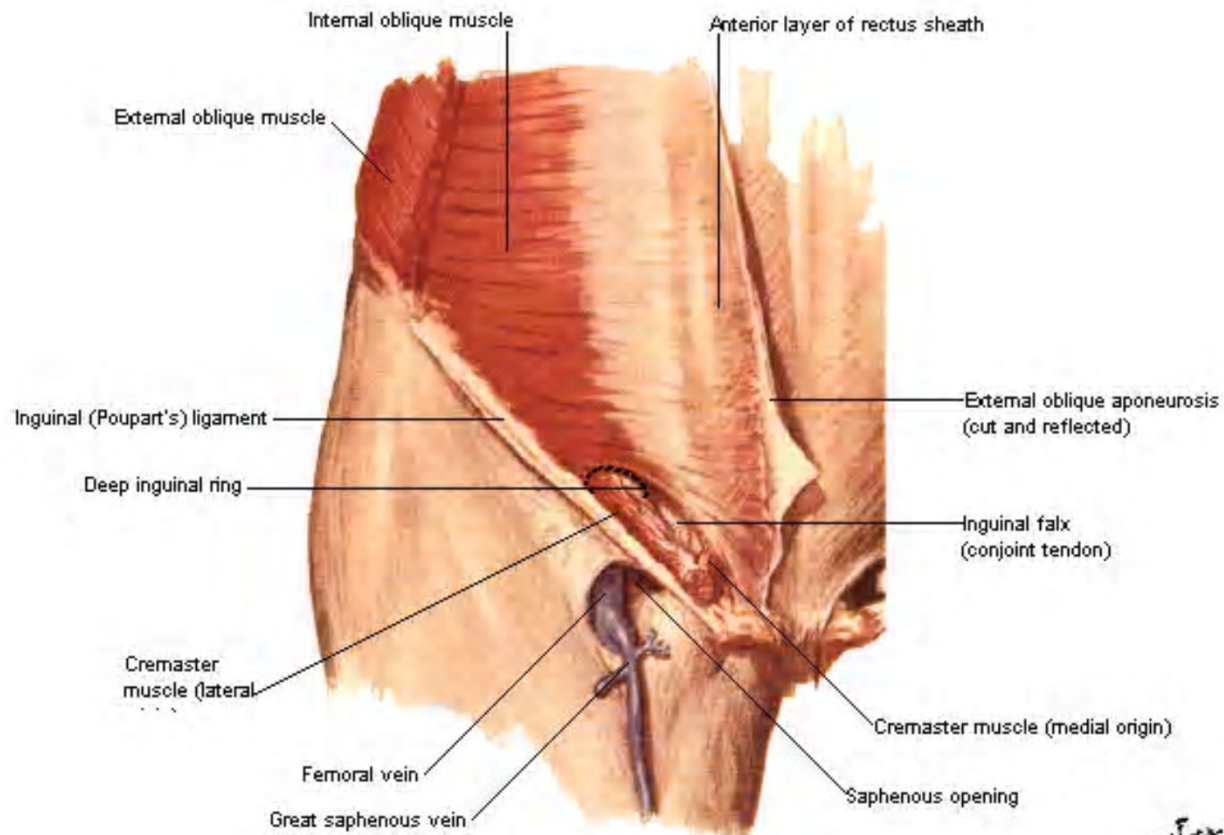

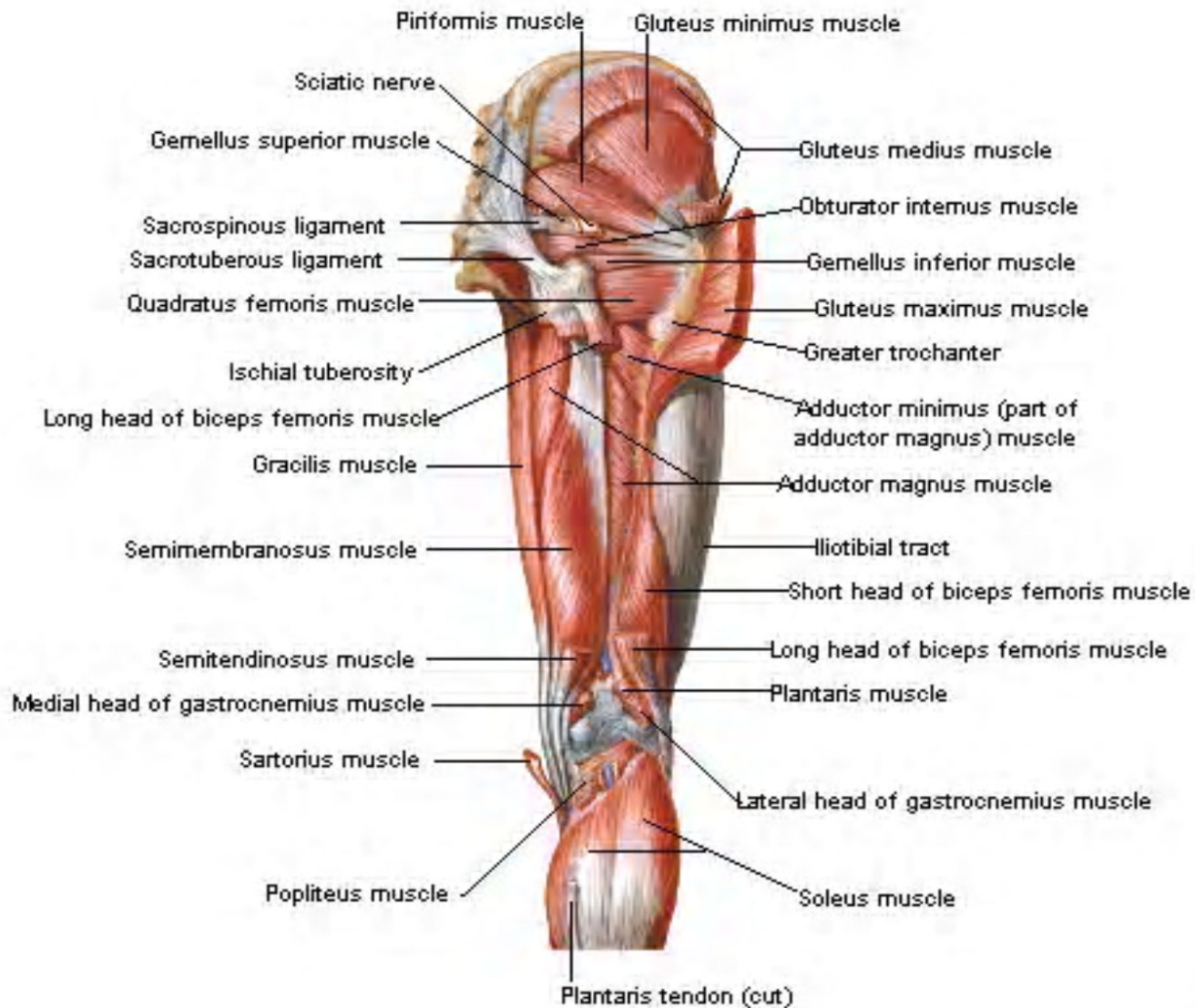

**Мышцы бедра (вид сзади)**

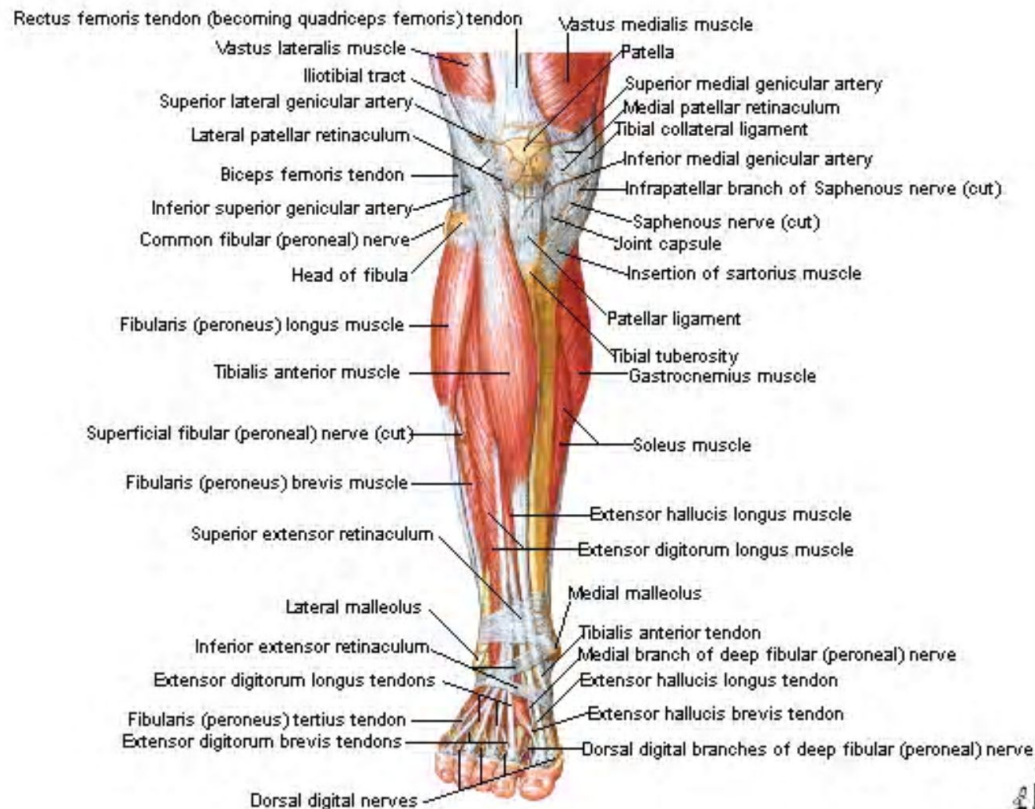

## Мышцы голени(вид спереди)



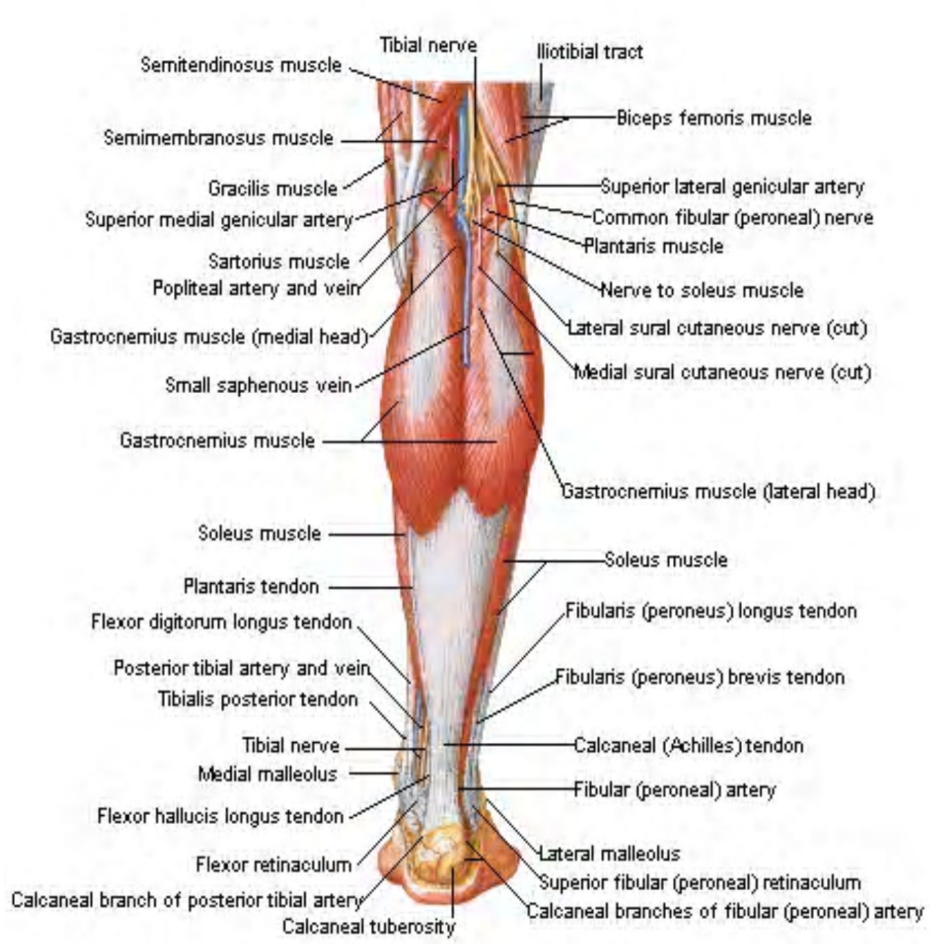

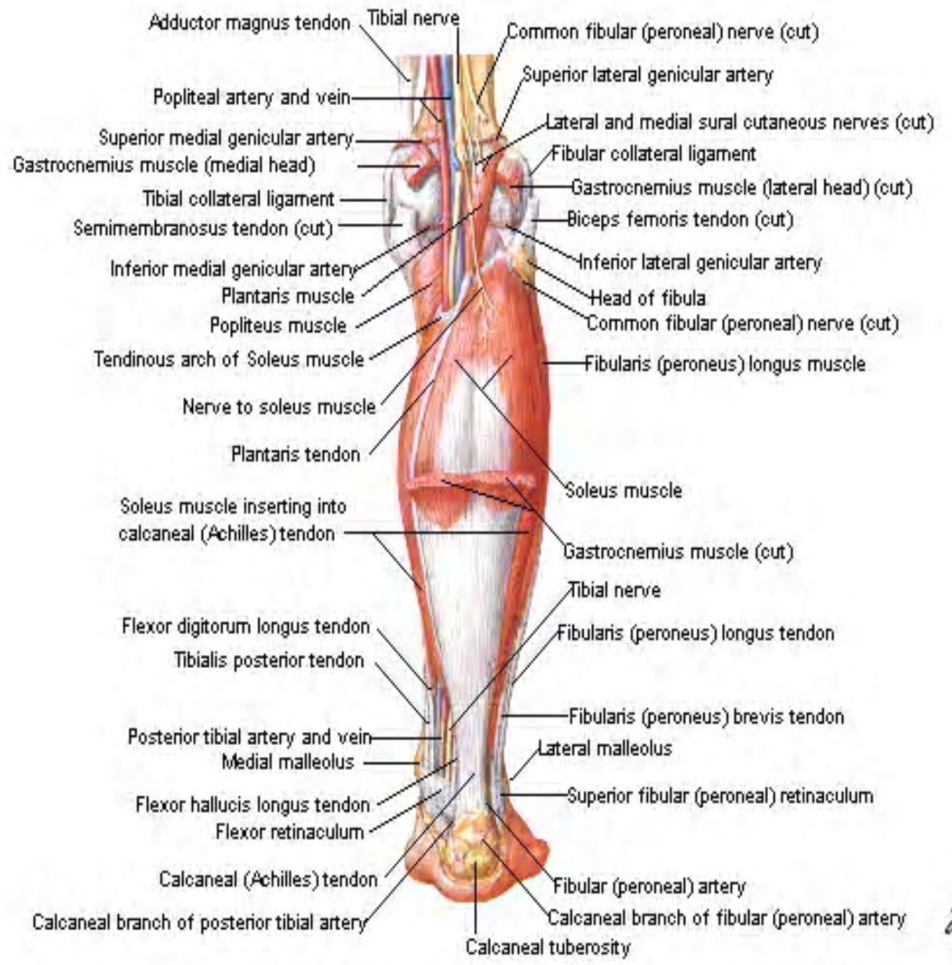

**Мышцы голени(вид сзади)**



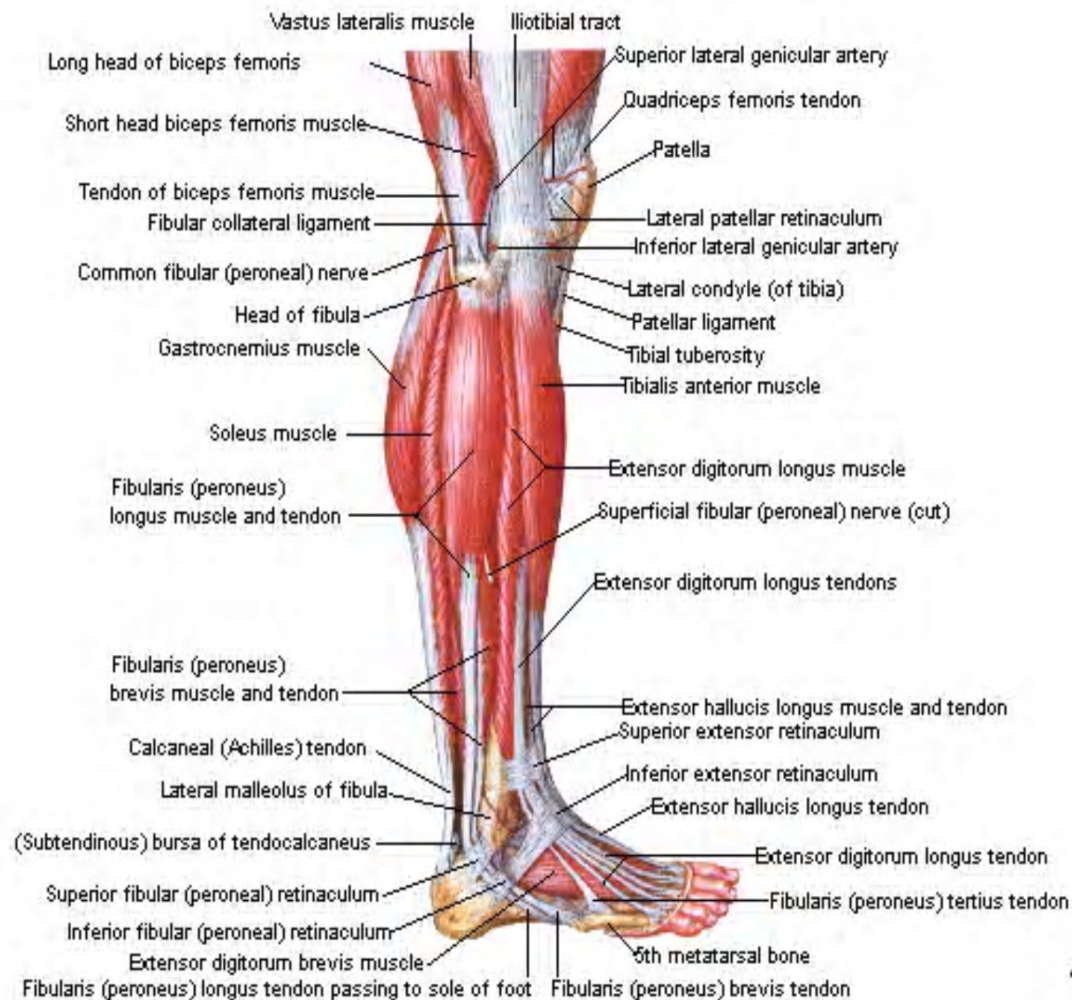

## Мышцы голени

(вид с латеральной (боковой) стороны)

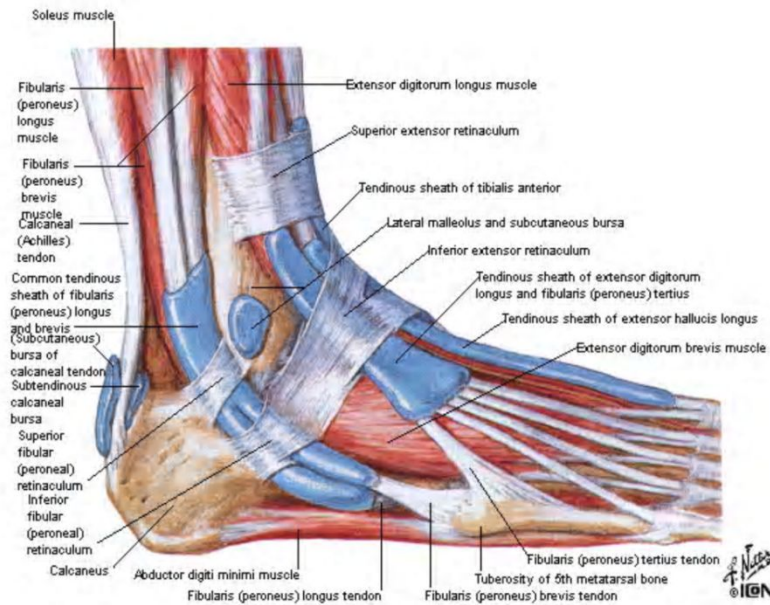

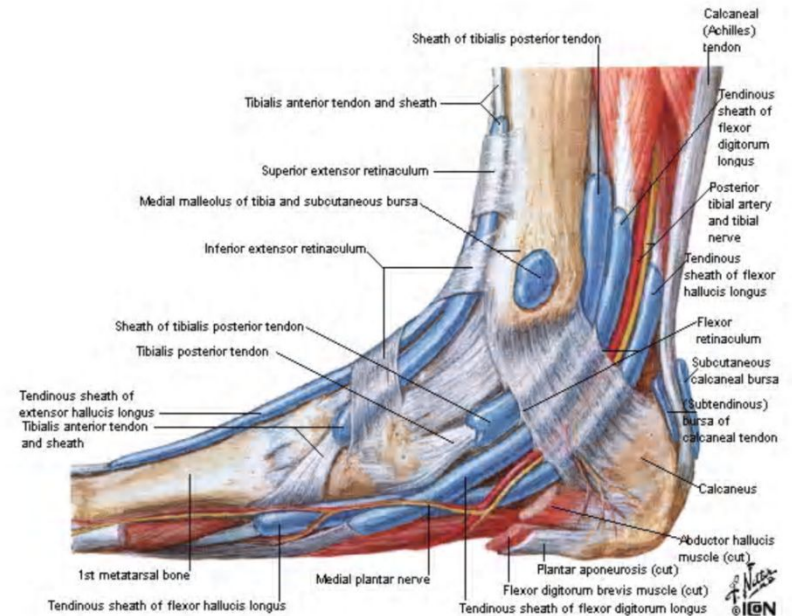

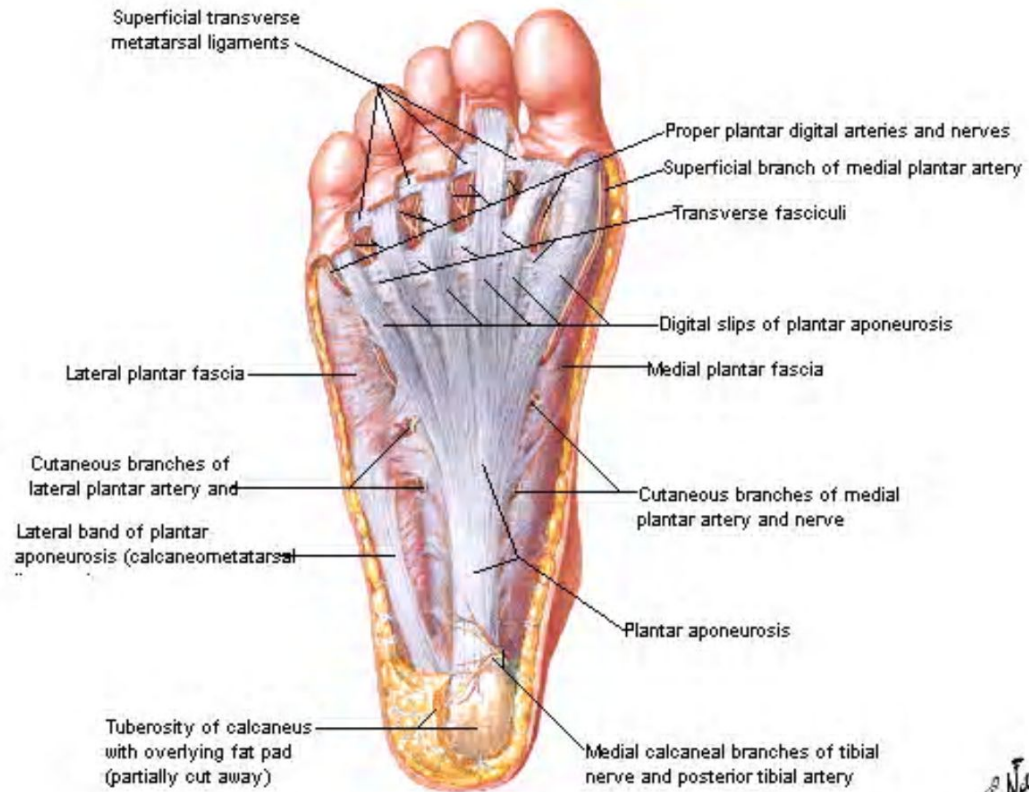

Copyright © 1998 Icon Learning Systems, LLC All rights reserved.













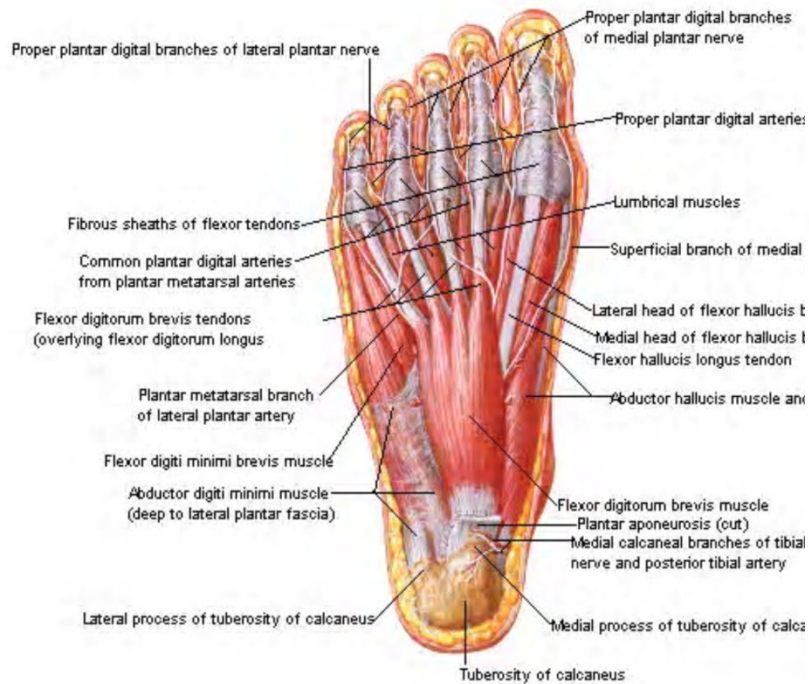

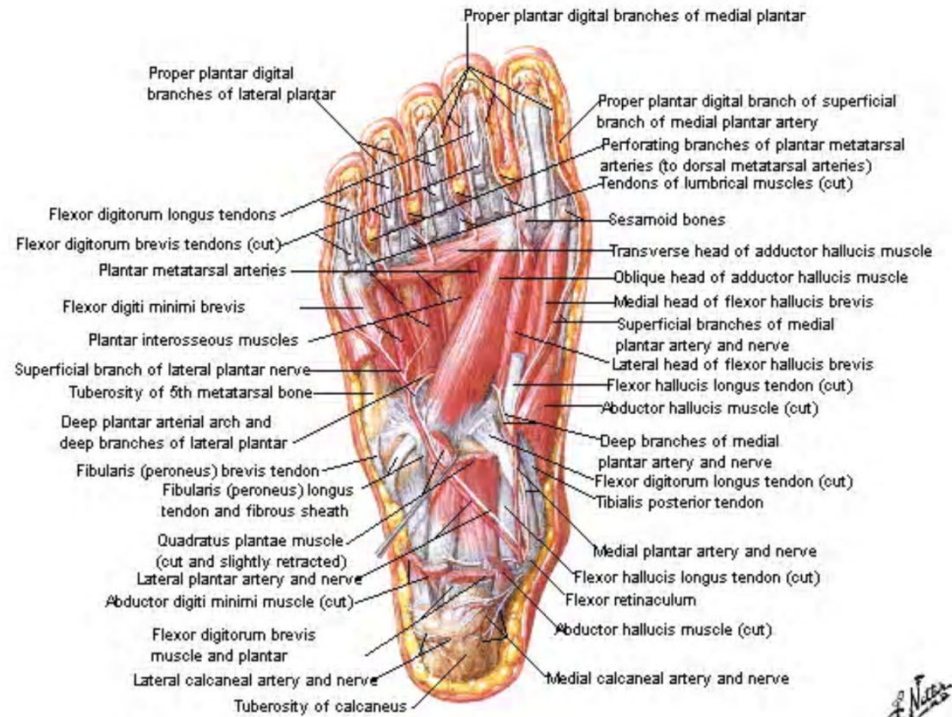

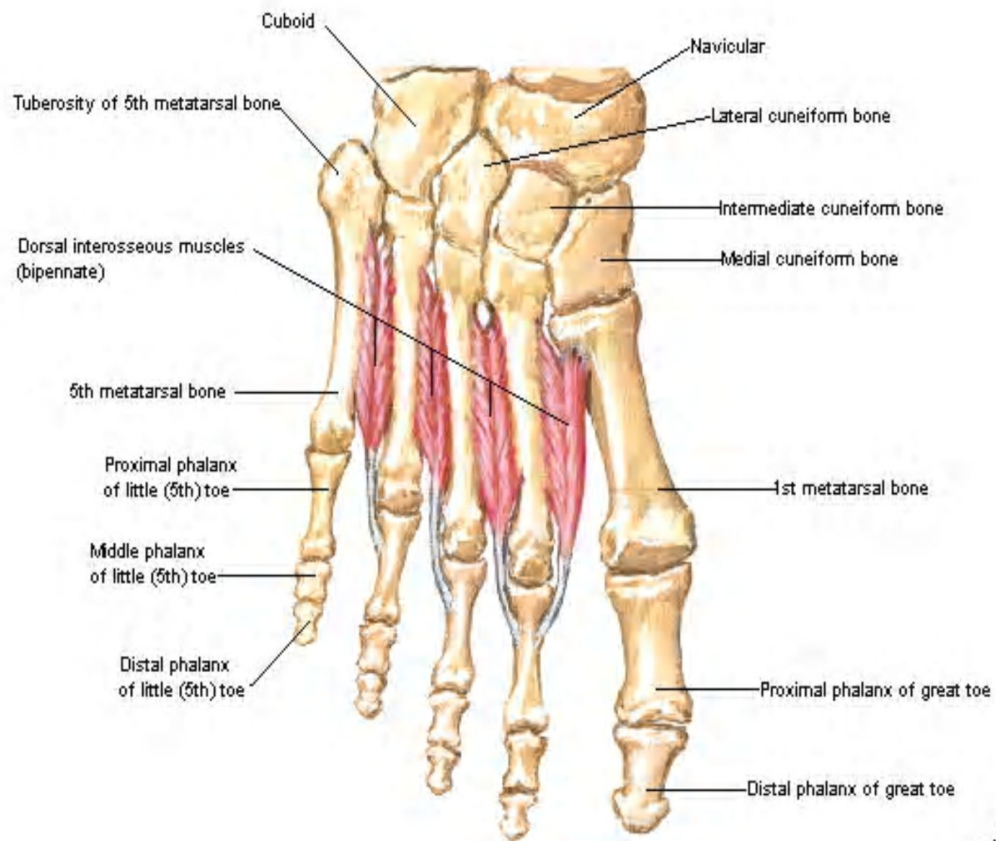

***Благодарю за внимание***