Переломы костей таза

Краткий обзор анатомии таза



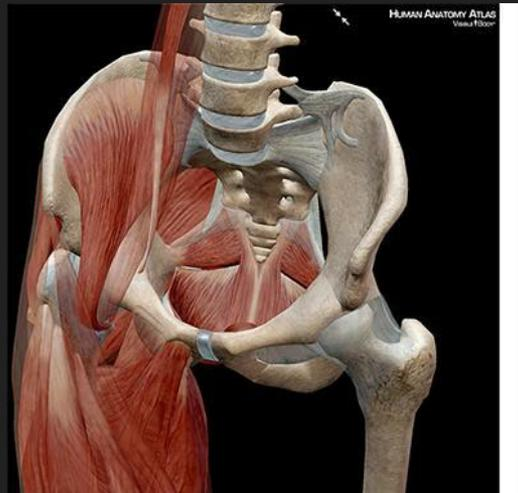

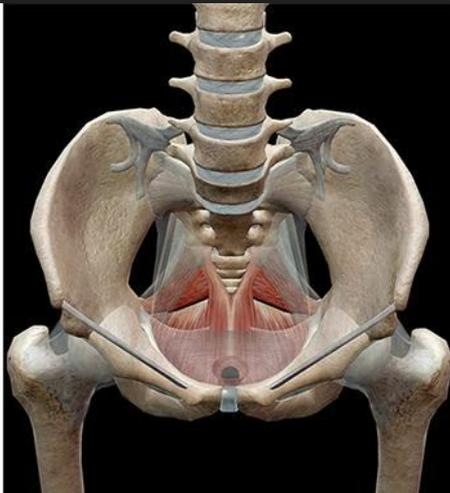

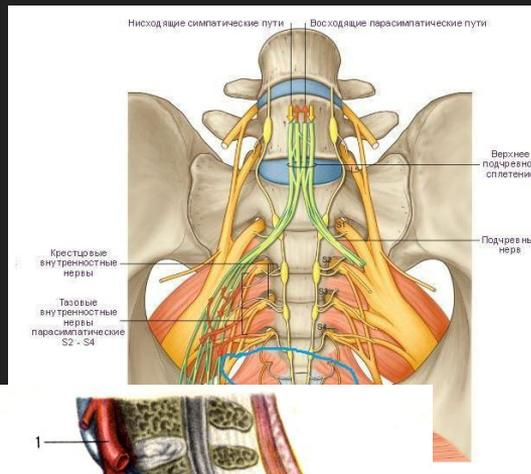

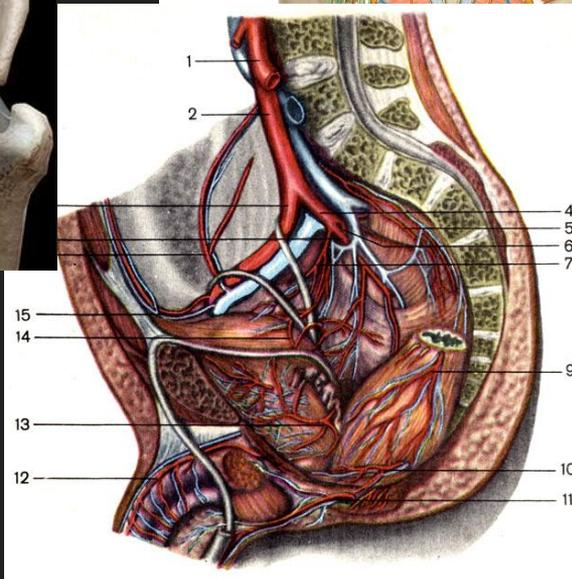

Биомеханика тазового кольца



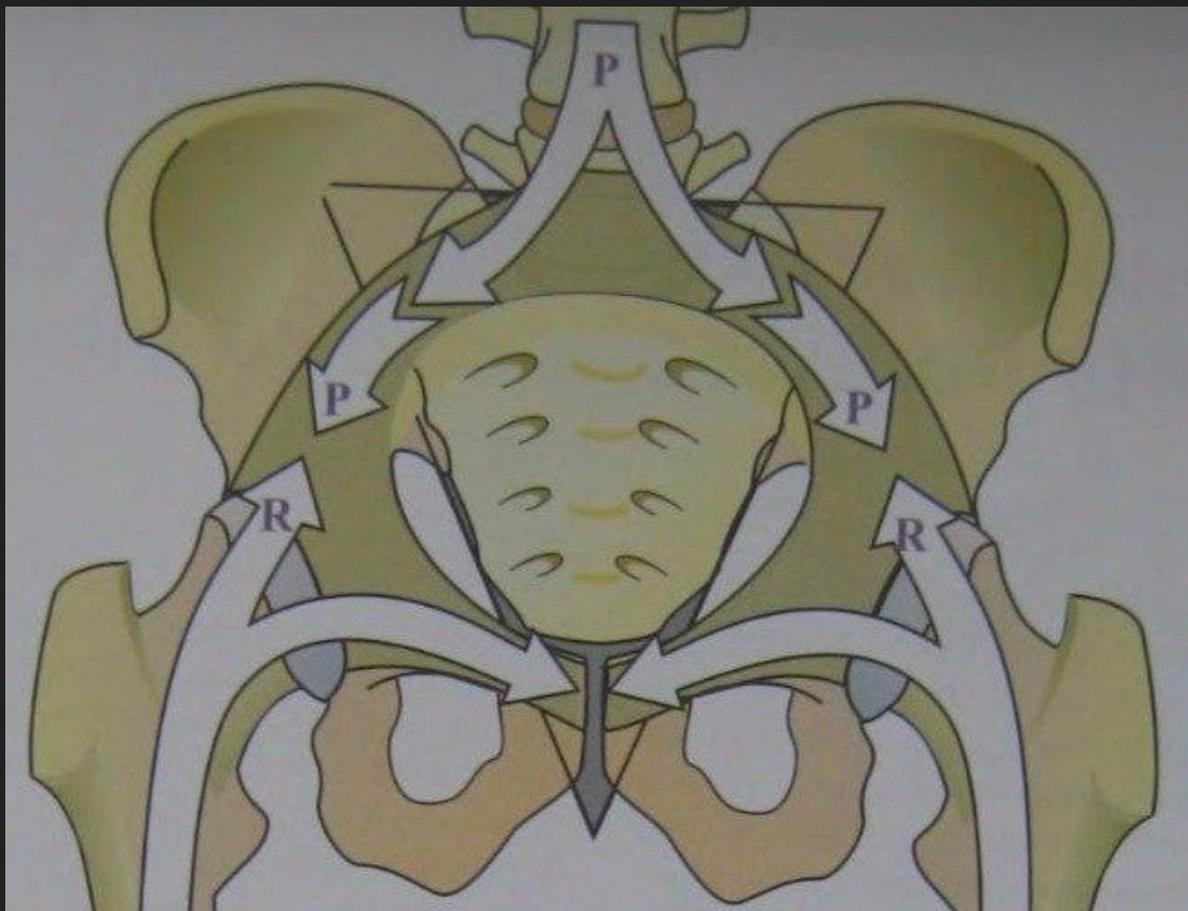

Механическая модель гемипельвиса



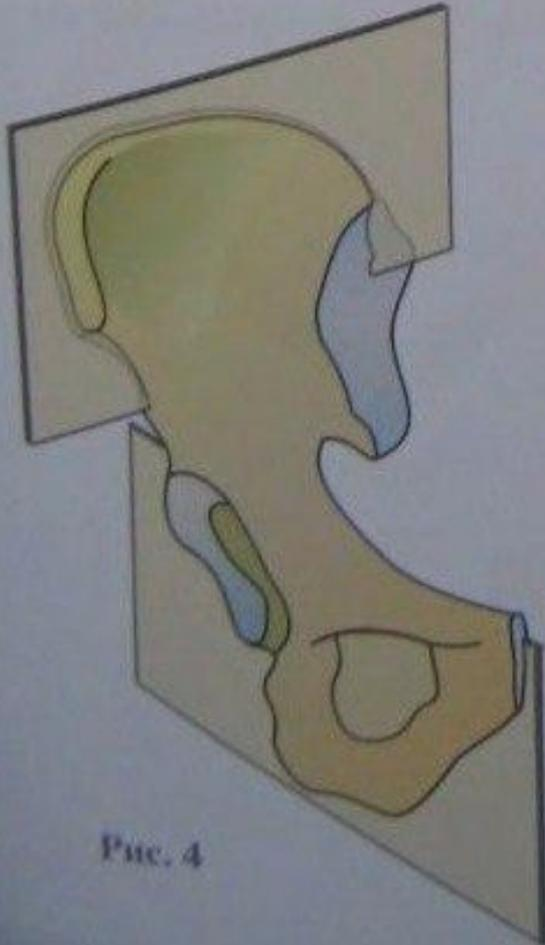

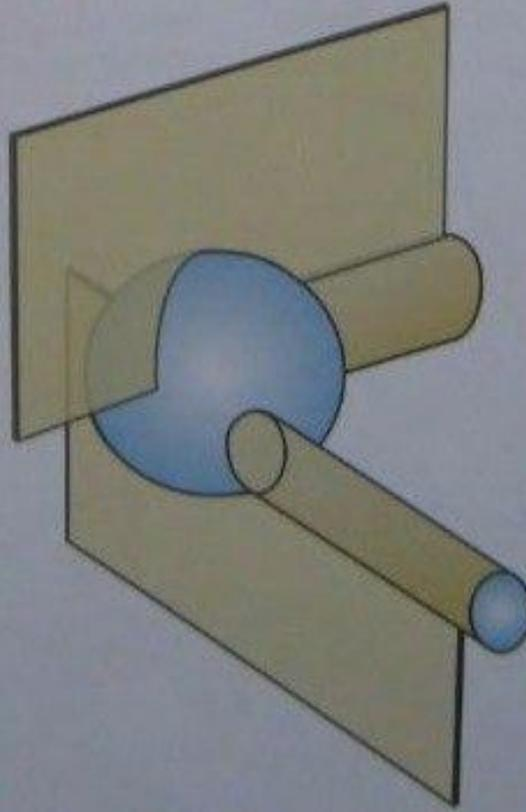

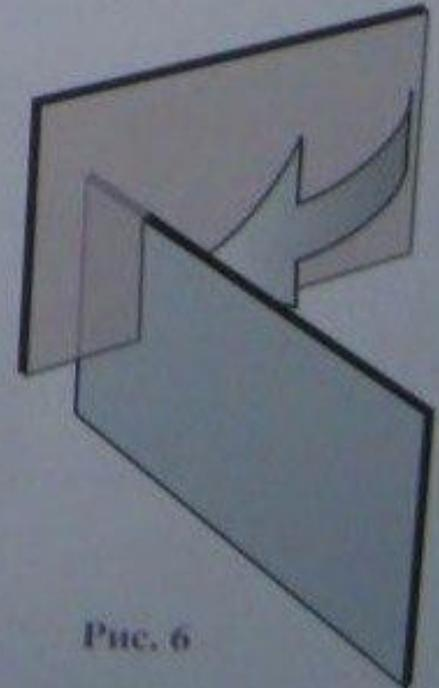

Объем движений и распределение сил в КПС



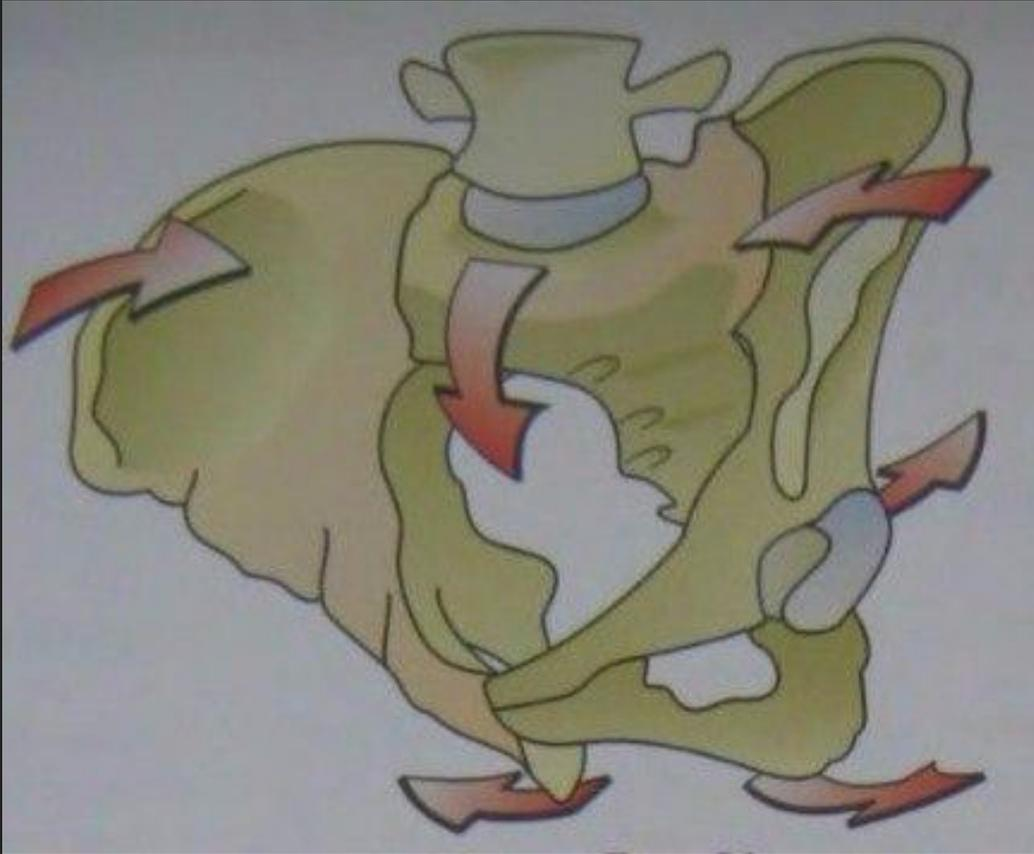

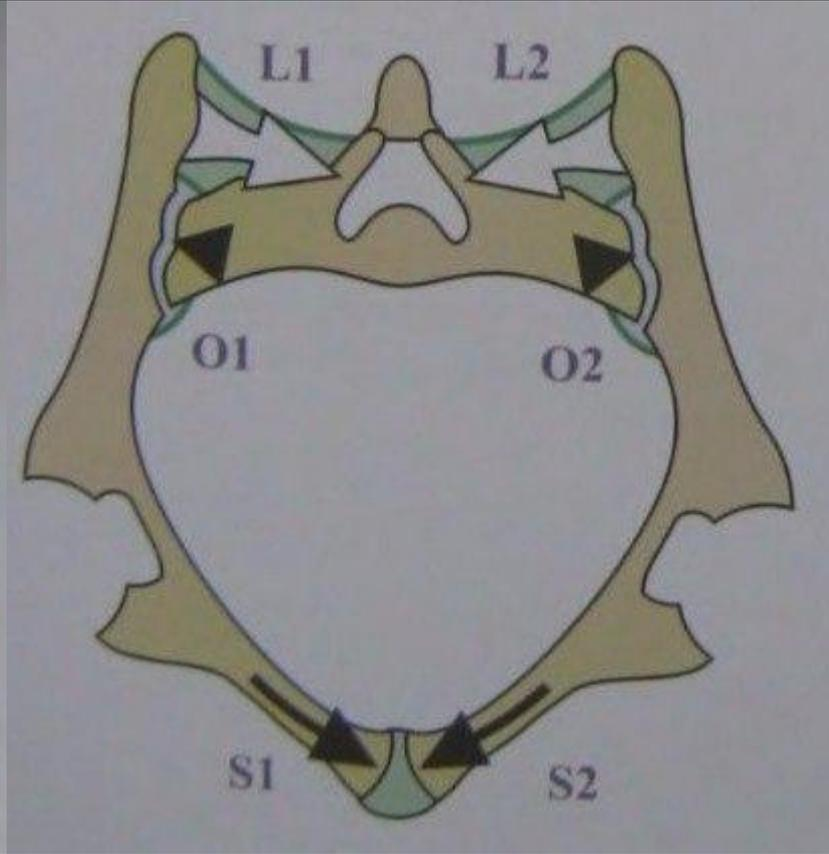

Механогенез повреждений таза



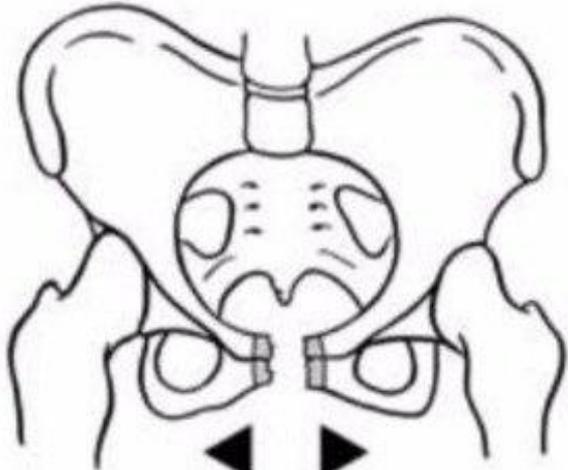

< 2,5 cm



a.p. compression



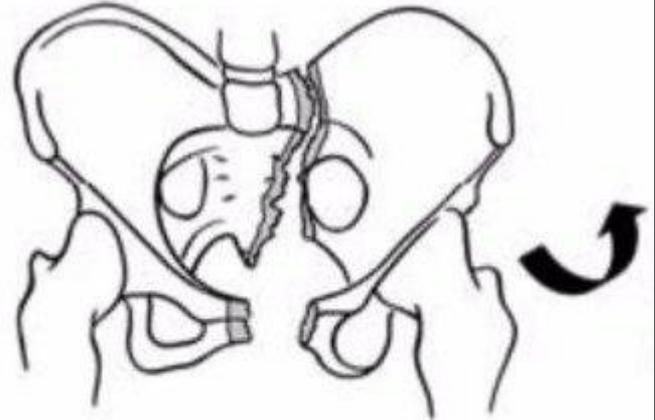

≥ 2,5 cm



a.p. compression



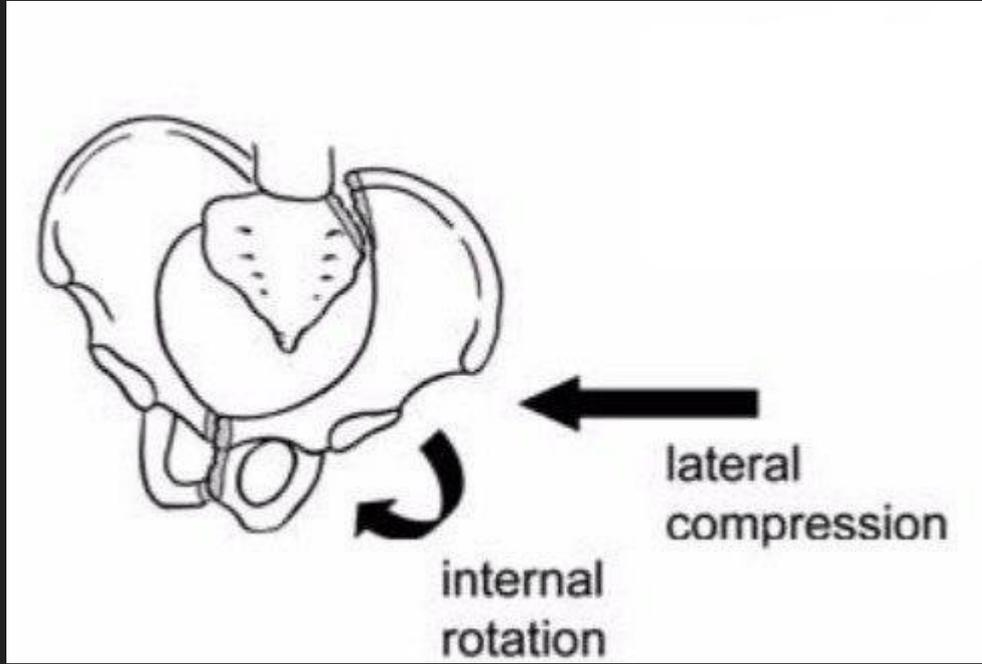

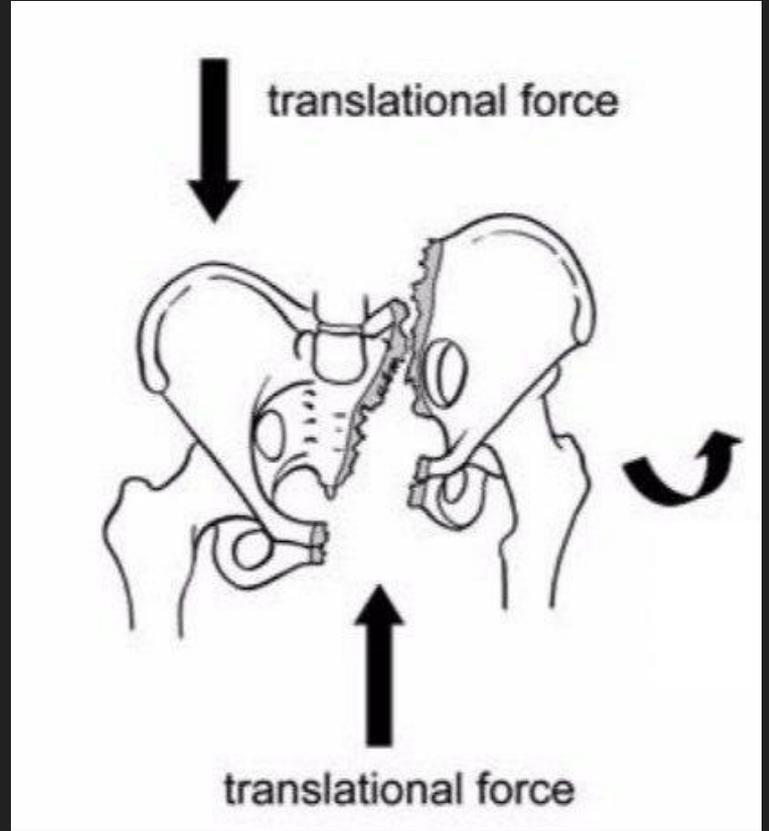

Классификация переломов



61-A1



61-A2



61-A3



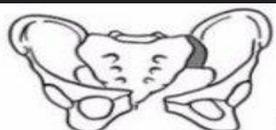

61-B1



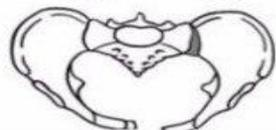

61-B2



61-B3



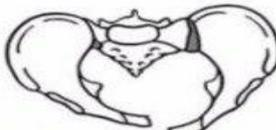

61-C1



61-C2



61-C3

Осмотр больного с подозрением на переломы костей таза

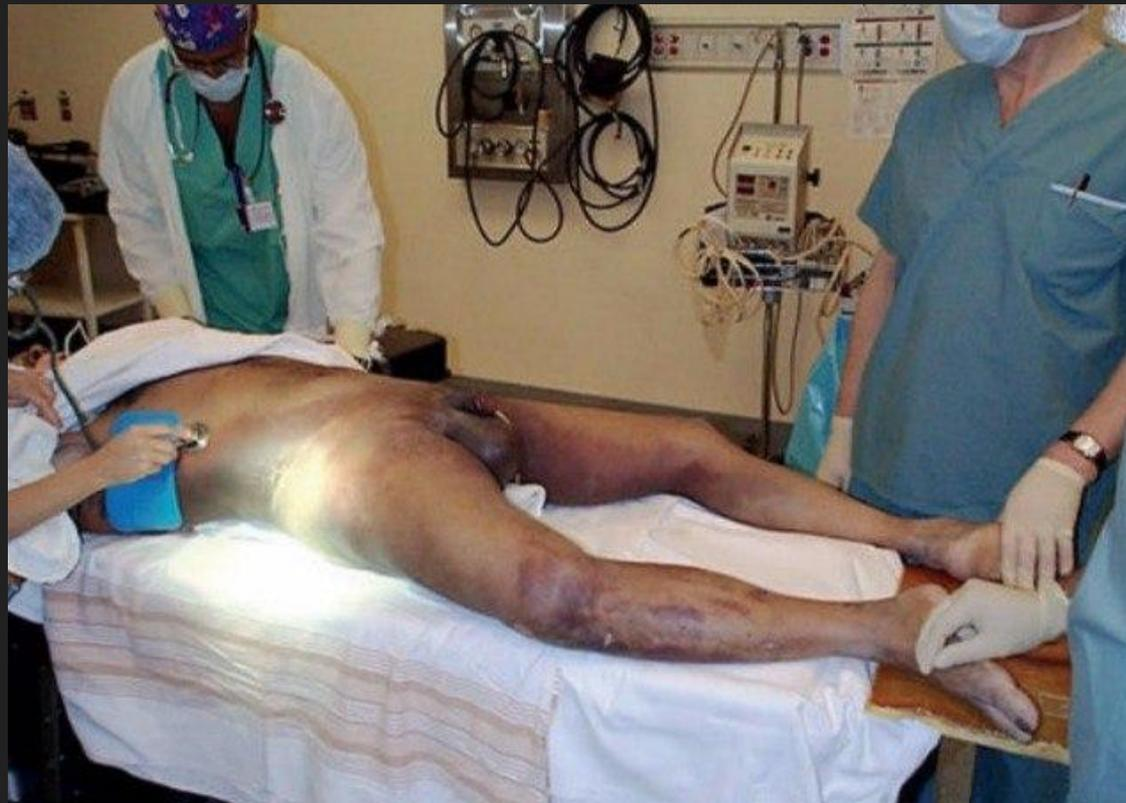

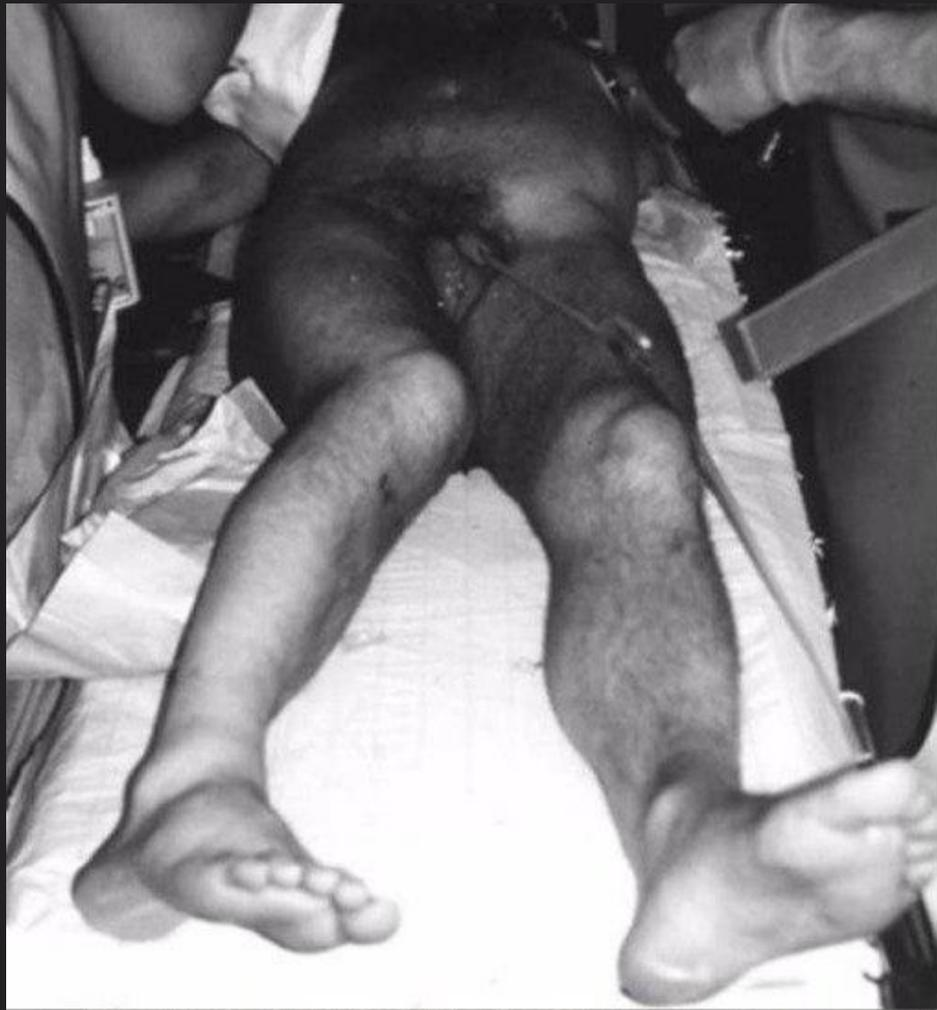

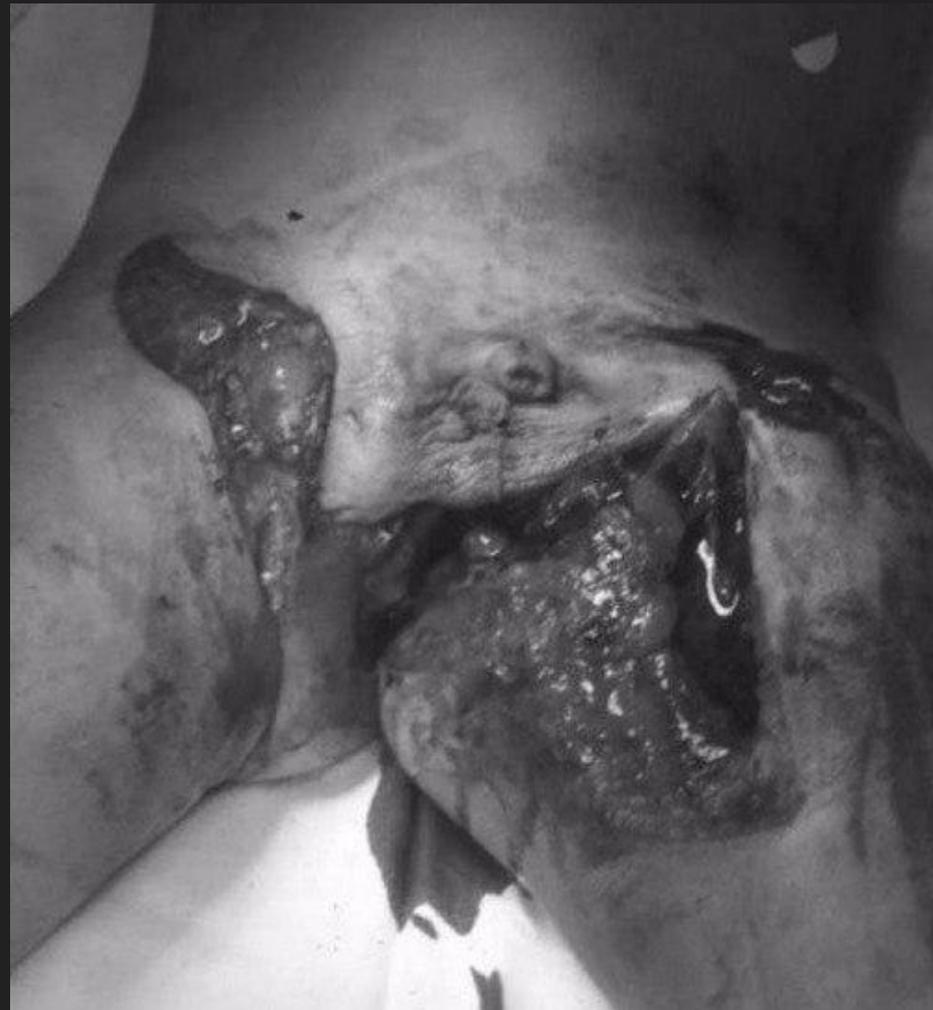

Рентген-диагностика

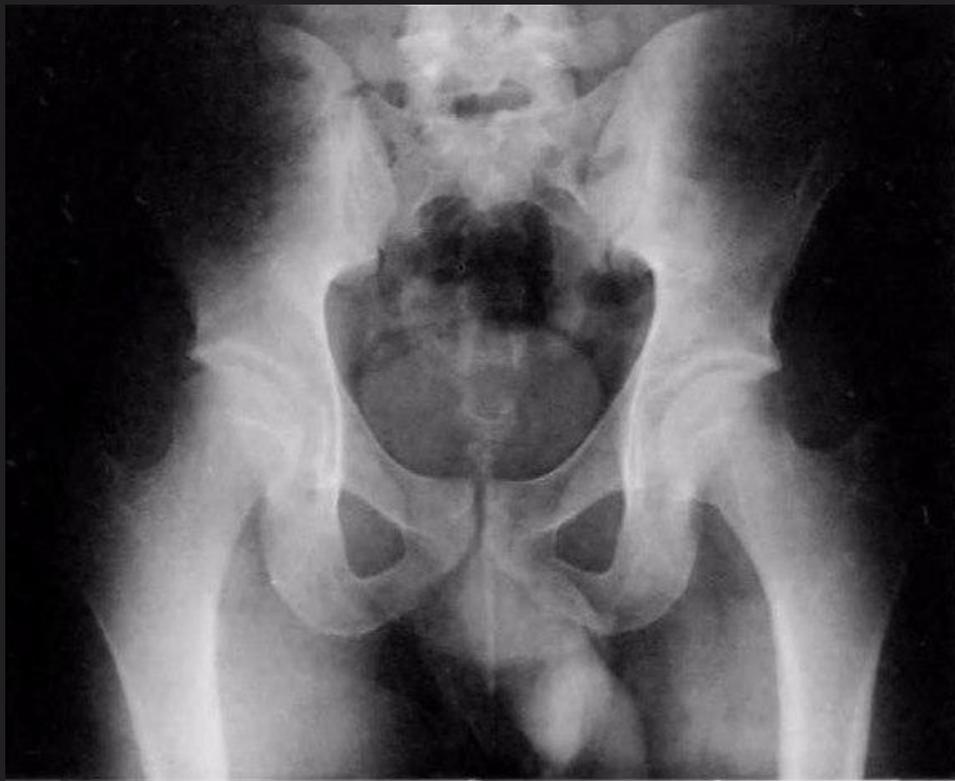

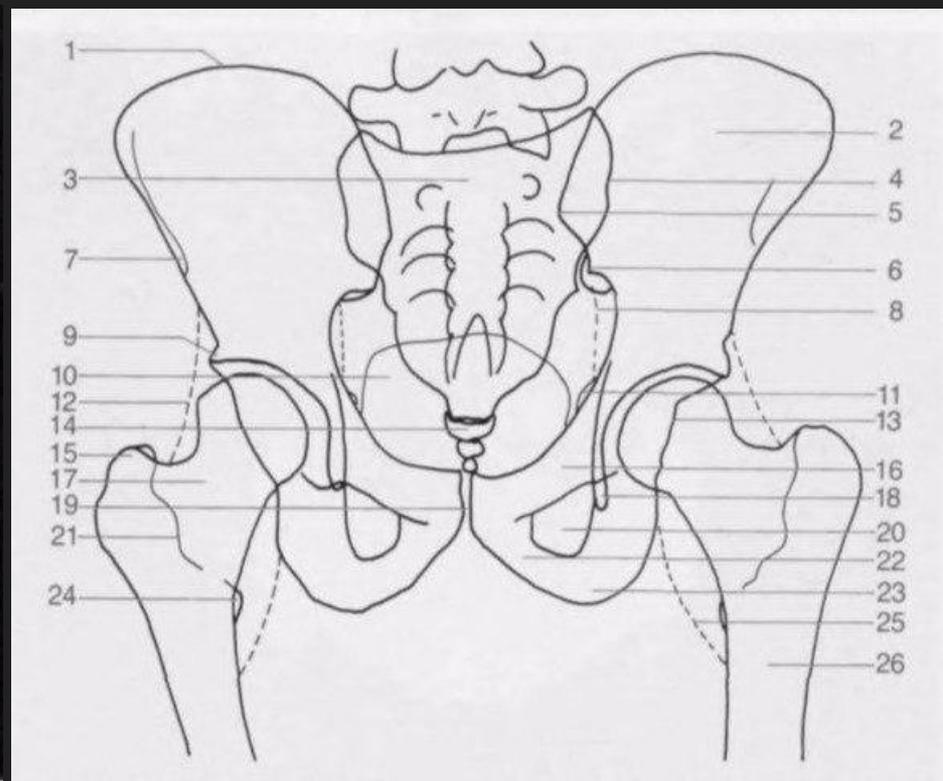

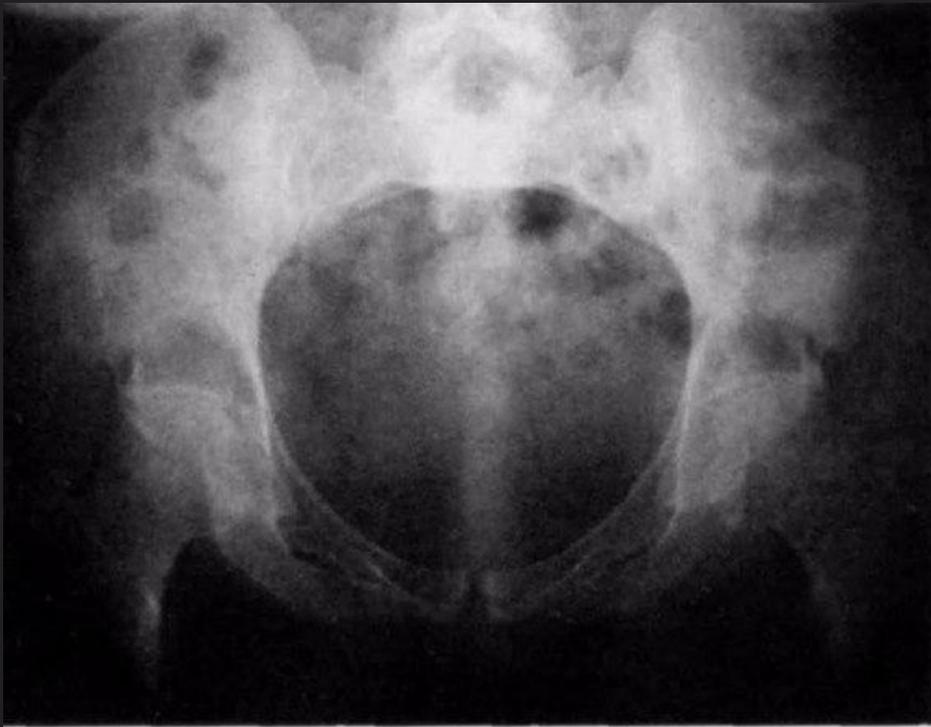

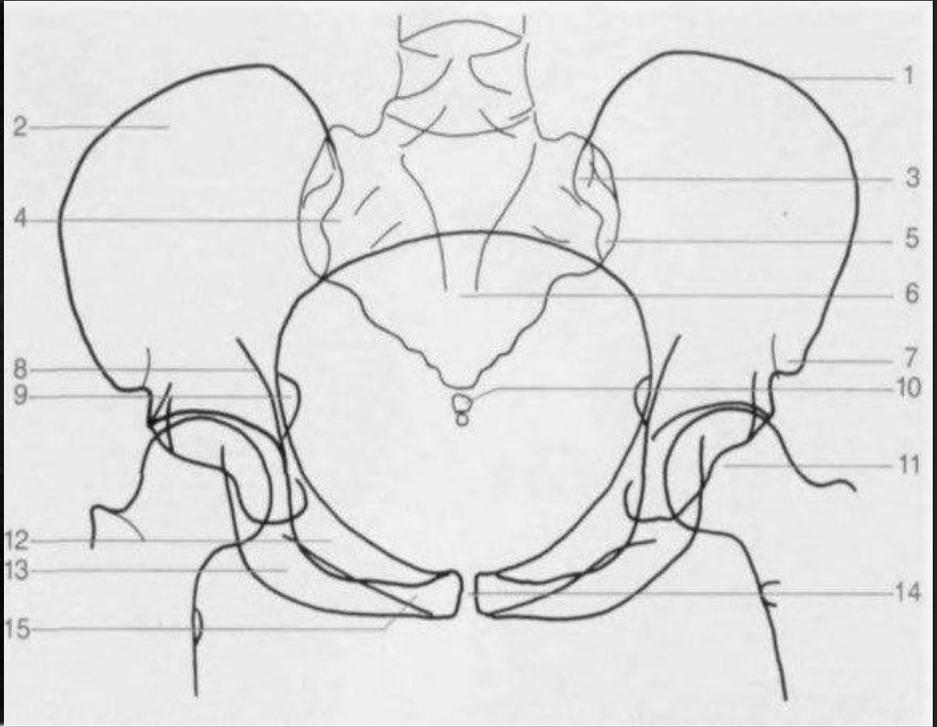

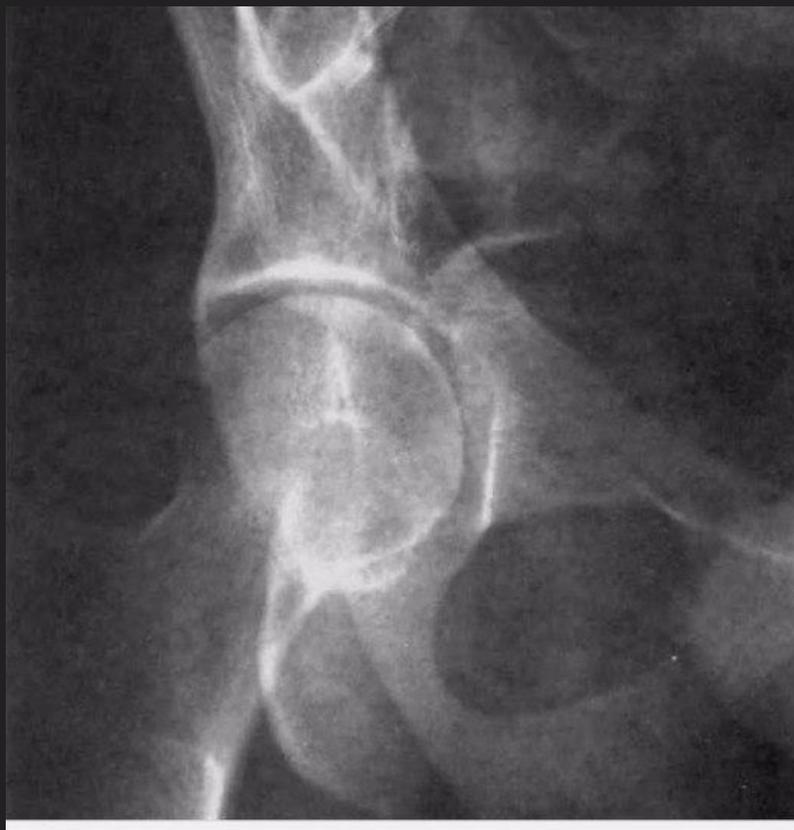

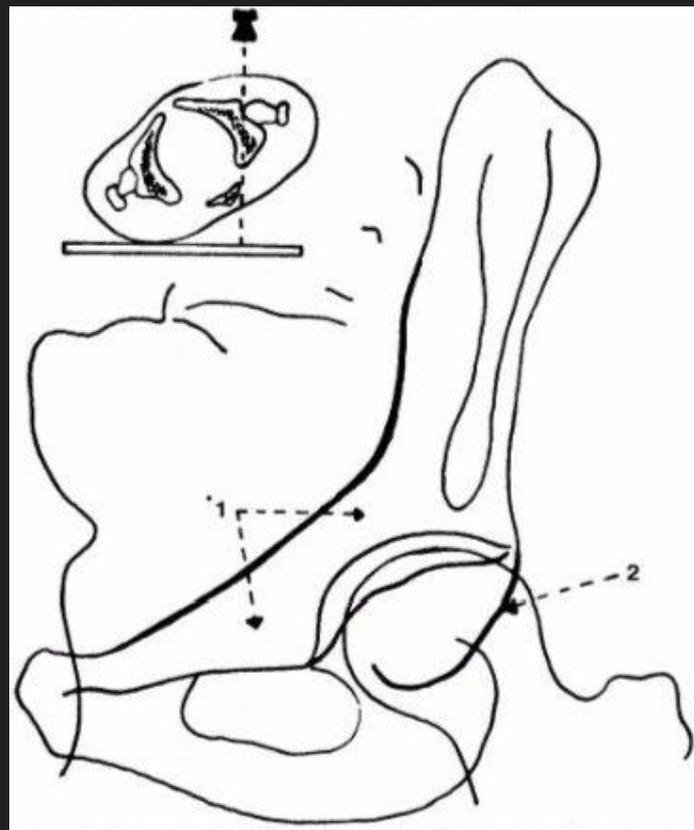

Компьютерная томография

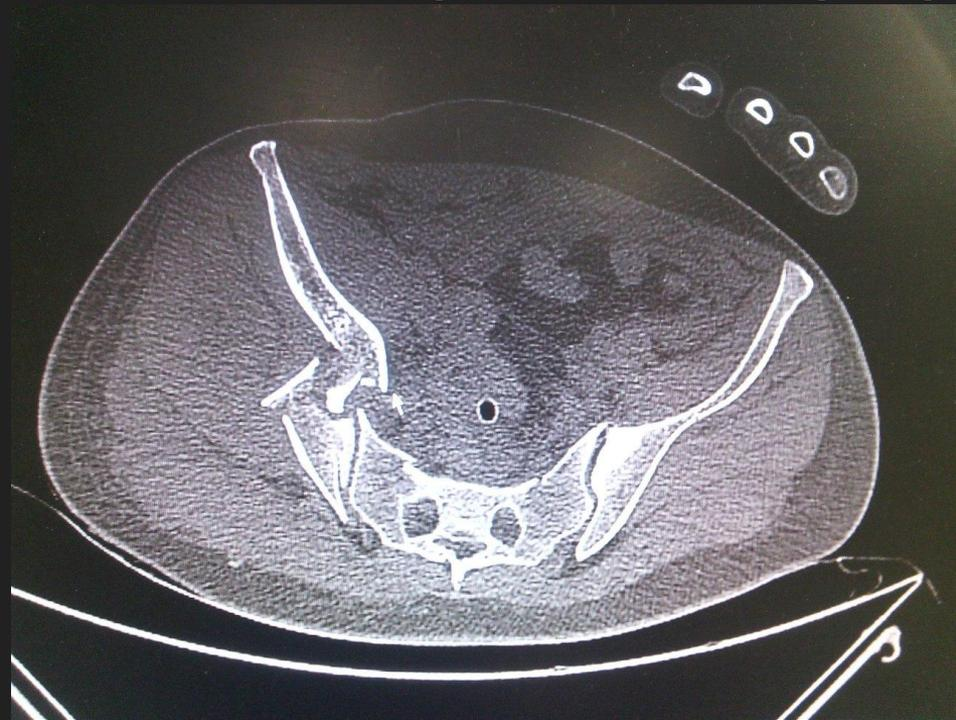

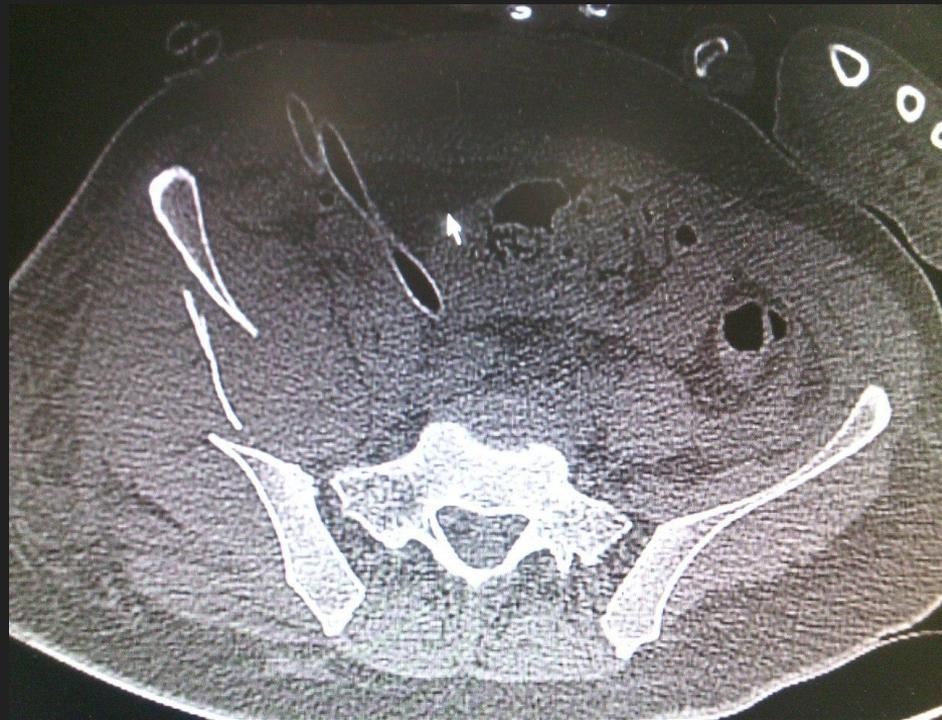

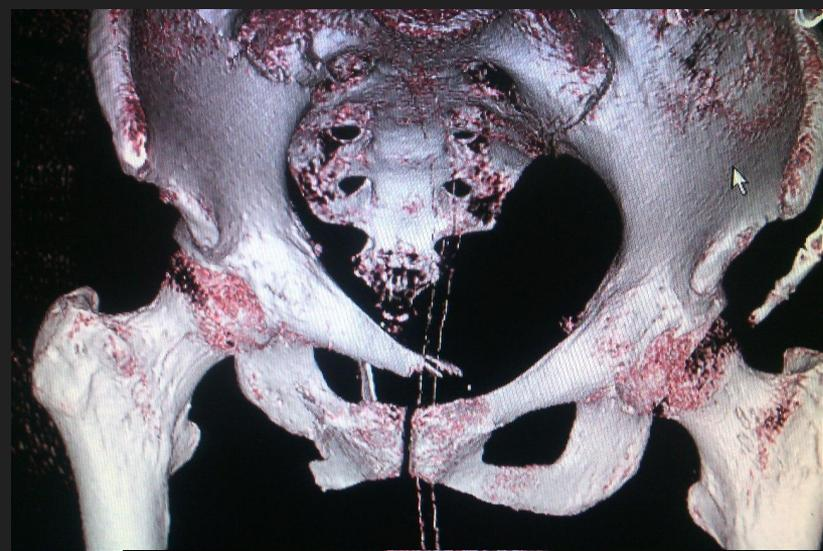

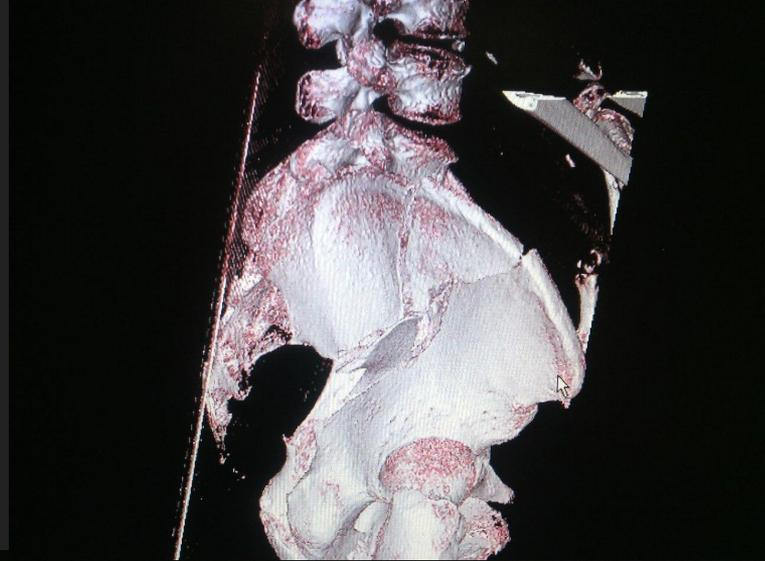

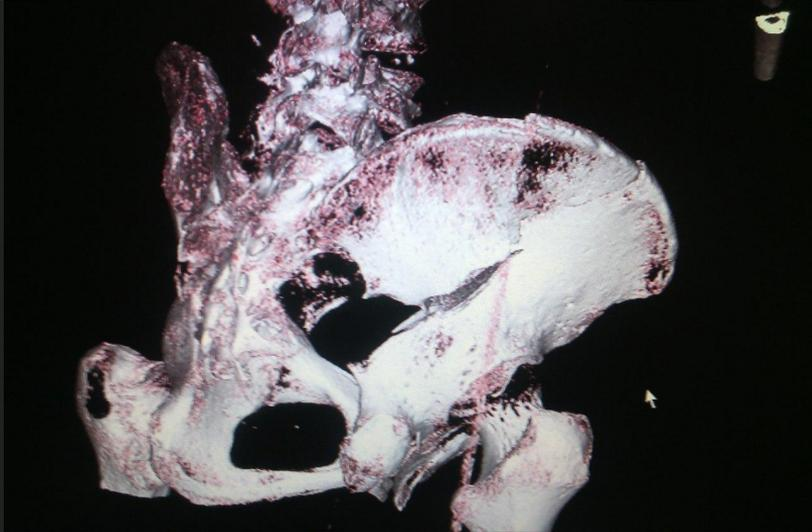

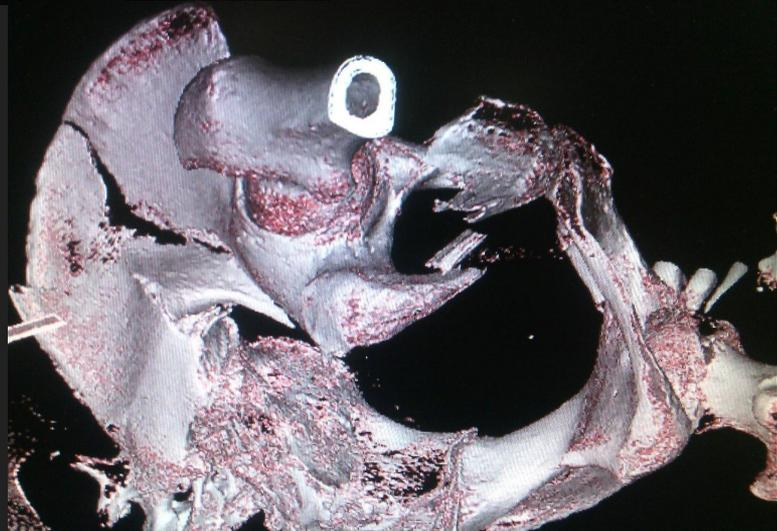

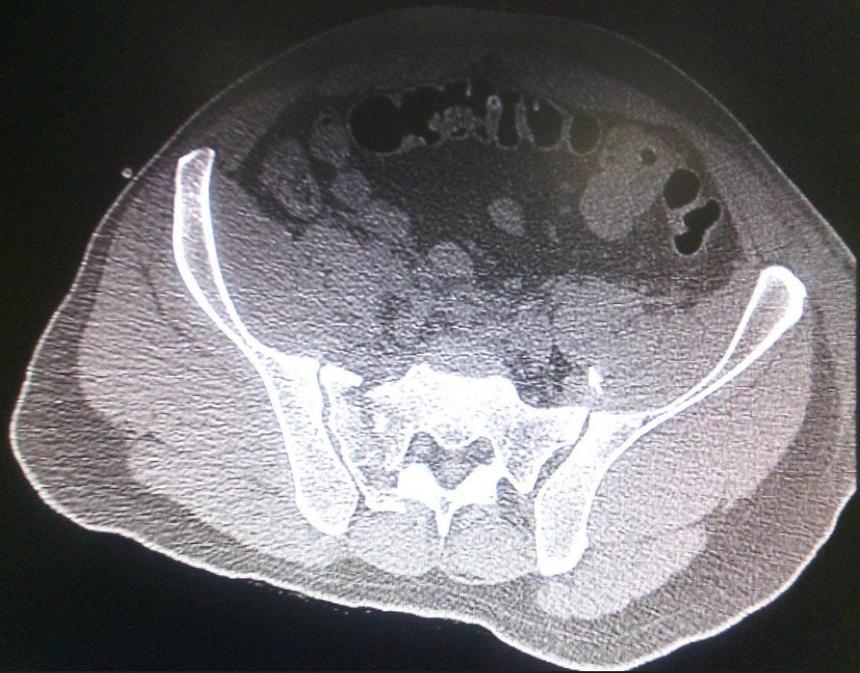

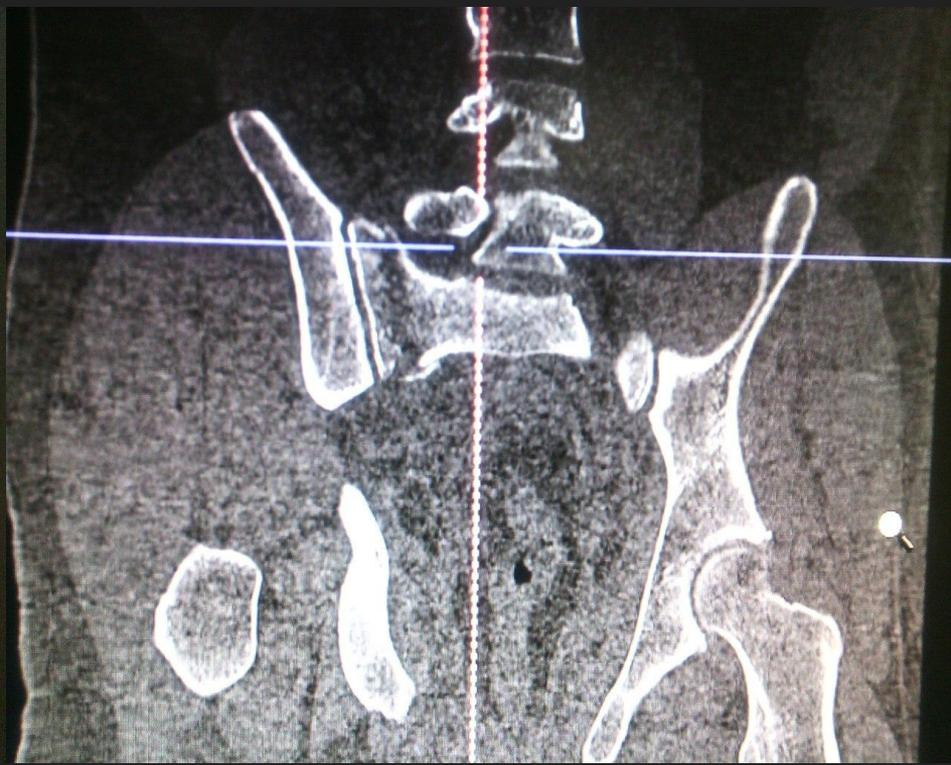

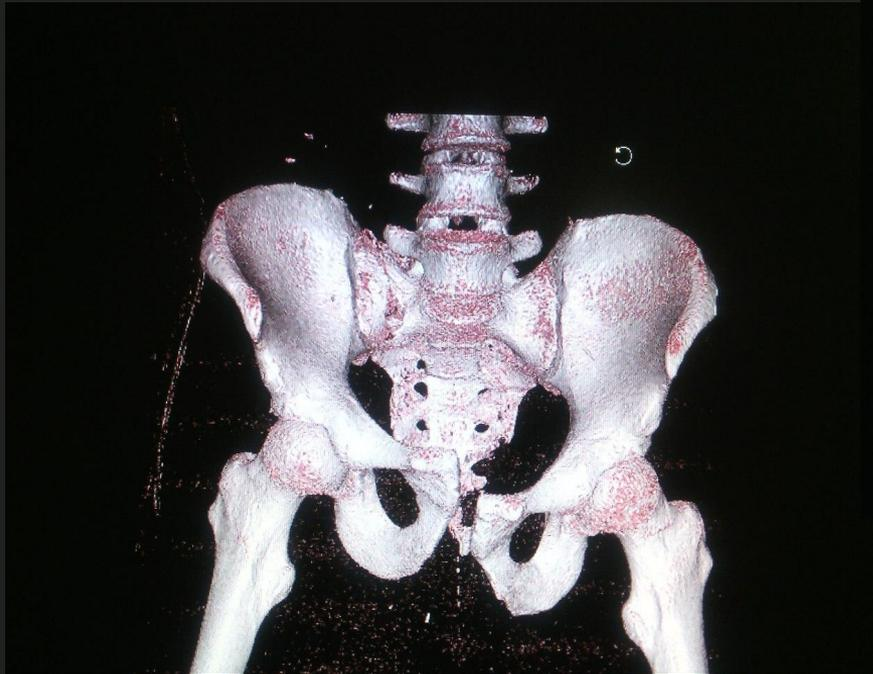

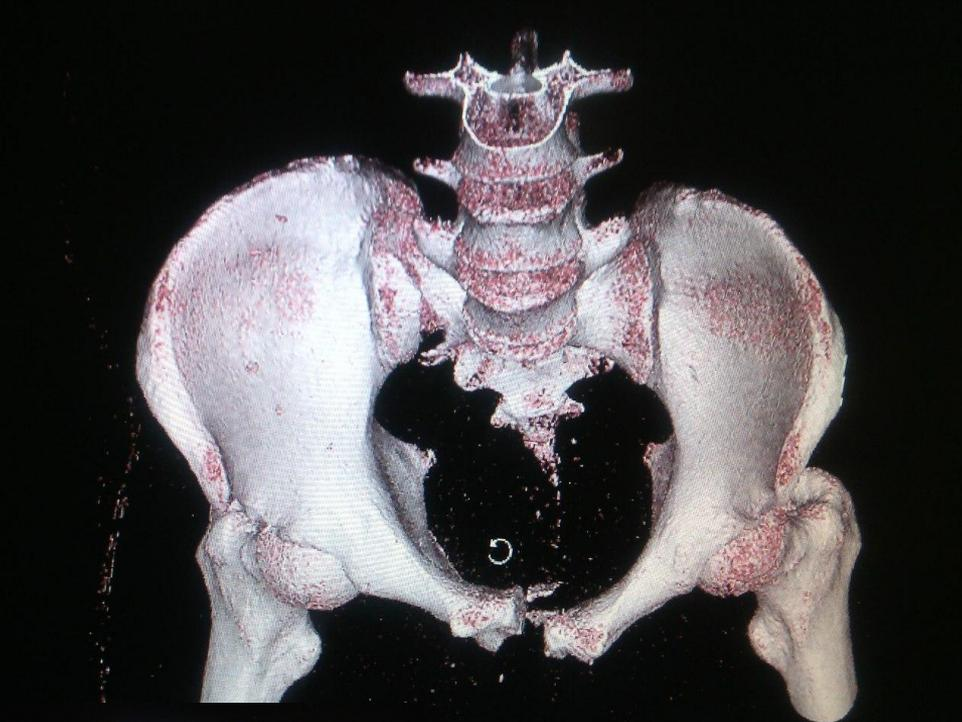

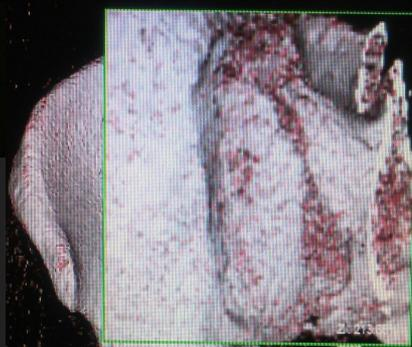

Оказание помощи на догоспитальном этапе оказания помощи



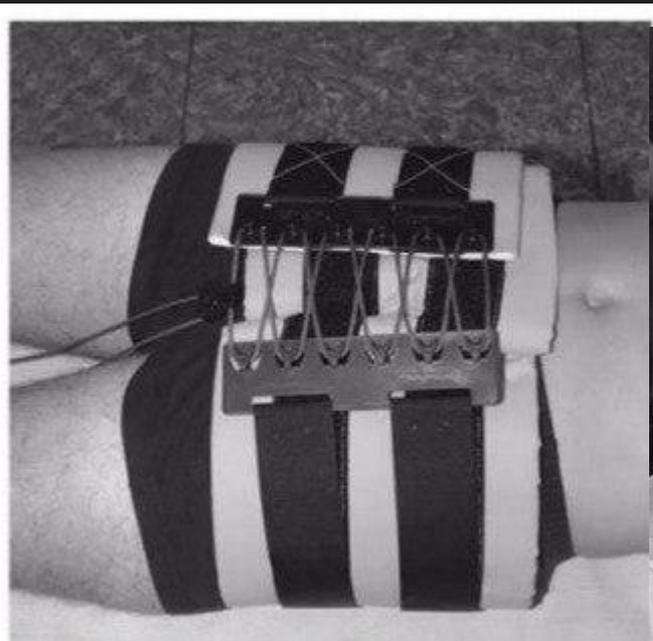

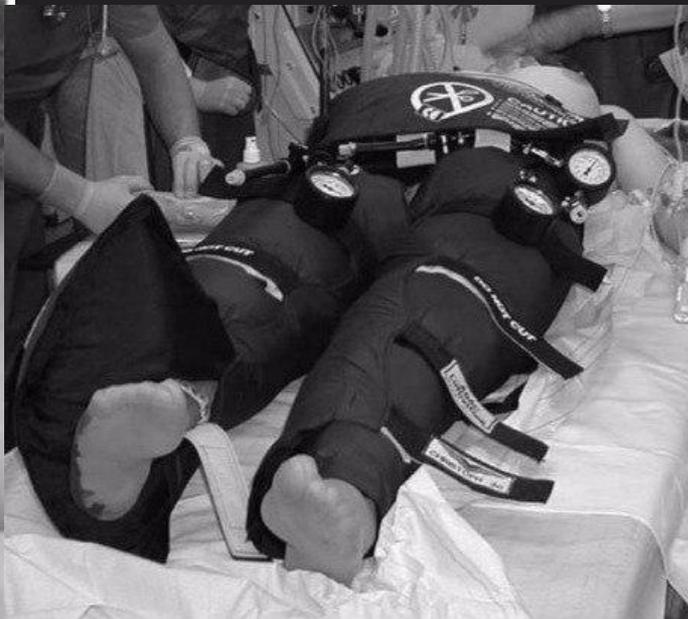

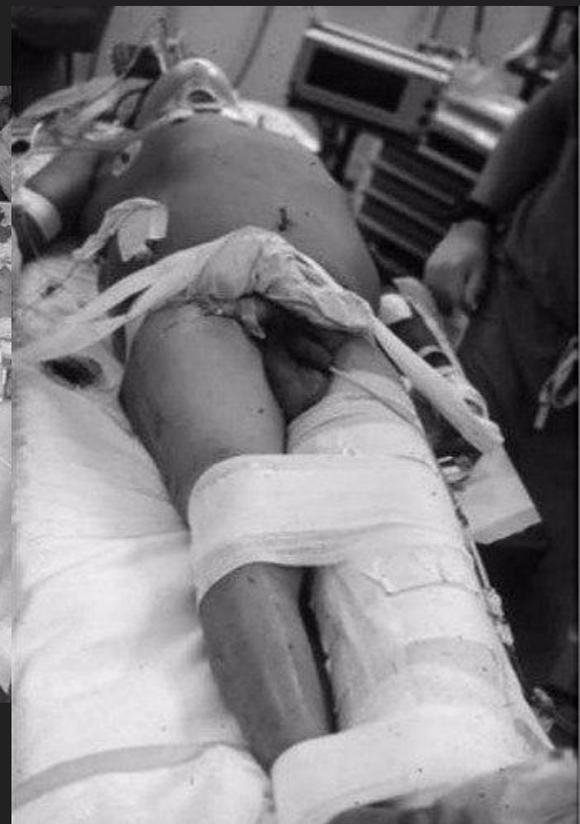

Госпитальный этап оказания помощи

