**Topic № 6.** Necrosis. Clinico-morphological forms of necrosis, outcomes. Apoptosis. Comparative characteristic of necrosis & apoptosis.

Prepared by  
d.m.s. Shabdarbaeva D.M.

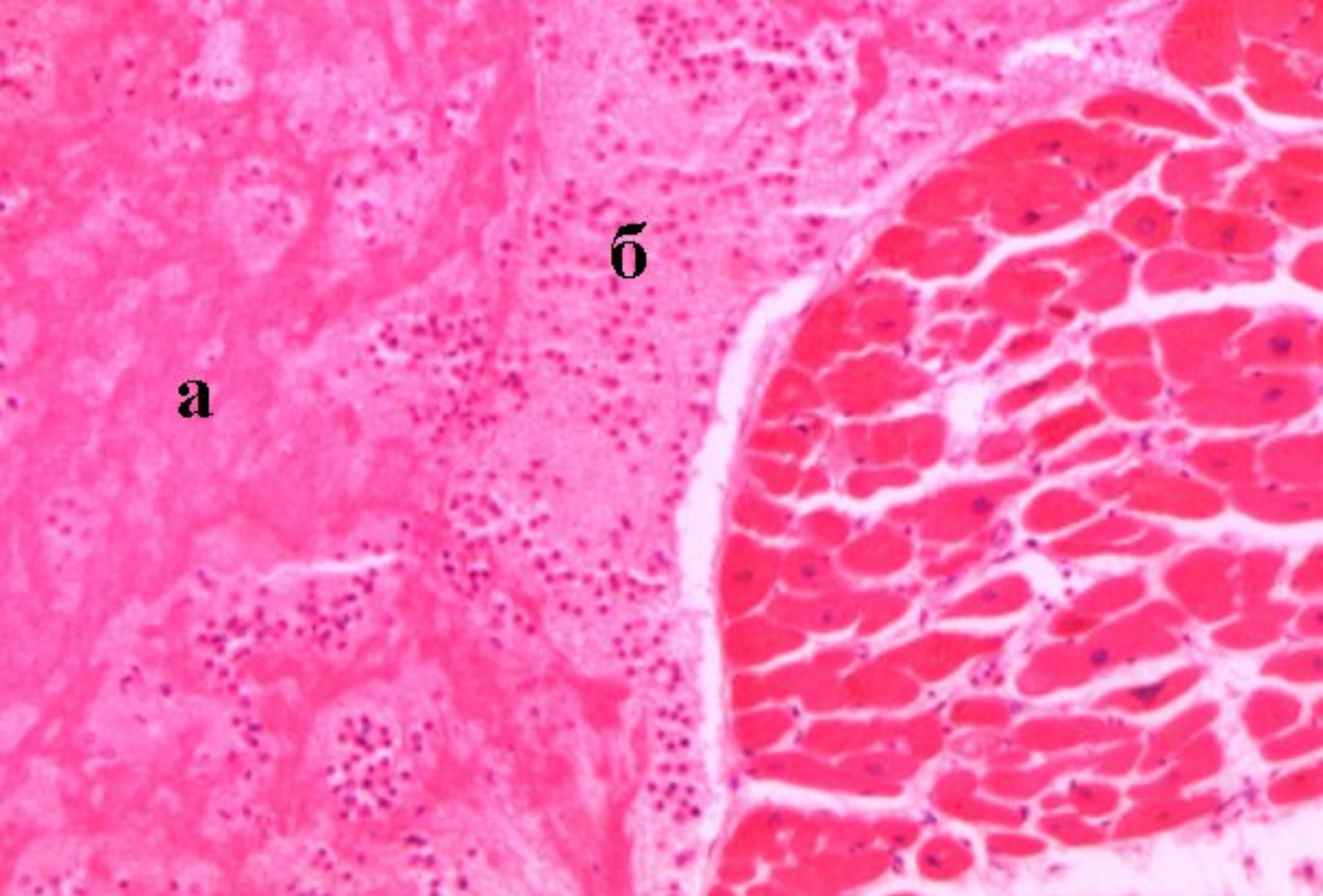

Myocardial infarction  
a – zone of necrosis; б – leucocytic infiltration



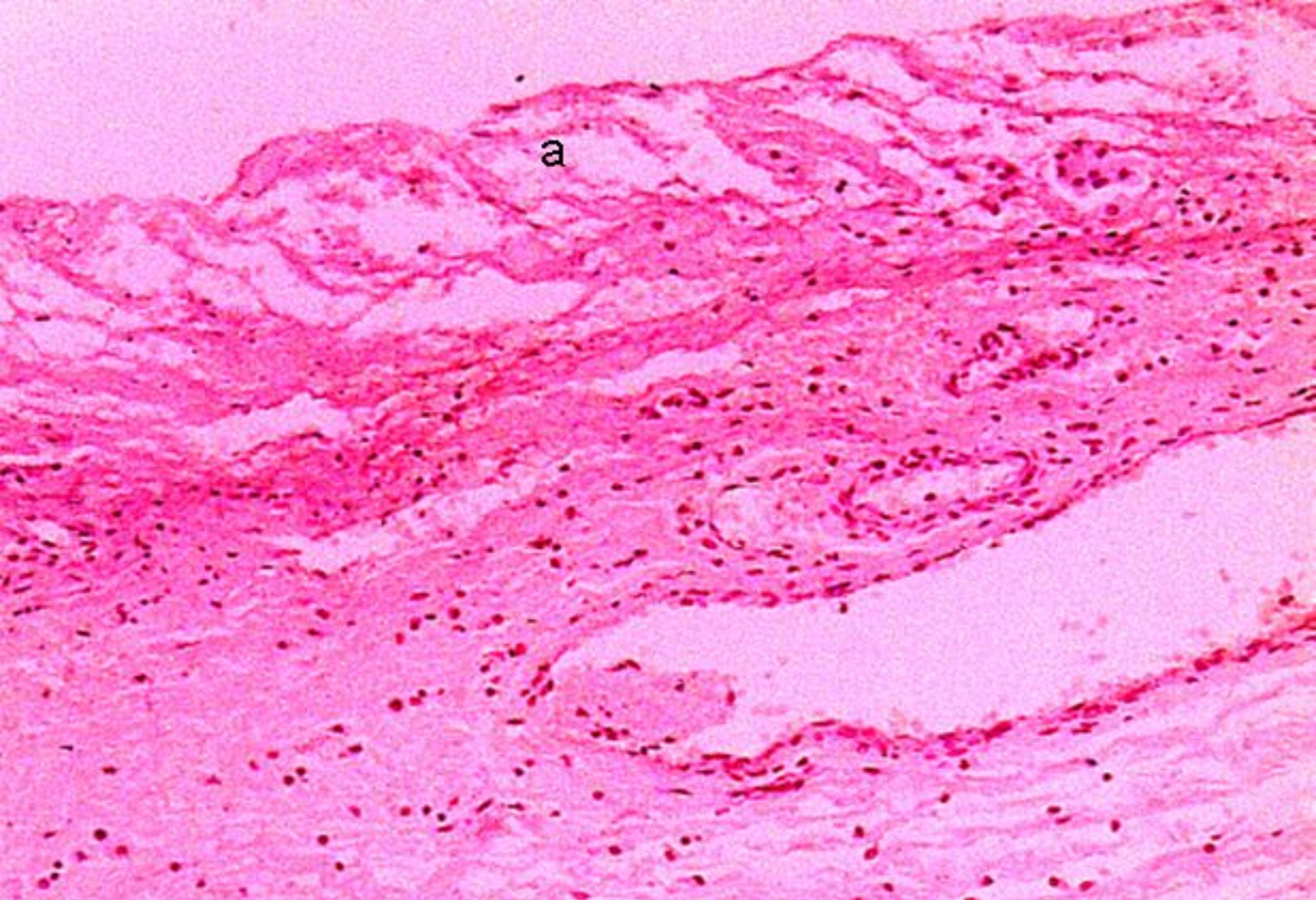

Necrotic ileitis

a – foci of necrosis of mucous membrane of small intestine



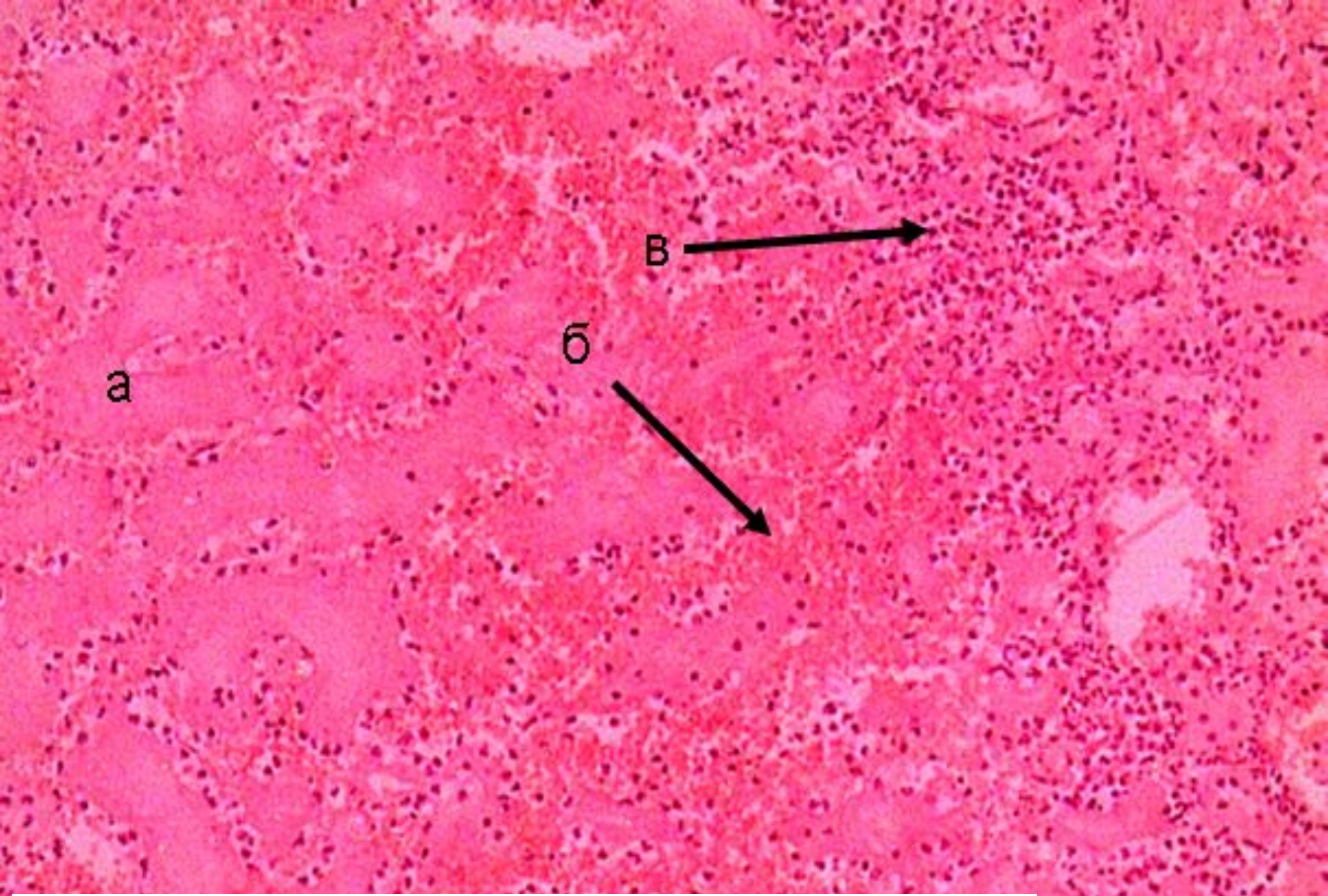

Ischemic kidney infarction with zone of demarcation inflammation  
a – necrosis; б – hemorrhages; c – accumulation of leucocytes