Онтогенез, морфология и физиология слухового анализатора

Выполнила студентка 1 курса, 3 группы

Миронова Мария Александровна

Строение органа слуха

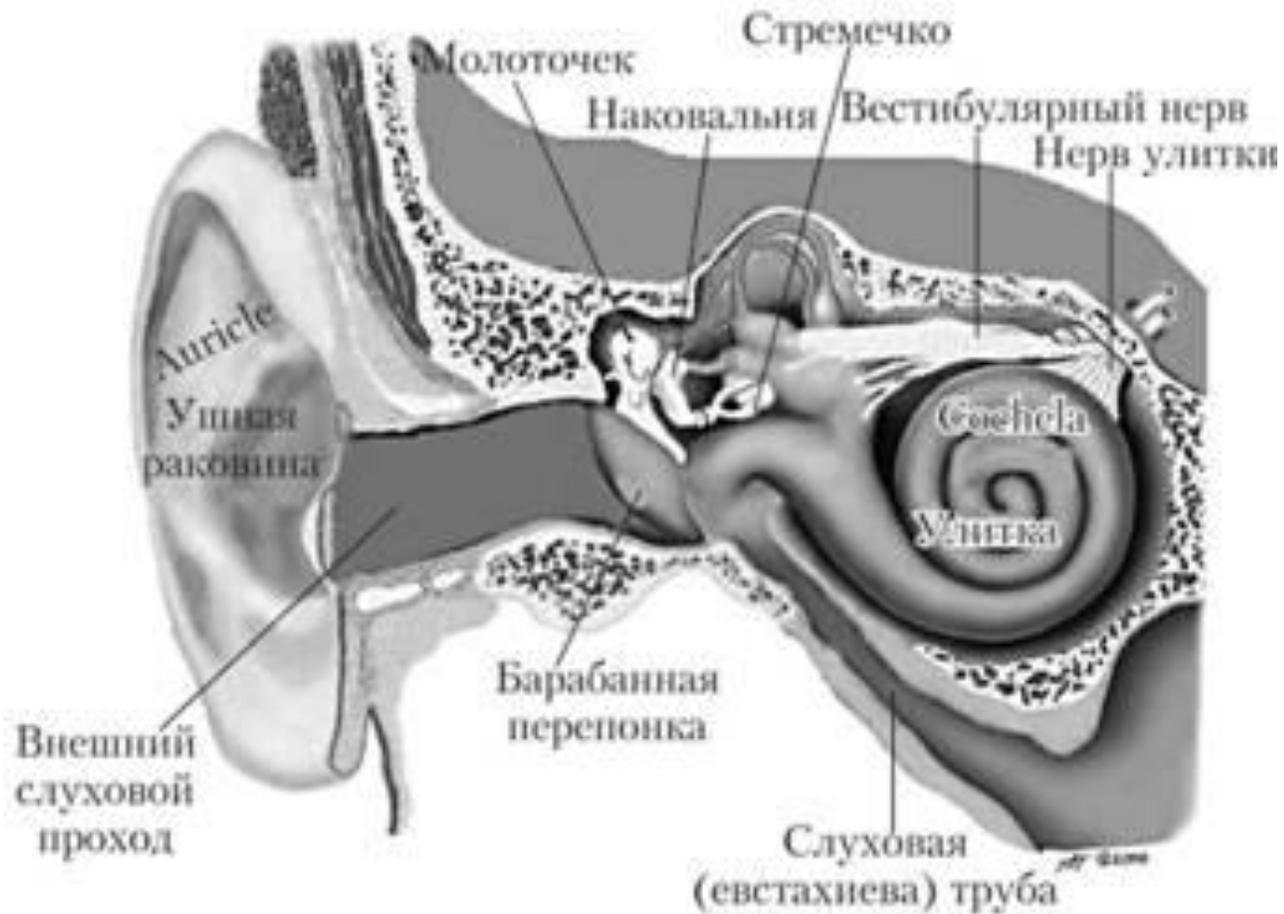

- Наружное ухо
- Среднее ухо
- Внутреннее ухо





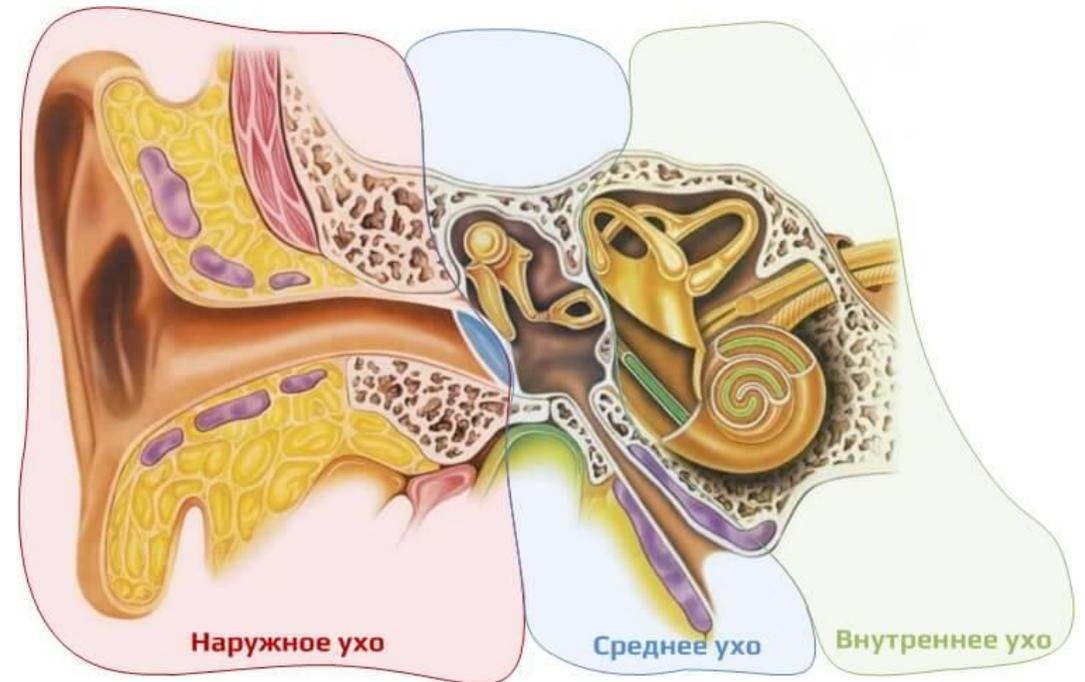

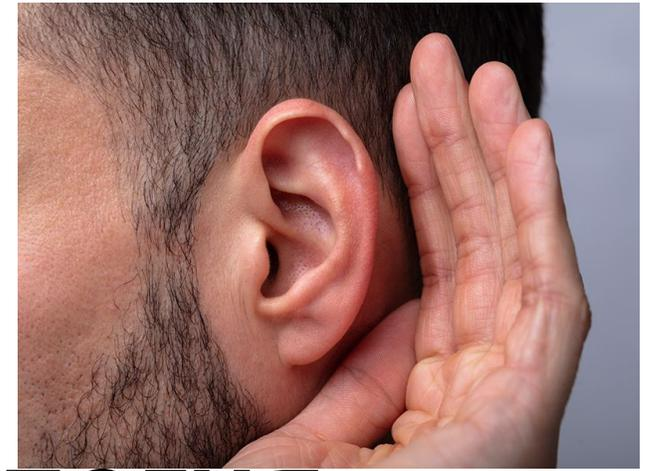

Морфология и физиология наружного уха

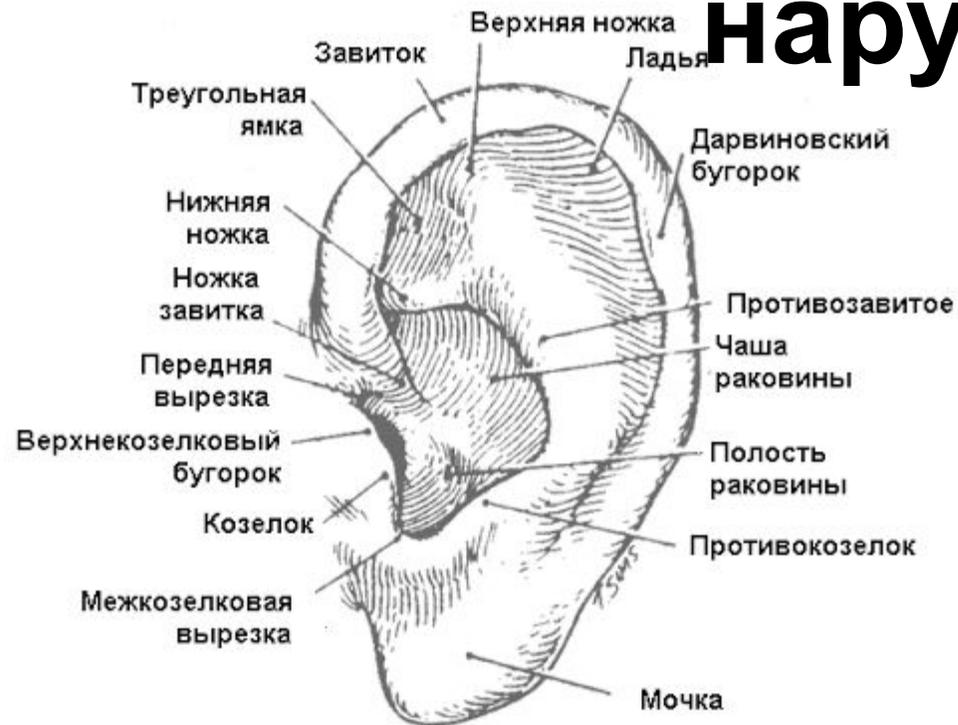

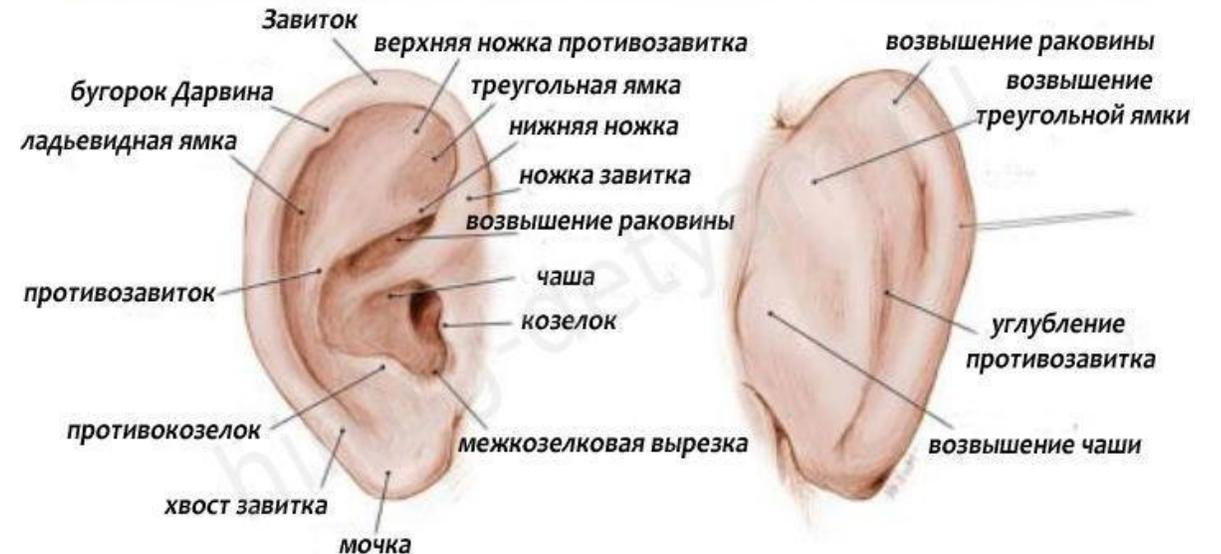

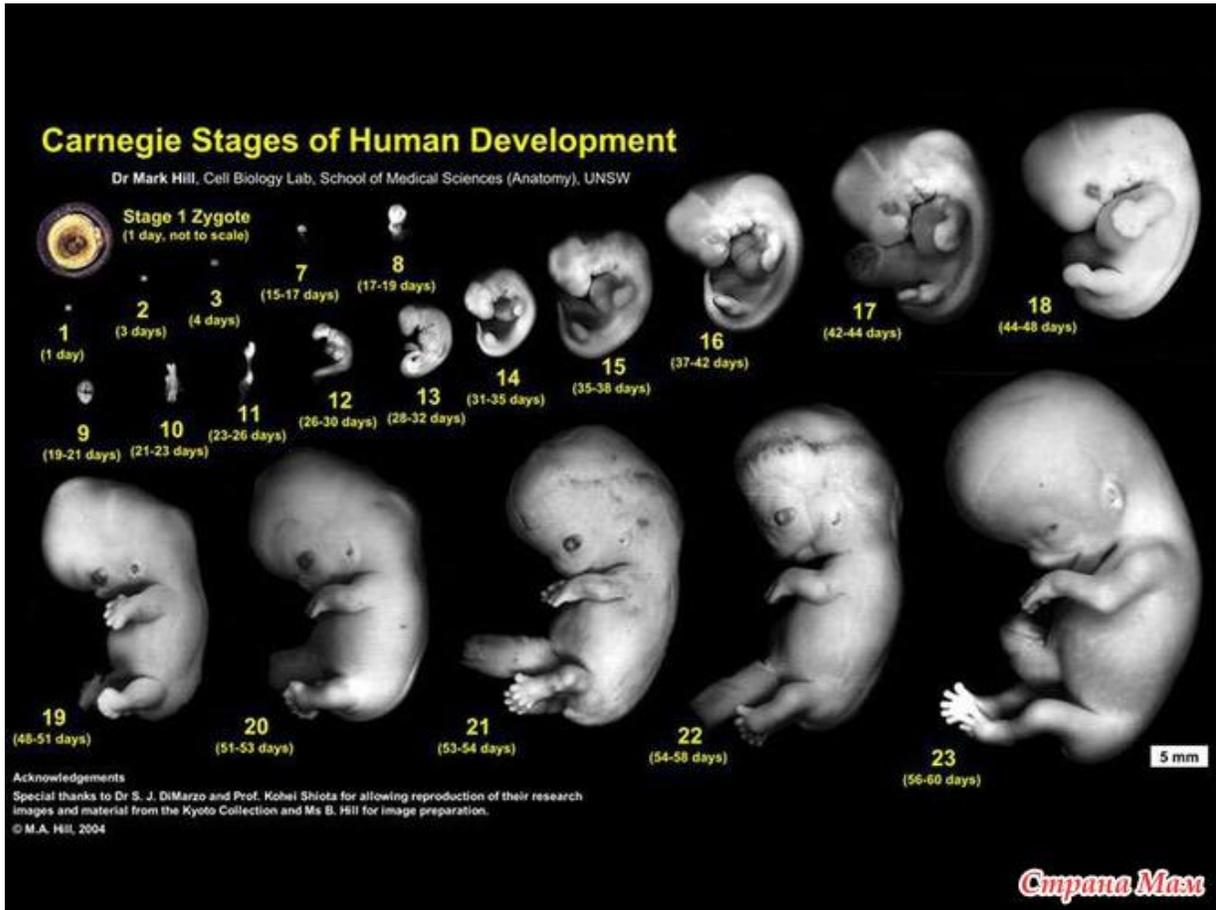

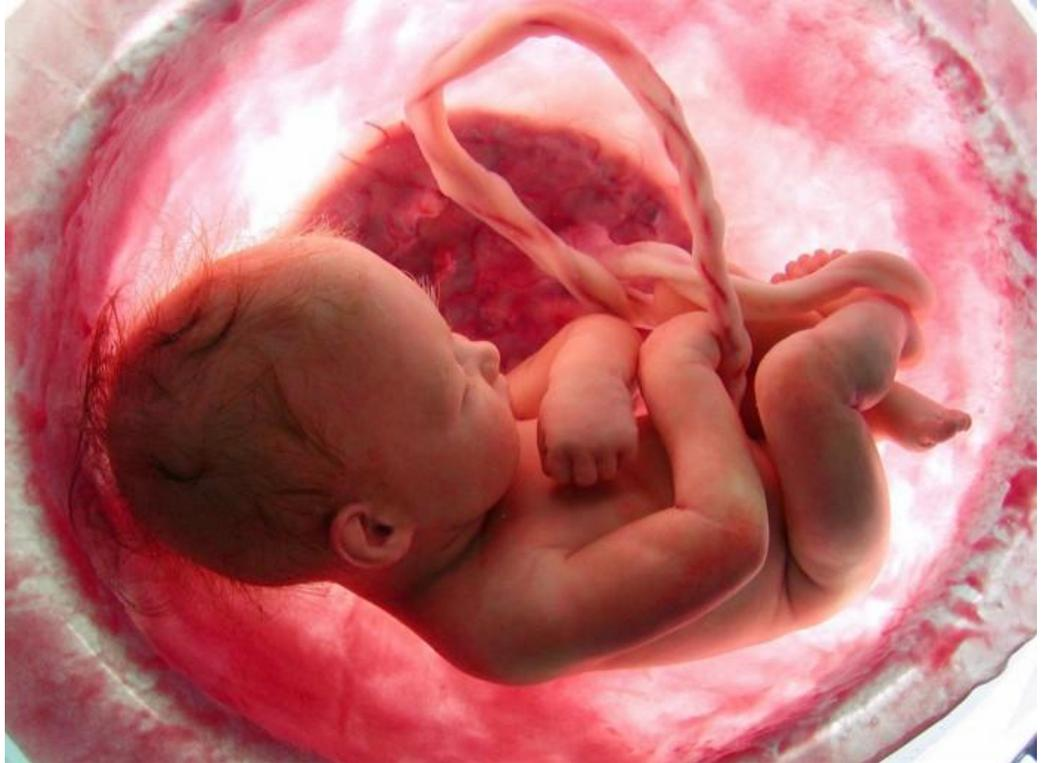

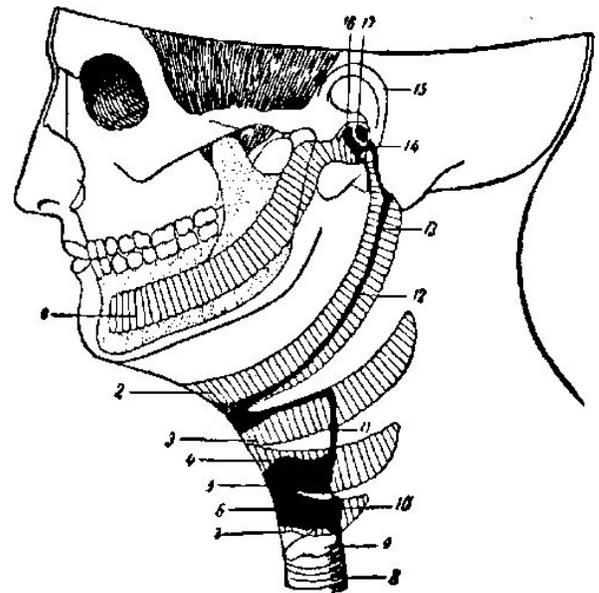

Онтогенез наружного уха

Морфология и физиология среднего уха

Среднее ухо



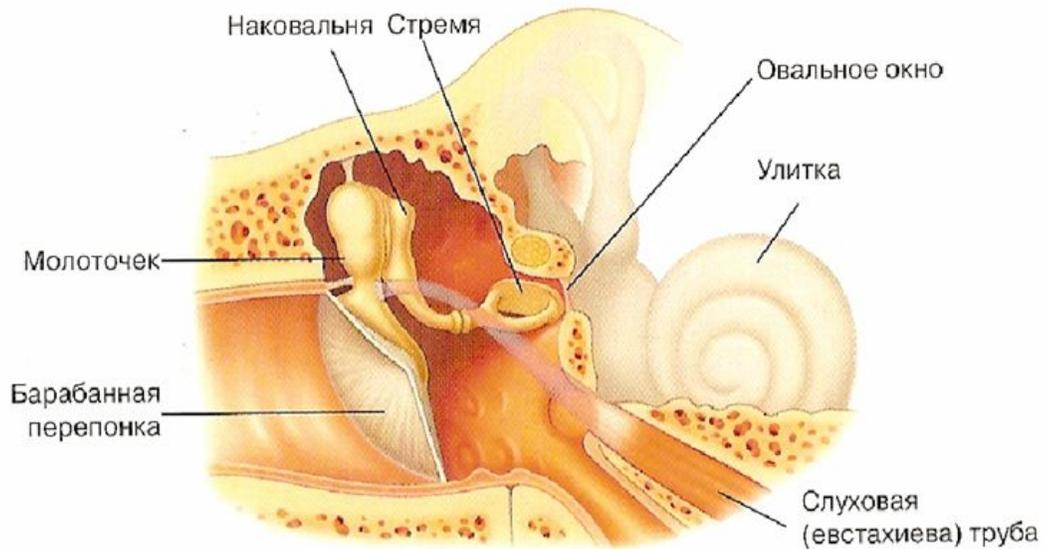

Среднее ухо

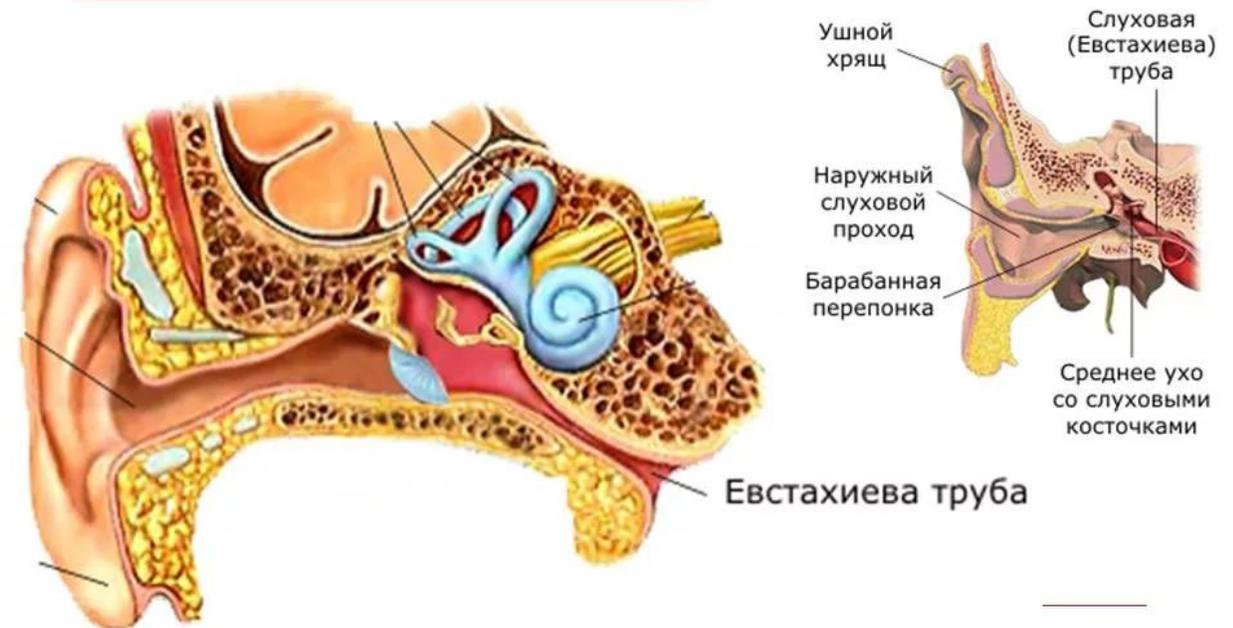

Онтогенез среднего уха

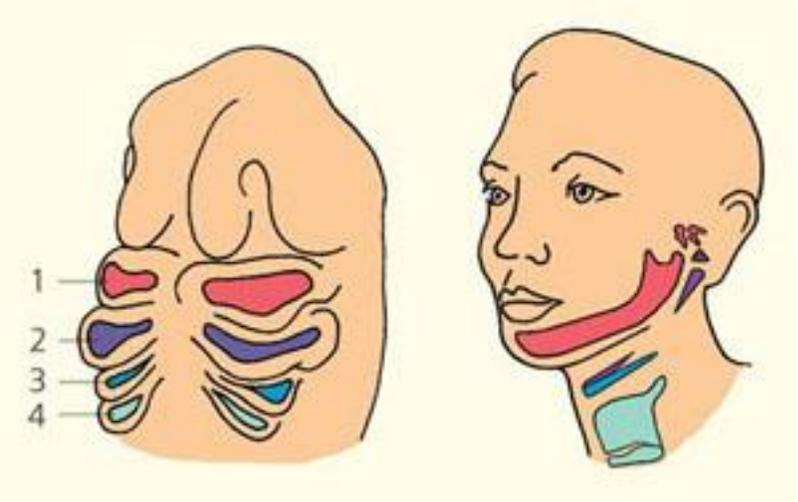

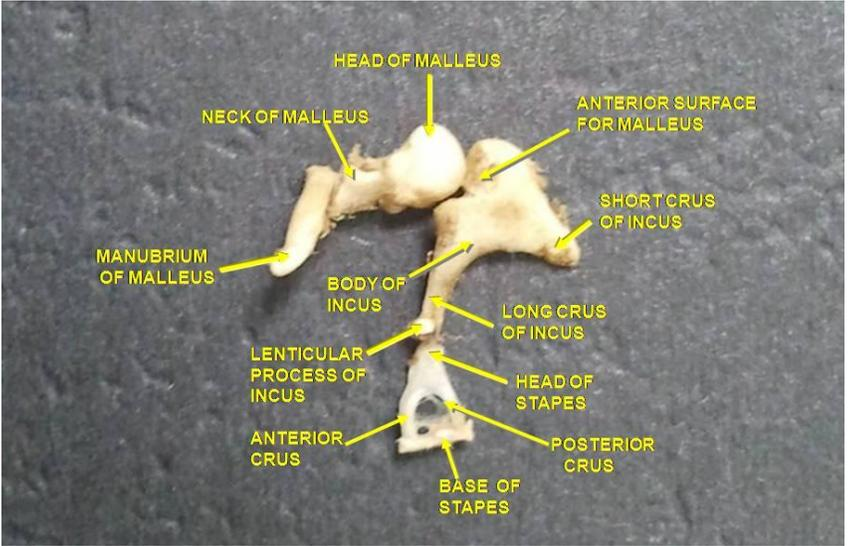

Морфология и физиология

Внутреннее ухо



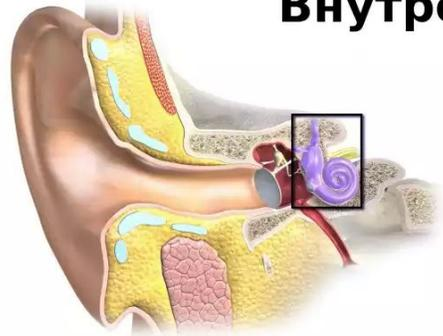

Внутреннее ухо



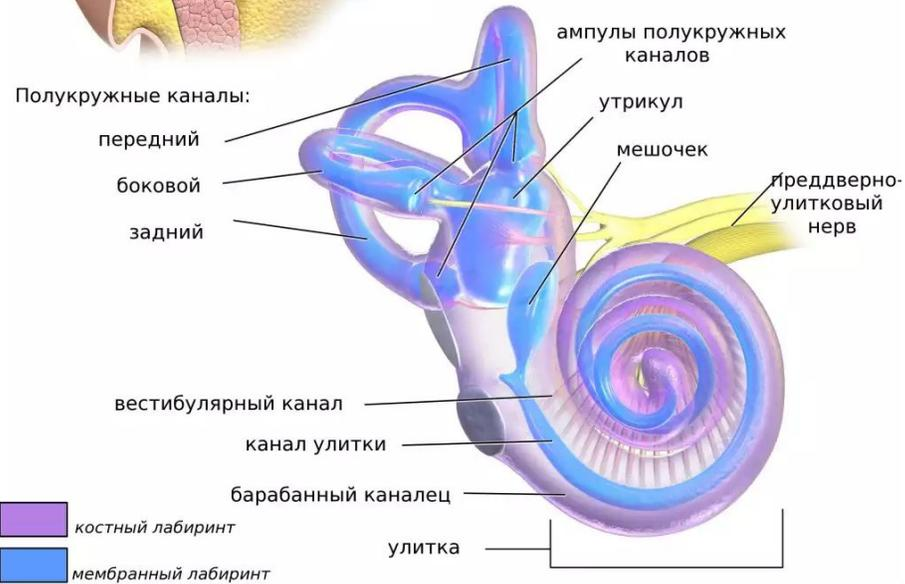

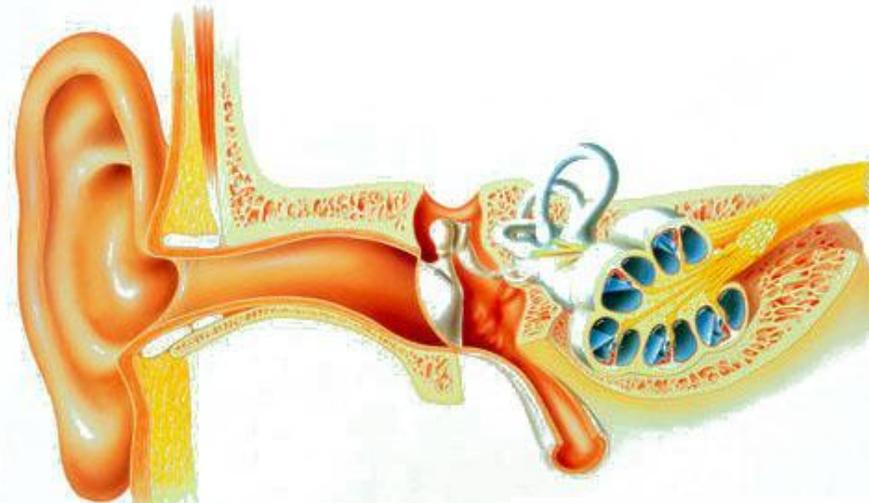

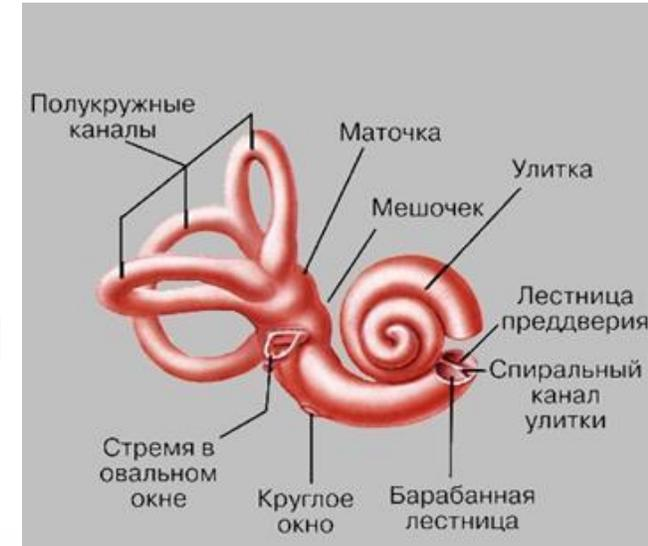

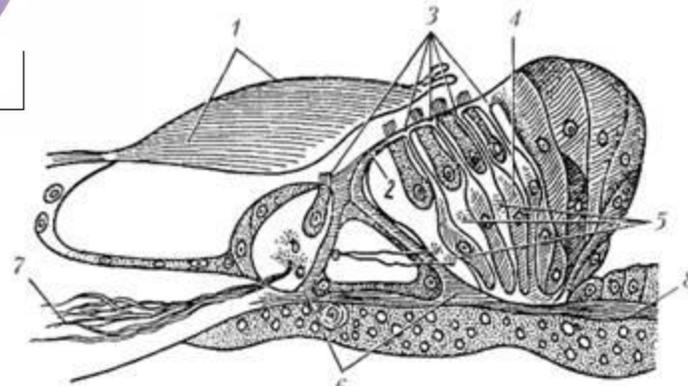

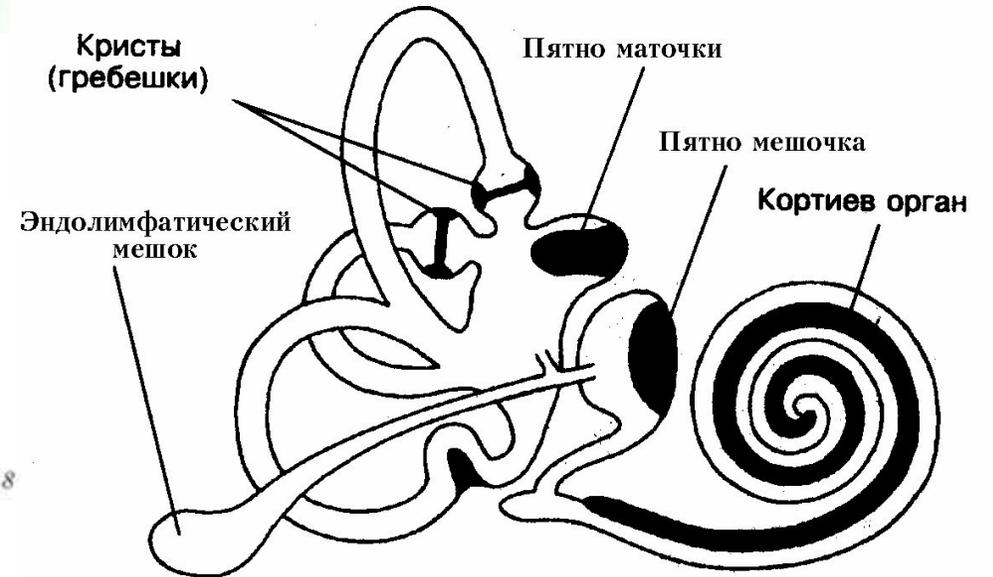

Онтогенез внутреннего уха

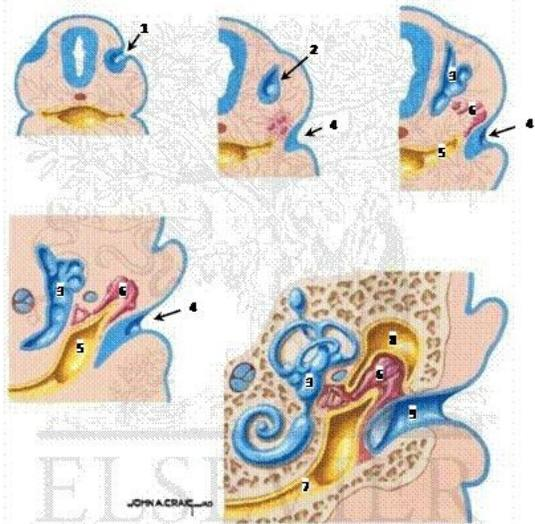

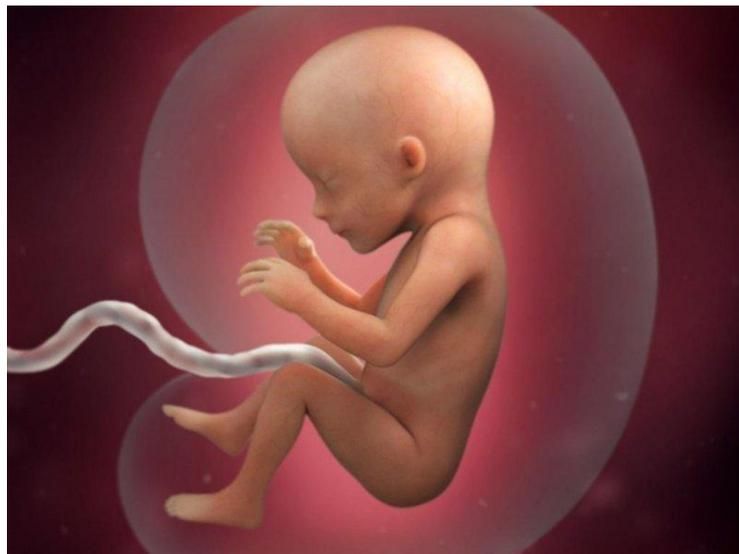

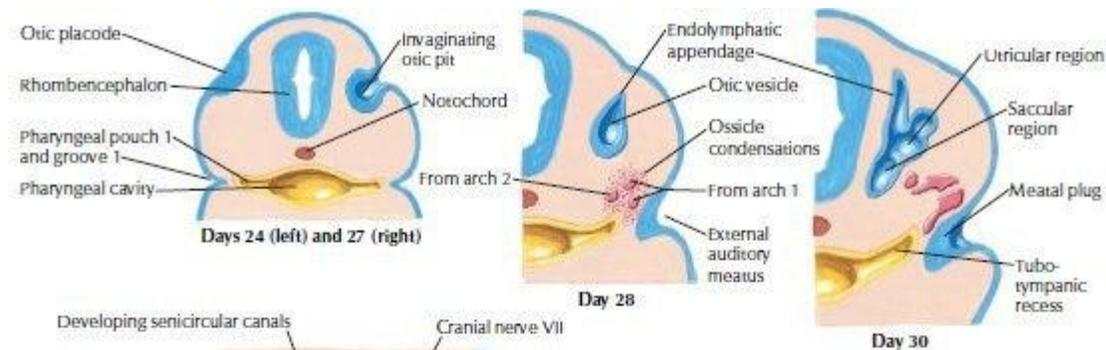

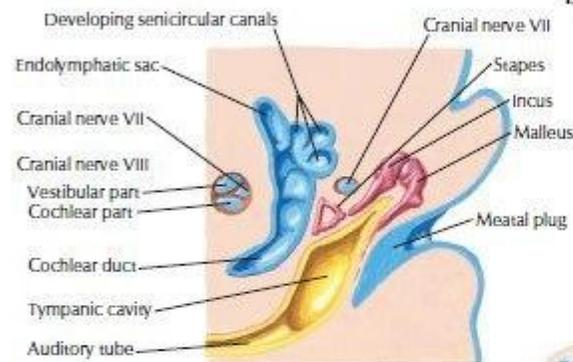

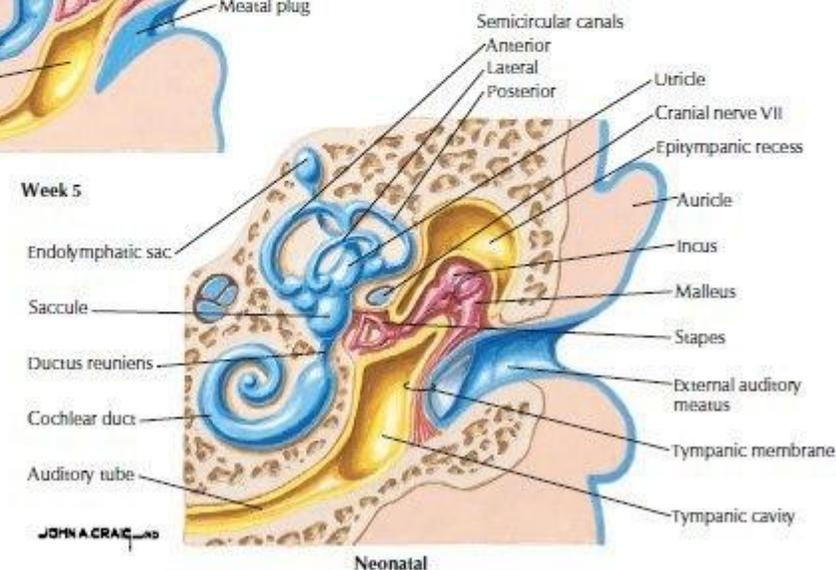

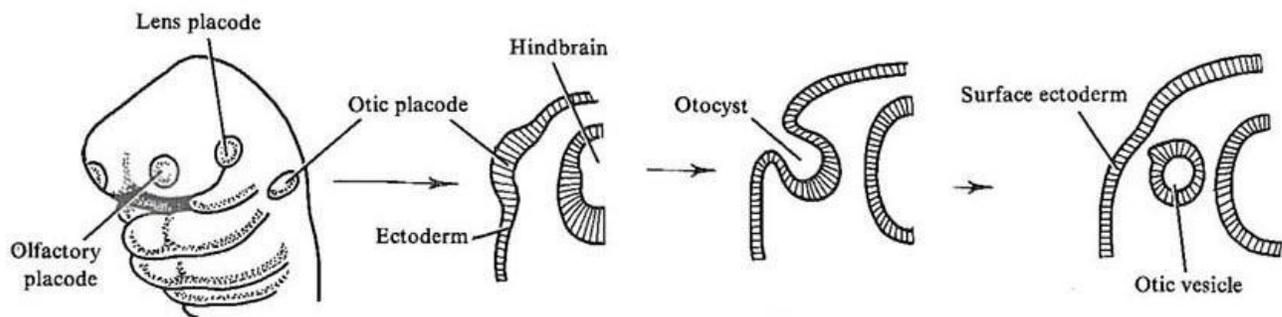

FIGURE 9.19 EAR DEVELOPMENT

Спасибо за внимание!