Состояние пациента	ЭЭГ	Тонус мышц	Движения глаз
W	α -, β - ритмы	↑	Быстро
N1	Θ - ритм	↓	Медленно
N2	“Сонные веретёна” K-комплексы	↓↓	Медленнее
N3	Δ - ритм	↓↓↓	-
REM	Пилообразный Θ — ритм, α -, β - ритмы	↓↓↓↓	Быстро

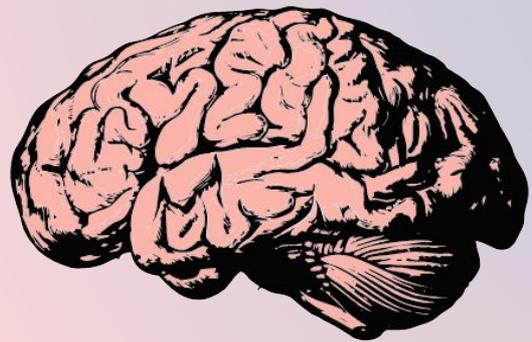

+

+

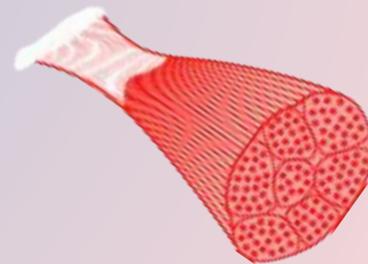

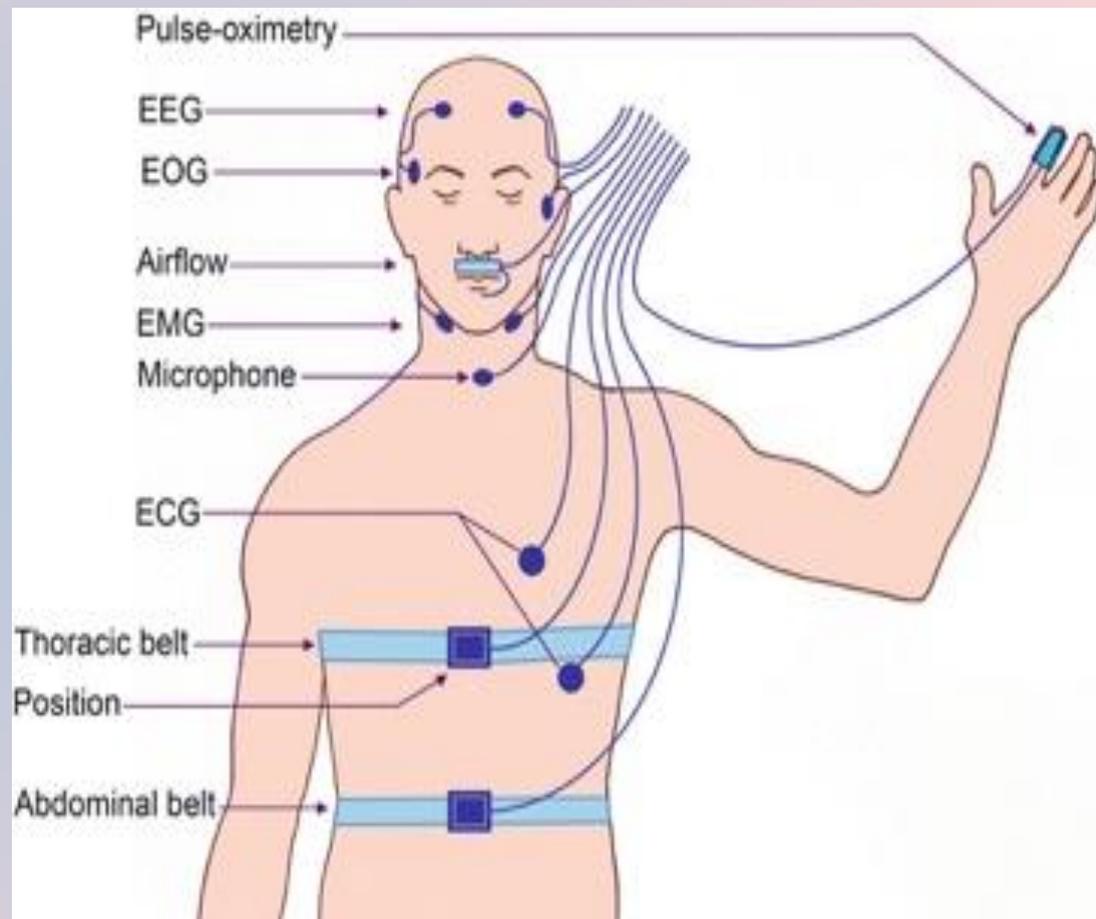

American Academy of Sleep Medicine













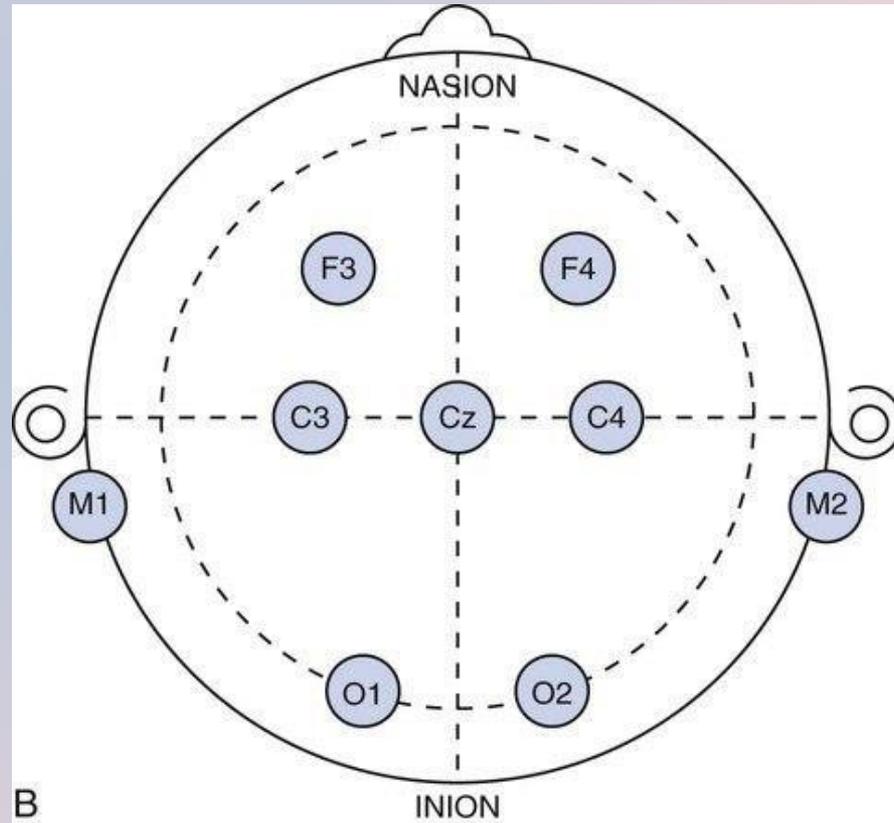

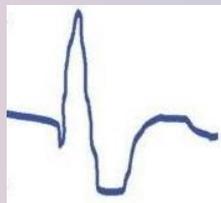

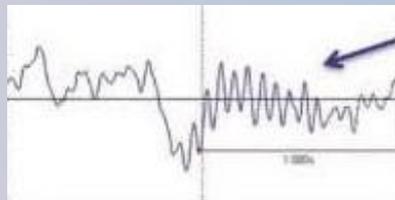

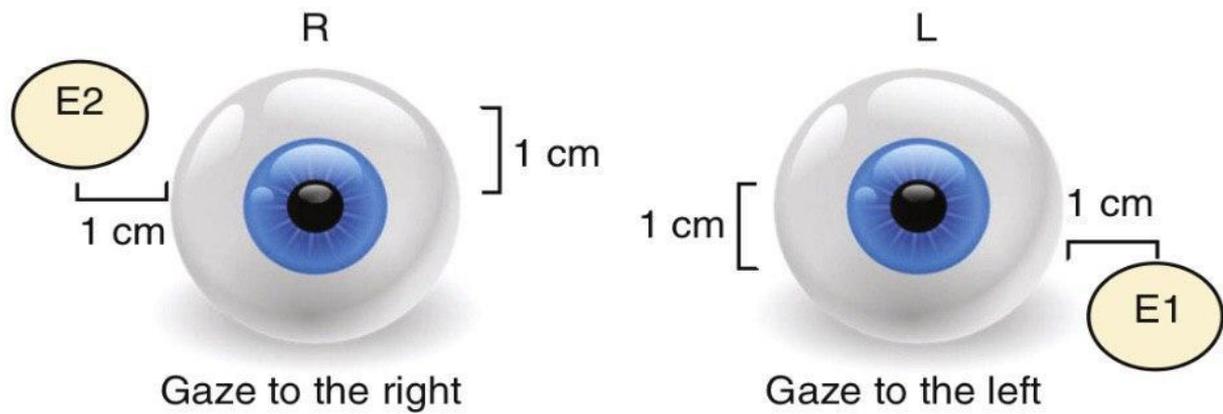

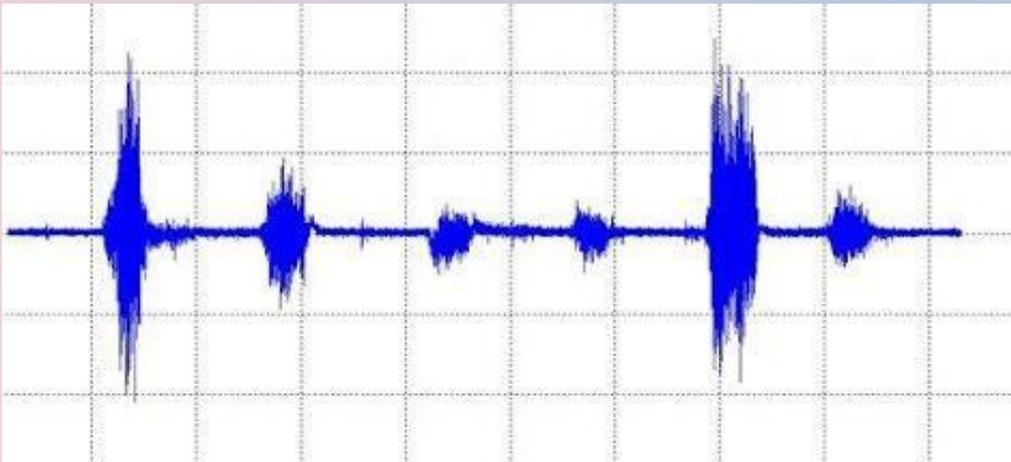

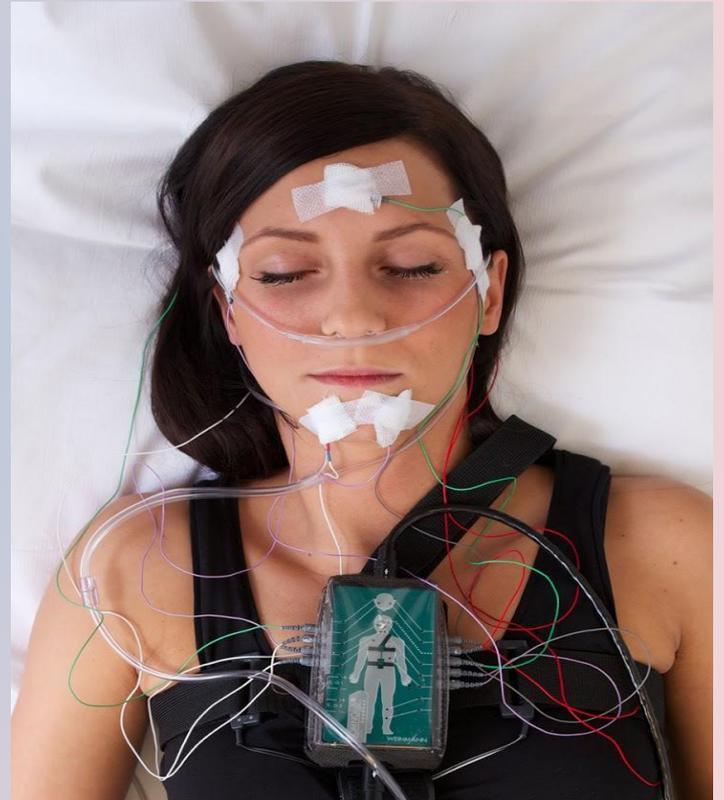

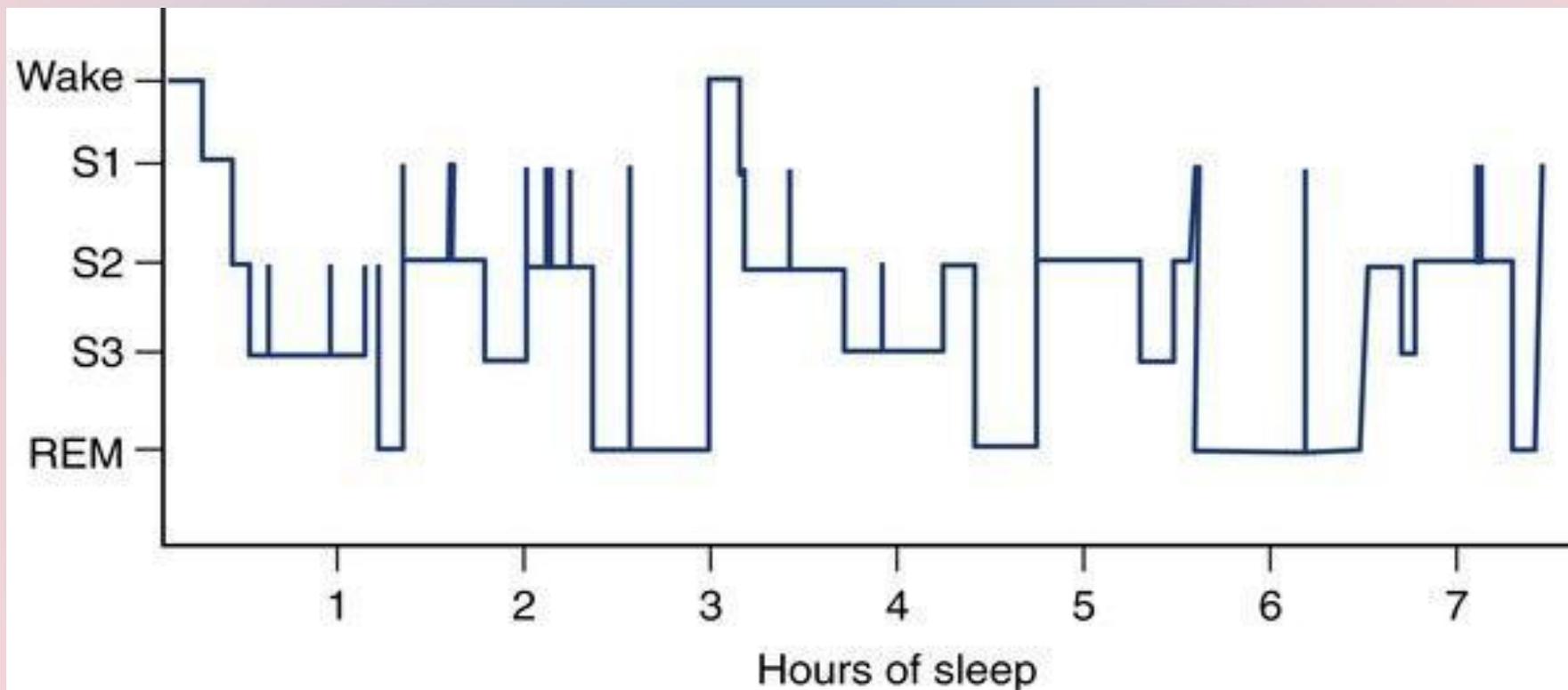

НЕ ВЫСПАВСЯ

