Опорно-двигательный аппарат

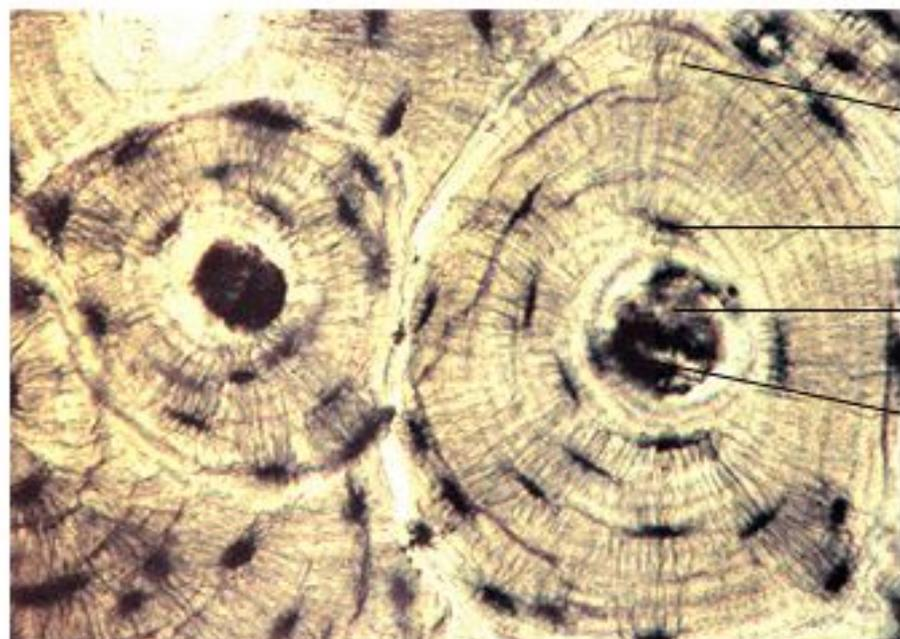

Канал

Остеоцит

Главный
канал

Кровеносный
сосуд

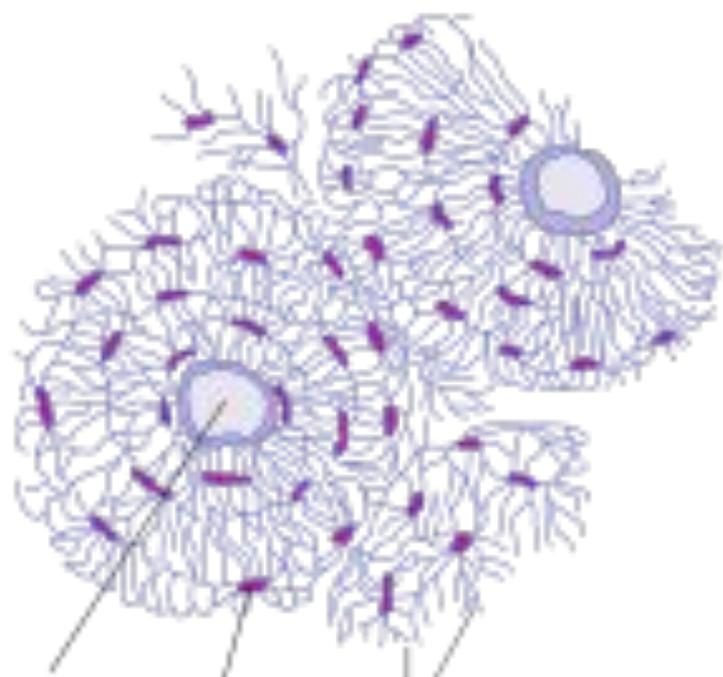

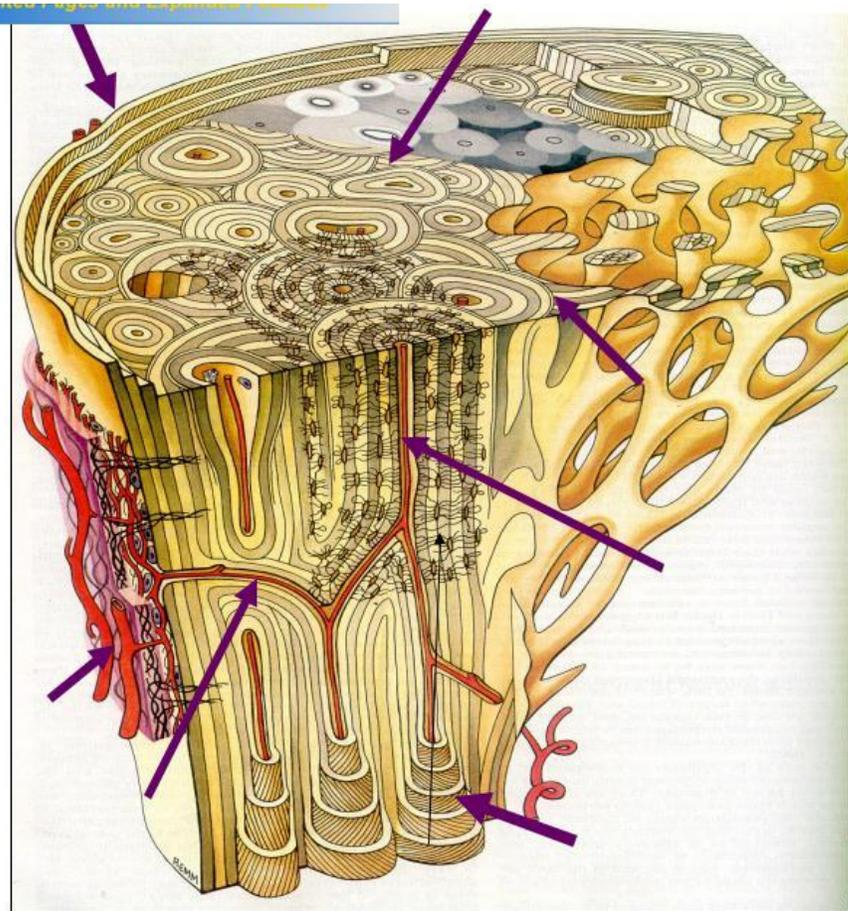

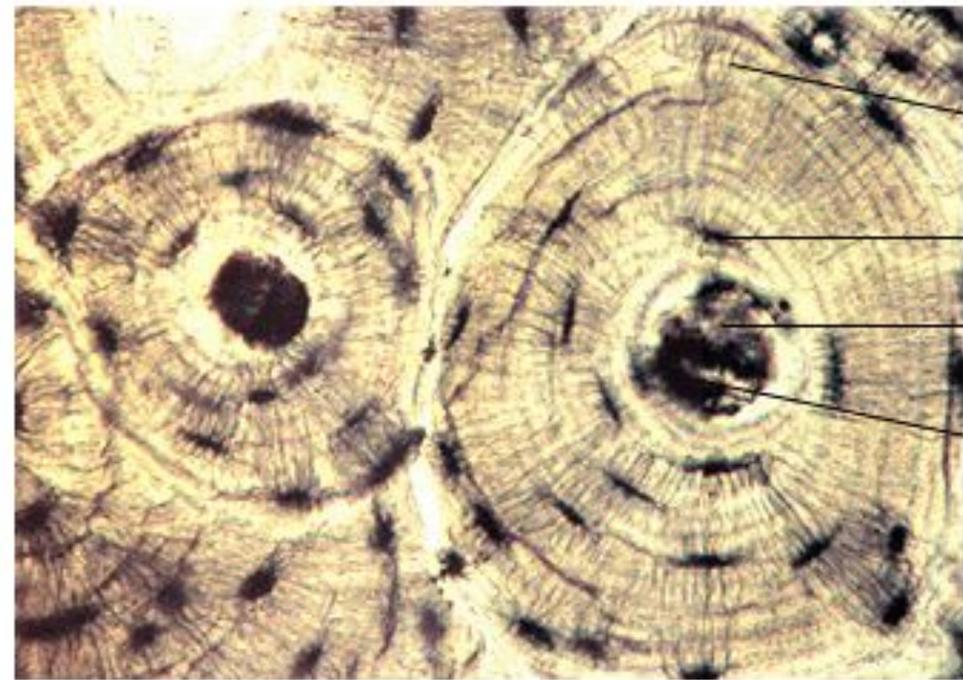

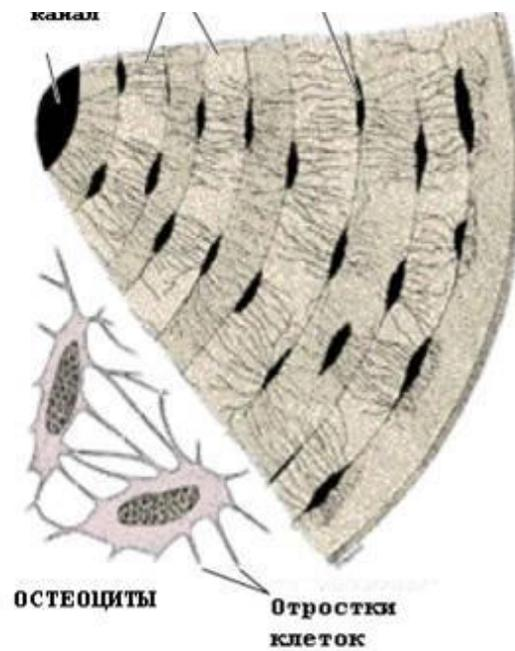

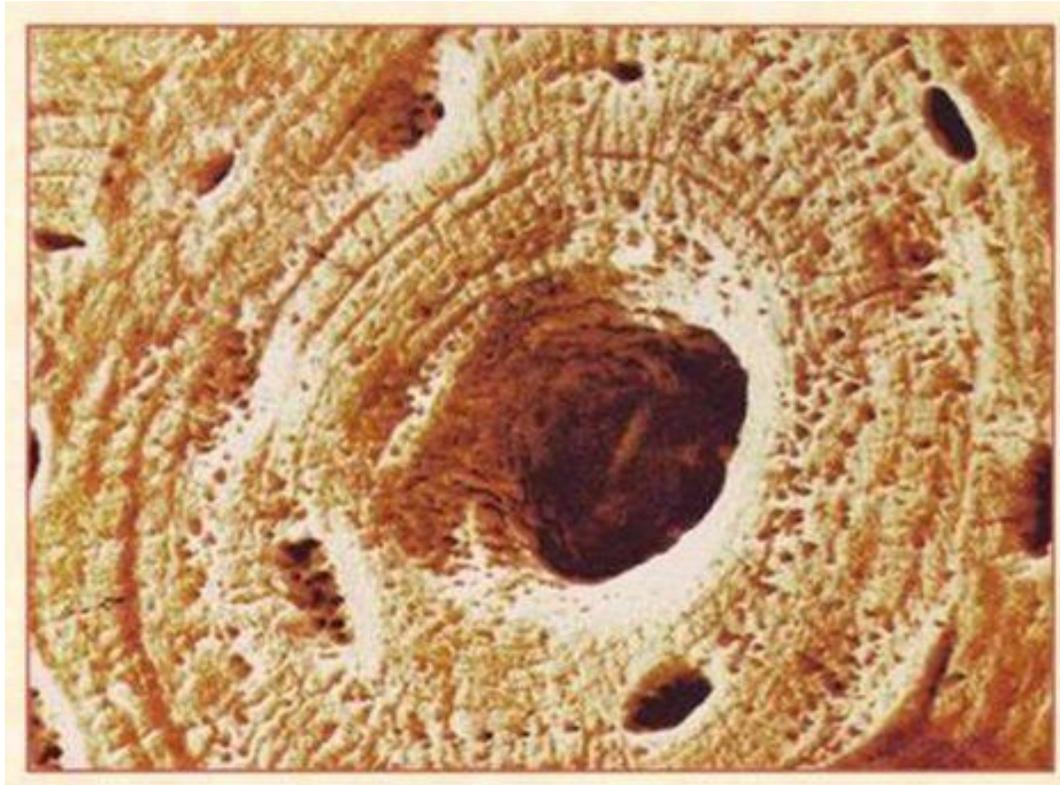

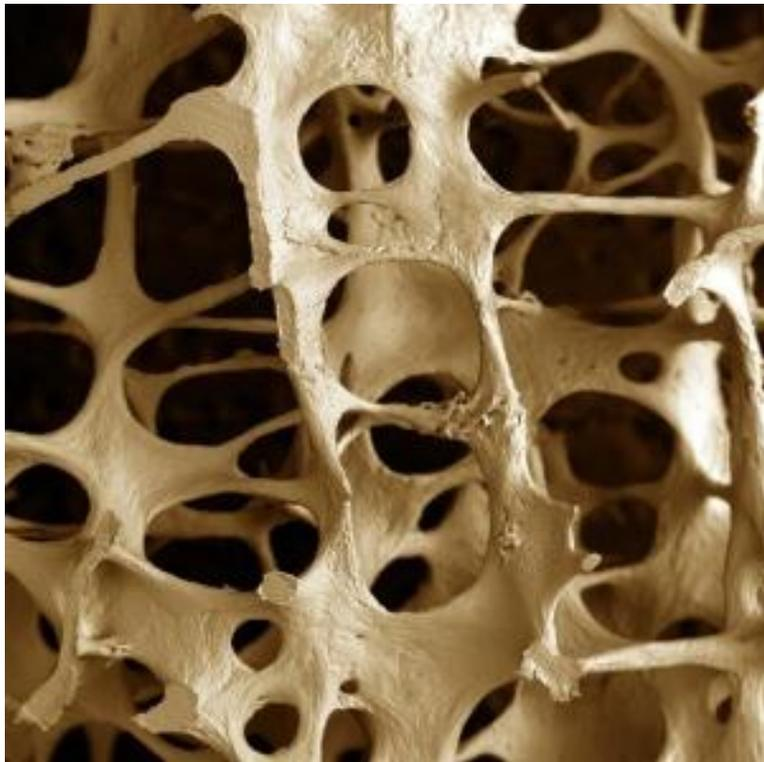

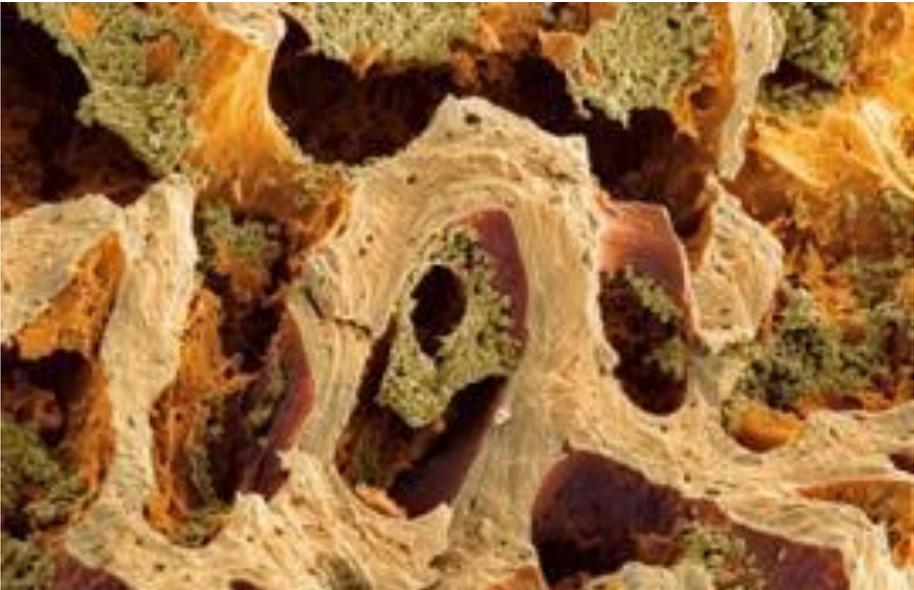

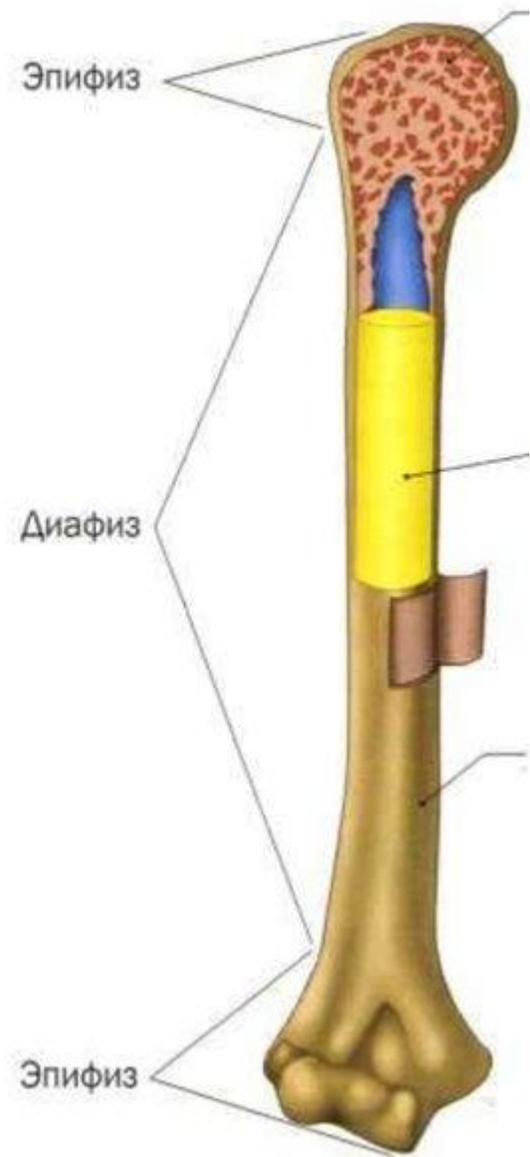

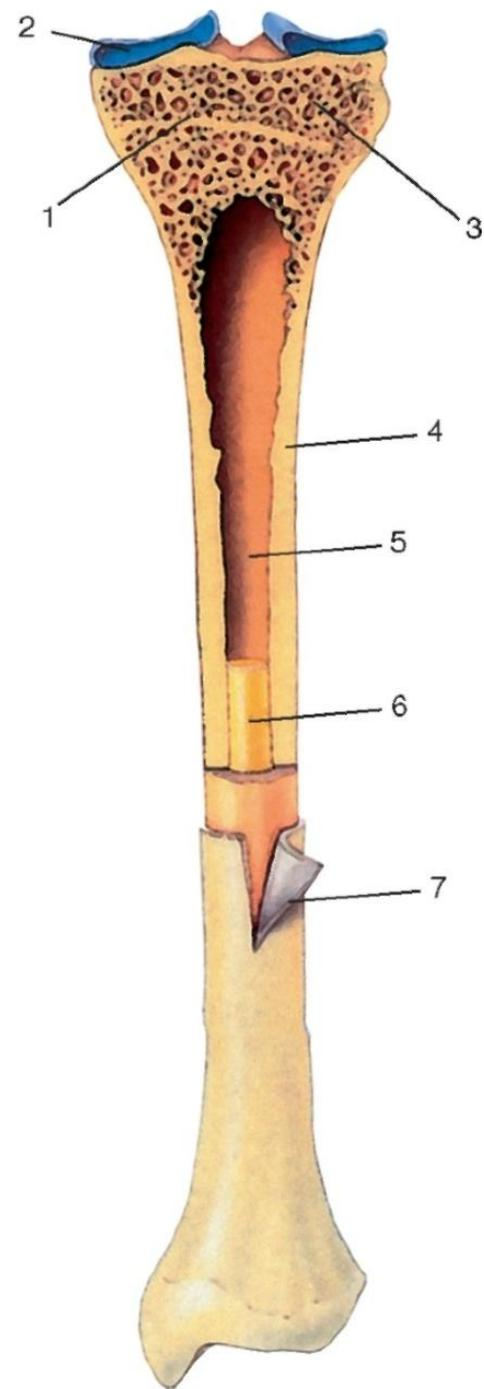

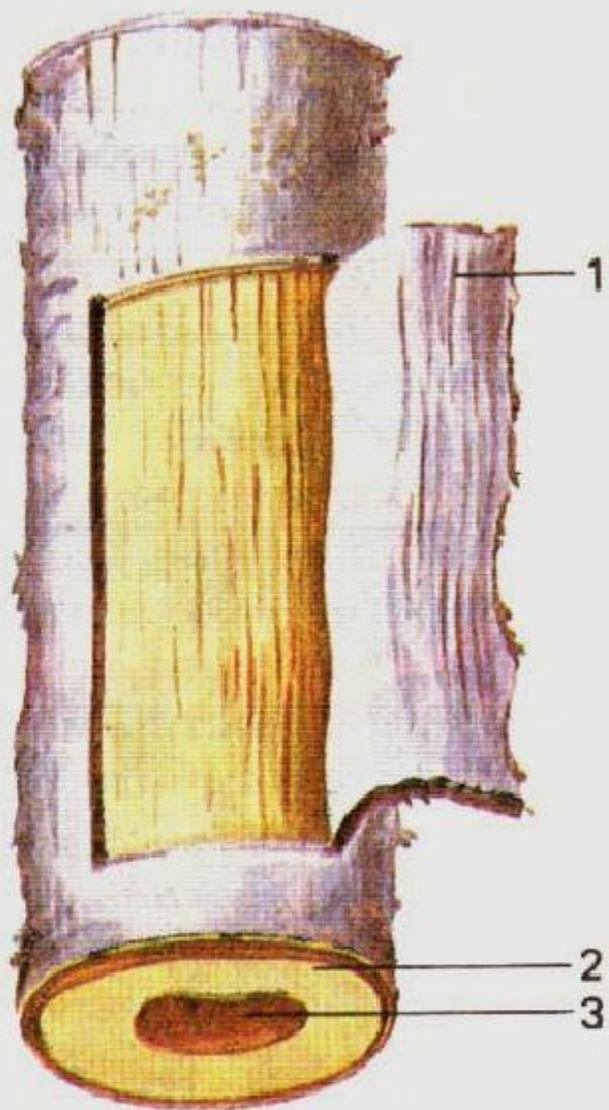

Строение диафиза
трубчатой кости:

1 — надкостница, 2 — компактное вещество, 3 — костно-мозго-

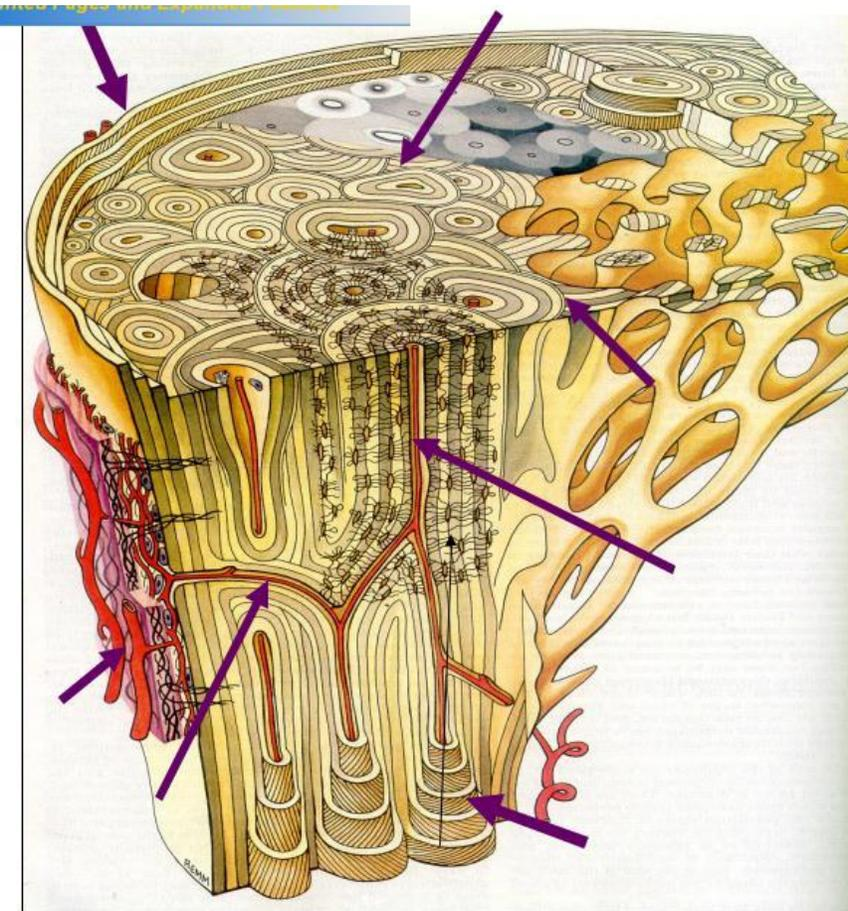

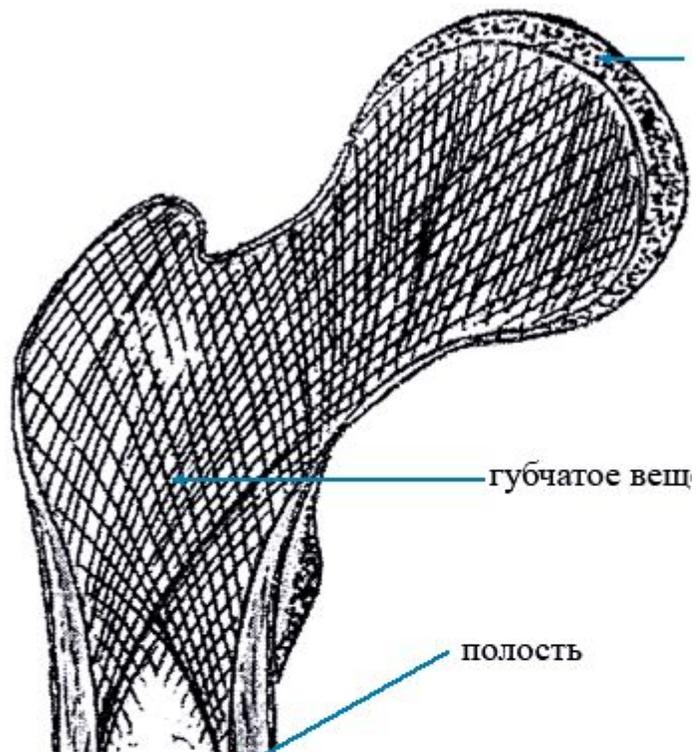

губчатое вещество

ПОЛОСТЬ

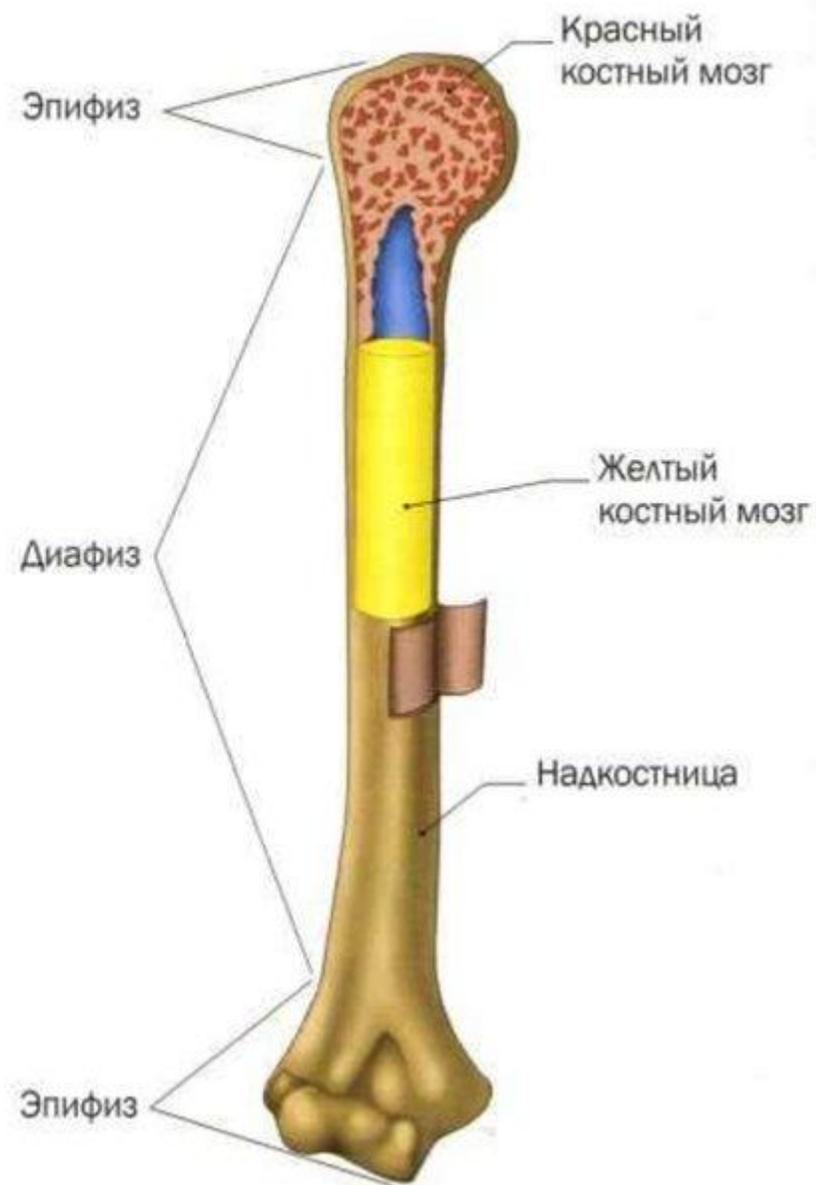

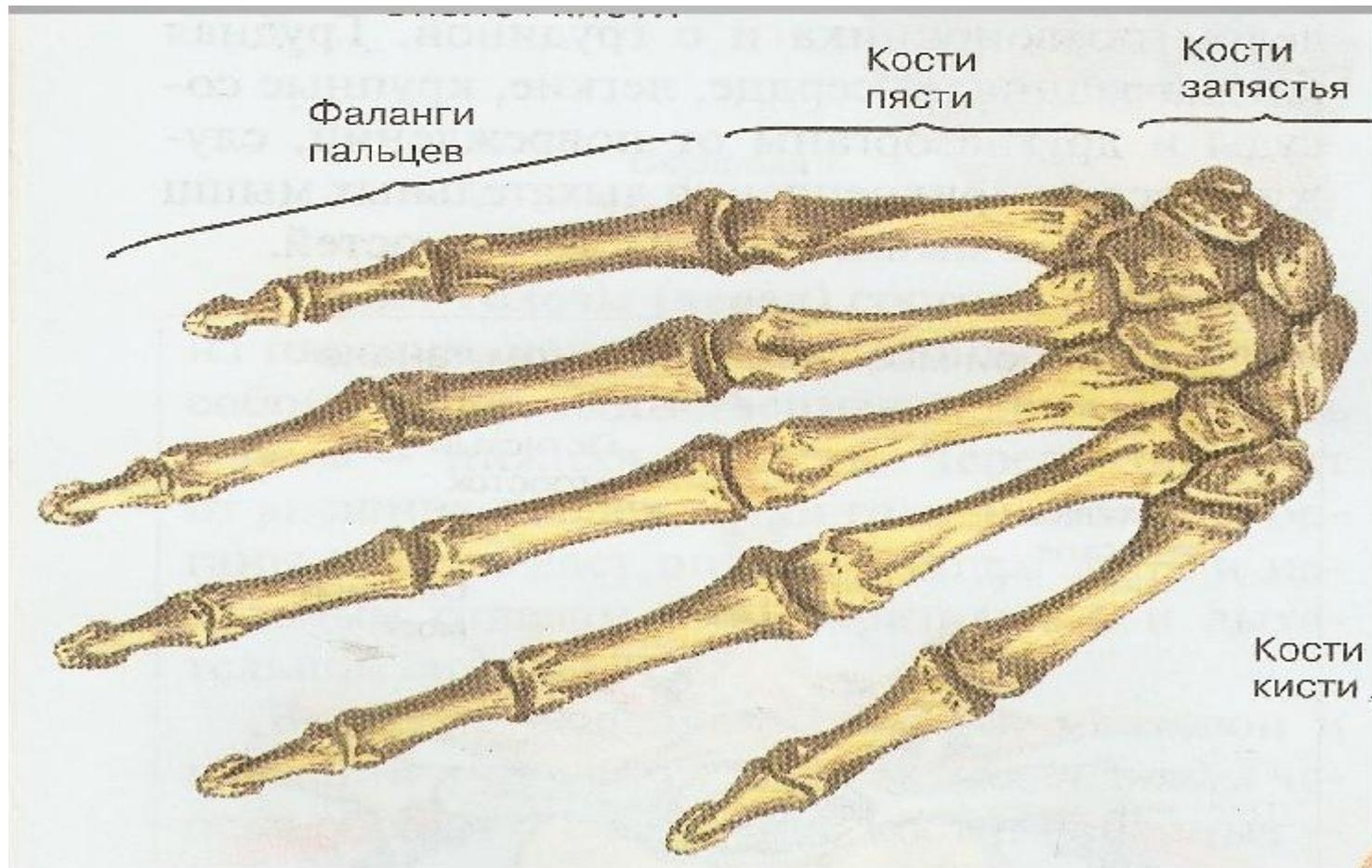

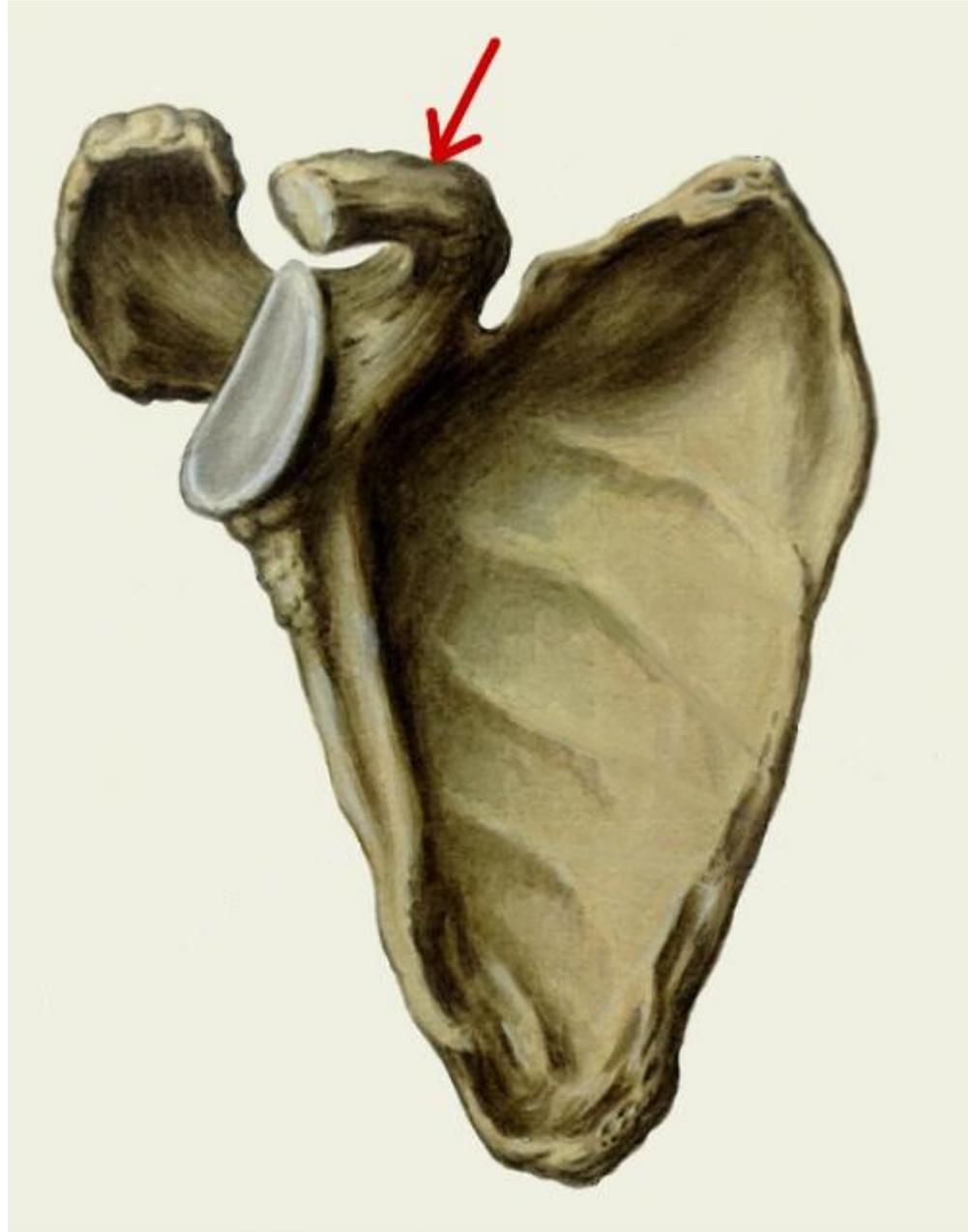

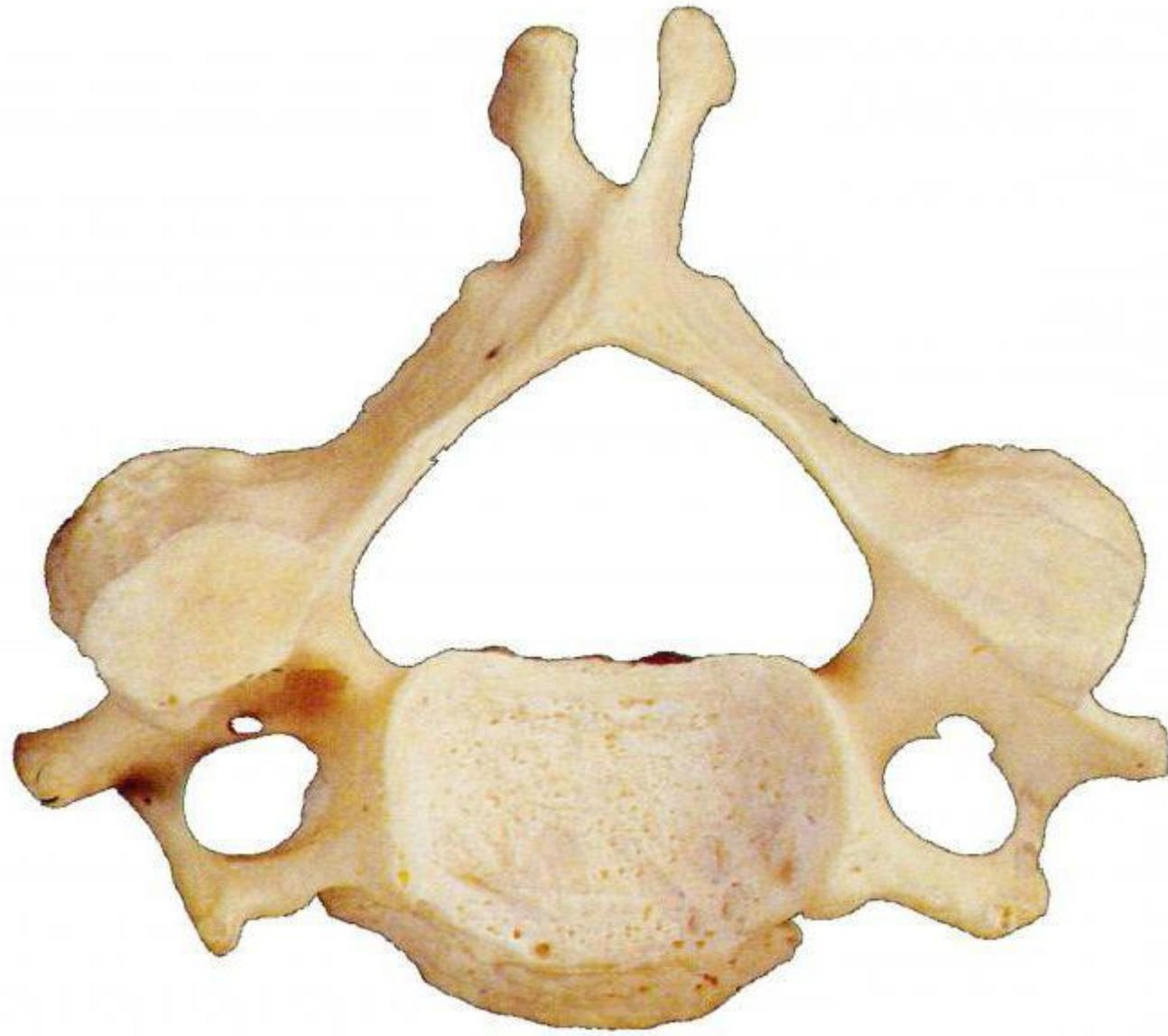

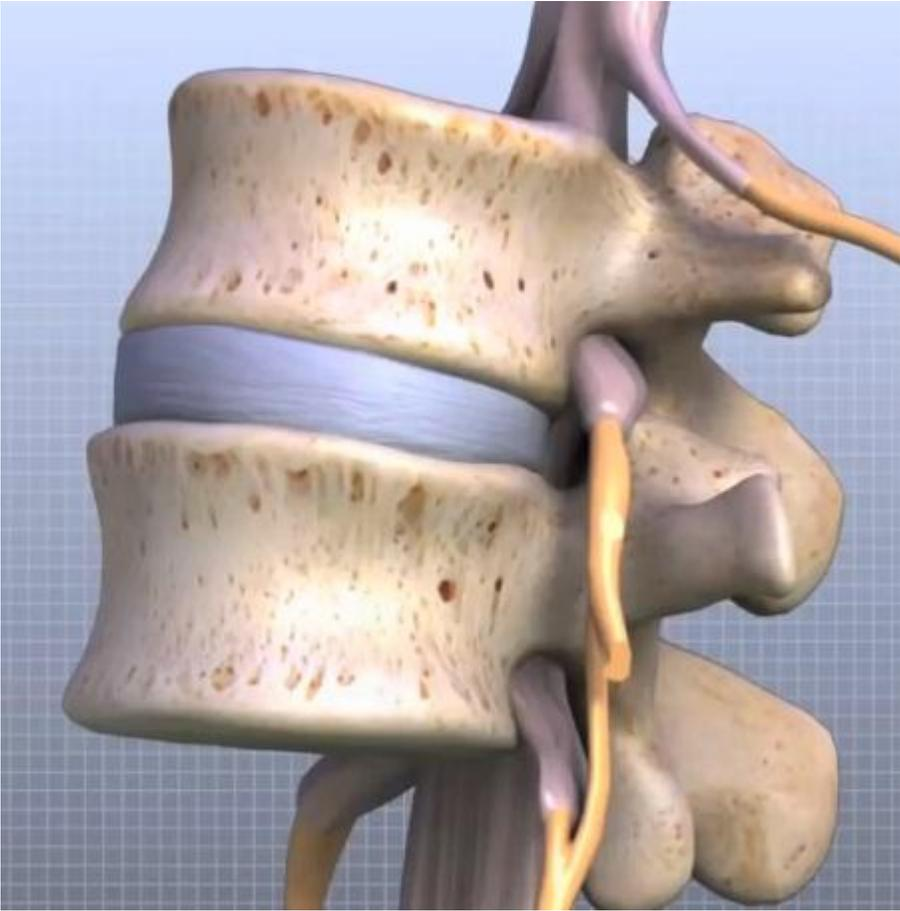

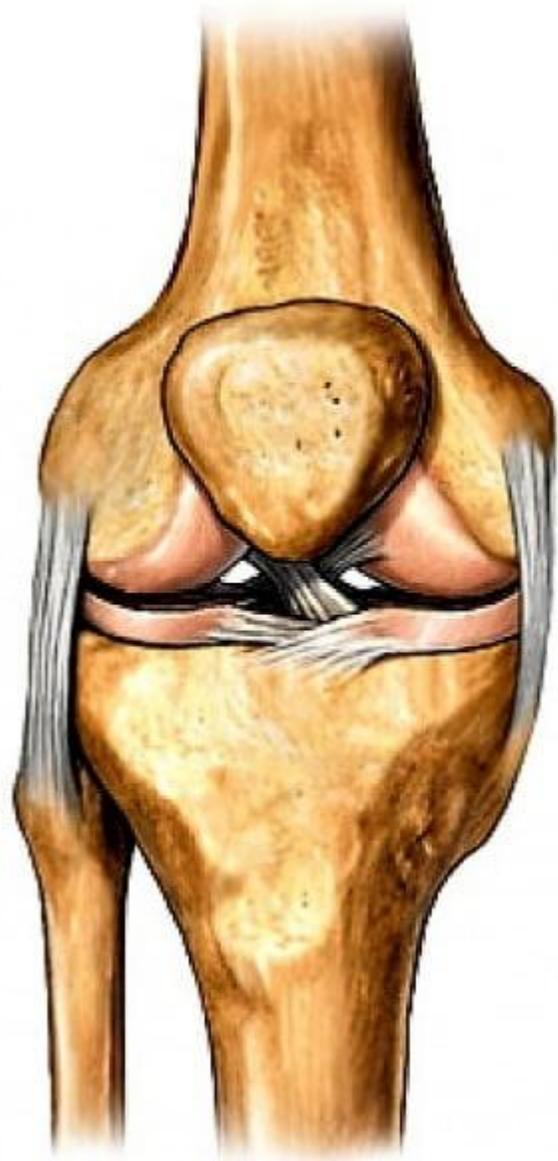

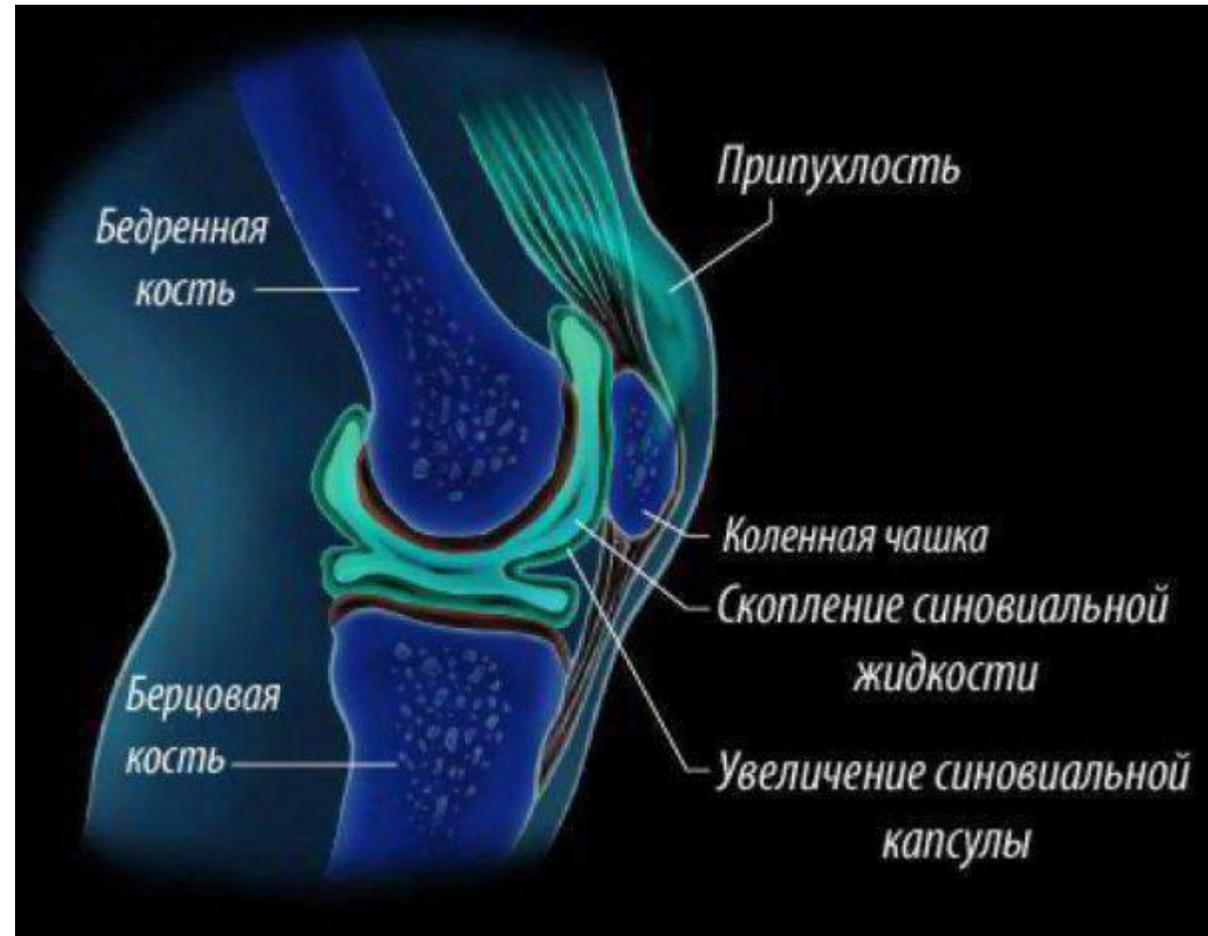

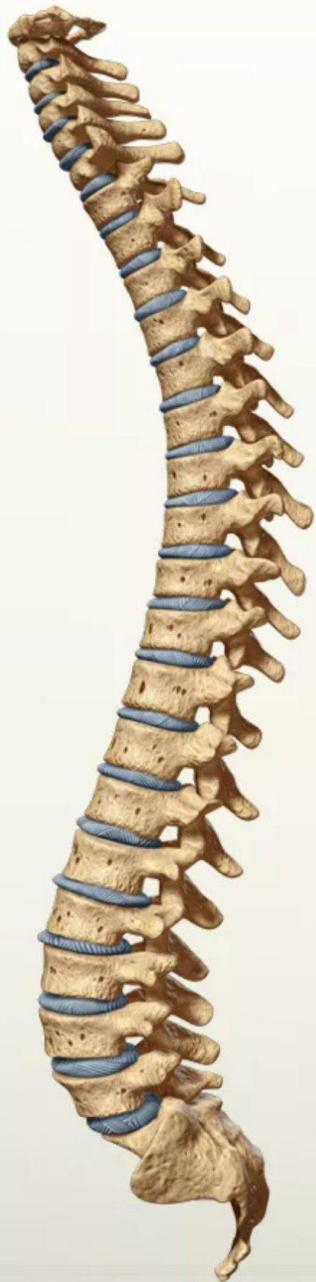

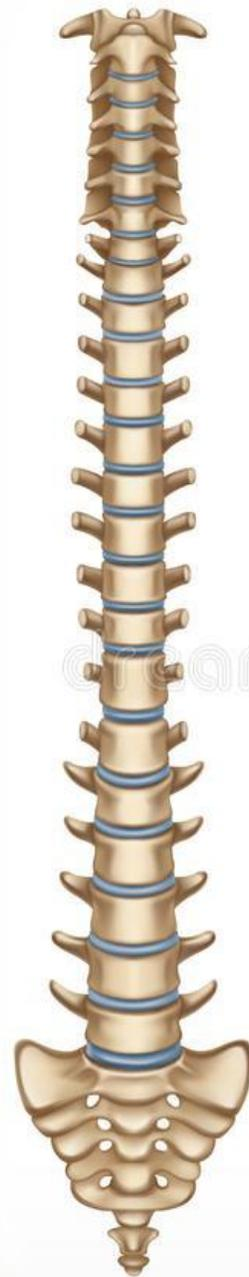

ОТДЕЛЫ ПОЗВОНОЧНОГО СТОЛБА



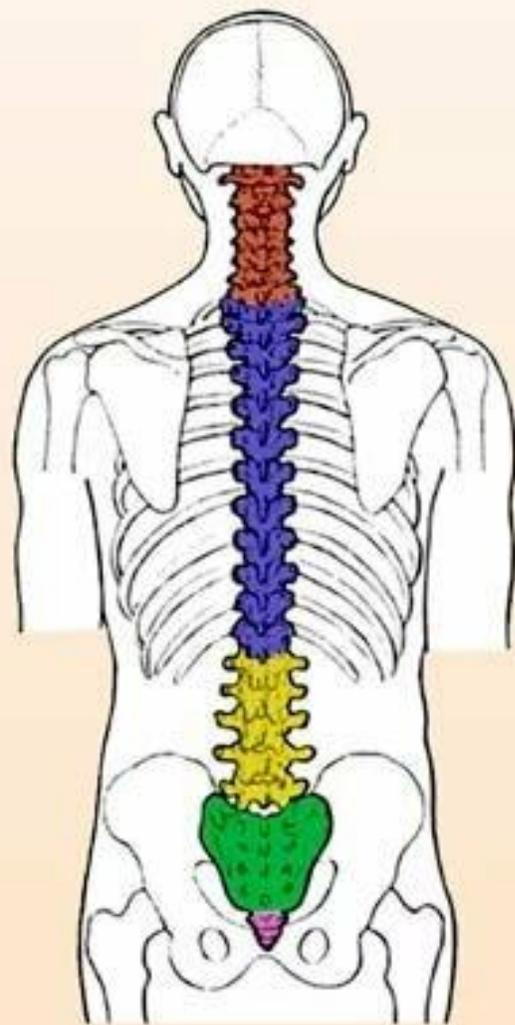

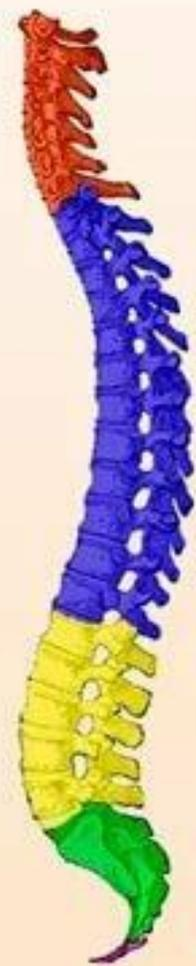

Шейный

Грудной

Поясничный

Крестец

Копчик

DK



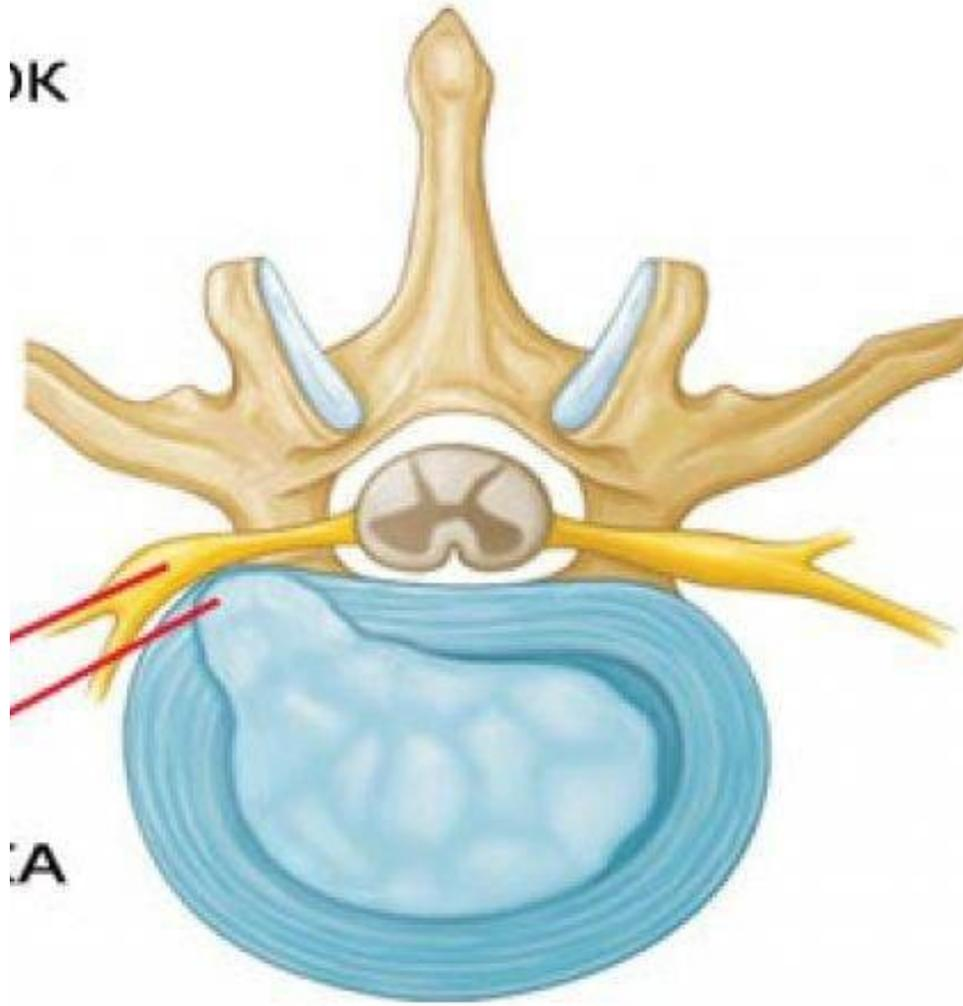

A

