# Щитовидная железа

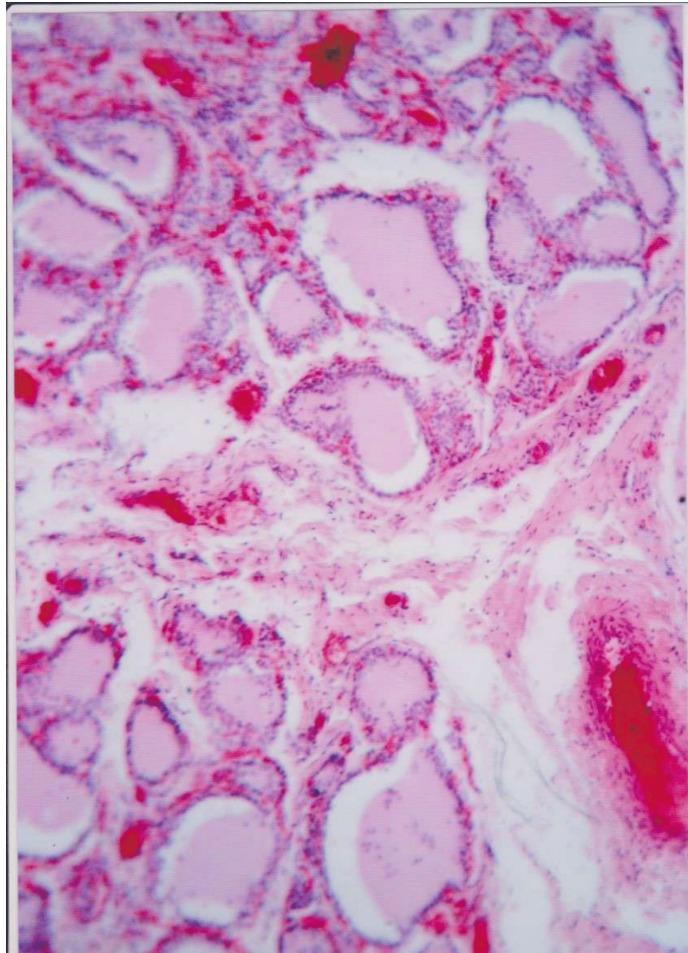

# Щитовидная железа

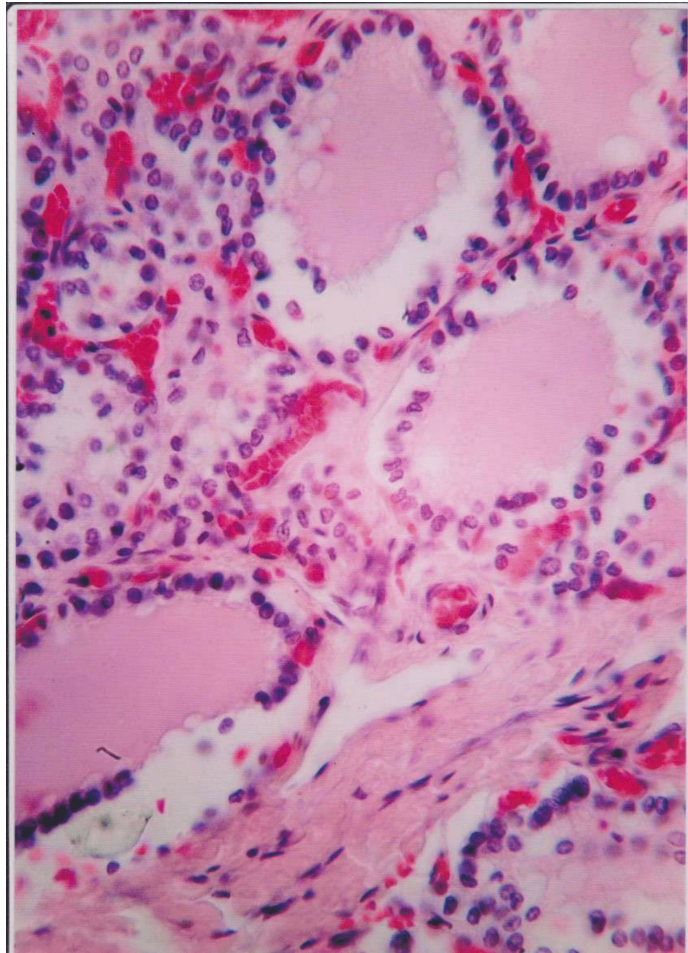

# Гипофиз кошки

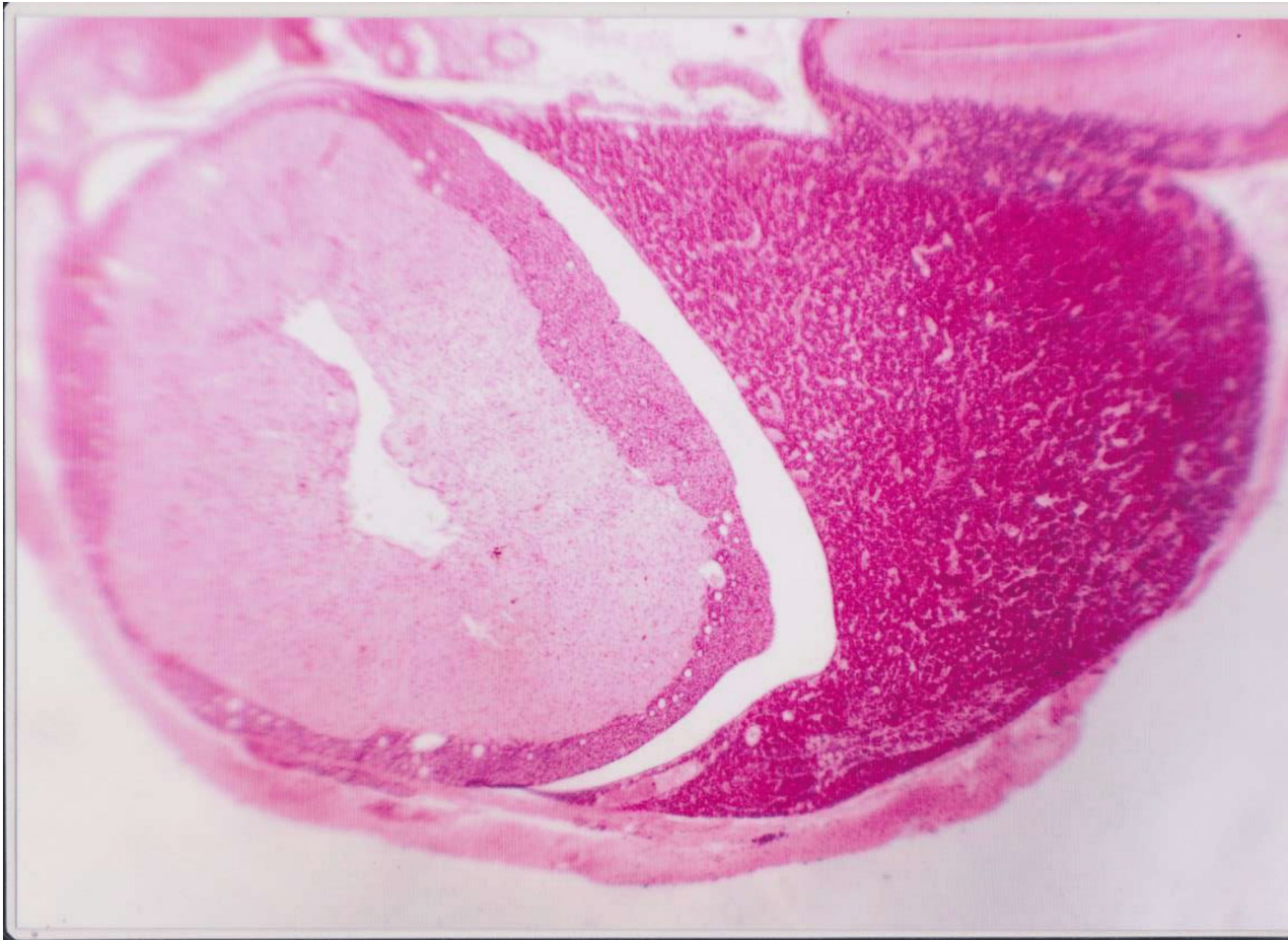

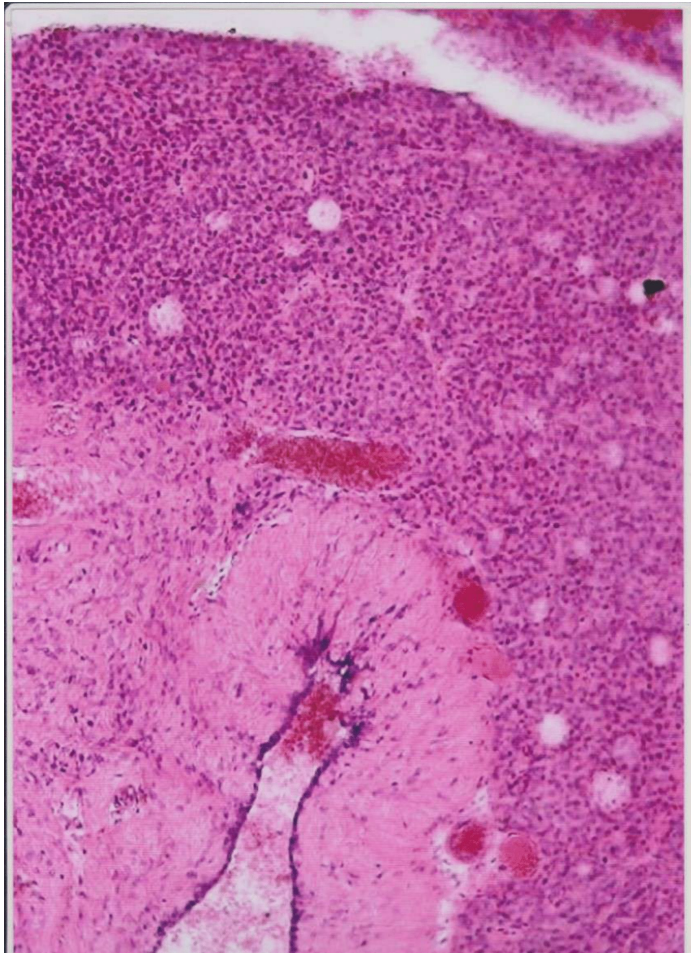

# Надпочечник



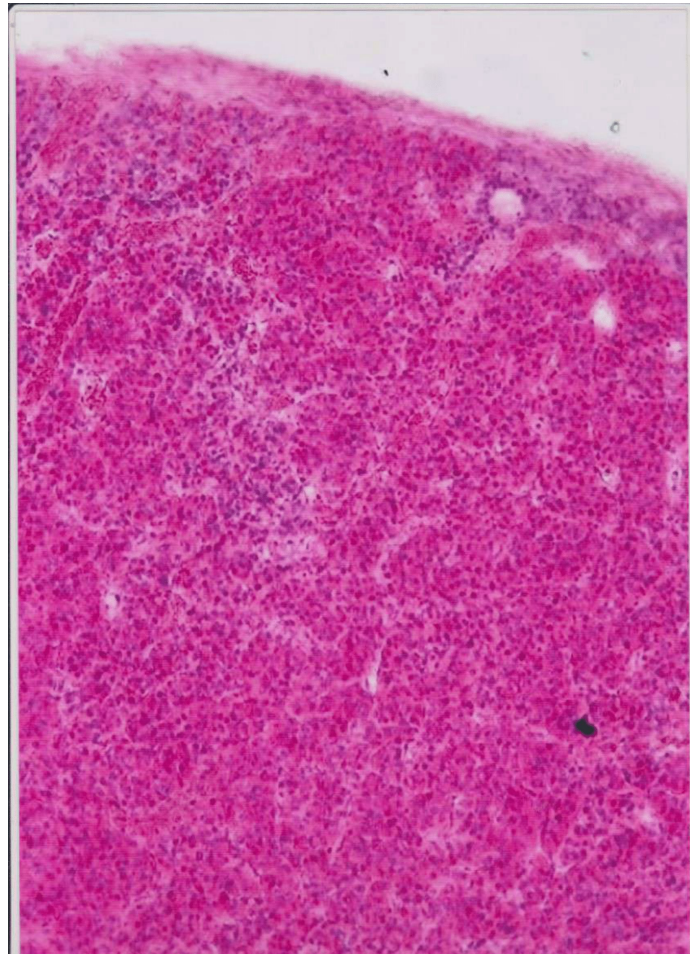

# Аденогипофиз



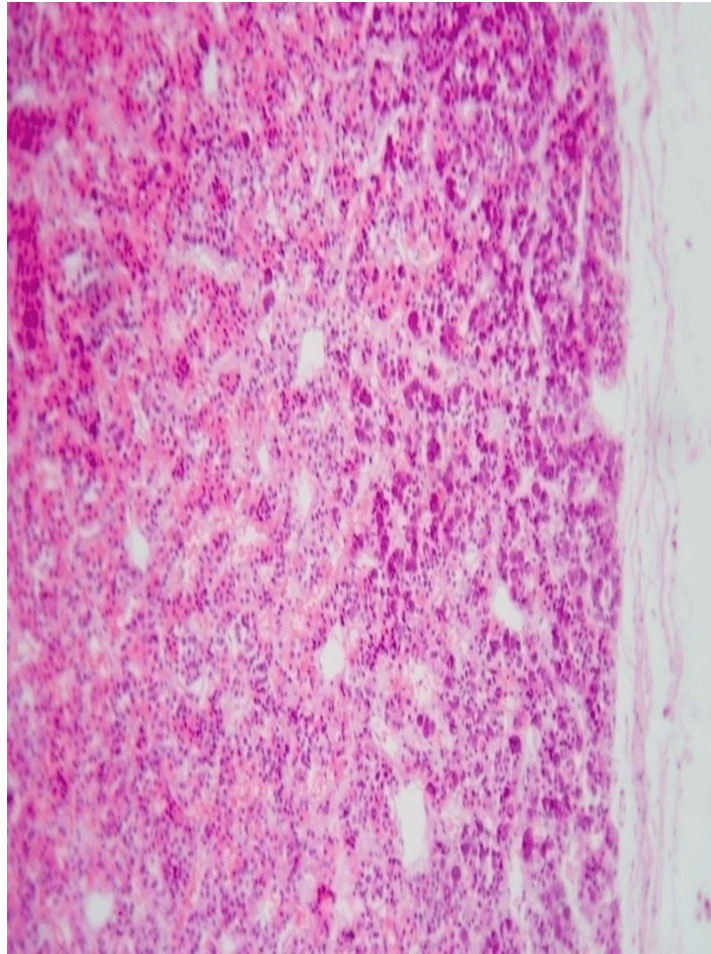

# Надпочечник

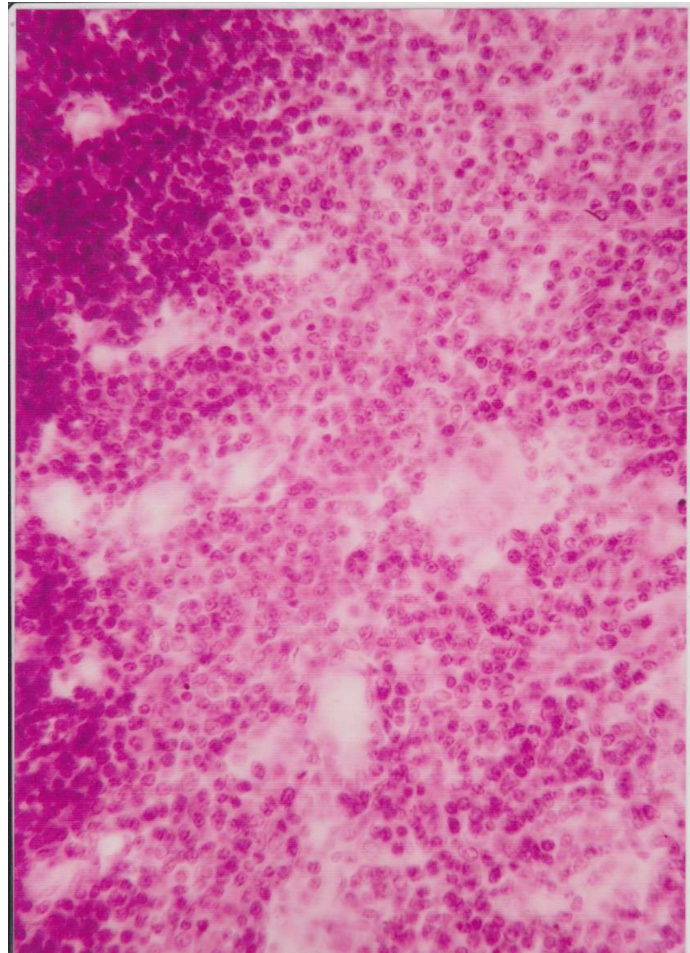

# Аденогипофиз

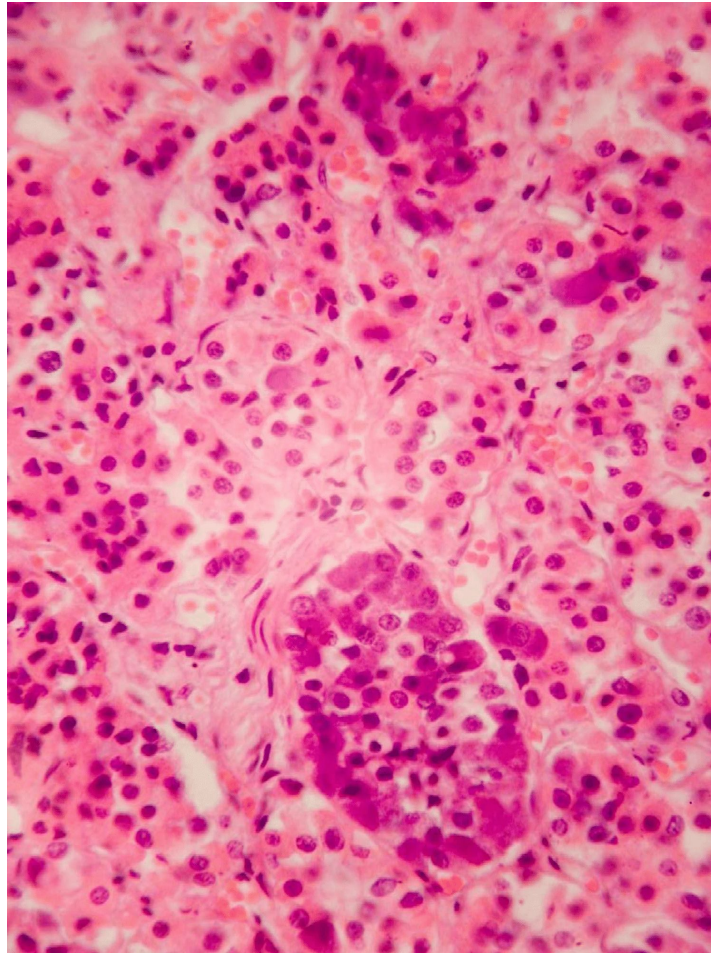

# Надпочечник

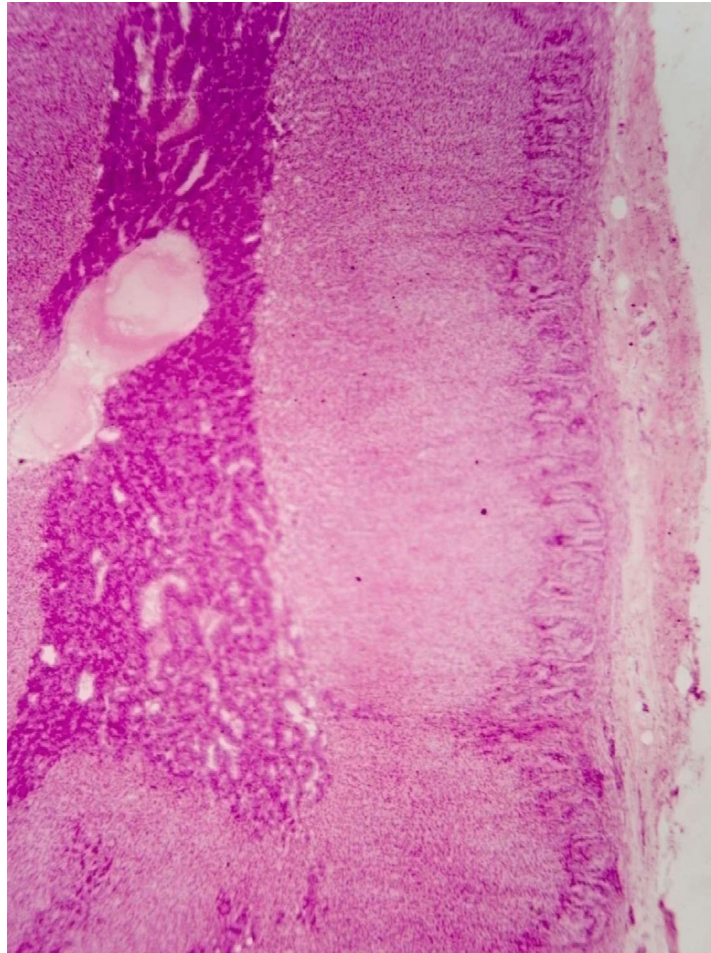

# Надпочечник



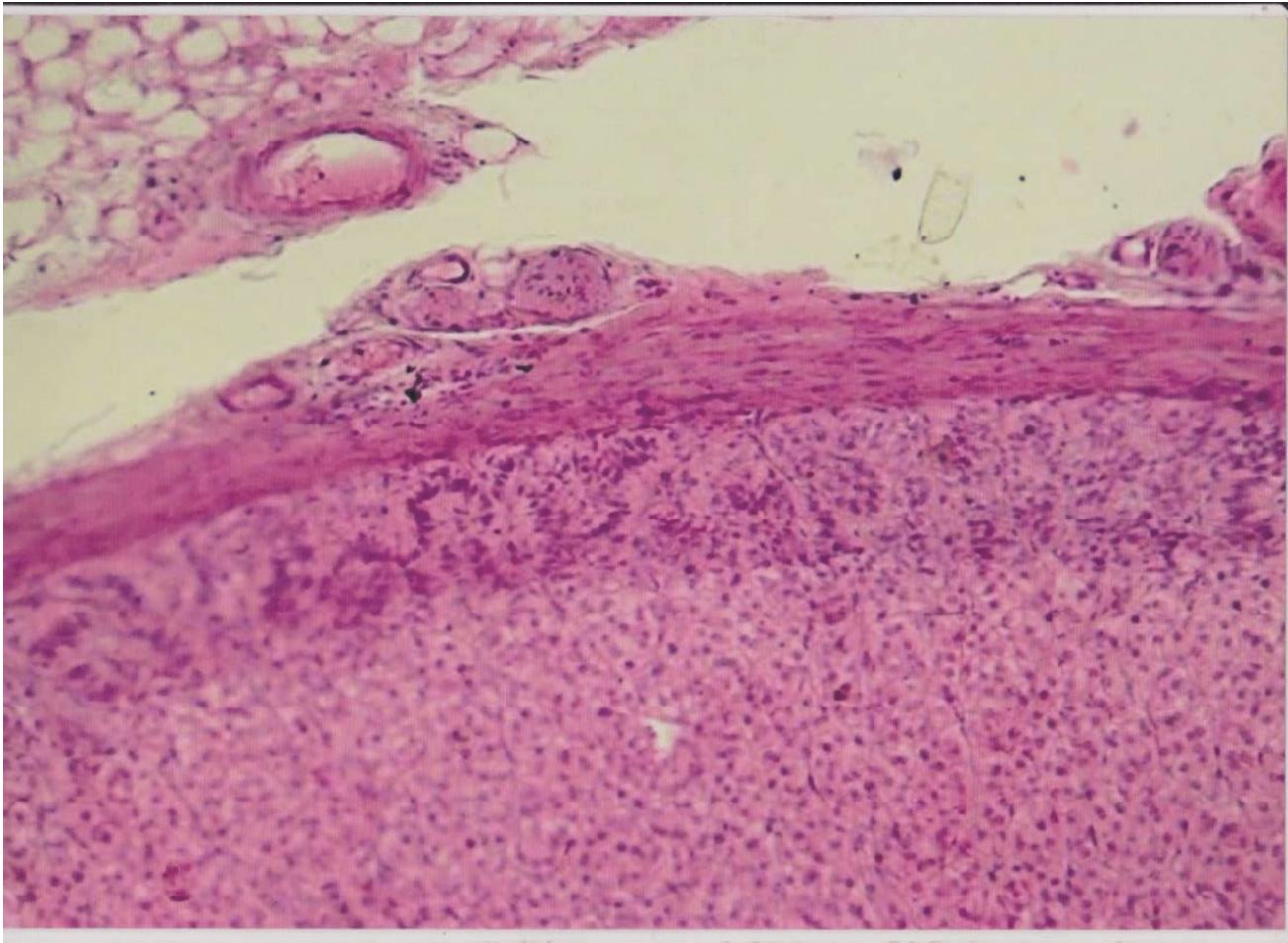

# надпочечник





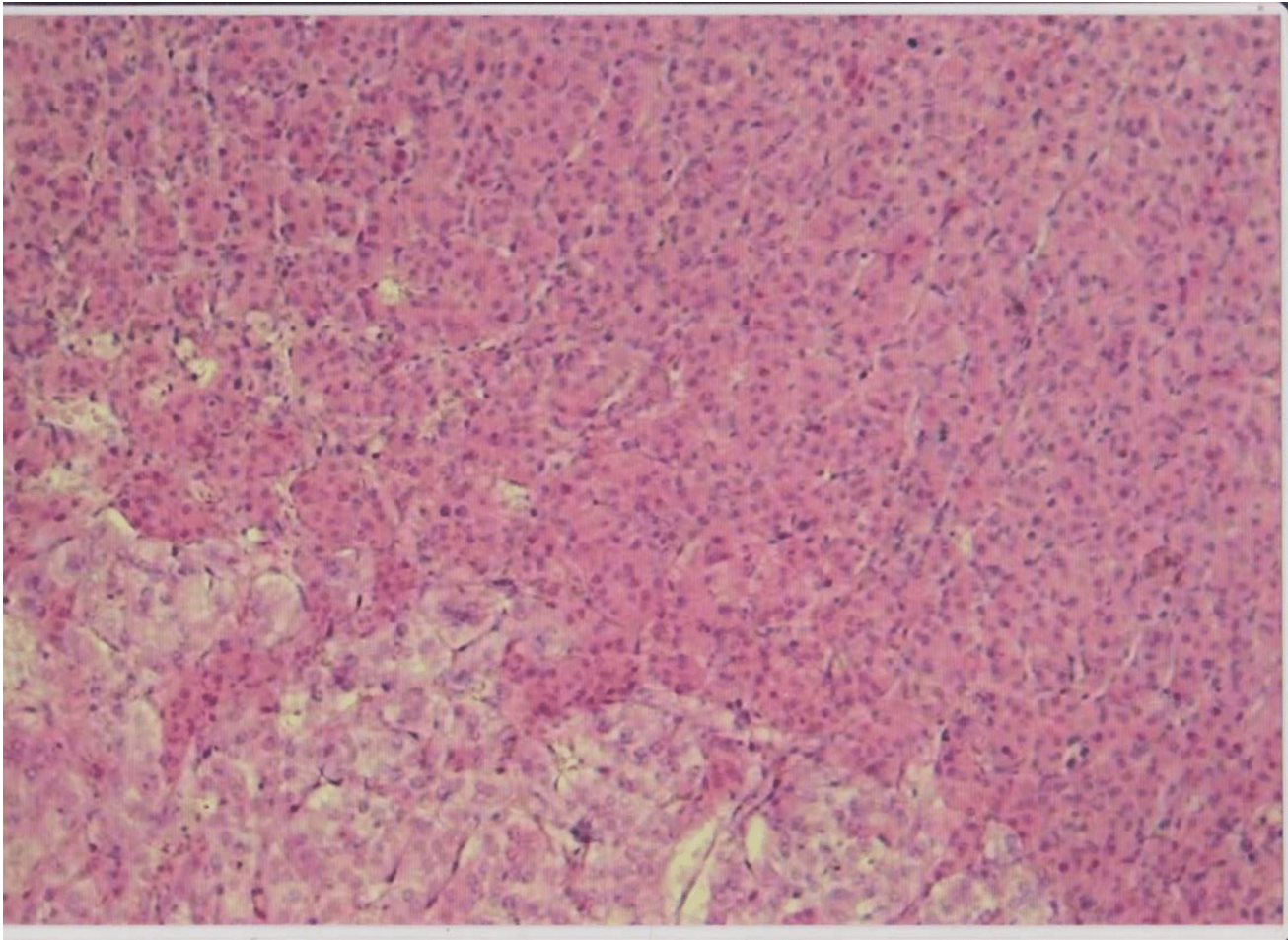

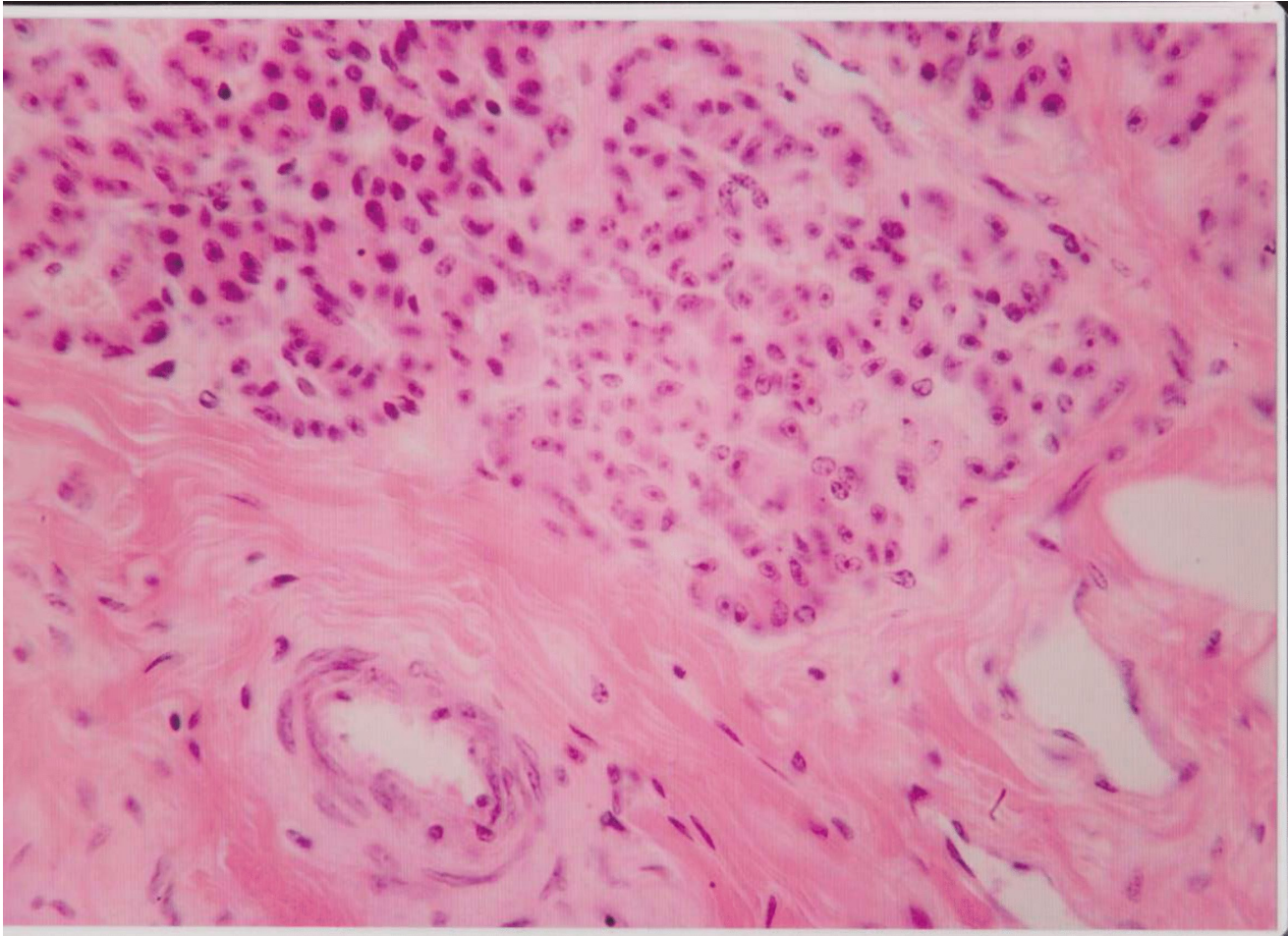

# Тимус

