МУЖСКИЕ И ЖЕНСКИЕ МОЛОЧНЫЕ ЖЕЛЕЗЫ

glandula mammaria

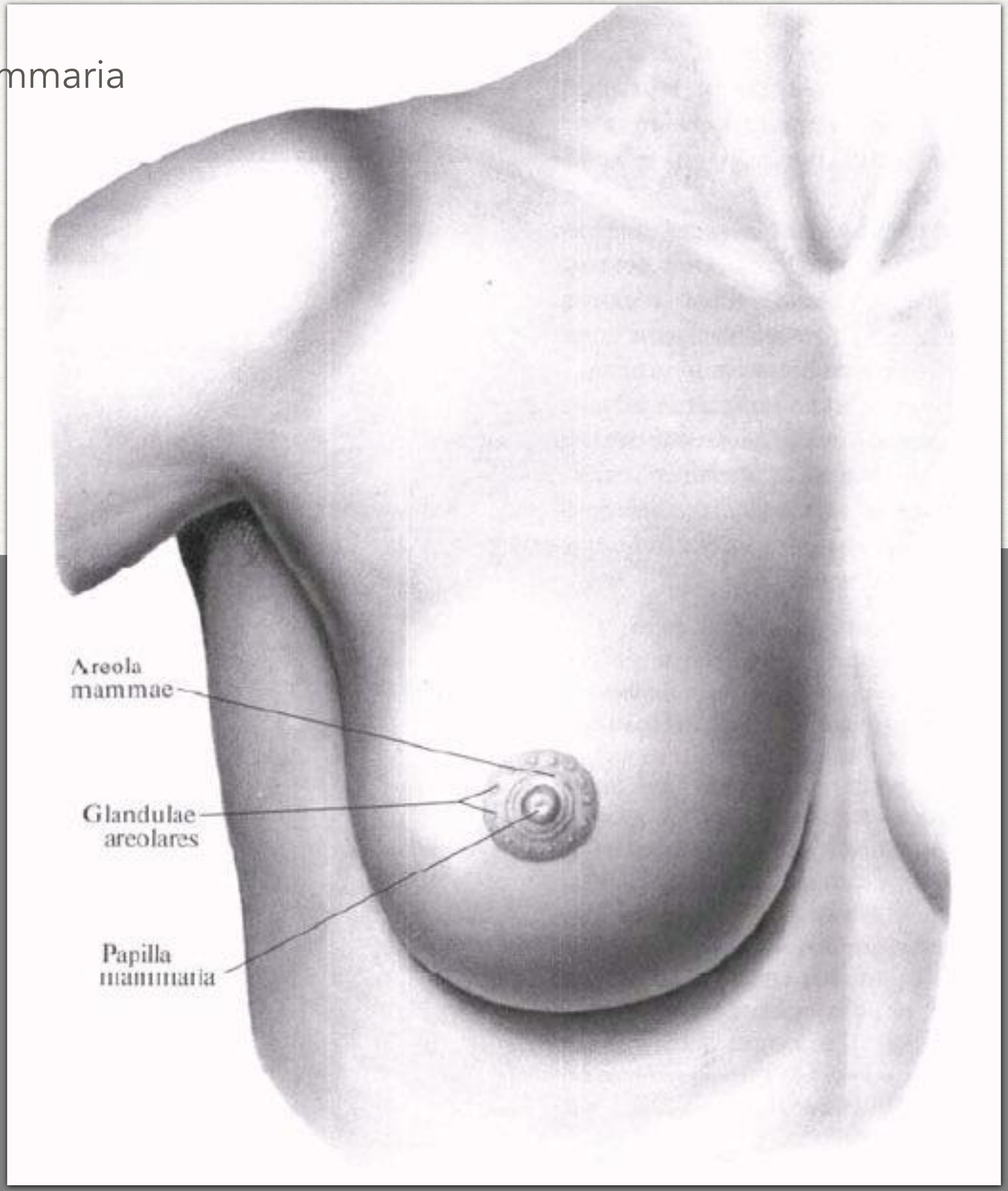

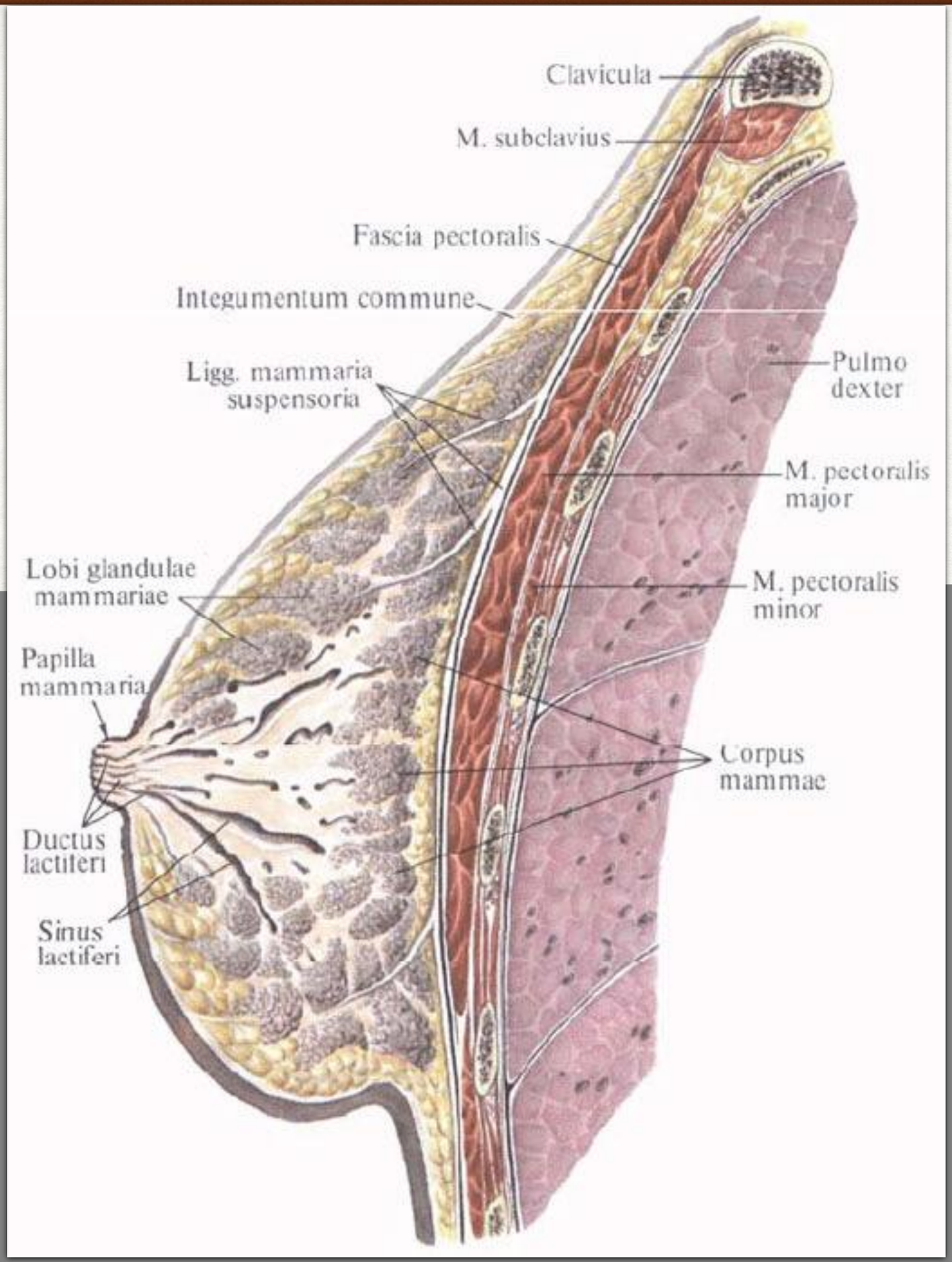
Clavicula
M. subclavius
Fascia pectoralis
Integumentum commune
Ligg. mammaria suspensoria
Pulmo dexter
M. pectoralis major
Lobi glandulae mammariae
M. pectoralis minor
Papilla mammaria
Corpus mammae
Ductus lactiferi
Sinus lactiferi