Анатомия женской половой системы



Подготовили:

Галимова Эльвира Салиховна 122 группа

Рандаева Елизавета Юрьевна 121 группа



Наружные женские половые органы, вид спереди



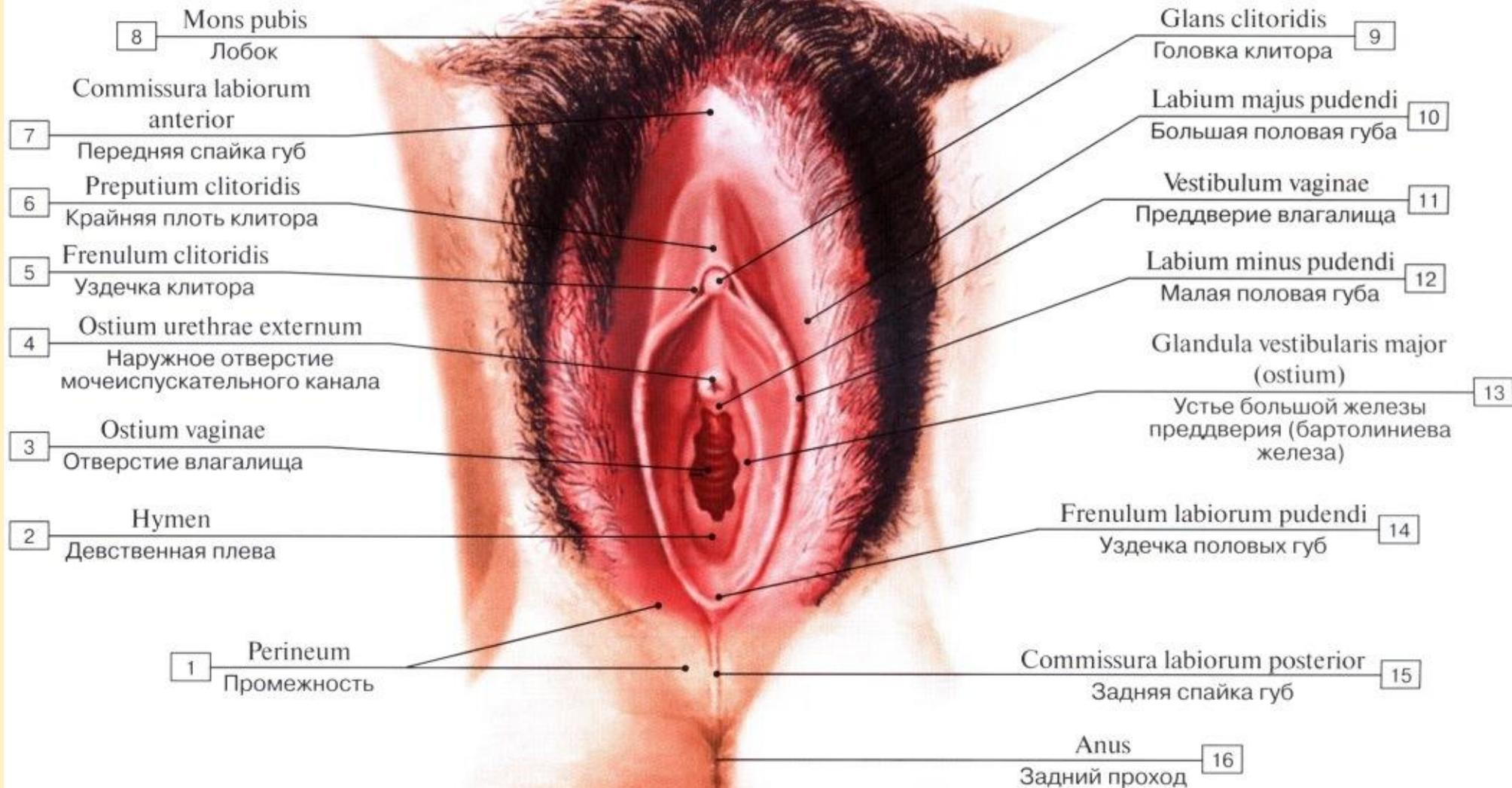

Женская промежность



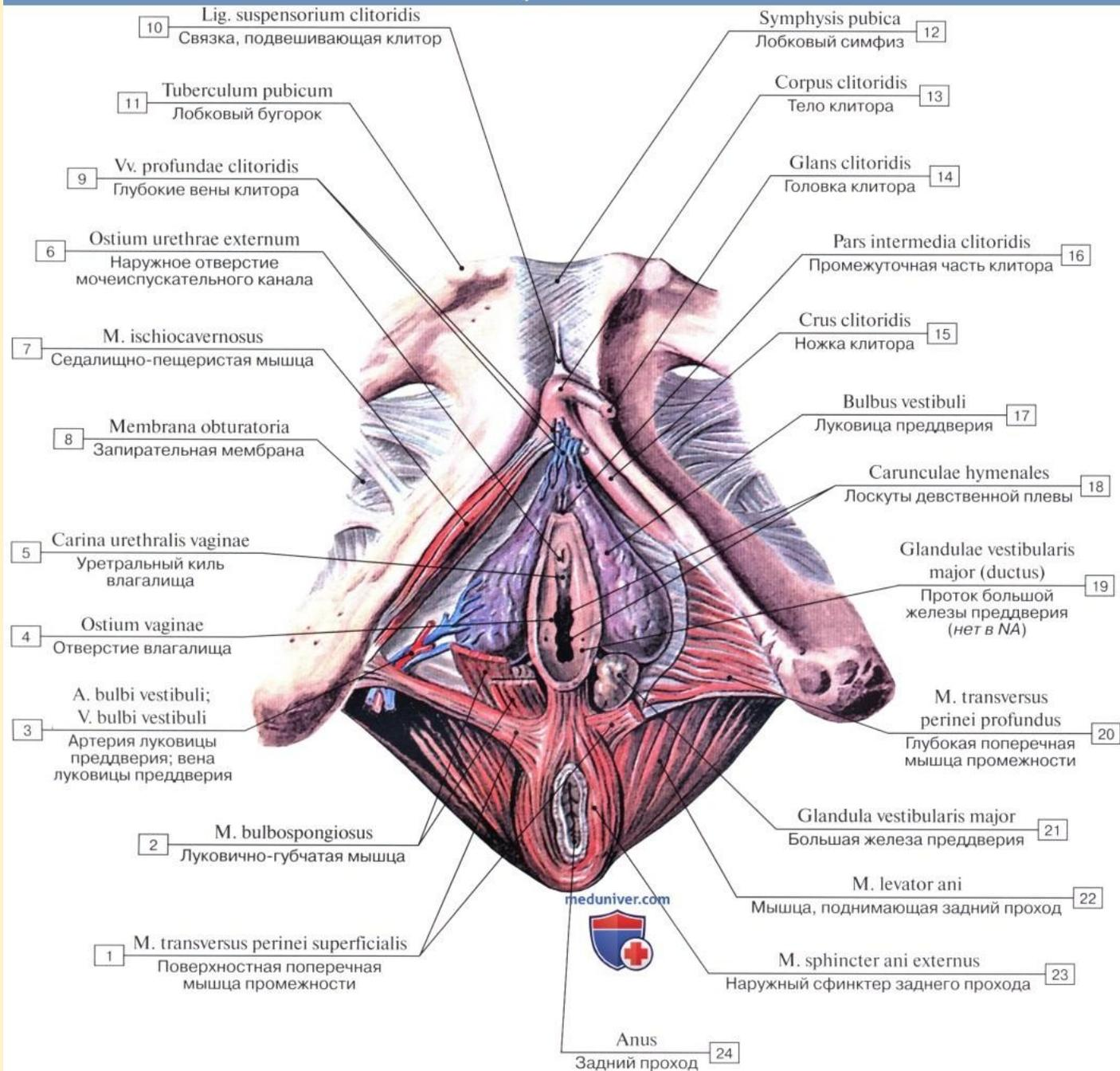

женская половая область, луковица и железы преддверия



Женская половая система, сагиттальный распил, вид слева



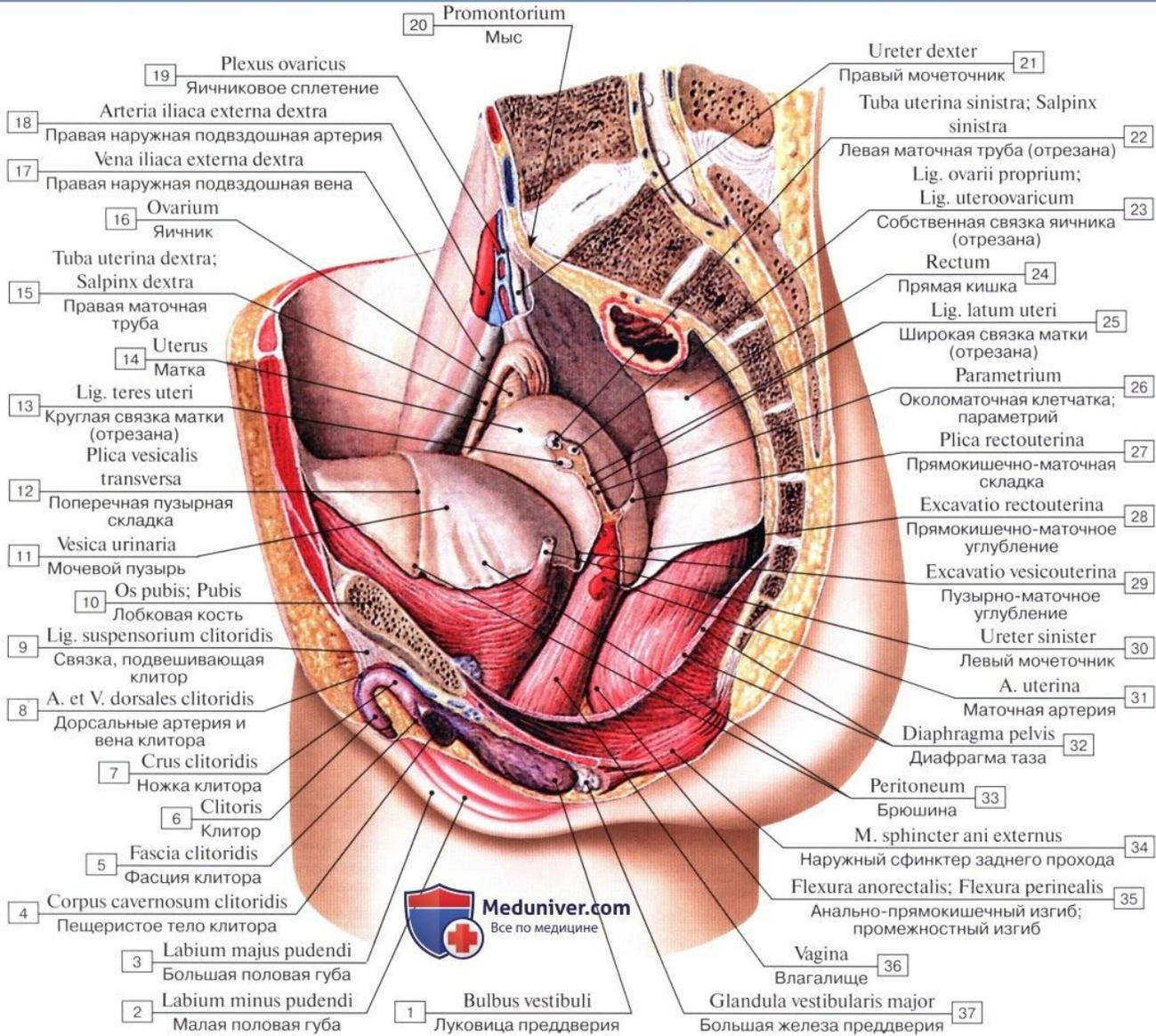

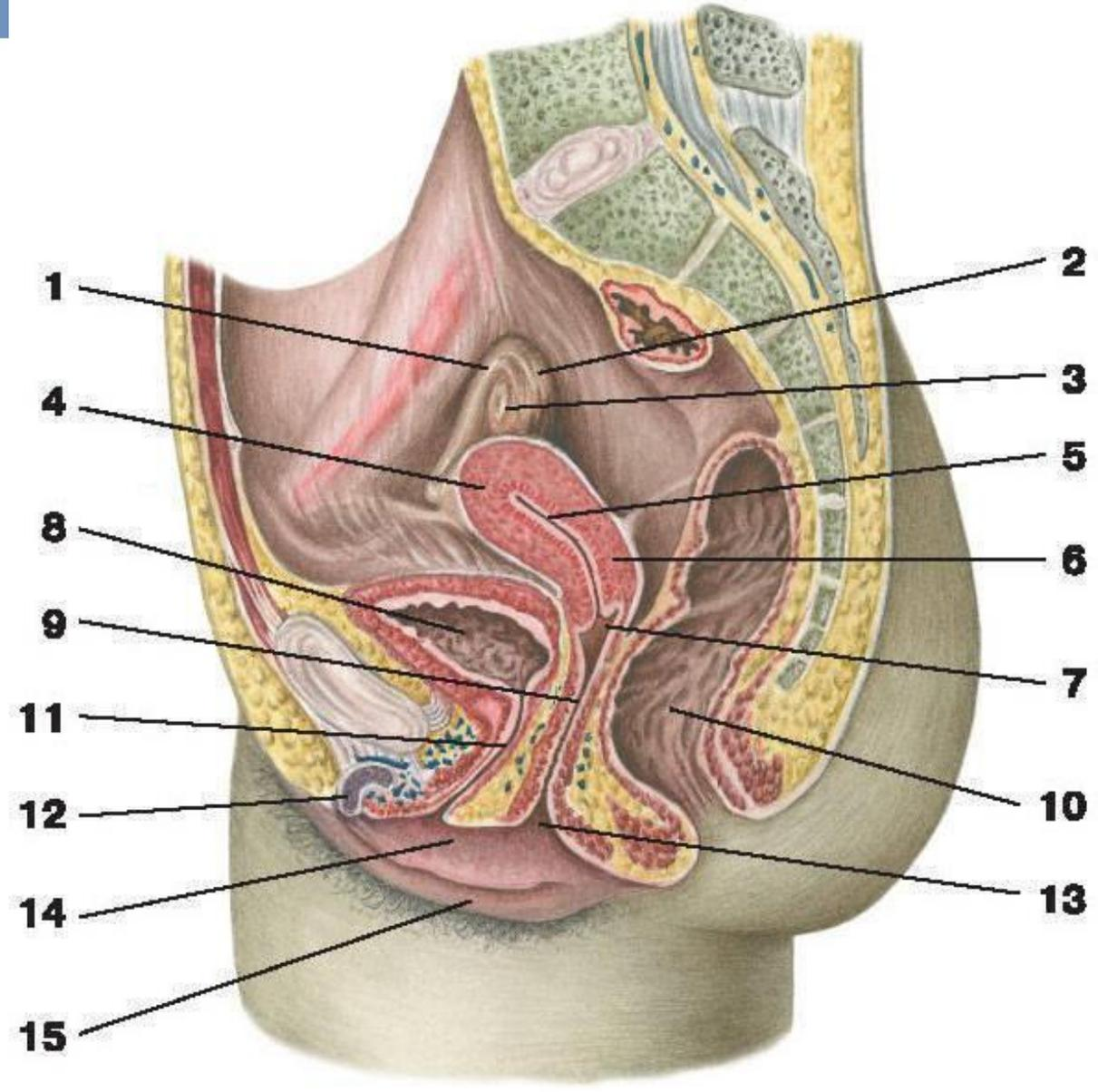

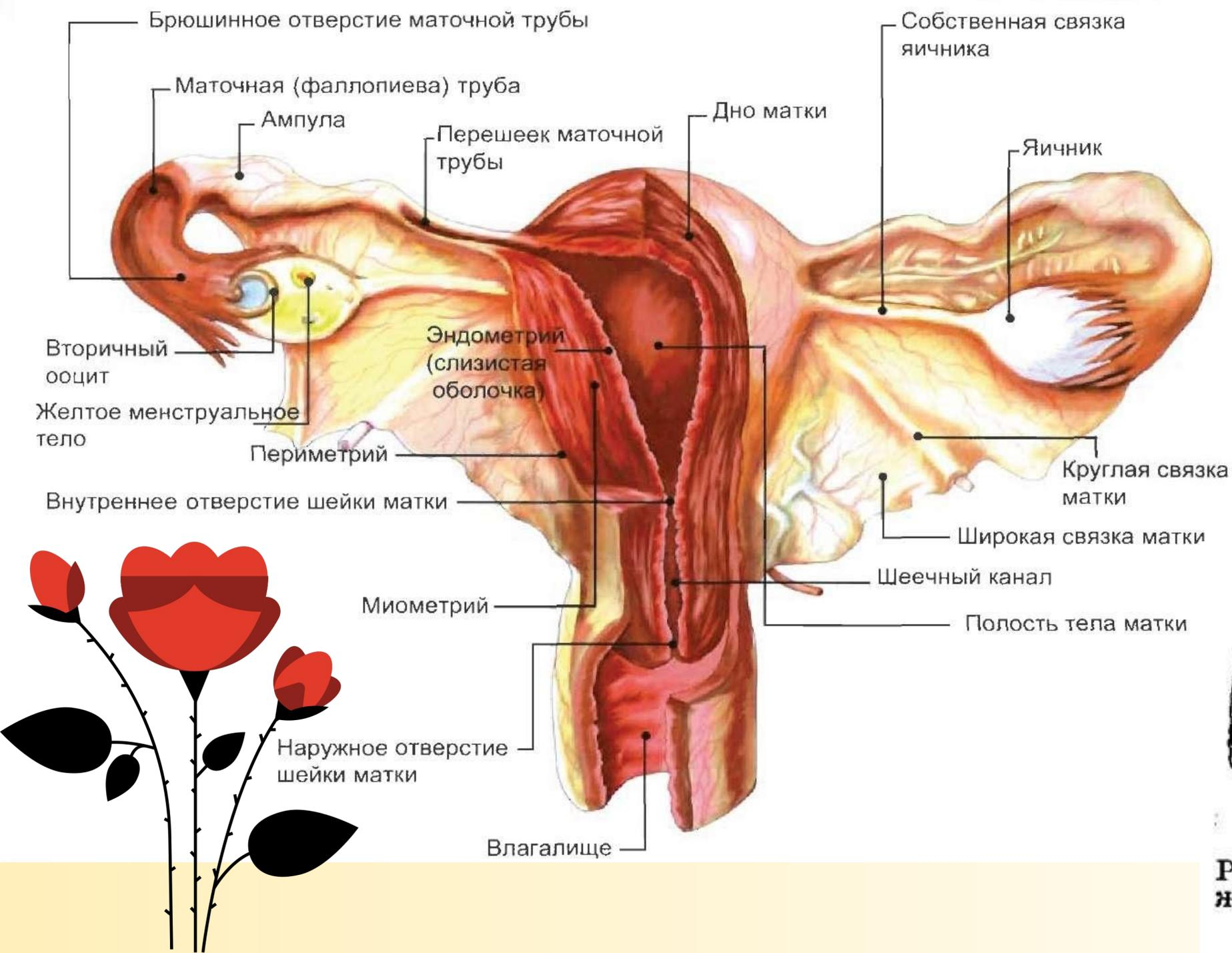

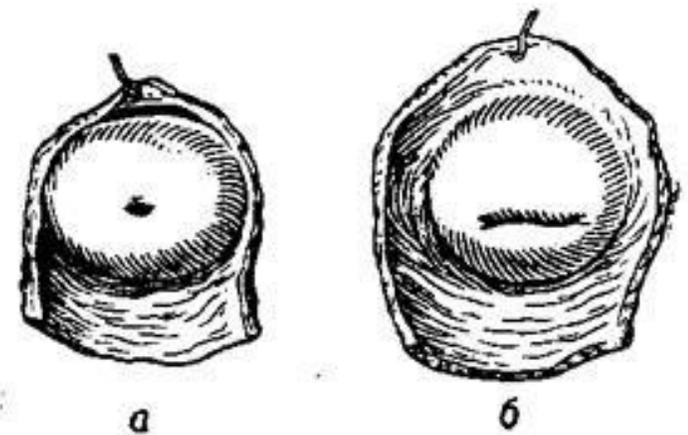

Рис. 3. Зев матки: а — нерожавшей женщины; б — рожавшей женщины.



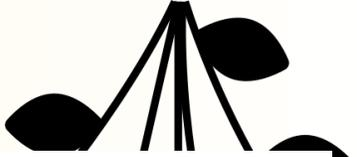

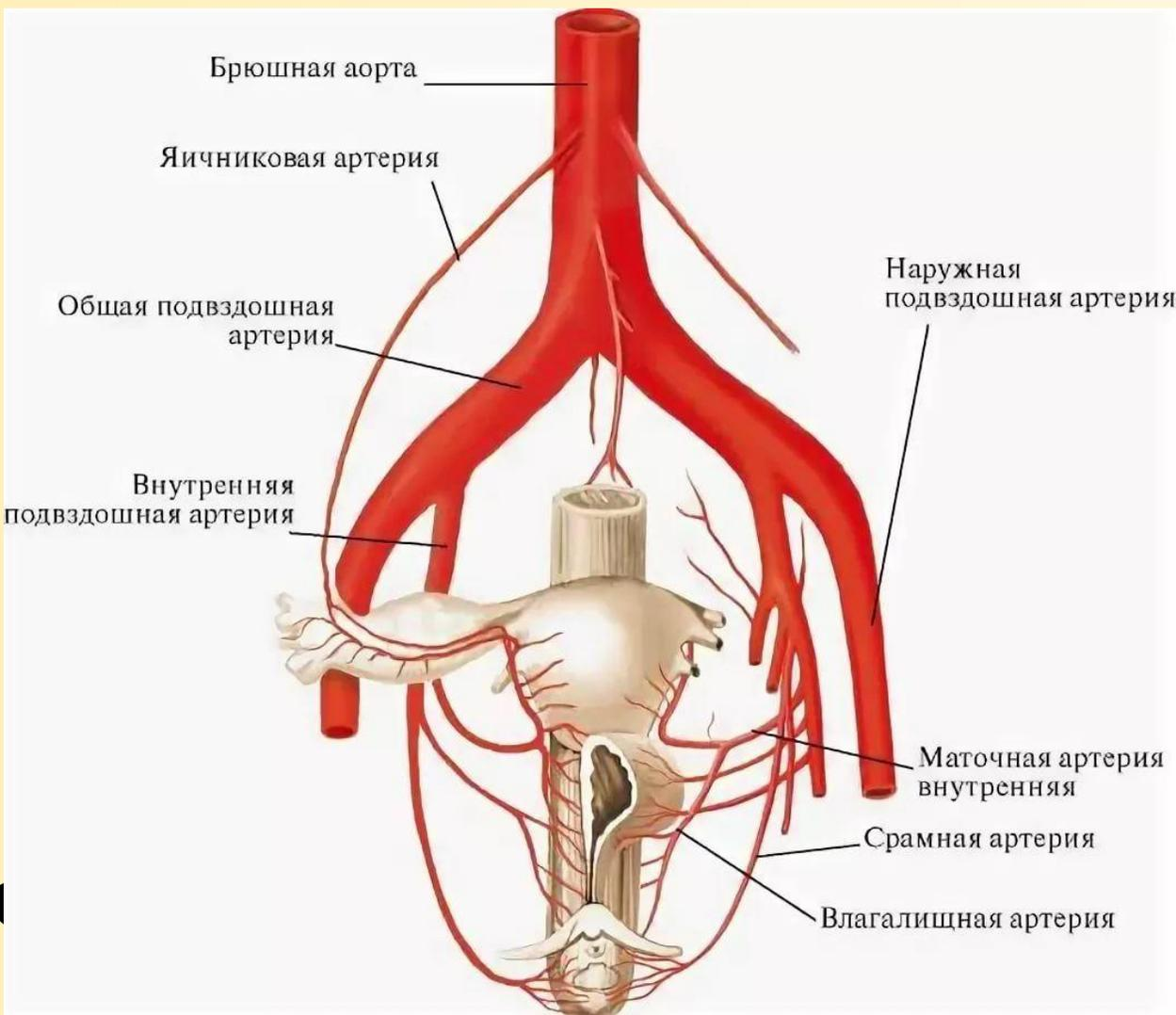

Венозная система таза у женщин







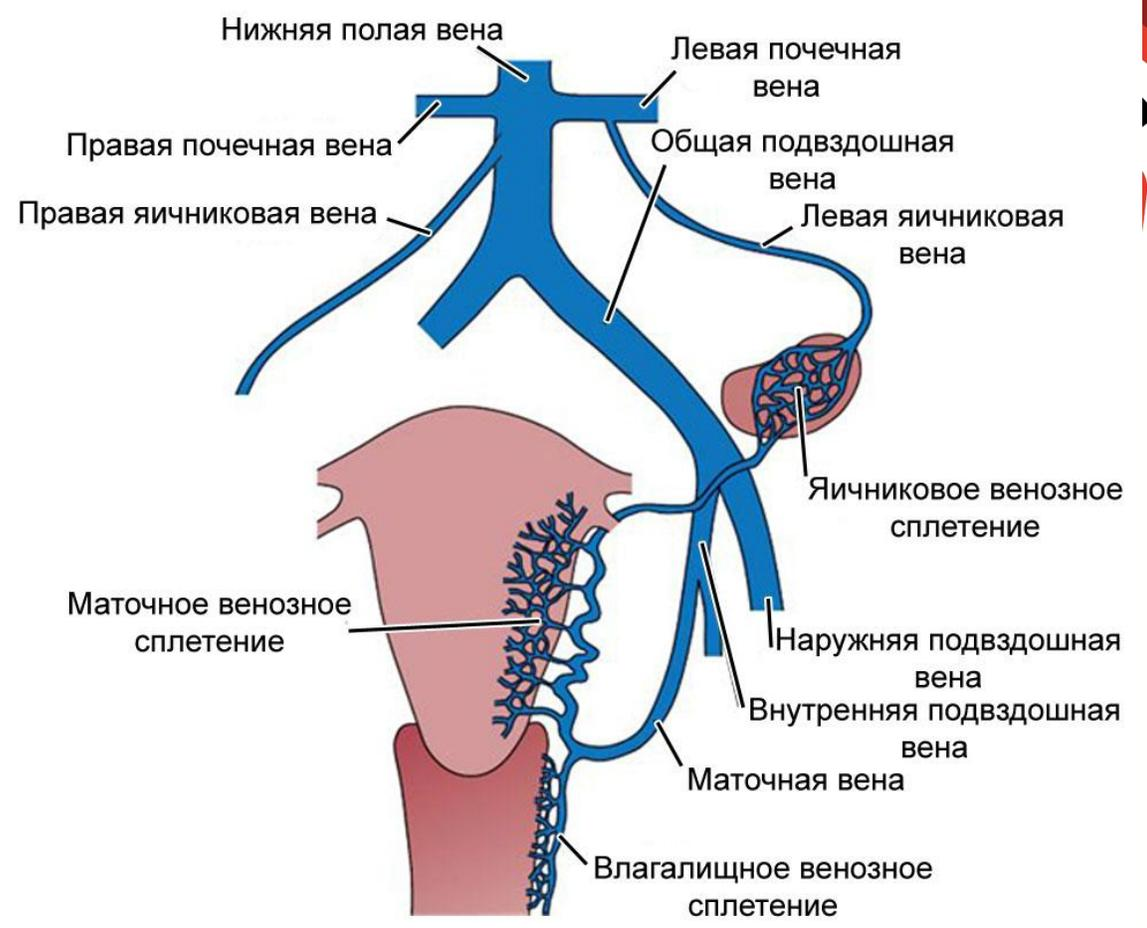

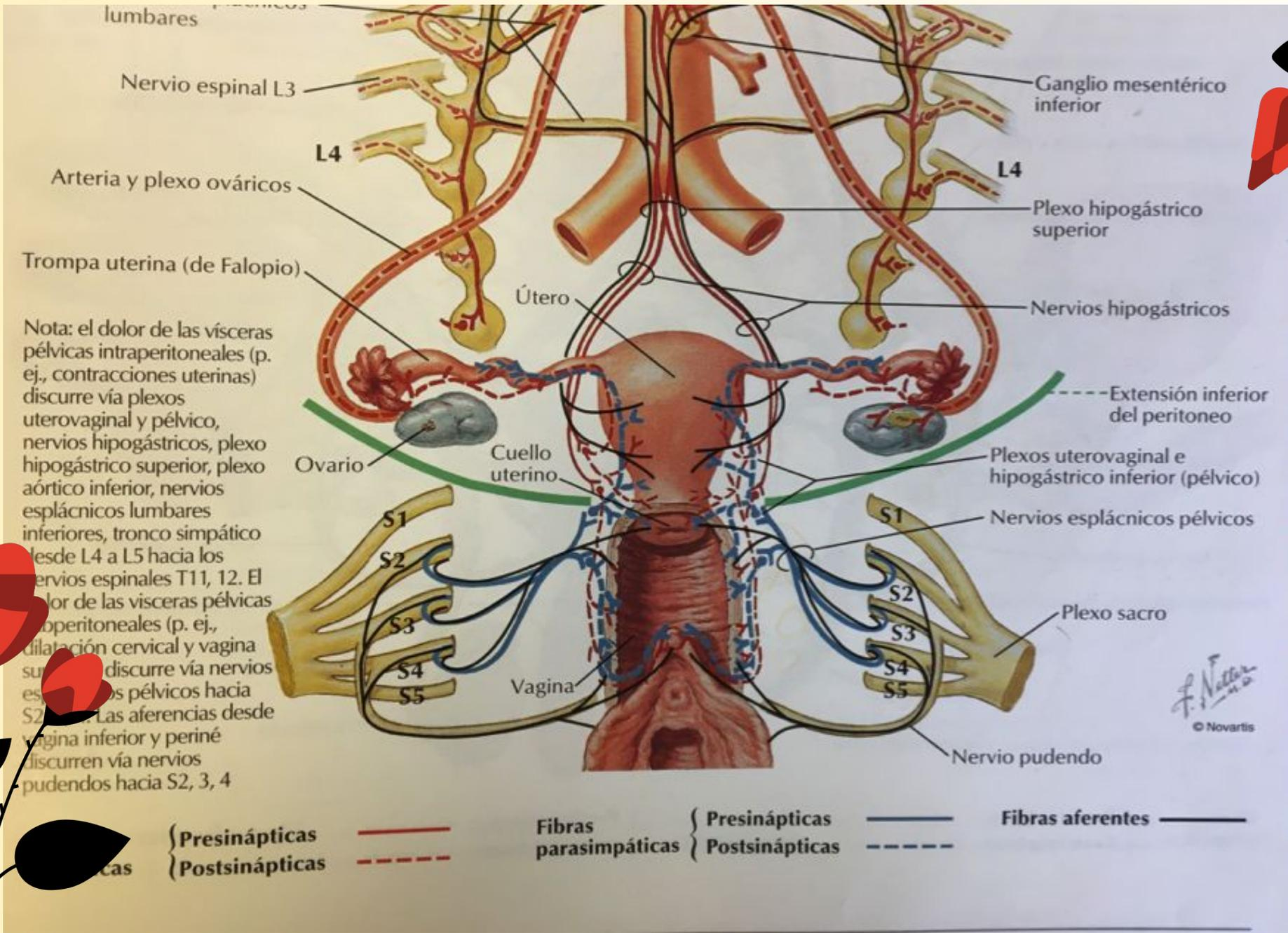

Спасибо за внимание!

